

ISP / 21 /

ISP HISTOLOGY/ CYTOLOGY

Date: 17/02/24

Name of Patient Mr Sachin Chaudhary Age 43y M / F

Contact No Pt 9860677744

Ref By: Dr Prakash Sonkusane Sin

Specimen: Upper Esophageal mass

Fluid Qty _____ Color _____

No of Slides - _____

cf Dysphagia in Hx
of tongue

~~color~~ Chl Endoscopy +

Imaging :

so ~~at~~ lesion in
upper Esophagus

Description :

(Adv)

HPE to R/O malignancy

Patient Name : SACHIN CHAUDHARY
Patient ID : SACHIN CHAUDHARY 1349

Age/Gender : 43/Male
Referred By : DR PARAG RAUT SIR

Date : 17-02-2024
CRD No. :

UPPER GI ENDOSCOPY REPORT

INDICATION: DYSPHAGIA

MEDICATION: LOCAL XYLOCAINE SPRAY

INSTRUMENT: ADULT & PEDIATRIC GASTROSCOPE (FUJI 530FP)

PATIENT TOLERATED THE PROCEDURE WELL & PROCEDURE WENT UNEVENTFUL. FOLLOWING ARE FINDINGS -

ESOPHAGUS: 2 LARGE ULCERS SEEN STARTING FROM JUST BELOW CRICOPHARYNX. MULTIPLE BIOPSIES TAKEN FROM ULCER EDGE. MULTIPLE MUCOSAL BREAKS > 5 MM SEEN ARISING FROM GE JUNCTION.

STOMACH: MUCOSA OF STOMACH APPEARS NORMAL

NO ULCER, NO VARICES.

DUODENUM: D1 & D2 NORMAL.

GUIDEWIRE INSERTED INTO STOMACH UNDER ENDOSCOPIC VISION. RT INSERTED INTO STOMACH OVER GUIDEWIRE AND POSITION CHECKED BY ASCULTATORY METHOD.

IMPRESSION: 2 LARGE UPPER ESOPHAGEAL ULCERS - ? NATURE
LA GRADE 'C' REFLUX ESOPHAGITIS

MULTIPLE BIOPSIES TAKEN FROM ULCER EDGES FOR HPE, AWAIT HISTOLOGY.

REFER BACK TO DR RUAT MADAM WITH REGARDS

DR PRAKASH B SONKUSARE
MBBS, MD(MED), DNB(GASTRO)

GASTROENTEROLOGIST, HEPATOLOGIST & THERAPEUTIC ENDOSCOPIST



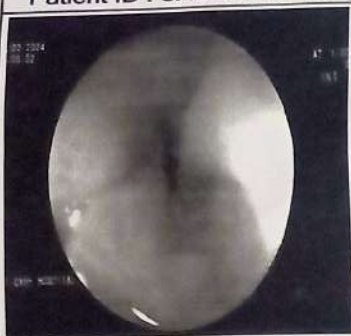

ULCERS



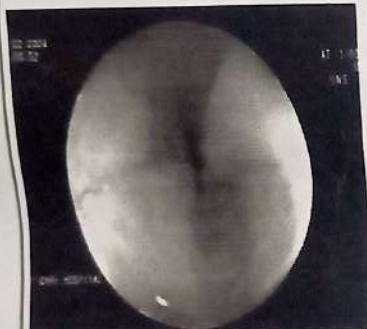

UPPER ESOPHAGEAL ULCERS



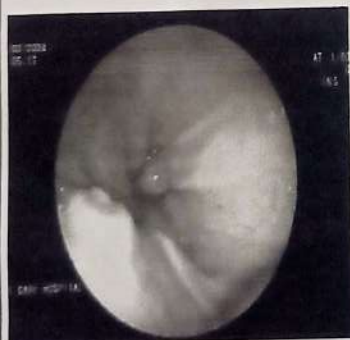

GEJ - LA C RE



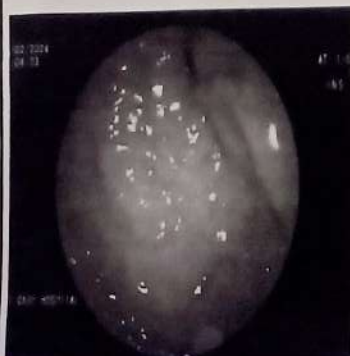

FUNDUS



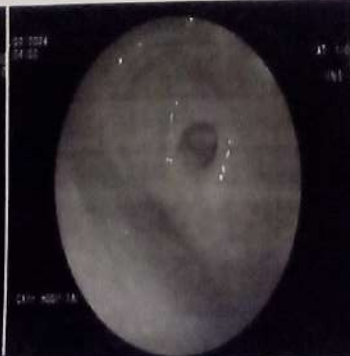

ANTRUM



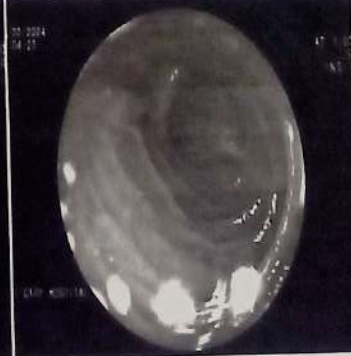

D2



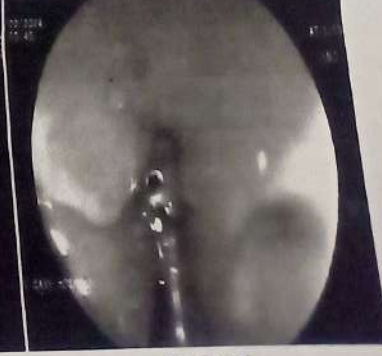

BIOPSY