



PEOPLE'S UNIVERSITY

People's Campus, Bhanpur, Bhopal-462037

Phone : 0755-4005200, 4005201, 4005202

PEOPLE'S HOSPITAL

(ISO 9001 : 2015 Certified)

DEPARTMENT OF OBSTETRICS

NTMB
Scan

ANTENATAL BOOK

S No :

UNIT ~~III~~ II

UHID No 24048321

OPD DAYS

IPD No :

बुधवार और ✓

MID No :

शनिवार

सुबह 9 से 4 बजे

INJ Tetanus-First/Second

Blood Group.....Drug Allergy.....

Name Rashmi Age 30/1

Husband Name : Abhishek

Address J.K. Road Narela Shaukari BP

Date of Booking : 21/2/24 Mobile 9665003830

Consultant DR : Dr. Ruchi Kalra

Past Menstrual H-Regular/Irregular LMP : 23/10/23

EDD : 30/7/24

Diagnosis : 9. P.L.

High Risk Factor : prev. 1 LSCS

24 HOURS EMERGENCY SERVICES

Ext. No- 4027 OPD-4277 P.H./F-202

Ac. 472501345310

INVESTIGATION CHART

Blood Group-Patient B+ve Husband :

HIV NR HBSAG NR VDRL NR

USG-First Trimester.....Second Trimester.....

TargetThird Trimester.....

Date	22/12/23				
HB	12.5				
WBC	7.4				
Platelet	2.41				
LFT					
KFT					
Urine R/M	PC: 2-3 EC: 1-2				
Urine C/S	Bact: Absent				
OGT/RBS/PPBS	85.0				
GTT					
TSH/T3/T4	TSH-0.74				
ICT					
PT APTT, INR					
TORCH					
APLA, LA					

1st visit

OBSTETRIC HISTORY

C Section	Sex	Age	Weight	Complication
2/2/24		BP - 120/80 mmHg P - 76 bpm		
UMP - 23/10/23		W - 50 kg		
POG - 17 weeks 2 days (17 weeks 3 days by scan)				
FOG - 30/07/24				
FC ✓ CA ✓ dT ₁ ✓ dT ₂ X	NTNB X			ML - 7 years G ₂ P ₁ L ₁
COVID I ✓ II ✓				I - M (5 years) / SCS Non progression of labor @ GOUT HOSPITAL
Past history: NO W/O HTN,				
DM, Thyroid, TB,				II - PP - Spontaneous Conception confirmed via UP 10 home
Asthma, BT				

Family History - Diabetes, Hypertension, Twins, Congenital Malformations

Personal History - Diet - Veg Diet - Adeg Bowel - Reg
Addition - No Sleep - Adeg Bladder - Reg

OBSTETRIC HISTORY

C Section	Sex	Age	Weight	Complication
				H/O Amenorrhoea: 4 months.
NO W/O				Abdominal Pain, Burning micturition, Itching, LCV, B & E, whitish discharge.
				patient came for routine checkup -
				delivered by fingerless Mammogram (SE)
				P/A Wt - 18 weeks retained
				MISOP + R
AN vag obs H - Nax - vag				delivered by fingerless Mammogram (AP)
quadrophle water				feel heavy & protein rich diet & plenty of oral fluid
delivered				- T. Won 100 mg 10D

Family History - Diabetes, Hypertension, Twins, Congenital Malformations

Personal History - Calcium 20 mg 10D
Protein powder 100 mg 10D



PEOPLE'S
UNIVERSITY

PEOPLE'S UNIVERSITY
(Established under MP Act 17 of 2007 & Covered u/s 2(f) of UGC Act)

PEOPLE'S HOSPITAL

(Associate Hospital of People's College of Medical Sciences and Research Centre)
People's Campus, Bhanpur, Jhopai (M.P.) 462037 Phone : 0755-4005200/01 Website : www.peoplesgroup.in

REQUISITION FORM

(BIOCHEMISTRY/MICROBIOLOGY/PATHOLOGICAL INVESTIGATION)

Date : 21/2/24 Time :

Urgent ☒ Routine ☐

Patient's Name : Kashvi Age/Sex : 30/F

Advised by : ANU UHID/IPD No. 24046324 Ward/Bed No.

Brief Clinical History :

Investigations Advised : Quadruple test

Signature of Consultant/Resident

Name :

PATIENT'S Name- MRS. RASHMI	Age- 30/F
Referred By-DR. REKHA MEHANI	Date- 20.12.2023

OBSTETRIC SONOGRAPHY

The real time, B mode, gray scale sonography of gravid uterus was performed with 3.5 Mhz Convex sector probes.

The yolk sac echo is seen.

The foetal cardiac pulsations are present.

The foetal movements are present.

The L.M.P. is 23.10.2023

The Gestational age from L.M.P. is 8 wks 2 days.

L M P. EDD. 29.07.2024

The linear average gestational sac measurement is 34mm.
corresponding to 8 wks 2 days.

The C.R.L. is 17 mm. corresponding to 8 wks 4 days

The trophoblastic reaction is regular

Cervix is 3 cms.in length./adequate.

The internal os is closed.

Both ovaries shows normal echotexture and are normal in size.No adnexal mass is seen.

IMPRESSION :

- THERE IS A SINGLE, LIVE INTRAUTERINE GESTATION OF 8 WKS 3 DAYS
- U.S.E.D.D 29.07.2024

DR. ROOPVARSHA JAIN(DMRD)
CONSULTANT RADIOLOGIS

While conducting ultrasonography on MRS. **RASHMI**, I have neither detected nor disclosed that sex of her fetus to anybody in any manner

DR. ROOPVARSHA JAIN(DMRD)
CONSULTANT RADIOLOGIST



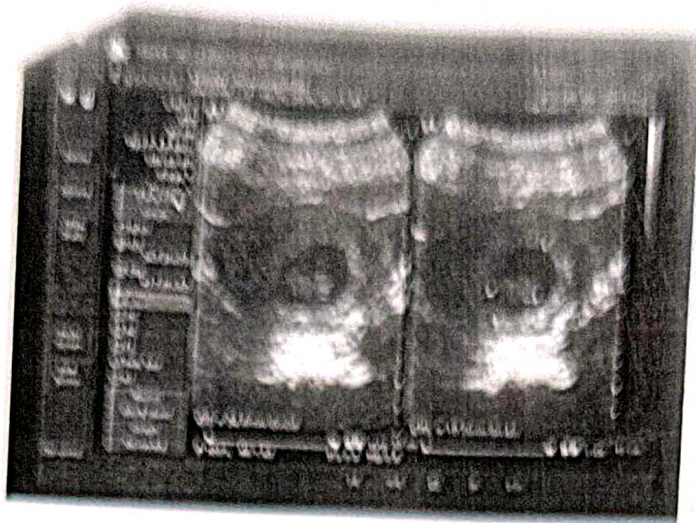

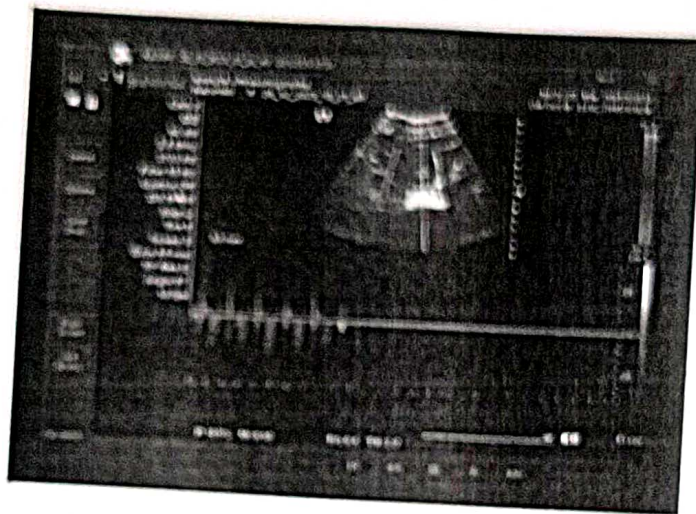

Height - 5'2"

Weight - 50 kg.

Age - 30 y.