

30 years

H/O

Amenorrhoe

Menstrual History

M/H

LMP

Regular-normal flow

- 2nd dec 23.

E.D.D: 4th Sep 24.] according to LMP.

Obstetric History

1st miscarriage 2nd mlls
ERPC done.

2nd L.S.C.S - 9 years

3rd 4th - induced

Past History

5th miscarriage
Current pregnancy

Not significant. not significant

Family

DM

HTN

Twins

Heart Disease

Miscellaneous

Drug History

folic ecosperin

vit D.

Immunisation

Tetanus

1st

2nd

INVESTIGATION

HB

TLC

DLC

EST

BT

CT

Platelet Count

PBF

Urine Analysis

IDCT

Blood Group < H
W

KFT

HBSAg

HIV

VRDL < H
V

TORCH

ASOT

CRP

RF

Urine C/s

Gravindex Test

Stool Analysis

H.V.S. C/S

Pap Smear

Semen Analysis

ECG

X-Ray Chest P.A.

Ultrasound

FBS

PPBS

SGOT

SGPT

Billirubin

Alk. Phosphates

S. Proteins

S. Amylase

Blood Urea

S. Creatinine

S. Uric Acid

S. Electrolytes

FSH

LH

Prolactin

Progesterone

Estrogen

T3

T4

TSH

Lipid Profile

USG
CNT. / NB
Dual test

18 = Triple
20 and

Patient ID : 102416669
 Patient Name : DEEPIKA KUMARI GOUDA
 Ref Doctor : DR. BASANTI SALATI
 Investigation : U/S OF FOETAL NT SCAN

Date : 27/02/2024
 Age/Sex : 30 Years / F
 Client : NA

Pregnancy Dating Singleton pregnancy. Number of fetuses : 1

	Dated	Details	Gest.age	EDD
LMP	02/12/2023		12 w / 3 d	07/09/2024

General Evaluation

Cardiac activity : 150 Beats/min. Rhythm- Regular.

Movements : Present.

Placenta : Anterior and not low lying. **Grade - 0.** Thickness- 8mm.

Liquor : Adequate.

Foetus

C R L	60.8MM	12WKS	4DAYS
C G A	12WKS	4DAYS	EDD- 06.09.2024

NT & NB



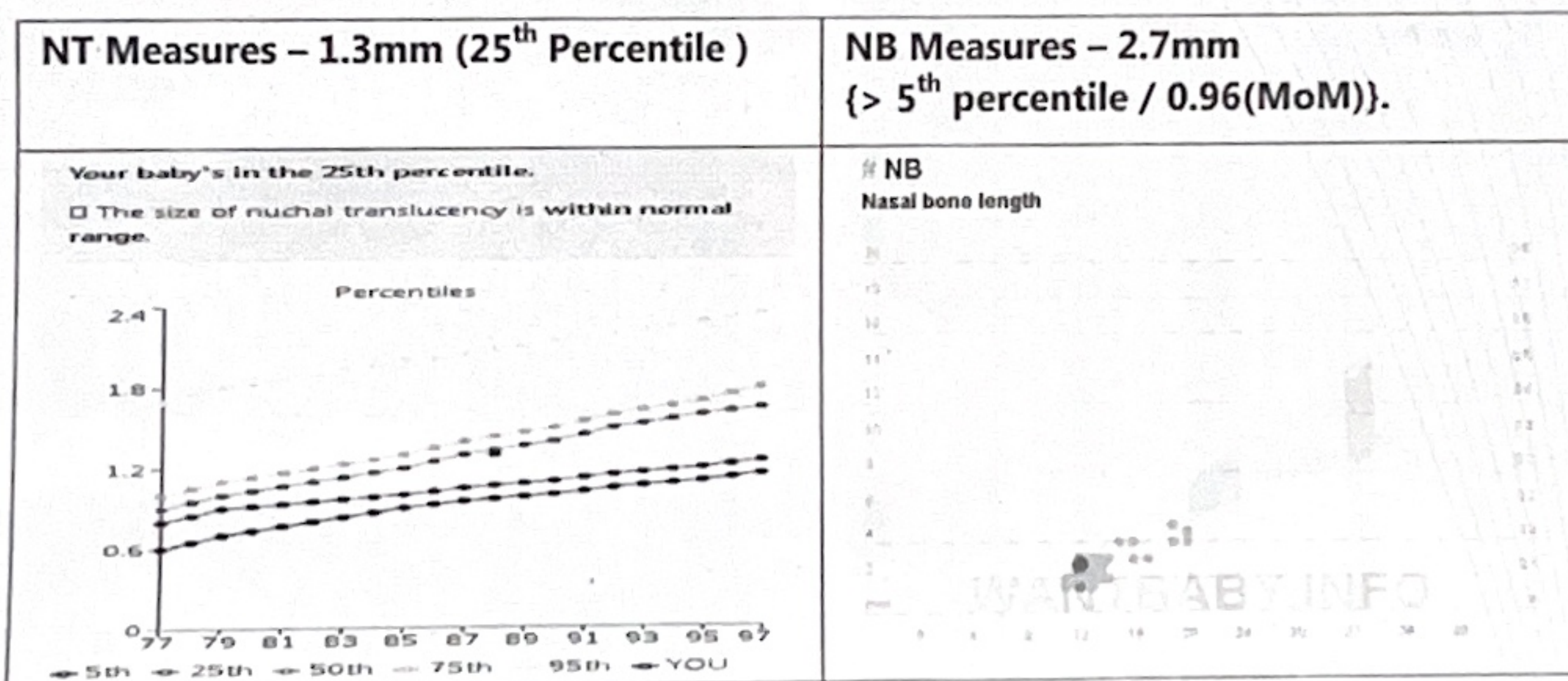

DV No reversal of the flow.

Maternal **Cervix** : Length- 42mm. Internal OS closed. Canal- Normal.

Structures **Ovaries** : Both ovaries are normal in size and echotexture.

IMPRESSION INTRAUTERINE GESTATION WITH A SINGLE LIVE & ACTIVE FOETUS OF GA 12 w 4 d (U/S E.D.D. 06/09/2024).
 PLACENTA ANTERIOR AND NOT LOW LYING.
 LIQUOR VOLUME IS ADEQUATE AT PRESENT.

Declaration: I have neither detected nor disclosed the sex of the foetus of the pregnant women or to any body in any manner.

Dr. Rasmi Bala Das MD
 (Consultant Radiologist)

This is a technical report. It should only be interpreted by medical professional, who understand reporting units, reference range & limitations of

244993

BRAHMAPUR : Infront of D.I.G. Office
 ☎ : 98611-22975, 63728 03501,
 63728 03500 ☎ 93485 13801
 nidandiagnosticiso2001@gmail.com

BHUBANESHWAR : Plot No.1, Bapuji Nagar,
 Near Sisu Bhavan Flyover, ☎ : 84809 41136,
 90400 50033, 90400 50022
 email : nidanbbsr@gmail.com

BHUBANESHWAR : In Front of AIIMS
 Hospital, Vipul Plaza, AIIMS Road,
 ☎ : +91 674-2974120, 84809 42098
 email : aiimsnidan@gmail.com

JEYPORE : NH-26, Near Railway Station
 Road, Umuri, Dist. Koraput 764001
 ☎ : +91 06854-233101
 email : nidanjeypore@gmail.com

PRENATAL SCREENING REQUEST FORM

First Trimester (Dual Marker 9.0-13.6 wks)

Triple and Quad Marker (14.0-22.6 wks)

Patient Name : DEEPIKA KUMARI GOUDA Sample collection date : 28/2/2024

Vial ID : 25027777

Date of Birth (Day/Month/Year) : 11/12/1993

Weight (Kg) : 63.15

L.M.P. (Day/Month/Year) : 2/12/2023

Gestational age by ultrasound (Weeks/days) : 12/03 Date of Ultrasound : 27/02/2024

Nuchal Translucency(NT) (in mm) : 1.3 mm CRL (in mm) : 60.8 BPD :

Nasal bone (Present/Absent)

Ultrasound report : First trimester ☒ Second trimester ☐

Sonographer Name : Rasmi bala Das

Diabetic status : Yes ☐ No ☒

Smoking : Yes ☐ No ☒

No. of Fetuses : Single ☐ Twins ☒

Race : Asian ☒ African ☐ Caucasian ☐ Others ☐

IVF : Yes ☐ No ☒ If Yes, Own Eggs ☐ Donor Eggs ☐

If Donor Eggs, Egg Donor birth date : / /

Previous pregnancies :

With Down Syndrome : Yes ☐ No ☒

With Neural tube Anomaly : Yes ☐ No ☒

Any other Chromosome anomaly : Yes ☐ No ☒

Signature : Deepika Gouda