

TUSHAR DIAGNOSTIC CENTRE

Reg. No.- MP/PCPNDT/HBD/2023/55
Dr. Rahul Potpose MBBS, DMRD (Radiologist)

Reg.No.- M.P 17248

Near Meena Fracture Hospital Con-07574466100.7693000777.9826969592

NAME- MRS SITA DEVI W/O MR KANHAIYA LAL	AGE- 28Y/F
REFERRED BY- DR BINDHU JOSEPH MA`AM	DATE- 27/02/2024

NT SCAN

LMP : 05/12/2023	LMP GA : 12Weeks 0days
EDD(LMP) : 10/09/2024	AUA : 12weeks 6days
EDD (AUA) : 04/09/2024	

- SINGLE LIVE INTRAUTERINE FETUS IS SEEN.
- FETAL CARDIAC ACTIVITY IS REGULAR (FHR-173BPM).
- BODY MOVEMENTS ARE OBSERVED NORMALLY.
- INTRAOCULAR LENSES VISUALIZED BILATERALLY.
- FETAL UPPER & LOWER LIMBS VISUALIZED.
- PLACENTA IS NOTED ON ANTERIOR WALL. INFERIOR EDGE IS SEEN REACHING UP TO INTERNAL OS (LOW LYING PLACENTA).
- CERVIX IS NORMAL IN LENGTH (4.7CM). CERVICAL CANAL IS UNDILATED.

• CRL	66mm
• NT	1.2mm

	PSV(cm/s)	P.I.	R.I.
Right uterine artery	54.2	0.7	0.47
Left uterine artery	107.7	0.77	0.53

- MEAN UTERINE ARTERY PI: 0.7 (<1st PERCENTILE) NORMAL FOR GESTATIONAL AGE.
- NORMAL FORWARD FLOW IS NOTED ON DUCTUS VENOSUS DOPPLER. NO DEFINITE REVERSAL OF 'A' WAVE IS NOTED.
- NO SIGNIFICANT TRICUSPID REGURGITATION NOTED.
- NORMALLY OSSIFIED NASAL BONE IS VISUALIZED. PRE MAXILLARY TRIANGLE IS VISUALIZED.
- NASAL BONE LENGTH ~ 2.1MM.

[IMPRESSION]:

- SINGLE LIVE INTRAUTERINE FETUS CORRESPONDING TO 12WEEKS 6DAYS OF GESTATIONAL AGE.
- NT- 1.2MM.
- LOW LYING PLACENTA. SUGGESTED FOLLOW UP.

(SUGGESTED ANOMALY SCAN FOR DETAILED FETAL ASSESSMENT)

Declaration: I DR RAHUL POTPOSE, have neither detected nor disclosed the sex of the fetus to the patient or to any body else in any manner while performing ultrasound examination of the patient Mrs. SITA DEVI.

(Note: This report is not valid for medico legal purposes)


DR. RAHUL POTPOSE
MBBS, DMRD

Ultrasound Report

Page 1

PATIENT

Name:

SITA DEVI

ID:

45030-24-02-27

Birth Date:

Sex:

EXAM

Accession #

Exam Date

12/15/2024

Exam Type

Sonographer



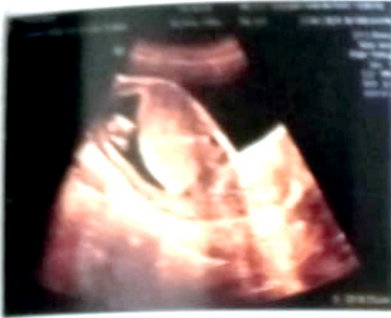

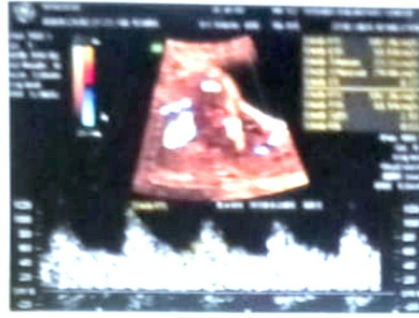

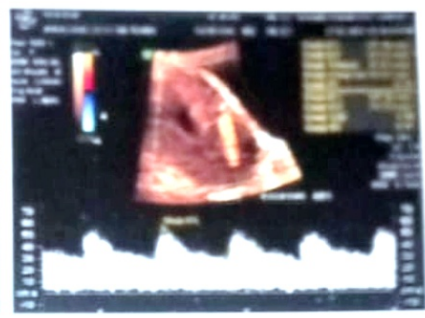

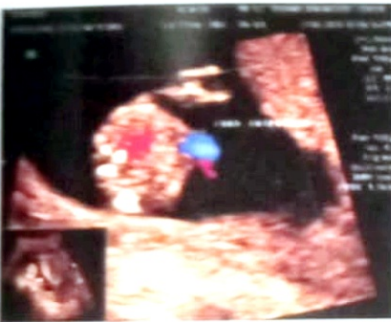

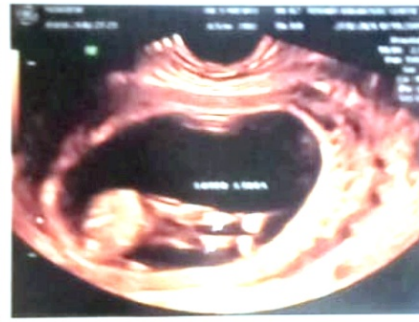

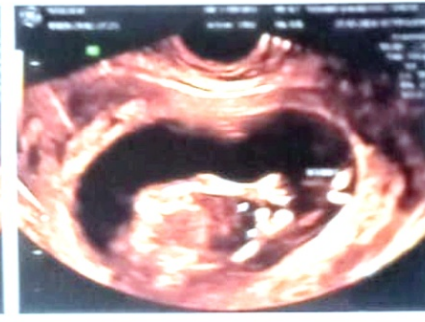

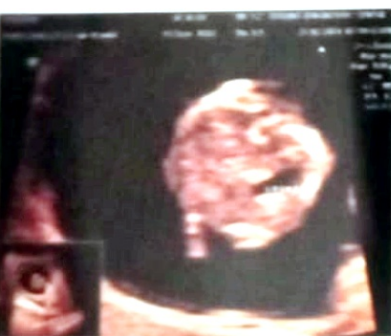

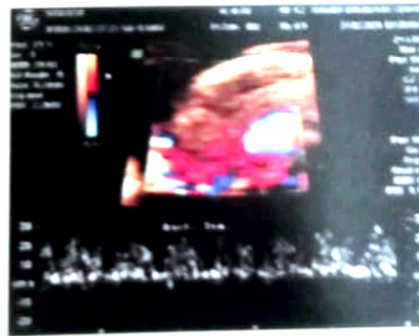

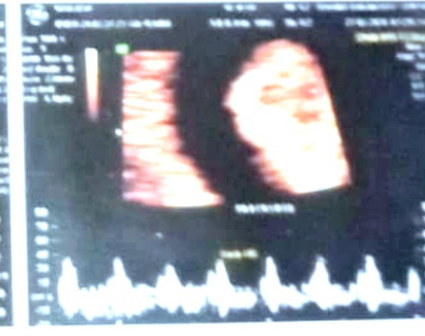

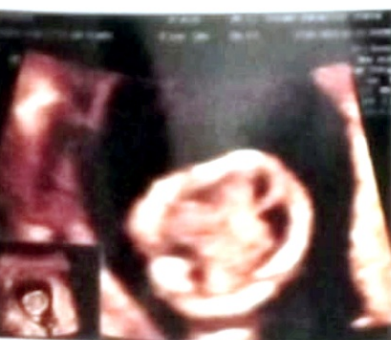

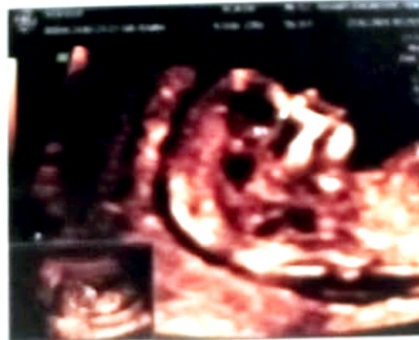

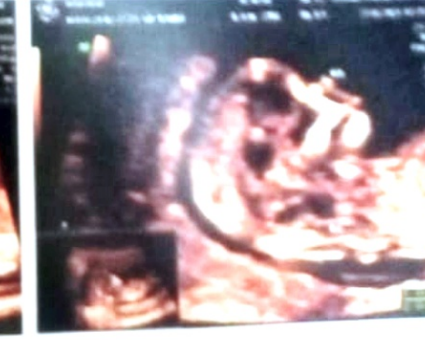

F

Exam Type:

Sonographer:

Page 2

me:

SITA DEVI

45030-24-02-27-23

IX:

F

EXAM

Accession #:

Exam Date: 27/02/2024

Exam Type:

Sonographer:

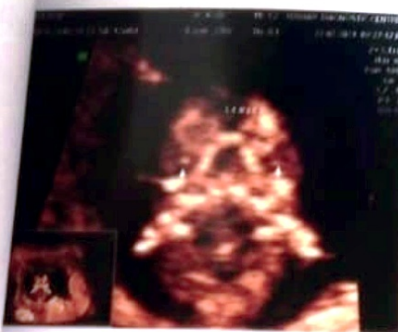

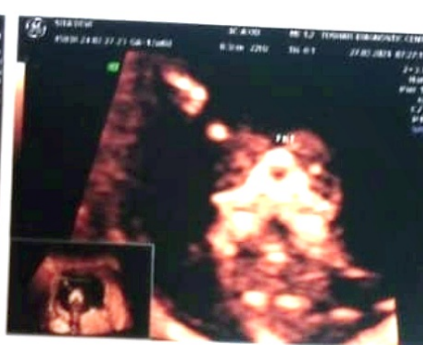

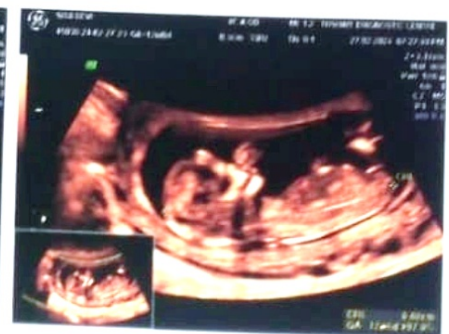

[illegible]

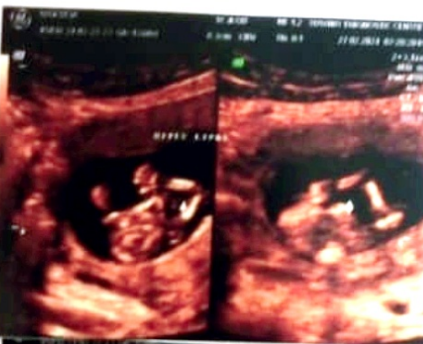

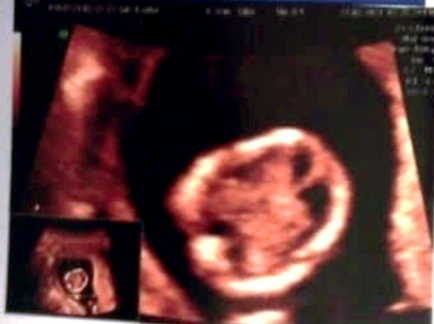

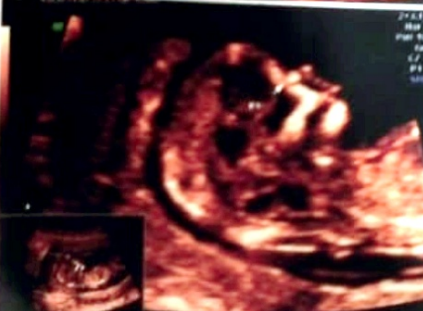

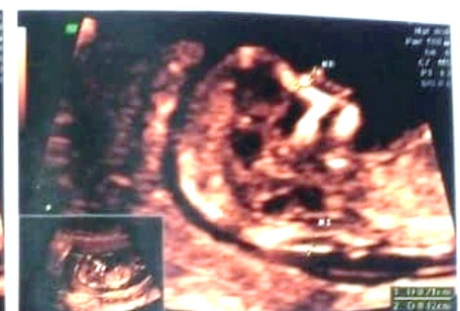

Page 1

EX:

45030-24-02-27-23

Sonographer:





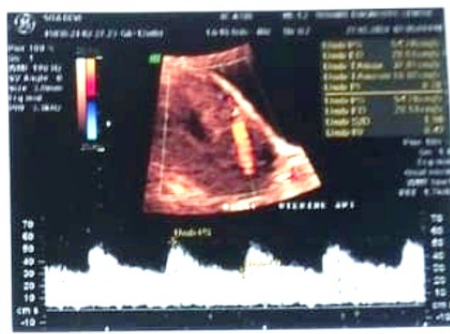

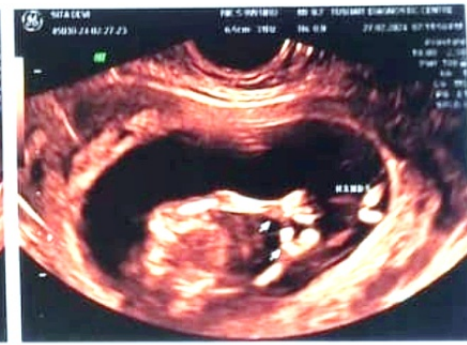

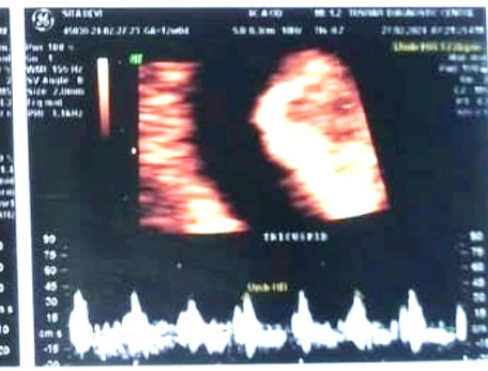

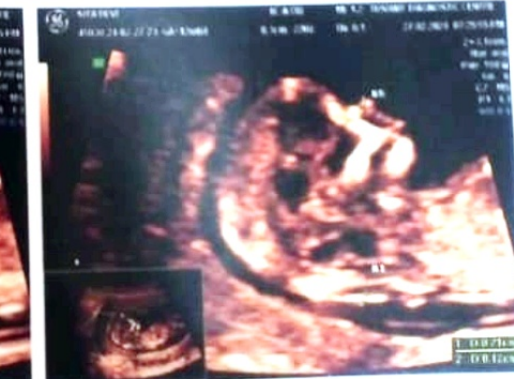

भारत सरकार

Government of India



Aadhaar No. Issued 27/03/2015



सीता देवी

Sita Devi

जन्म तिथि/DOB: 15/07/1995

महिला/ FEMALE

आधार पहचान का प्रमाण है, नागरिकता या जन्मतिथि का नहीं।
इसका उपयोग सत्यापन (ऑनलाइन प्रमाणीकरण या क्यूआर कोड/
ऑफलाइन एक्सएमएल की स्कैनिंग) के साथ किया जाना चाहिए।

**Aadhaar is proof of identity, not of citizenship
or date of birth. It should be used with verification (online
authentication, or scanning of QR code / offline XML)**

9908 2105 8492

मेरा आधार, मेरी पहचान



भारतीय विशिष्ट पहचान प्राधिकरण

Unique Identification Authority of India

पता

कन्हैया लाल, वार्ड नो २९ निम्बर सेखर किराना स्टोर, सिंधी
कोलोनी, नर्मदापुरम, ग्वालटोली, होशंगाबाद, होशंगाबाद,
नर्मदापुरम,
मध्य प्रदेश - 461001

Address:

Kanhaiya Lal, Ward no 29 near sekhar kirana
store, Sindhi colony, Narmadapuram,
Gwaltoli, Hoshangabad, PO: Hoshangabad,
DIST: Narmadapuram,
Madhya Pradesh - 461001



9908 2105 8492

VID : 9160 2605 7596 4633



1947



help@uidai.gov.in



www.uidai.gov.in