

ANAND HEALTH CENTRE

KAGHZI MOHALLA, OLD JAIL ROAD
BIHARSHARIF, BIHAR

ENDOSCOPY

Patient Name : SHUSHILA DEVI

Age/Gender : 55/Female

Date : 26/02/2024

Referred By : BMIMS PAWAPURI

Unit No :



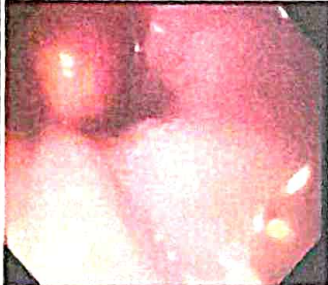

MEDICATIONS : Topical xylocaine Viscous (2%).

PROCEDURE : Esophago-Gastro-Duodenoscopy.

INSTRUMENT : Olympus Video-Endoscopy.

Esophagus : A Small rounded polypoid growth at GE Junction.

CARDIA : GE Jn. is at 38 cm.

STOMACH :

FUNDUS : A Growth with irregular surface present. Multiple biopsy taken.

BODY : Normal.

ANTRUM : Normal.

PYLORUS : Normal.

DUODENUM :

1st Part : Normal.

2nd Part : Normal.

IMPRESSION : GASTRO ESOPHAGEAL CA?
ADV - CECT OF THORAX & UPPER ABDOMEN



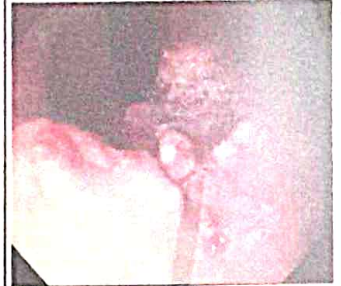

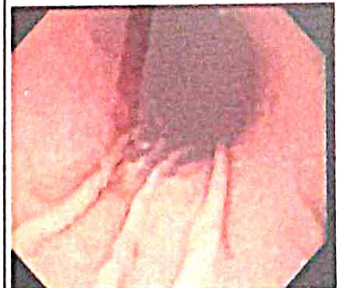

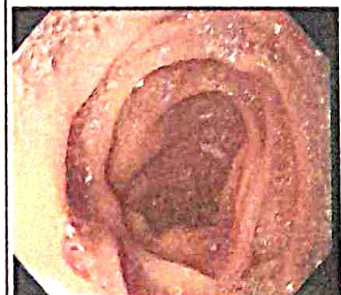

A. Anand
DR. ABHISHEK ANAND
MD, MEDICINE
GASTROENTEROLOGIST