

ANAND HEALTH CENTRE

KAGHZI MOHALLA, OLD JAIL ROAD
BIHARSHARIF, BIHAR

ENDOSCOPY

Date : 02/03/2024

Patient Name : CHINTA DEVI
Referred By : DR SANTOSH KUMAR

Age/Gender : 50/Female
Unit No :



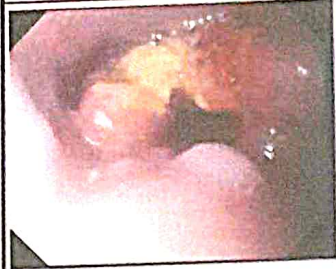

MEDICATIONS : Topical xylocaine Viscous (2%).

PROCEDURE : Esophago-Gastro-Duodenoscopy.

INSTRUMENT : Olympus Video-Endoscopy.

Esophagus : There is growth with irregular surface area present 22-24 cm from incisor teeth. Scope could not pass beyond this. Multiple biopsy taken.

STOMACH :

FUNDUS : Not seen.

BODY : Not seen.

ANTRUM :Not seen.

PYLORUS : Not seen.

DUODENUM :

1st Part : Not seen.

2nd Part : Not seen.

IMPRESSION : CA ESOPHAGUS ?.
ADV - CECT OF THOREX & UPPER ABDOMEN.



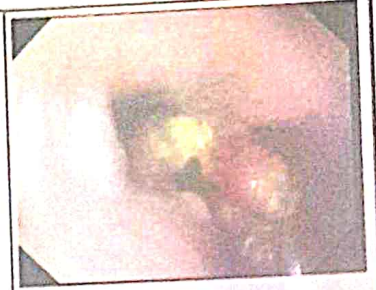

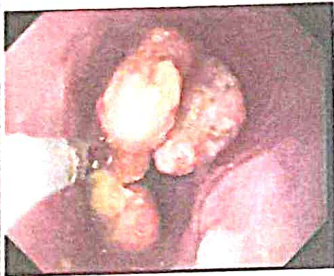

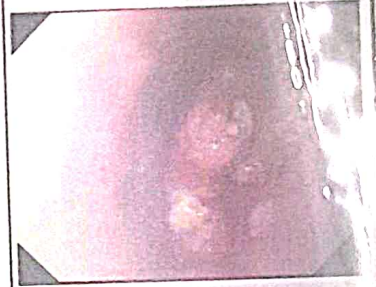

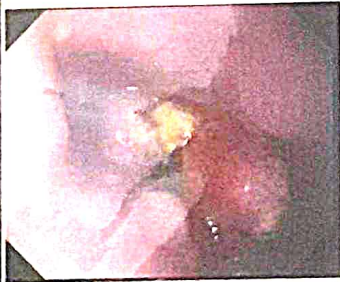

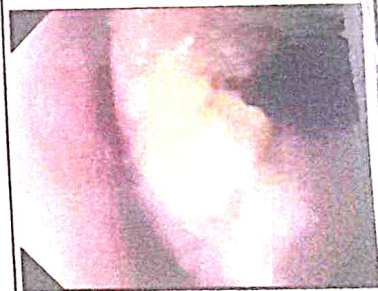

DR. ABHISHEK ANAND
MD, MEDICINE
GASTROENTEROLOGIST