



PID : 102402445
KID : 20241639
Pat. Name : Mrs. PAWAR EKTA - 32 Year / Female
Ref. By : Dr.DEO RAHUL



Registered : 17/Feb/24 02:50PM
Reported : 17/Feb/24 05:35PM
Printed : 17/Feb/2024 5:35PM
Lab / Hosp. : KDC

NT SCAN

LMP: 21/11/2023

Uterus is anteverted bulky & gravid.
Single well-defined round shaped gestational sac is seen within the uterine cavity, with good surrounding chorio decidual reaction.
Single live embryo and yolk sac are noted.

CRL- 68.7 mm - 13 weeks and 1 days ✓
BPD - 21.6 mm - 13 weeks and 4 days ✓

Gestational age by LMP is 12 weeks and 4 days ✓
Cardiac activity is well seen. FHR - 153 BPM ✓

Nuchal translucency is 1.3 mm. ✓
Nasal bone is seen.

Ductus venosus- Normal waveform is noted.
TR- absent.

Right uterine artery PI- 2.16 → ↓ 1
Left uterine artery PI- 2.21 → ↓ 1

No subchorionic hemorrhage is noted.
Cervical length is normal (3.2 cm) and internal OS is closed. Both adnexae are clear.

EDD: 22/8/2024

IMPRESSION:

Gravid uterus with a single live fetus of gestational age 13 weeks and 2 days.

Adv: Anomaly scan at 18 to 20 weeks.

I declare that while conducting ultrasonography, have neither detected nor disclosed the sex of the fetuses to anybody in any manner.

Disclaimer: The visualization of fetal anatomy depends upon fetal position at the time of examination, amount of amniotic fluid, gestational age and maternal abdominal wall thickness. So it is not possible to detect all congenital anomalies at the same time. Few congenital anomalies cannot be detected by sonographic examination.

Checked By :



Page 1 of 2

DR RAVINDRA PHULARI
MBBS, DNB
CONSULTANT RADIOLOGIST



KAMAL DIAGNOCARE

MRS EKTA PAWAR, GA=12w4d, F

17/02/2024 03:51:22 PM



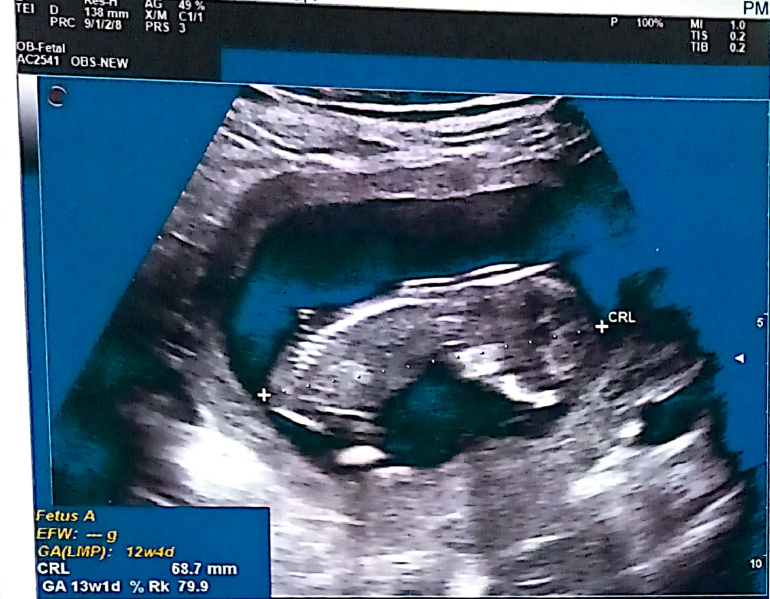

MRS EKTA PAWAR, GA=12w4d, F

17/02/2024 03:51:49 PM



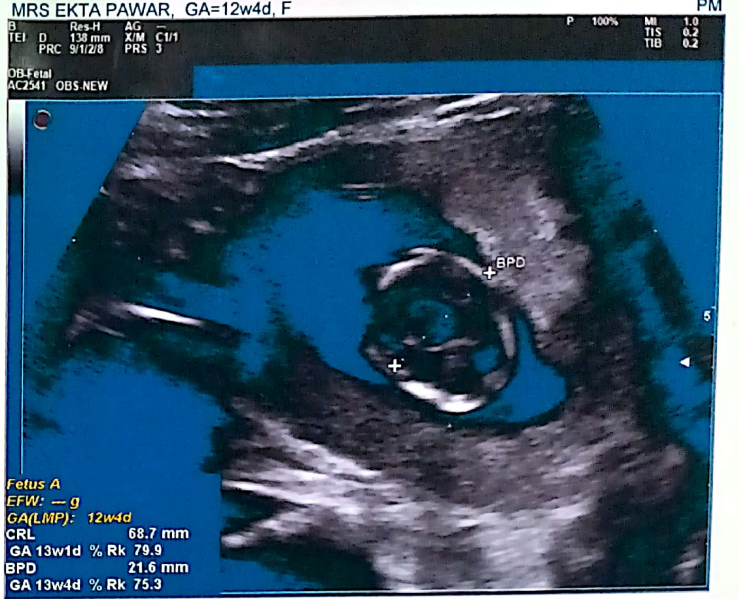

MRS EKTA PAWAR, GA=12w4d, F

17/02/2024 03:52:16 PM

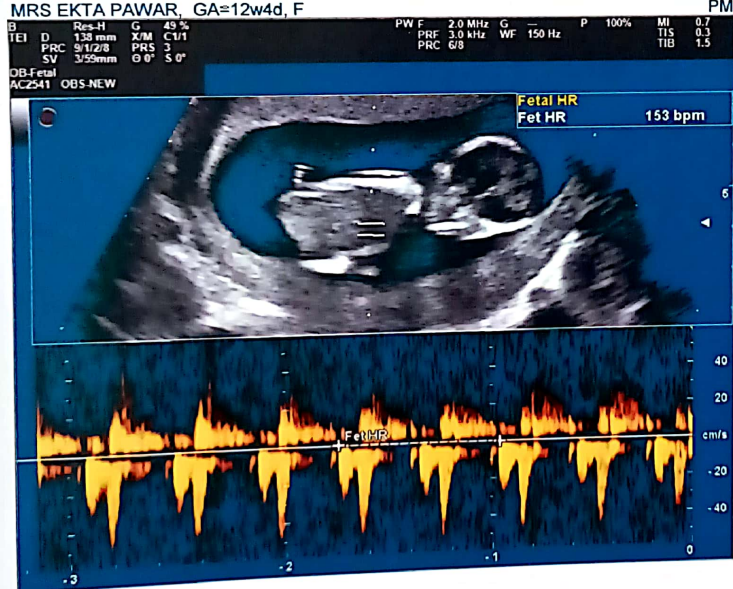

MRS EKTA PAWAR, GA=12w4d, F

17/02/2024 03:54:41 PM



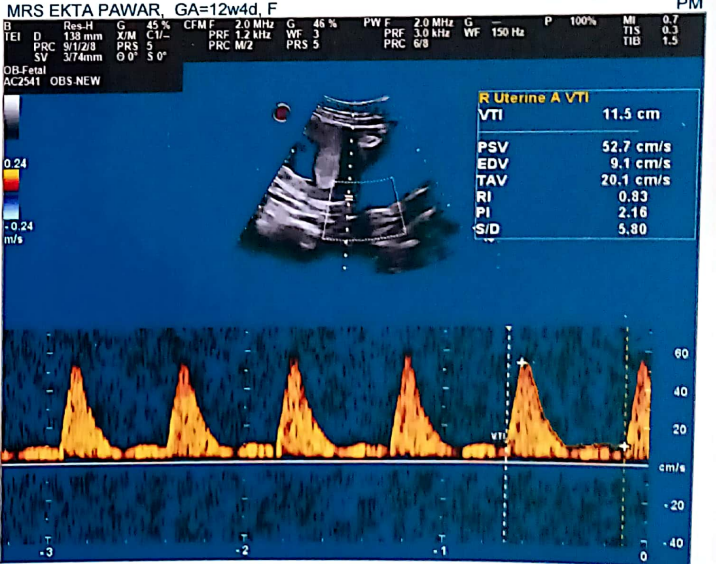

17/02/2024 03:55:12 PM



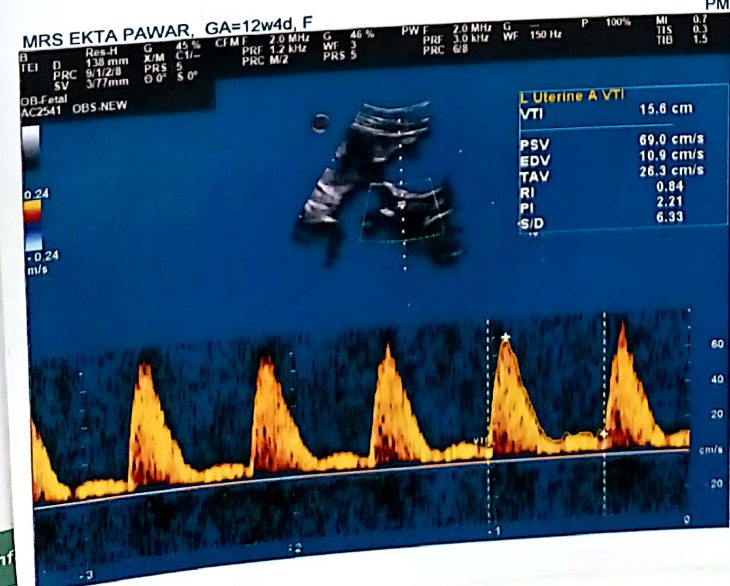

MRS EKTA PAWAR, GA=12w4d, F

17/02/2024 03:56:08 PM

