

TUSHAR DIAGNOSTIC CENTRE

Reg. No.- MP/PCPNDT/HBD/2023/55
Dr. Rahul Potpose MBBS, DMRD (Radiologist)
Reg.No.- M.P 17248

Near Meena Fracture Hospital Con-07574466100.7693000777.9826969592

NAME- MRS VINITA GOSWAMI W/O MR YOGESH JI
REFERRED BY- DR BINDHU JOSEPH MA'AM

AGE- 31Y/F
DATE- 06/03/2024

NT SCAN

LMP : 08/12/2023	LMP GA : 12 Weeks 5days
FDD(LMP) : 13/09/2024	AUA : 13 weeks 1days
FDD(AUA) : 10/09/2024	

SINGLE LIVE INTRAUTERINE FETUS IS SEEN.
FETAL CARDIAC ACTIVITY IS REGULAR (FHR-166BPM).
BODY MOVEMENTS ARE OBSERVED NORMALLY.
INTRAOCULAR LENSES VISUALIZED BILATERALLY.
FETAL UPPER & LOWER LIMBS VISUALIZED.
PLACENTA IS NOTED ON ANTERIOR WALL. INFERIOR EDGE IS SEEN REACHING
UP TO INTERNAL OS (LOW LYING PLACENTA).
CERVIX IS NORMAL IN LENGTH (3.5CM). CERVICAL CANAL IS UNDILATED.

• CRL	67mm
• NT	1.2mm

	PSV(cm/s)	P.I.	R.I.
Right uterine artery	46.6	1.01	0.61
Left uterine artery	89.1	1.39	0.70

MEAN UTERINE ARTERY PI: 1.19 (13TH PERCENTILE) NORMAL FOR GESTATIONAL AGE.

NORMAL FORWARD FLOW IS NOTED ON DUCTUS VENOSUS DOPPLER. NO DEFINITE REVERSAL OF 'A' WAVE IS NOTED.

NO SIGNIFICANT TRICUSPID REGURGITATION NOTED.

NORMALLY OSSIFIED NASAL BONE IS VISUALIZED. PRE MAXILLARY TRIANGLE IS VISUALIZED.

NASAL BONE LENGTH ~ 2.2MM.

[IMPRESSION]:

- SINGLE LIVE INTRAUTERINE FETUS CORRESPONDING TO 13 WEEKS 1 DAY OF GESTATIONAL AGE.
- NT- 1.2MM.
- LOW LYING PLACENTA. SUGGESTED FOLLOW UP.

(SUGGESTED ANOMALY SCAN FOR DETAILED FETAL ASSESSMENT)

Declaration: I DR RAHUL POTPOSE, have neither detected nor disclosed the sex of the fetus to the patient or to any body else in any manner while performing ultrasound examination of the patient Mrs. VINITA GOSWAMI.

(Note: This report is not valid for medico legal purposes)


DR. RAHUL POTPOSE
MBBS, DMRD

Ultrasound Report

Page 1

PATIENT
Name:
ID:
Birth Date:
Sex:

VINITA GOSWAMI
45030 24 03 06 26
F

EXAM

Accession #:
Exam Date: 06/03/2024
Exam Type:
Sonographer:





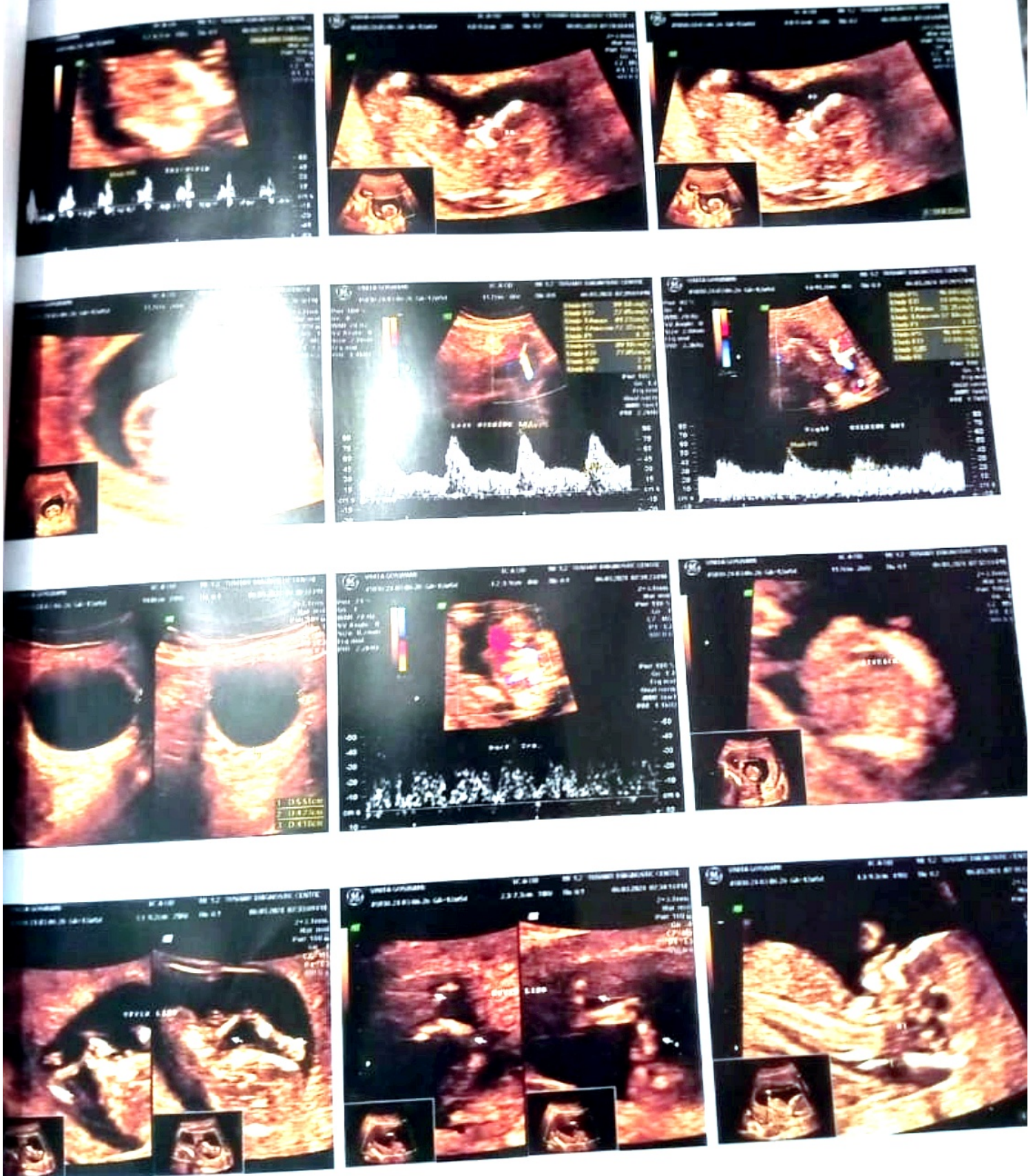

भारत सरकार
Government of India

भारतीय विशिष्ट पहचान प्राधिकरण
Unique Identification Authority of India

ममांकन क्रम/ Enrolment No.: 0649/90300/01335

Download Date: 02/12/2020

To
विनीता गोस्वामी
Vinita Goswami
C/O Yogesh Puri Goswami
202
Shanti Nagar
Hoshangabad
Hoshangabad
Hoshangabad Madhya Pradesh - 461001
8770621895

Issue Date: 24/1/2020

Signature valid



आपका आधार क्रमांक / Your Aadhaar No. :

4801 4908 5439

VID : 9113 9633 4083 3041

मेरा आधार, मेरी पहचान



भारत सरकार
Government of India



Download Date: 02/12/2020



विनीता गोस्वामी
Vinita Goswami
जन्म तिथि/DOB: 18/03/1992
महिल/ FEMALE

Issue Date: 24/1/2020

4801 4908 5439

VID : 9113 9633 4083 3041

मेरा आधार, मेरी पहचान

Page 2

Assessment •

Team Date: 10/13/2018

Form Type

Songrapher

2.

the

UNIVERSITY OF CALIFORNIA

Date _____

1



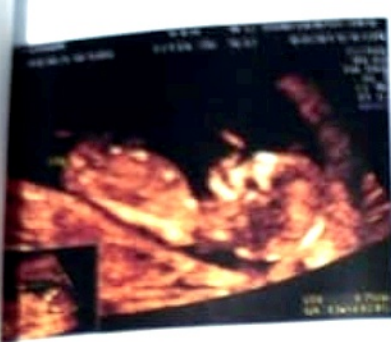

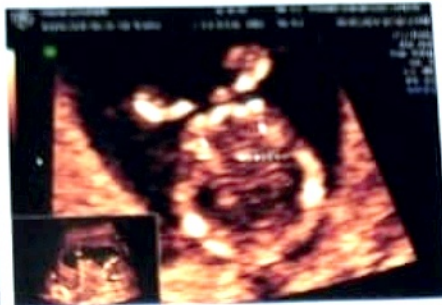

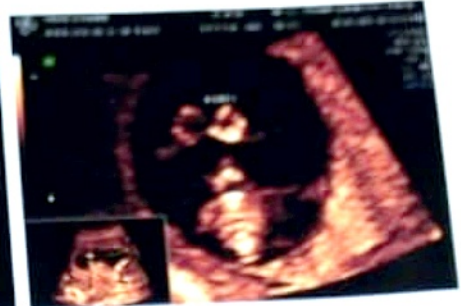

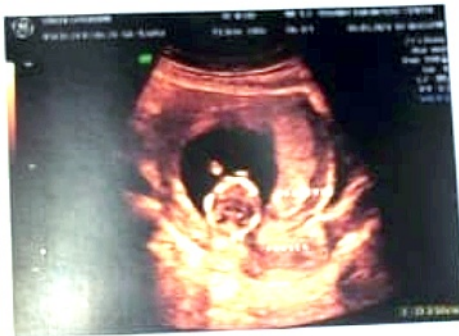

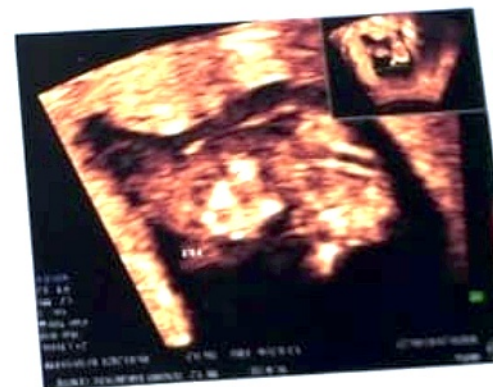

Ultrasound Report

EXAM

Accession #:

Exam Date:

Exam Type:

Sonographer:

06/03/2024

: x@

th Date:

3

45030-24-03-06-27

vinta

me:

ENT

Ultrasound Report

Page 1

PATIENT

Name: vinita
ID: 45030-24-03-06-27
Birth Date:
Sex: F

EXAM

Accession #:
Exam Date: 06/03/2024
Exam Type:
Sonographer:



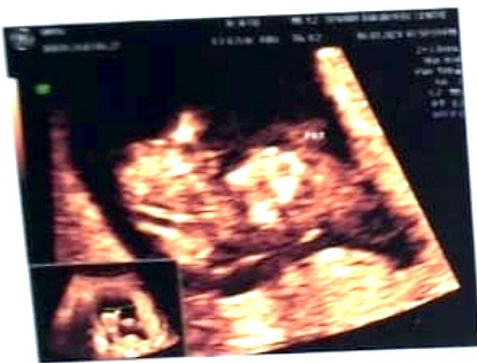

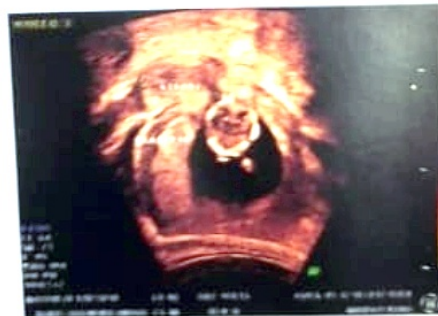

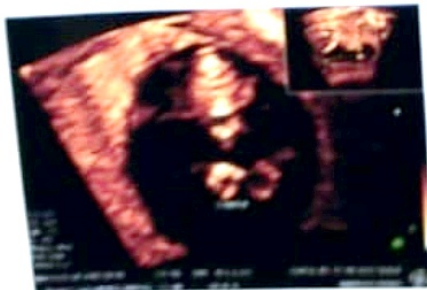

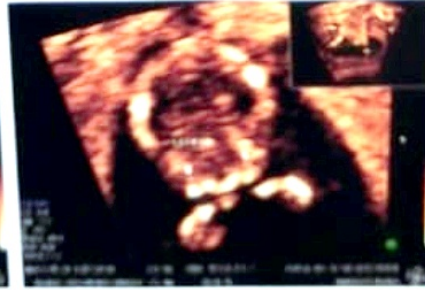

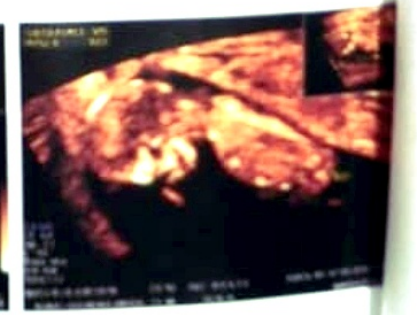

Accession #
Exam Date
Exam Type
Sonographer

Accession #
Exam Date
Exam Type
Sonographer