

PHILIPS		Model: 1110		Date: 14-02-2024	
Patient Name: [Blank]		Age: [Blank]		Sex: [Blank]	
Ref: [Blank]		Examination: [Blank]		Technique: [Blank]	
Exposure: [Blank]		kVp: [Blank]		mAs: [Blank]	
Filter: [Blank]		Collimation: [Blank]		Focal Spot: [Blank]	
SID: [Blank]		R/L: [Blank]		Part: [Blank]	
Technician: [Blank]		Radiologist: [Blank]		Printer: [Blank]	



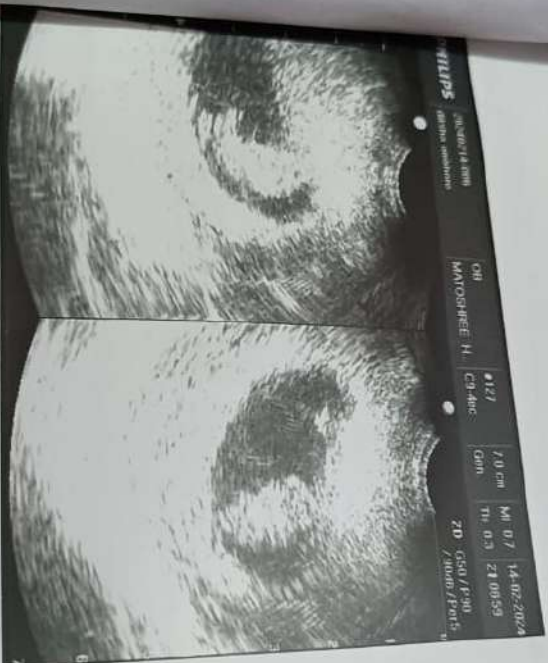

SENT दिनांक :

मार्फत जाहीरनामा यांची

मार्फत जाहीरनामा देणारे मार्फत जाहीरनामा देणारे

ने निवडनामाची नोंदी. खासतऱ्यात ने निवडनामाची नोंदी. खासतऱ्यात

याची माफी इतर नोंदी. यासाठी म याची माफी इतर नोंदी. यासाठी म

मार्फत जाहीरनामा देणारे मार्फत जाहीरनामा देणारे

Image scanning) declar

atus to any body in

Signature with sta

Di

ONE TO BE H

कुटुंब कल्याण

सक्रिया केंद्र

सामान्य

नेशफो सेंटर

नव निवारण केंद्र

Handwritten signatures and text in Marathi, including 'कुटुंब कल्याण' and 'नेशफो सेंटर'.

MATOSHREE HOSPITAL MATERNITY HOME AND MULTISPECIALITY HOSPITAL

Plot No. 25, B Sector, N-4, Cidco, Aurangabad
Contact No.:- 0240 2484470

Patient Name : **DIKSHA AMBHORE**
Examined By : **DR R P CHAVAN**

DT-14/2/2024

Age -29yrs sex : F
Examination :..

OBSTETRIC SONOGRAPHY -

Fetal position: not applicable

Fetal pole seen.

Yolk sac seen.

Fetal cardiac activity appreciated.

Gestational sac seen.

Internal-os is closed.

Cervical length=32mm

Fetal Parameter;

CRL	1.99cm	8weeks	4days
GS	cm	weeks	days

LMP	14/12/2023		
GA by LMP	8week 6days	GA by present USG	8WEEKS 4DAYS
EDD by LMP	19/ 9/2024	EDD by present USG	21/09/2024

IMPRESSION-A SINGLE LIVE INTRAUTERINE PREGNANCY OF 8 WEEKS 4 DAYS

Dr. Ratnakar P. Chavan

DR. R. P. CHAVAN
R. No. 910320
R. NO. 91032





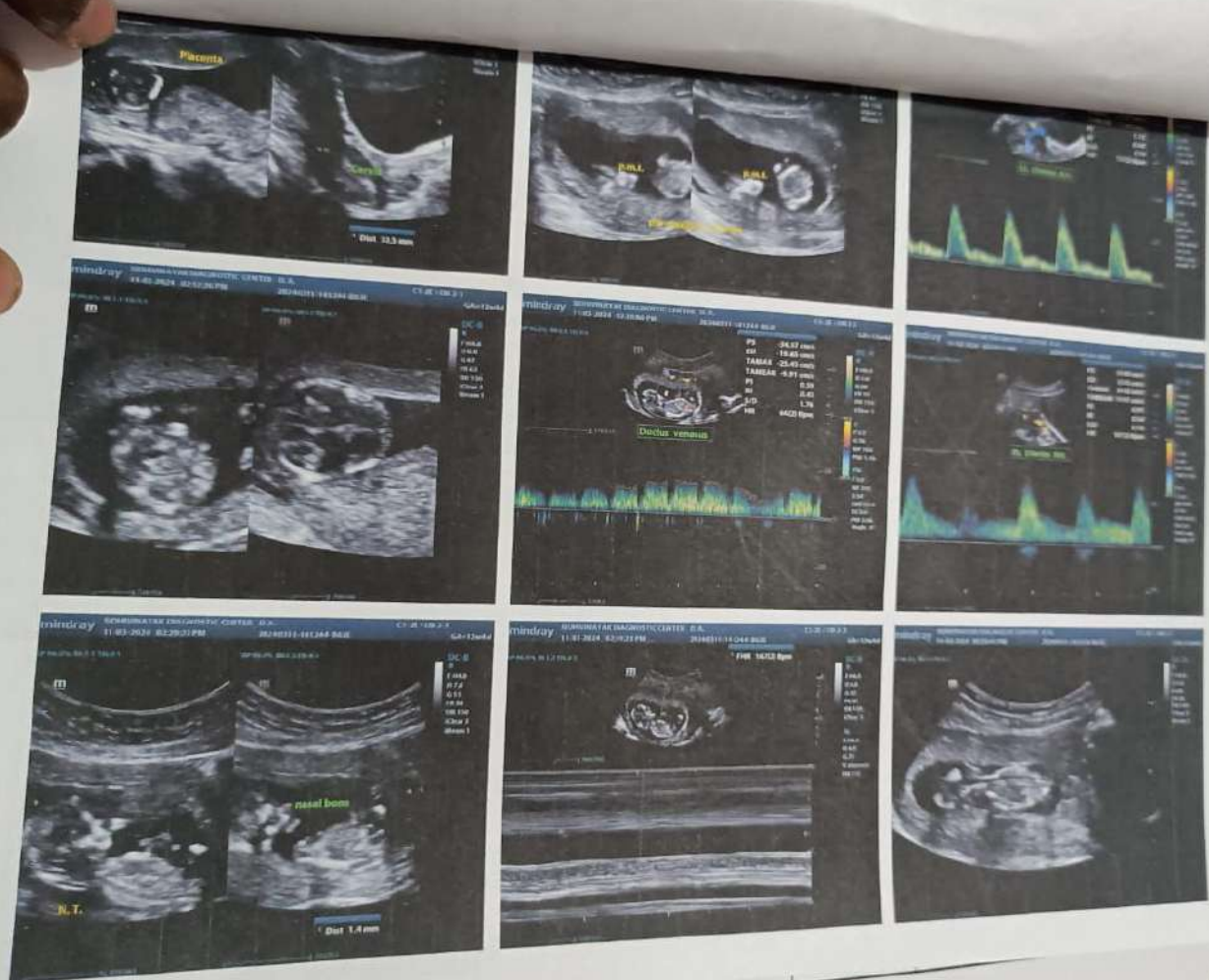

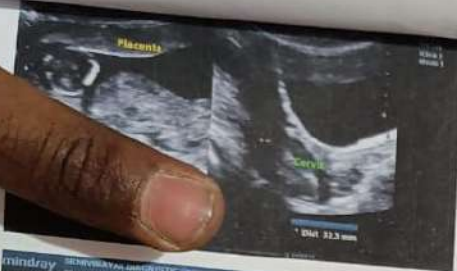

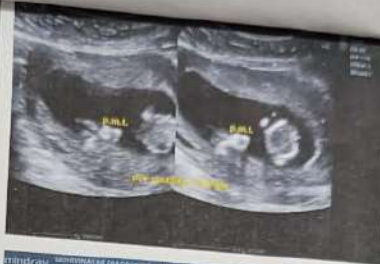

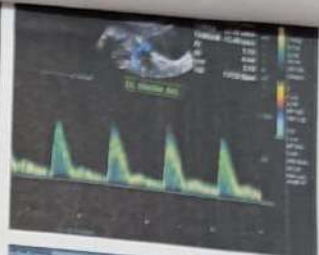

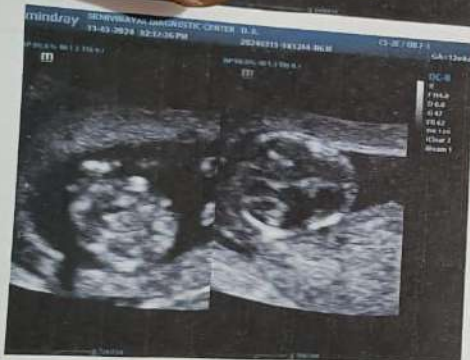

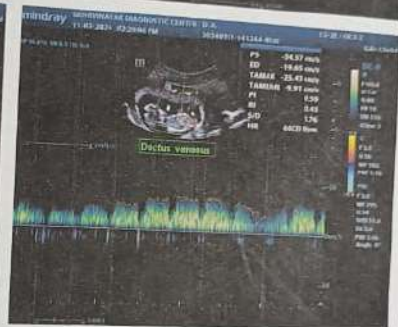

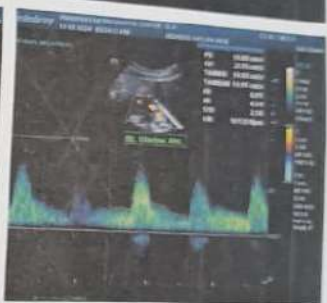

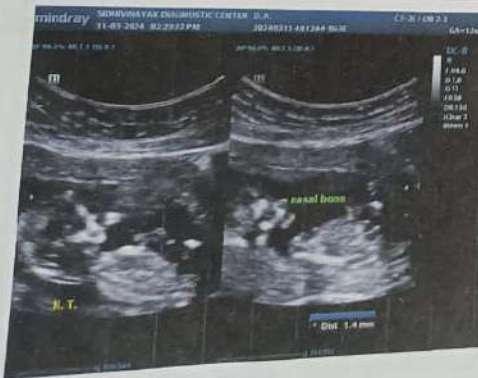

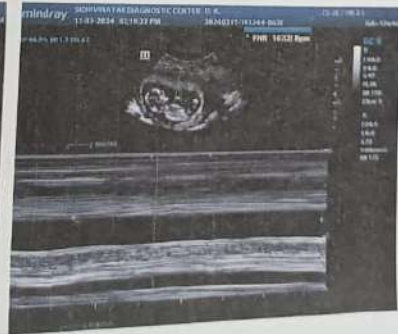

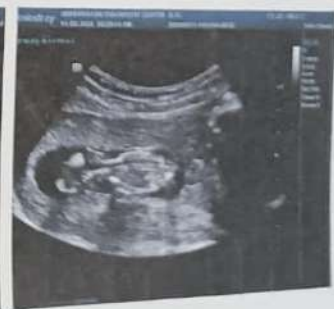

SIDDHIVINAYAK DIAGNOSTIC CENTER

SHOP NO. 4, PLOT NO. 5, N-2 CIDCO, BESIDES CHATE SCHOOL, A' BAD

Name - Mrs Diksha Ambhore

Date - 09/03/2024

Age - 29 years

Ref. by - Dr. R. Chavan Sir MBBS, DGO.

U.S.G. OBSTRETIC (N. T. SCAN)

L.M.P. - 14/12/2023, gest. age - 12 wks 4 d. E.D.D. by L.M.P. - 19/09/24

Single live intrauterine foetus of

Crown rump length - 58.5 mms - 12 weeks 3 days.

E.D.D. - 20/09/2024.

Foetal movements & cardiac activity seen. F.H.R. - 168 b/min.

Placenta - Anterior, upper segment, grade 1.

Nasal bone seen, nuchal translucency - 1.4 mms.

Skull bone, stomach bubble, limb movements seen.

Ductus venosus flow pattern is normal.

Cervix - 32 mms, adequate.

Internal os - closed.

Maternal uterine arteries Doppler - within normal limits, values given below

Rt. Ut. A-P.I.-0.91, R.I.-0.54, S/D-2.1 Lt. Ut. A-P.I.-1.15, R.I.-0.68, S/D-3.1

OPINION - SINGLE LIVE INTRAUTERINE FOETUS OF 12 WEEKS 3 DAYS.

Thanks.

Anomaly scan at 21 to 23 weeks of pregnancy.

Handwritten signature

Dr. Harish Kafankar

MBBS, D.M.R.U.

Reg. No. 20010207