

Authorised Medical Officer:  
Dept. of Space, Govt. of India (ISRO), Bhopal  
Central Govt. Employees  
Ph.: 0755-2625735, 0755-4009645  
Mob: 9425019859 (Only Whatsapp)



Dr. Lekha Sushil

M.B.B.S, M.D. Physician (CIS), PGDMCH  
Ex. Medical Officer, Asha Niketan & Devmata Hospital  
Reg. No. M.C.I. 12850, M.P. State Reg. No. 14467  
Gynecologist & Physician

Name Ms. Swati ..... Age: 20yrs ..... Date: 11/3/2024

1:30 PM

Temp. ....

- 2022gms/ Weight 54.6kg  
SP3 - 981

## Visit

1st 11/3/2024

ANC i Pr L8CS

PS-100/mmHg

2nd 20/3/2024

B.P 110/mmHg

177

No wt gain: 1420g

LMP - 12/10/23  
FDD - 19/10/24

Adv. foetal  
abst scans  
r Obst Ults  
so no Oligohyd

P/A - Ut 18-20 wks  
FHS  $\oplus$

No wt gain 14200gms

• T Arginine  
100 x 10

Yucca SR sachet

100 x 10

Threptos 1/2 RD daily

3-4 -

3-4 daily

Rest ab all

COP  
HbA1C  
FBG  
Urine - S

FOR BOOKING CALL - 0755-2625735

MON, TUE, WED (ONLY 11.00 AM - 2.00 PM) THU, FRI (ONLY 05.00 PM - 8.00 PM)

Sunday  
Closed

Clinic : Shop No. 81, Satelite plaza, By Pass Road, Ayodhya Nagar, Bhopal (M.P.)  
Emergency : Muskan Hospital Ayodhya By pass Road, Bhopal P.: 0755-2611802  
Roshan Hospital Near Bijli Colony, Govind Garden, Raisen Road, Bhopal. Ph.: 0755-2784148

रविवार  
अवकाश

No Replacement of Medicine Please



# SAMYAK ULTRASONOGRAPHY CLINIC

Shop No. 5, 3-B, Ground Floor, Govind Garden, Near Kerala Stores, Raisen Road, Bhopal  
PHONE +918889759269, +917389183820, 0755-4256444

PATIENT'S Name- MRS. SWATI

Age- 30/F

Referred By-DR.LEKHA SUSHIL(MD)

Date-12/03/2024

## LEVEL II FETAL SCAN

The real time, B mode, gray scale sonography of the gravid uterus was performed.  
There is a single, live, intruterine gestation.

### MATERNAL :

Cervix measured 3cms in lenght .

Internal os is closed

No fluid is seen in the cervical canal.

### BIOMETRY :

L.M.P. :12/10/2023  
Gestational Age : 21 wks 5 days  
E.D.D. :18/07/2024

FOETUS 1			
	Meas. in mms	Age Wks/Dys	
BPD	49 mm	21	wks 0 days
HC	186 mm	21	wks 0 days
AC	168 mm	21	wks 6 days
FL	36 mm	21	wks 4 days
HUMERUS	34 mm	21	wks 5 days
FIBULA	Normal		
TIBIA	Normal		
RADIUS	Normal		
ULNA	Normal		
EFW	438 gms		
AVG AGE	21Wks 5 days		
FHR	148B/M		

### SURVEY

Presentation- Cephalic

Placenta -Posterior grade-2(Away From Os)

Liquor -Adequate

Umbilical Cord - 3 vessel Cord seen.

Fetal Activity present

Cardiac activity present

## ANEUPLOIDY MARKERS

Nasal Bone seen.  
Nuchal Fold : 4.2mm

## FOETAL ANATOMY :

### **HEAD**

Midline falx seen.  
Both lateral ventricles appeared normal.  
Posterior fossa appeared normal.  
Both lateral ventricles is measures 5.2mm  
Cisterna magna is measures 5mm.  
The cerebellum is normal  
Corpus Callosum is seen.

### **NECK**

Fetal neck appeared normal

### **SPINE**

Entire spine is visualised in longitudinal and transverse axis.  
The vertebrae and spinal canal appear normal.

### **FACE :**

Foetal face seen in coronal and profile views.  
Both orbits, nose and mouth appear normal.

### **THORAX :**

The heart appears in mid position.  
Normal cardiac situs.  
The four chamber view is normal.  
The out flow tract appeared normal.  
Both lungs seen.  
No evidence of pleural or pericardial effusion.  
No evidence of SOL in the thorax.

### **ABDOMEN :**

Abdominal situs appeared normal.  
Stomach, both kidneys and bladder are normal.  
The portal vein is normal.  
No evidence of ascites. No abdominal wall defect.

### **EXTREMITIES :**

All fetal long bones visualized and appear normal for the period - c

# SAMYAK ULTRASONOGRAPHY CLINIC

Shop No. 5, 3-B, Ground Floor, Govind Garden, Near Kerala Stores, Raisen Road, Bhopal  
PHONE +918889759269, +917389183820, 0755-4256444

## FOETAL DOPPLER

BILATERAL MATERNAL UTERINE ARTERIES PI IS NORMAL

Right Ut Art PI- 0.96 , Left Ut Art PI-1

Average Uterine PI -0.98

## IMPRESSION:

- THERE IS SINGLE, LIVE, INTRAUTERINE GESTATION OF 21 WKS 5 DAYS
- NO FOETAL ANOMALIES ARE SEEN.
- U/S E.D.D-18/07/2024
- This report does not include 2D fetal echo (Foetal echo cardiography is advised for detailed fetal cardiac evaluation)

  
DR ROOPVARSHA JAIN  
CONSULTANT RADIOLOGIST  
REG.NO.10148

While conducting ultrasonography on mrs. SWATI I have neither detected nor disclosed that sex of her fetus to anybody in any manner.

  
DR ROOPVARSHA JAIN  
CONSULTANT RADIOLOGIST REG.NO.10148

## Please note the limitations of Obstetric Ultrasound Scanning

- Scanning of the foetal anatomy can be affected by various factors like maternal abdominal wall thickness & tissue echogenicity, scars, fetal lie, amniotic fluid volume, fetal gestation and other factors.
- Therefore all the anomalies may not be necessarily detected.
- A "Normal" scan of the fetus does not mean that the fetus will be normal at birth as the fetus is developing all the time.
- This report does not include 2D foetal echo.

320501SU0-24-03-12-4 swati

Exam Date: 12.03.2024 1:11:51 PM



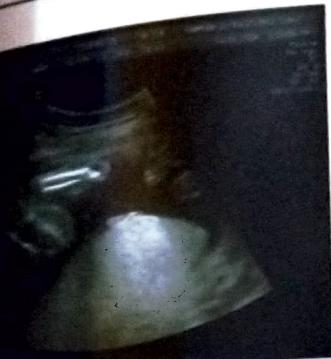

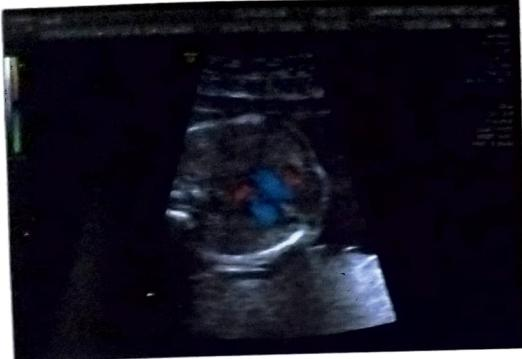

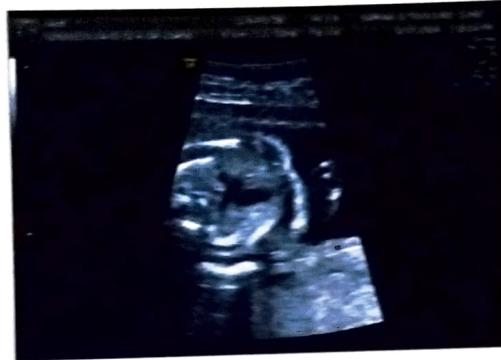

320501SU0-24-03-12-4 swati

Exam Date: 12.03.2024 1:11:51 PM



