

**Mrs. SHITAL RAHUL JAMODKAR / D21702 / 15/03/2024 / Visit No 1**

**Fetal Anatomy**

Head: normal, Neck: normal, Spine: normal, Face: normal, Thorax: normal, Heart: normal, Abdomen: normal, KUB: normal, Extremities: normal

**Head**: Both lateral ventricles seen. Intracranial translucency appeared normal.

**Face**: Orbita and Premaxillary triangle seen

**Heart**: Heart - Two inflows and outflows imaged in colour

**Impression**

INTRAUTERINE GESTATION CORRESPONDING TO A GESTATIONAL AGE OF 13 WEEKS 6 DAYS

GESTATIONAL AGE ASSIGNED AS PER LMP

PLACENTA - ANTERIOR NOT LOW LYING.

LIQUOR - NORMAL

NO MAJOR STRUCTURAL CONGENITAL ANOMALY NOTED FOR THE PERIOD OF GESTATION.

MATERNAL - BILATERAL MEAN UTERINE ARTERY FLOW NORMAL

**SUGGESTED**

1. QUADRUPLE MARKER FOR SCREENING FOR DOWNS SYNDROME AT 15 WEEKS.
2. DETAILED ANOMALY SCAN AT 20-22 WEEKS.

(Please bring referral letter.)

**DECLARATION** - I declare that while conducting ultrasonography / image scanning, I have neither detected nor disclosed the sex of the fetus to anybody in any manner. All congenital anomalies and genetic conditions may not be detected on ultrasonography due to limitations like fetal position, amount of liquor, previous scars, Small VSDs, late appearance of few anomalies and structures that are not part of routine imaging protocol. Detailed fetal echo not included in this scan.

DR. JAGRUTI BHUSHAN MURKEY  
DNB, DGO, FCPS, DFP, MBBS  
CONSULTANT FETAL MEDICINE SPECIALIST  
FETAL MEDICINE & IVF UNIT, D21702  
REU 44, 4th FLOOR, DDA NATIONWIDE PARK, NEW DELHI-110051  
DAFFODILS NAHEENKAR PATH, NEW DELHI-110051

DR JAGRUTI MURKEY DNB DGO MBBS  
CONSULTANT FETAL MEDICINE SPECIALIST



tender loving care....

<b>Patient name</b>	Mrs. SHITAL RAHUL JAMODKAR	<b>Age/Sex</b>	28 Years / Female
<b>Patient ID</b>	D21702	<b>Visit No</b>	1
<b>Referred by</b>	Dr. KARUNA MURKEY	<b>Visit Date</b>	15/03/2024
<b>LMP Date</b>	09/12/2023 LMP EDD: 14/09/2024 [13W 6D]		

## OB - First Trimester Scan Report

### Indication(s)

#### FIRST TRIMESTER NUCHAL TRANSLUCENCY AND ANOMALY SCAN

Real time B-mode ultrasonography of gravid uterus done

Route: Transabdominal

Single intrauterine gestation

### Maternal

Cervix measured 3.20 cms in length.

Right uterine PI : 1.

Left uterine PI : 1.1.

### Fetus

#### Survey

Placenta	: Anterior not low lying.
Liquor	: Normal
Umbilical cord	: Two arteries and one vein
Fetal activity	: Fetal activity present
Cardiac activity	: Cardiac activity present Fetal heart rate - 147 bpm

#### Biometry(Mediscan, Hadlock)



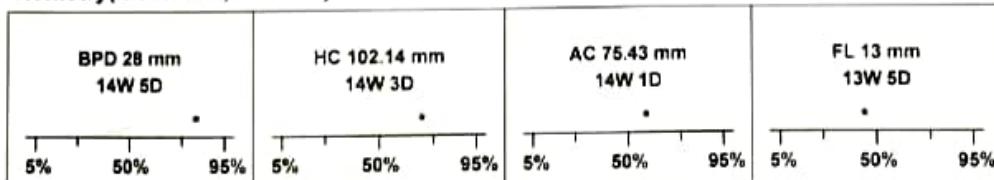

CRL - 86 mm(>14W 1D)

#### Aneuploidy Markers

Nasal Bone : seen

Nuchal translucency : 1.7 mm Normal.

Ductus venosus : normal flow.

Tricuspid regurgitation : No evidence of tricuspid regurgitation..