



AURANGABAD DIAGNOSTIC CENTER

- Sonography • Fetal Radiology
 - Colour Doppler
 - Anomaly Scan • 3D/4D
 - Fetal Echo
 - Digital X-rays & Procedures
- TIMING:** 9:00 AM to 9:00 PM Monday To Saturday

Patient name	Mrs. BHAGYASHRI SHIRSATH	Age/Sex	22 Years / Female
Patient ID	V/SX200479-24-03-16-8	Visit no	1
Referred by	Dr. SHAMLEE SARODE	Visit date	16/03/2024
LMP date	08/12/2023, LMP EDD: 13/09/2024(14W 1D) | C-EDD: 12/09/2024(14W 2D)		

OB - First Trimester Scan Report

Real time B-mode ultrasonography of gravid uterus done.
Route: Transabdominal
Single intrauterine gestation

Maternal
Cervix measured 3.21 cm in length.
INTERNAL OS CLOSE.

Right Uterine	1.28	—●— (33%)
Left Uterine	1.22	—●— (27%)
Mean PI	1.25	—●— (30%)

Fetus

Survey
PLACENTA: ANTERIOR, LOW LYING REACHING UP TO OS, BAND LIKE STRUCTURE ALONG LOWER MARGIN OF PLACENTA
AVORS CIRCUMVALLATE PLACENTA.

liquor - Normal
eta activity present
cardiac activity present
eta heart rate - 153 bpm
ometry(Hadlock, Unit: mm)

:RL	83.2, 14W 2D	—●— (50%)
PD	28.5, 14W 6D	—●— (71%)
C	59, 14W 1D	—●— (45%)
C	75.1, 14W 1D	—●— (47%)
C	15.3, 14W 3D	—●— (54%)

troupholy Markers

isaal Bone : SEEN ✓
ichal translucency : 1.4 mm NORMAL ✓
clus venosus : Normal flow ✓
cuspid regurgitation : NO TR. ✓

tal Anatomy

ression

uterine gestation corresponding to a gestational age of 14 Weeks 2 Days
ational age assigned as per biometry (CRL)
istruat age 14 Weeks 1 Day
orrected EDD 12-09-2024
iquor - Normal

discaliner: Follow up anomaly scan evaluation and double marker test correlation
discaliner: I declare that while conducting the USG on patient I have neither detected nor disclosed the sex of foetus in any way.

Dr. Amit K. Ingle
Consultant Radiologist

Dr. Neha R. Madle
Consultant Radiologist

Dr. Anup G. Chahvade
Consultant Radiologist

Police Wall Fare Complex, Beside Police Petrol Pump, MGM-TV Center Road, N-10 CIDCO,
Chhatrapati Sambhaji Nagar (Aurangabad), Ph.: 0240-2951501 / 2382255 / 9730556587

an 10 mg
4 cut
x

SAAROGYAM WOMEN & CHILDREN CARE HOSPITAL

NO.9,TV CENTER ROAD
SARASWAT BANK,TV CENTER ROAD,
CENTER ROAD,CIDCO N-9,
ANGABAD
Phone: 0240-2382054



Name:shirsath,bhagyashri
ID:20240212-130209-546C
Age:21Years
Gender:Female

OB1
Exam Date: 12/02/2024
Equipment Used: MINDRAY DC-30

Indications & Data
IP: 08/12/2023 GA: 9w3d EDD(LMP): 13/09/2024 AUA: 9w5d EDD(AUA): 11/09/2024 ✓
stations: 1 Gravida: 1

Obstetrics

Measurements
Hadlock 2.92cm 9w5d ✓ 9w2d-10w1d

Measurements
F: 178Bpm ✓



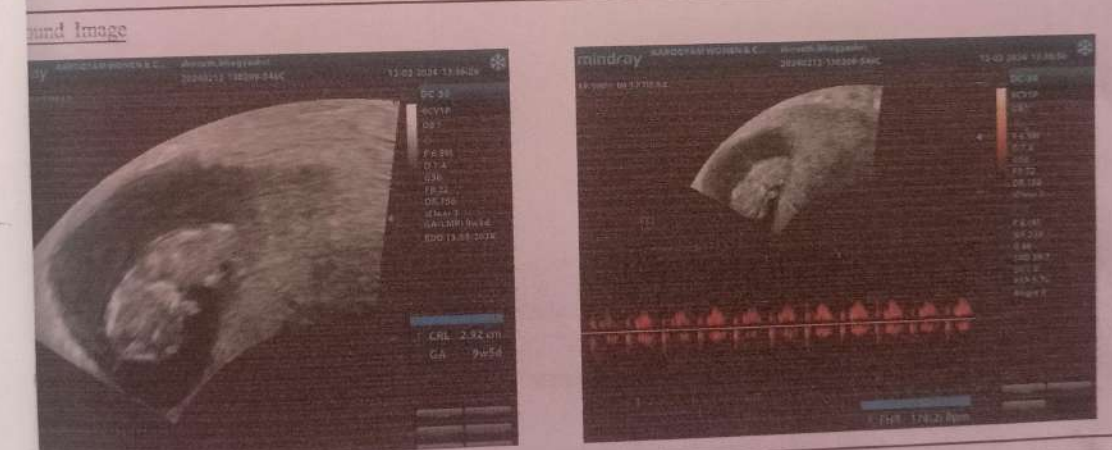

Handwritten notes on the left margin, including a bracketed section and a circled '1'.

Findings: Single live IUG of 9w 5 days
CRL axis good.
Yolk sac seen.

Date Signed: _____

