

JANKI HOSPITAL

Cidco, N-5, M-21, Bajrang Chowk,
Aurangabad - 431003
Phone No: 02402484675

Name: Mrs. Ashwini Ganghal
Sex: F
Date: 21/03/2024

Ref By: SELF
Study: OBSTETRICS
Examined By: Dr. RAJENDRA R JAISWAL
MD, Gynec

OBSTETRIC USG & NT scan

E/o single live intrauterine pregnancy of 13 wks with changing presentation and lie.

Internal OS is closed. CL 3.4 cm .

Placenta is post , no previa.

Liquor is adequate .

Movements and cardiac activity regular.

Fetal head, body & limbs well seen.

Biometry

CRL 13 wks (71 mm)

NT 1.2 mm

D V flow normal

Nasal bone seen

No tricuspid regurgitation

LMP 22/12/2023

GA by LMP 12w6d

EDD by 1st USG 26/09/2024

IMPRESSION - Single live intrauterine pregnancy of 13 wks of gestation.
Adv Double marker test
Advise anomaly scan on 15/05/2024

I dr Rajendra Jaiswal have niether detected nor disclosed sex of this foetus to any body in any manner.


Dr. RAJENDRA R JAISWAL
MD, Gynec

Name: Mrs. Ashwini Ganghal

Sex: F

Date: 21/03/2024



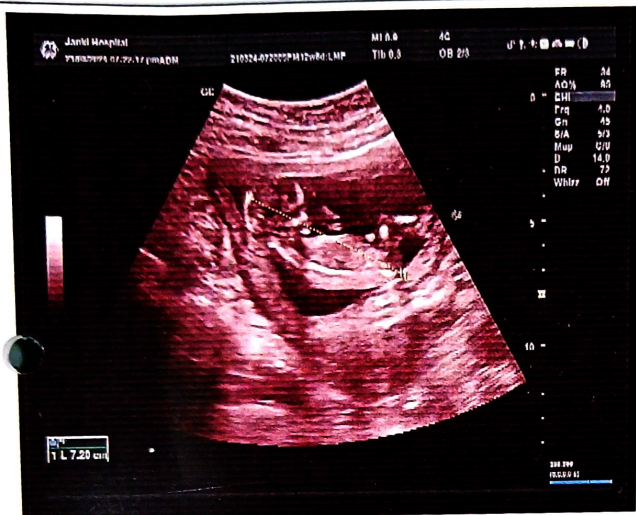

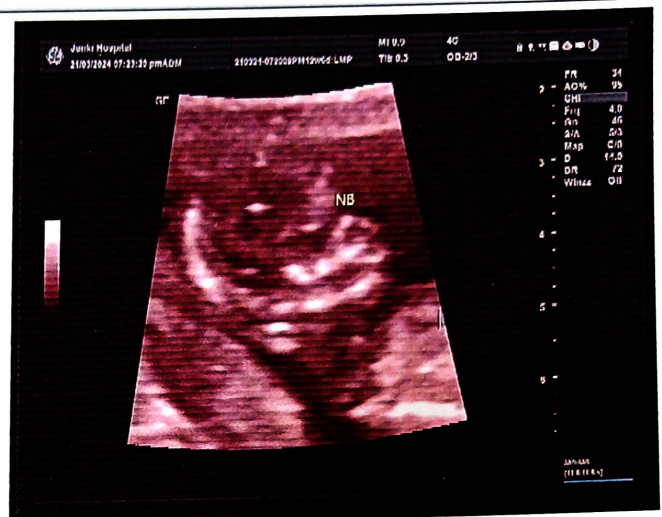

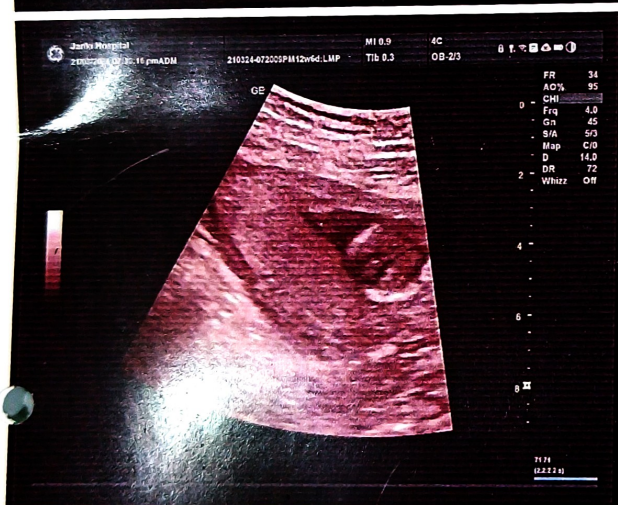

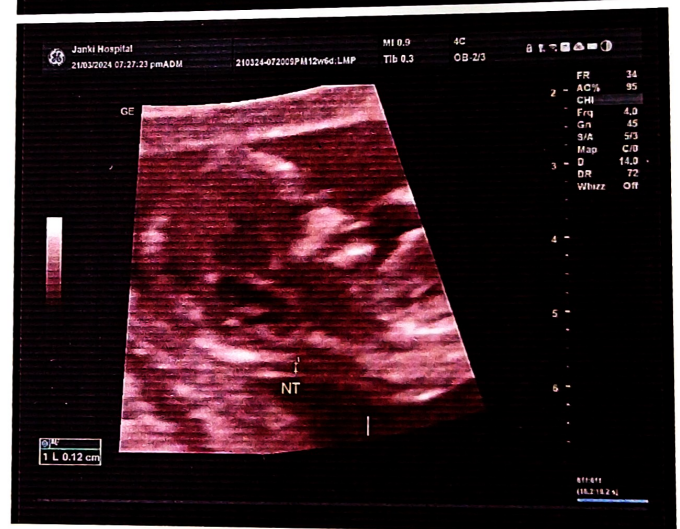

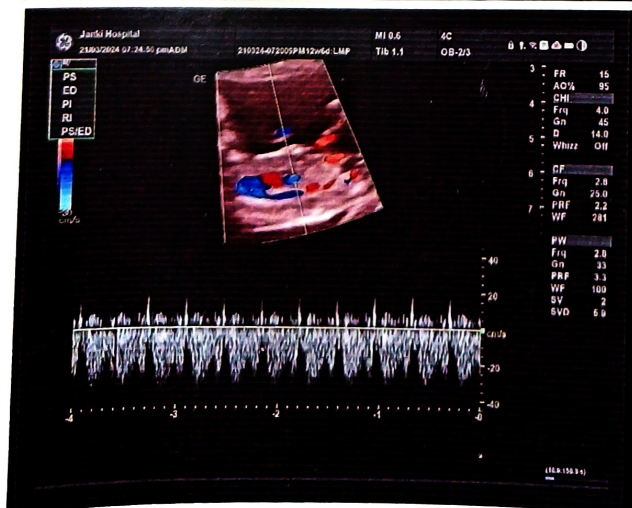

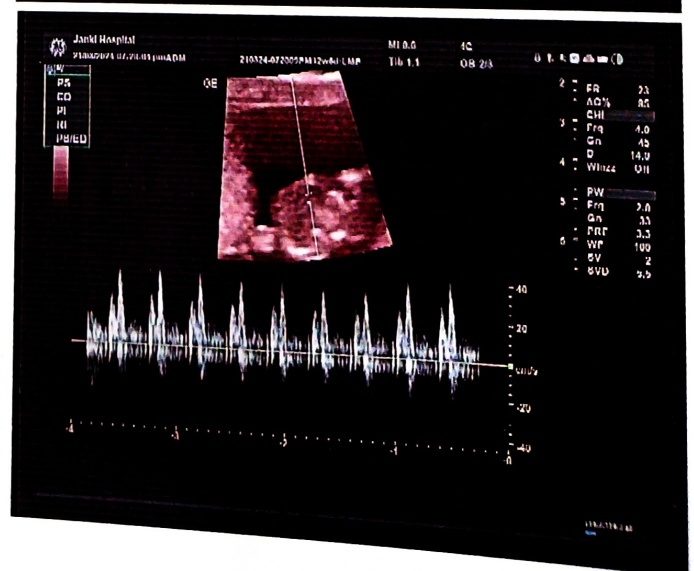

Name: Mrs. Ashwini Ganghal
 Sex: F
 Date: 21/03/2024

