

21/3/24

① Mrs. Anjali Dubey

Age → 29 y/f

Double Monkey

DOB — 20/07/1994

LMP — 28/12/2023

Height — 5'4"

Weight — 59.2 kg.



Reg. No : 200324/189
NAME: MRS. ANJALI DUBEY

REF. BY.: DR. MANASI GULATI

Om Pariser, Arya Nagar, Durg (C.G.) 491 001
Ph : 0788-2355701, 2355702, Mo.: 8349999518
E-mail : lsr@lifecarescan.com | website : www.lifecarescan.com
Shivnath Complex, Beside Chouhan Estate, Bhillal (C.G.) 490 023
Ph : 0788-4910002, 4910003, Mo.: 9109176001
E-mail : lsdbhillal@gmail.com | website : www.lifecarescan.com
Free Blood Sample Collection From Home, 24x7 Service

TEST REPORT

AGE: 29 YEARS

Date: 20.03.2024
SEX: F

TYPED BY - SV

Ultrasonography of gravid uterus (Early anomaly/NT scan)

- ❖ Single live intrauterine fetus with changing lie & unstable presentation is seen at the time of examination.
- ❖ CRL measures 5.70 cm corresponds to 12 weeks 2 days.
- ❖ BPD measures 1.78 cm corresponds to 12 weeks 5 day.
- ❖ Foetal cardiac activity is noted. Foetal heart rate 157 b/min.
- ❖ Nuchal translucency- 1.0 mm.
- ❖ Intra-cranial translucency- 1.5 mm.
- ❖ Nasal bone (1.7 mm), Tricuspid flow: within normal limits.
- ❖ Ductus venosus flow is normal.
- ❖ Placenta: Posterior wall, low lying covering the internal OS. Grade-0 maturity.
- ❖ OS closed.
- ❖ Both ovaries appear normal in size and echotexture.
- ❖ Cervical length 4.0 cm.
- ❖ Urinary bladder shows normal uniform wall thickness with smooth inner margin.

❖ Right UTA		
• Pulsatility index	-	2.0
❖ Left UTA		
• Pulsatility index	-	1.2
• Mean PI percentile	-	1.6
Result	-	Normal

P.T.O.

Pathological Investigation/Radiological Impression are merely opinion and the final diagnosis as they are based on available auto generated/ imaging finding. These opinions should be correlated with clinical findings a review of further evaluation may be sought whenever considered appropriate.



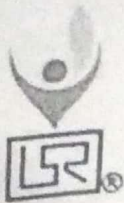

Life
Care

SCAN & RESEARCH CENTRE
DIAGNOSTIC CENTRE

Om Parisar, Arya Nagar, Durg (C.G.) 491 001
Ph: 0788-2355701, 2355702, Mo: 8349999518
E-mail: life@lifecarescan.com website: www.lifecarescan.com
Shivnath Complex, Beside Choudhan Estate, Bihilai (C.G.) 490 023
Ph: 0788-4910002, 4910003, Mo: 9109176001
E-mail: ishivnath@gmail.com website: www.lifecarescan.com
Free Blood Sample Collection From Home, 24x7 Service



TEST REPORT

NAME: MRS. ANJALI DUBEY

AGE: 29 YEARS

SEX: F

IMPRESSION:

- ❖ Single intrauterine gestational sac with single live fetus with heart activity seen at the time of examination with gestational age of 12 weeks 2 days.
- ❖ Expected date of delivery by ultrasound: 30.09.2024 +/- 10 days.
- ❖ Uterine artery screen negative for PIH.
- ❖ Measured nuchal translucency (1.0 mm) is 16th percentile for present CRL.
- ❖ Low lying placenta.

Suggest:- Follow up TIFFA (level II) scan between 19-21 weeks.

DECLARATION:- I Dr. Suraj kabra: Declare that while conducting USG, I have neither detected nor disclosed the sex of her fetus to anybody in any manner.

All measurement including estimated fetal weight are subject to statistical variations.

Thanks for the reference,
With regards,

Dr. Girish Verma
M.D., D.M.R.D.
Consultant Radiologist


Dr. Suraj Kabra
MBBS, D.N.B.
Consultant Radiologist

Dr. Abhishek Das
MBBS, MD.
Consultant Radiologist

Dr. Sonal Goyal
MBBS, MD
Consultant Radiologist

These reports are for assisting doctors, physicians in their treatment and not for medico legal purpose and should be related clinically.

Pathological Investigation/Radiological Impression are merely opinion and the final diagnosis as they are based on available auto generated/ imaging finding. These opinions should be correlated with clinical findings a review of further evaluation may be sought whenever considered appropriate.
Conditions of Reporting: 1. It is presumed that the specimen belongs to the patient named in the test request form. 2. A test request might not be performed for following reasons: a. Insufficient specimen quality b. Unacceptable specimen quality c. Insufficient specimen quantity d. Test conducted either on record of patient of prior, or because of incorrect date, test name or specimen received. It is expected that a fresh specimen (will be sent for the purpose of reporting on the same parameters (SL) if required.