

ANAND HEALTH CENTRE

KAGHZI MOHALLA, OLD JAIL ROAD
BIHARSHARIF, BIHAR

ENDOSCOPY

Patient Name : MONI DEVI

Age/Gender : 60/Female

Date : 20/03/2024

Referred By : SELF

Unit No :



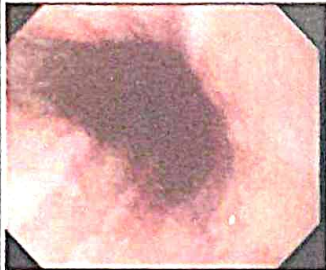

MEDICATIONS : Topical xylocaine Viscous (2%).

PROCEDURE : Esophago-Gastro-Duodenoscopy.

INSTRUMENT : Olympus Video-Endoscopy.

Esophagus : Multiple linear erosion present.

CARDIA : GE Jn. is at 38 cm.

STOMACH :

FUNDUS : Fill with food residue.

BODY : Fill with food material.

ANTRUM :Normal.

PYLORUS : There is growth with deformed pylorus present. Scope could not pass beyond this.Multiple biopsy taken.

DUODENUM :

1st Part : Not seen.

2nd Part : Not seen.

IMPRESSION : GASTRIC CA ? with GASTRIC OUTLET OBSTRUCTION.
ADV - CECT OF WHOLE ABDOMEN




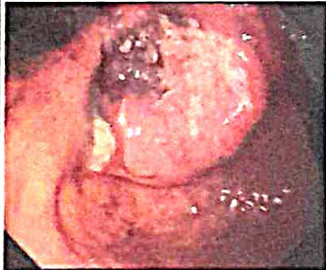

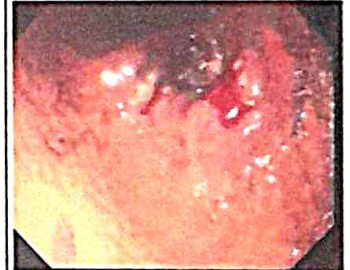

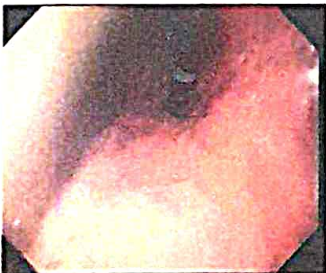

DR. ABHISHEK ANAND
MD, MEDICINE
GASTROENTEROLOGIST