

2) Mrs. Bhavika Tiwari
Age - 30 y/f

Double Monkey

DOB - 16/02/1993

LMP - 28/12/2023

Height - 5 feet

Weight - 62.1 kg.

- ❖ OS closed.
- ❖ Both ovaries appear normal in size and
- ❖ Cervix



NAV KAR

DIAGNOSTIC & EYE CLINIC

Shop No. 1, Parakh Complex, Swaroop Talkies Road, Green Chowk,
Infront of Goel Timber / Surana Motors, Durg 491001 (C.G.)
0788-3558793, 97974584884
navkardagnostic@gmail.com

NAME : MRS. BHAVIKA TIWARI (DUBEY)
AGE : 30 Years / FEMALE
REF. BY : DR. MANASI GULATI (MBBS DNB)

DATE : 20/03/2024

OB-First Trimester Scan Report (NT Scan)

-Limited scan due to increased anterior abdominal wall fat.

Dating	LMP	GA		EDD
		Weeks	Days	
By LMP	LMP: 28/12/2023	11	6	03/10/2024
By USG		12	2	30/09/2024

AGREED DATING IS (BASED ON LMP)

Maternal:

Cervix measured 3.0 cm in length. Os closed.

Right uterine PI

Left uterine PI

Mean PI

Fetus Survey

Placenta

Liquor

Fetal activity

: 2.47

: 1.15

: 1.81 (60% + -Normal)

: Single live intrauterine fetus.

: Anterior wall

: Normal

: Fetal activity present.

Fetal heart rate - 163 bpm

Biometry (Hadlock)

BPD	HC	AC	FL
1.9 cm	7.2 cm	5.1 cm	0.6 cm
12W 6D	13W 0 D	12W 1 D	11 W 6 D

CRL- 51.9 mm (11 W 6 D), IT (Intracranial translucency) - 1.9 mm.

Aneuploidy Markers

Nasal Bone

Nuchal translucency

Ductus venosus

Tricuspid regurgitation

: Present

: 1.1 mm- Normal.

: No "a" wave reversal.

: No tricuspid regurgitation seen.

Fetal anatomy:

Head

Neck

Spine

Face

Thorax

Abdomen

KUB

Extremities

: Skull/brain appears normal.
Intracranial structures appear normal.

: Neck appears normal.

: Spinal curvature appears normal.

: PMT and orbits seen.

: Thorax appears normal.

: Stomach bubble appears normal.
Cord insertion seen.

: Bladder appears normal.
Kidneys could not be evaluated at present.

: Both upper limbs and lower limbs seen.

This report is for perusal of the doctor not the definitive diagnosis; findings have to be clinically correlated. Ultrasound has its limitations in obese patients and in retro peritoneal organs. All congenital abnormalities cannot be detected on ultrasound. This report is not for medico-legal purpose. In case of any typing error please get it corrected within 7 days.

NAME : MRS. BHAVIKA TIWARI (DUBEY)
AGE : 30 Years / FEMALE
REF. BY : DR. MANASI GULATI (MBBS DNB)

DATE : 20/03/2024

IMPRESSION:

- Single live intrauterine gestation corresponding to gestational age of 12 weeks 2 days.
- Menstrual age is 11 weeks 6 days.
- EDD by USG: 30/09/2024.
- Assigned EDD (As per LMP): 03/10/2024.
- Measured nuchal translucency (1.1 mm) is 26 Percentile 
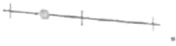

- Uterine artery screen negative for PIH.
- No obvious gross fetal anomaly is noticed in this examination.

COMMENTS:

First Trimester Screening for Trisomies:

	Risk From History Only	Risk From History Plus NT, FHR (Fetal medicine by UK)
Trisomy 21	1 in 588	1 in 5000
Trisomy 18	1 in 1429	1 in 5000
Trisomy 13	1 in 5000	1 in 10000

PLEASE NOTE

- All abnormalities and genetic syndromes cannot be ruled out by ultrasound examination.

SUGGESTED:

- Double marker correlation.
- TIFFA (level II) scan between 19-20 weeks.

Disclaimer:

I Dr. Shikha Jain declare that while conducting ultrasonography/image scanning on this patient, have neither detected nor disclosed the sex of fetus to anybody in any manner.

Thanks for the reference,
With regards,


Dr. Shikha Jain
MBBS DMRD

FMF (UK) CERTIFIED (11-13 weeks scan)
Consultant Radiologist

reports are for assisting doctors, physicians in their treatment and not for medico legal purpose and should be read clinically.
MBBS DMRD
CGMC/3605/2011