

Srijan Clinic

Visit Date : 3/22/2024
Referred by : Dr Madhuri Bhattad MBBS MD OBGY
Consulted Dr: Dr Sumeet S Patrikar MBBS DMRE
Medication :

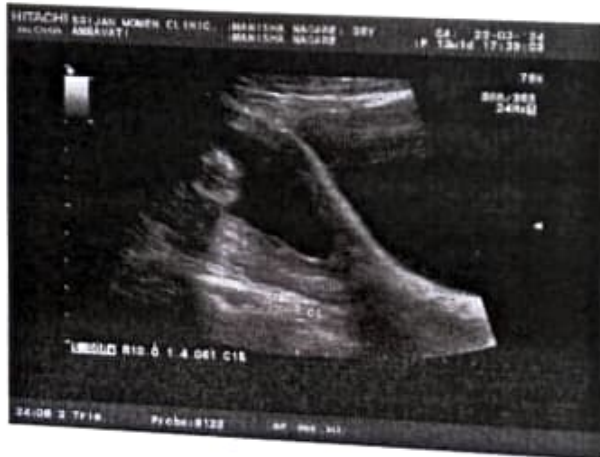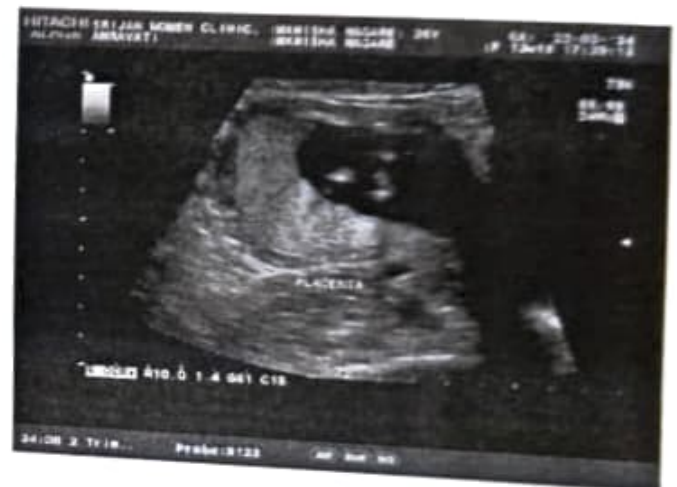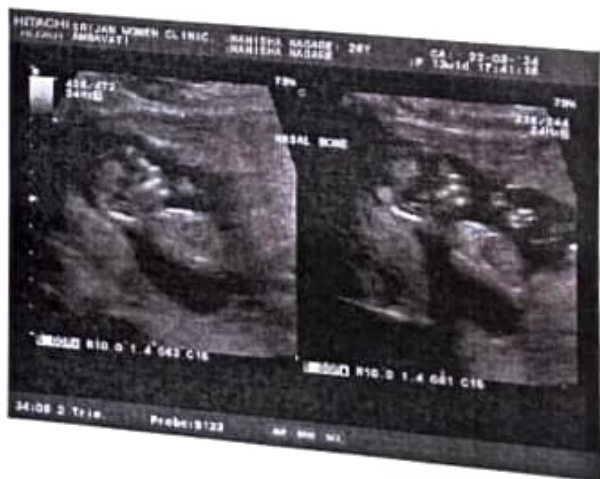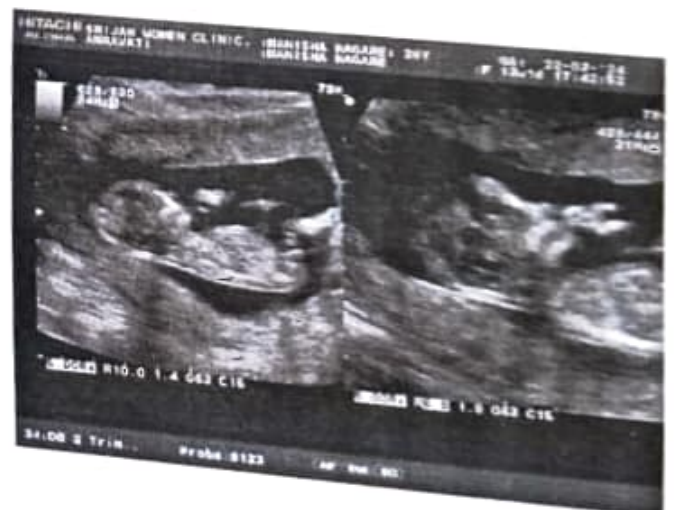



ULTRA SONOGRAPHY AND COLOR DOPPLER CLINIC

Beside Bank of Baroda, Raghuveer Society, Sai Nagar, Amravati 444 607. Phone : 0721-2511522

Name of patient : Mrs Manisha Vijay Nagare
Ref By : Dr. Madhuri Bhattad MBBS MD

Age : 26 Yrs/ Female
Date : 22/03/2024

USG- OBS NT SCAN

LMP : 21/12/2023

GA by LMP : 13 weeks 1 days
GA by USG : 13 weeks 0 days

EDD by LMP : 26/09/2024
EDD by USG : 27/09/2024

USG study reveals presence of single live intrauterine gestation of average gestational age 13 weeks and 0 days.


CRL measures 62 mm.
Presentation is variable.
Nasal bone visualized.
Nuchal thickness is 1.2 mm.
Fetal cardiac activity well visualized (165 bpm).
Fetal movements well visualized.
Placenta developing posteriorly.
The internal os is closed.
Cervical length measures 3.7 cm.

Impression:

USG study reveals presence of single live intrauterine gestation of average gestational age 13 weeks and 0 days.

Declaration :

I Dr Sumeet S Patrikar, declare that while conducting ultrasonography of Mrs. Manisha Vijay Nagare, I have neither detected nor disclosed the sex of her fetus to anybody in any manner.


Dr Sumeet S Patrikar
MBBS DMRE
Consultant Sonologist

(It must be noted that detailed fetal anatomy may not always be visible due to technical difficulties related to gestational age, fetal position, amniotic fluid volume, fetal movements and abdominal wall thickness. Therefore all fetopl anomalies may not necessarily be detected at every examination).