



త్రివేణి హాస్పిటల్

TRIVENI HOSPITAL



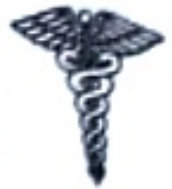

గ్రీన్లాండ్ హాస్పిటల్ గేటు ఎదురుగా, డాక్టర్స్ కాలనీ, వల్లభం

Dr. G. TRIVENI

M.B.B.S., M.S.(Obgy.)
Obstetrician & Gynaecologist
Infertility Specialist
Regd. No. 52814

పంపించు వేళలు :

ప్రతిరోజు మ. గం. 10-00 నుండి రాత్రి గం. 7-00 వరకు
ఆదివారం మ. గం. 10-00 నుండి మ. గం. 2-00 వరకు

Cell: 7569550452, 6302900950

డా॥ జి. త్రివేణి

M.B.B.S., M.S. (Obgy.)
ప్రమాది మరియు స్త్రీల వ్యాధి నిపుణుడు
Regd. No. 52814

Pt.'s Name Mrs. Shrinisha Lakshmi Nishanth VIII Nalgonda Age 24 Sex F

GPLAD

E BMA

Date: 26/3/24

Valid Upto: 9/4/24

Wt : 54 kgs

Temp : 98.6 F

PR : 80/min

BP : 100/80 mmHg

Heart : SIS 20

Lungs : Clear

DOB: 05-07-2000

ClO Gwala

o/c Co: Pan

Afe

PR-80

PR Sdk

Recu

Acute Bkly

LMP : 11/12/23

EDD : 11/03/24

S.EDD:

ML :

Consanguinity Yes/No.

Menstrual Periods:

Reg/Irregular

AUG 14 7 93

Adc

DM

Vitamins

HbA1c, BT, CT

slu 24

T. Newgent SR
2000
150

T. Thyro
5000
BBF
1000

1. T. Pan 0
150

2. T. Calca-T
150

3. T. Folh 20
118

6. T. odur
150
R

SCAN CENTRE

DIAGNOSTICS & POLY CLINIC

Beside Kasturba Hospital,
Doctor's Colony,
NALGONDA-308 001 (TS)
primediagnosics.nlg@gmail.com
www.primescancentre.com
Ph: 93465 06085, 9705344683

PT. NAME: MRS. G. SHIRISHA

REF BY: DR. TRIVENI MS

AGE/SEX: 24 YRS/F

DATE: 26-MAR-24

REAL TIME ULTRASONOGRAPHY OF GRAVID UTERUS

UTERUS: Enlarged in size.

E/o a well defined, regular gestational sac with fetal pole in it.

Fetal cardiac activity seen & regular (160 bpm).

Crown to rump length is 47 mm corresponding to 11 weeks 4 days of gestational age.

NT: 1.5 mm.

Nasal bone visualized

No e/o TR

Placenta seen posteriorly upper segment grade '0'

Cervical length: 3.1 cm.

EDD(CGA): 11-10-2024.

Ductus venosus shows normal wave form,
no e/o decrease / absent / reversal of diastolic flow

	PI	RI	S/D
Ductus venosus	0.7	0.6	2.6

IMPRESSION:

SINGLE LIVE INTRAUTERINE GESTATION OF 11 WEEKS 4 DAYS

Repeat scan at 20 weeks

*The above Impression is Differential Diagnosis.

The diagnosis is to be confirmed with other necessary investigations *

FOR EXACT EVALUATION OF SUSPECTED LUPUS, EARLY SCANS ARE HELPFUL IN SIGHT OF SINCERE SEARCH. ABNORMALITIES CAN BE MISSED DUE TO TECHNICAL FACTORS. FOR DETECTING MULTIPLE GESTATIONS, EARLY SCANS FROM 10 WEEKS ARE NECESSARY. DETERMINATION OF FETAL SEX IS ILLEGAL (SECTION ACT 1996). IN BOYS WITH HTN, DOPPLER STUDIES ARE HELPFUL IN EVALUATING VIABILITY. THIRD TRIMESTER SCAN IS NOT FOR FETAL ANOMALIES. CARDIAC ANOMALIES CAN NOT BE RULED OUT. SUGGESTED FIFTH SCAN FOR CARDIAC EVALUATION. I HAVE NOT DISCLOSED THE SEX OF THE FETUS TO ANYBODY IN ANY MANNER.

The professional opinion. Please correlate with other necessary investigation. Clinical examination.

DR. CH. PRASHANTH REDDY
MBBS, DMRD
REGD NO: 63302
CONSULTANT RADIOLOGIST

OUR FACILITIES: CT Scan, Ultrasound, Colour Doppler, Digital X-Ray,
Computerized Laboratory