

ANAND HEALTH CENTRE

KAGHZI MOHALLA, OLD JAIL ROAD
BIHARSHARIF, BIHAR

ENDOSCOPY

Patient Name : YADUNANDAN MAHTO

Age/Gender : 75/Male

Date : 16/03/2024

Referred By : SELF

Unit No :



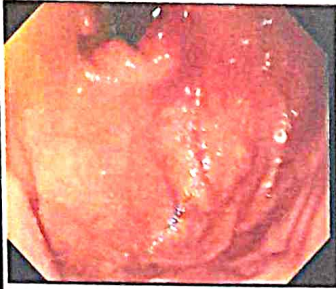

MEDICATIONS : Topical xylocaine Viscous (2%).

PROCEDURE : Esophago-Gastro-Duodenoscopy.

INSTRUMENT : Olympus Video-Endoscopy.

Esophagus : Normal.

CARDIA : GE Jn. is at 38 cm.

STOMACH :

FUNDUS : A small polyp present

BODY : There is small growth present along the Greater curvature. Biopsy taken.

ANTRUM :Normal.

PYLORUS : Normal.

DUODENUM :

1st Part : There is growth present.Scope could not pass beyond this. Multiple biopsy taken.

2nd Part : Not seen.

IMPRESSION : GASTRIC CA?, DUODENAL CA ? with
DUODENAL OUTLET OBSTRUCTION ,FUNDAL POLYP.
ADV - CECT OF WHOLE ABDOMEN.



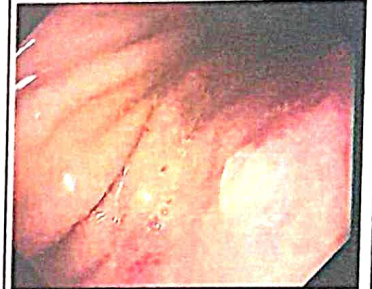

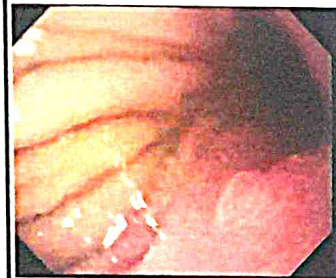

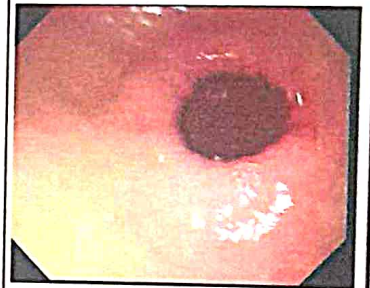

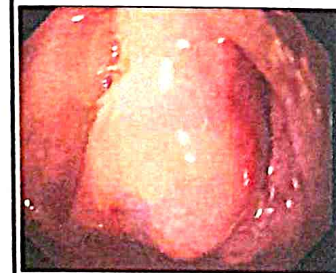

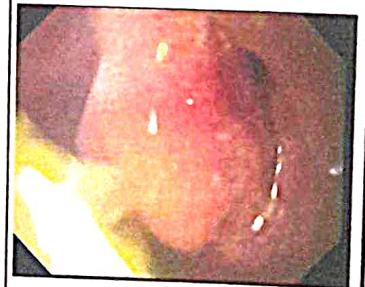

DR. ABHISHEK ANAND
MD, MEDICINE
GASTROENTEROLOGIST