



समर्थता
पारदर्शिता



आधार

भारत सरकार
Government of India

भारतीय विशिष्ट पहचान अधिकरण
Unique Identification Authority of India

नामांकन क्रम/ Enrolment No. 700061

To
नीलु मेहरा
Neelu Mehra
C/O Dilip
gram chandon
teh bankhedi
Chandon
Hoshangabad Madhya Pradesh - 461990
7987475767

Signature Not Verified
Digitally signed by
UNIQUE IDENTIFICATION
AUTHORITY OF INDIA
Date: 2021.11.29 15:48:15
UTC



आपका आधार क्रमांक / Your Aadhaar No. :

7046 2707 5149

VID : 9128 6857 6416 .

मेरा आधार, मेरी पहचान



भारत सरकार
Government of India



आधार



नीलु मेहरा
Neelu Mehra
जन्म तिथि/DOB: 21/11/1995
लिंग/ GENDER: FEMALE

Issue Date: 16/03/2012

7046 2707 5149

VID : 9128 6857 6416 9911

मेरा आधार, मेरी पहचान



ST. JOSEPH HOSPITAL

Housing Board Road, Narmadapuram (M.P) 461001, Ph. No. 07574-280009, 257835

Registration No. NH/6004/17



OBSTETRICS SONOGRAPHY

Name: Mrs:- Neelu Mehra

Age:-28Years

Date:-11/03/2024

Referred By:- Dr. Bindhu Joseph (MBBS, DGO)

LMP :- 02/11/2023

GA :-18wks 04days

EDD :-08/08/2024

1. <u>FOETAL STATUS</u>	Number	Single
	Lie	Longitudinal
	Presentation	Cephalic
	Movement	Present
	Fetal Heart Rate	Regular 144/Minute
2. <u>PLACENTA</u>	Position	Posterior
	Maturity	-
3. <u>LIQUOR</u>	Amount	Adequate
(PARAMETER)		
4. Mean Gestational Age	Weeks	18Wks 03Days
5. Expected Date Of Confinement	E.D.C	09/08/2024
6. Estimated Weight (Approx)	E.F.W	242.0gm
7. CRL	GSD	

Impression:-

Single Alive Fetus of Gestational Age:- 18Weeks 03Days. Placenta - Posterior.

Fluid - Adequate. Cephalic Presentation.


Signature

The visualization of the fetal parts depends on the fetal position, fetal movement & fetal heart rate. This is a professional opinion. All congenital abnormalities are not identified on us evaluation, this is a professional opinion. Always suggest a second opinion if clinically indicated. Sex determination is illegal & unethical and not done.



ST. JOSEPH HOSPITAL

Housing Board Road, Narmadapuram (M.P) 461001, Ph. No. 07574-280009, 257835

Registration No. NH/6004/17



OBSTETRICS SONOGRAPHY

Name: Mrs:- Neelu Mehra

Age:-28Years

Date:-11/03/2024

Referred By:- Dr. Bindhu Joseph (MBBS, DGO)

LMP :- 02/11/2023

GA :-18wks 04days

EDD :-08/08/2024

1. <u>FOETAL STATUS</u>	Number	Single
	Lie	Longitudinal
	Presentation	Cephalic
	Movement	Present
	Fetal Heart Rate	Regular 144/Minute
2. <u>PLACENTA</u>	Position	Posterior
	Maturity	-
3. <u>LIQUOR</u>	Amount	Adequate
(PARAMETER)		
4. Mean Gestational Age	Weeks	18Wks 03Days
5. Expected Date Of Confinement	E.D.C	09/08/2024
6. Estimated Weight (Approx)	E.F.W	242.0gm
7. CRL	GSD	

Impression:-

Single Alive Fetus of Gestational Age:- 18Weeks 03Days. Placenta – Posterior.

Fluid – Adequate. Cephalic Presentation.

Signature

The visualization of the fetal parts depends on the fetal position, fetal movement & depth of the fetus. The all congenital abnormalities are not identified on us evaluation, this is a professional opinion. Always final diagnosis & should be interpreted in the light of clinical background medico legal purposes. We suggest a second opinion if clinically indicated. Sex determination is illegal & unethical and not done.



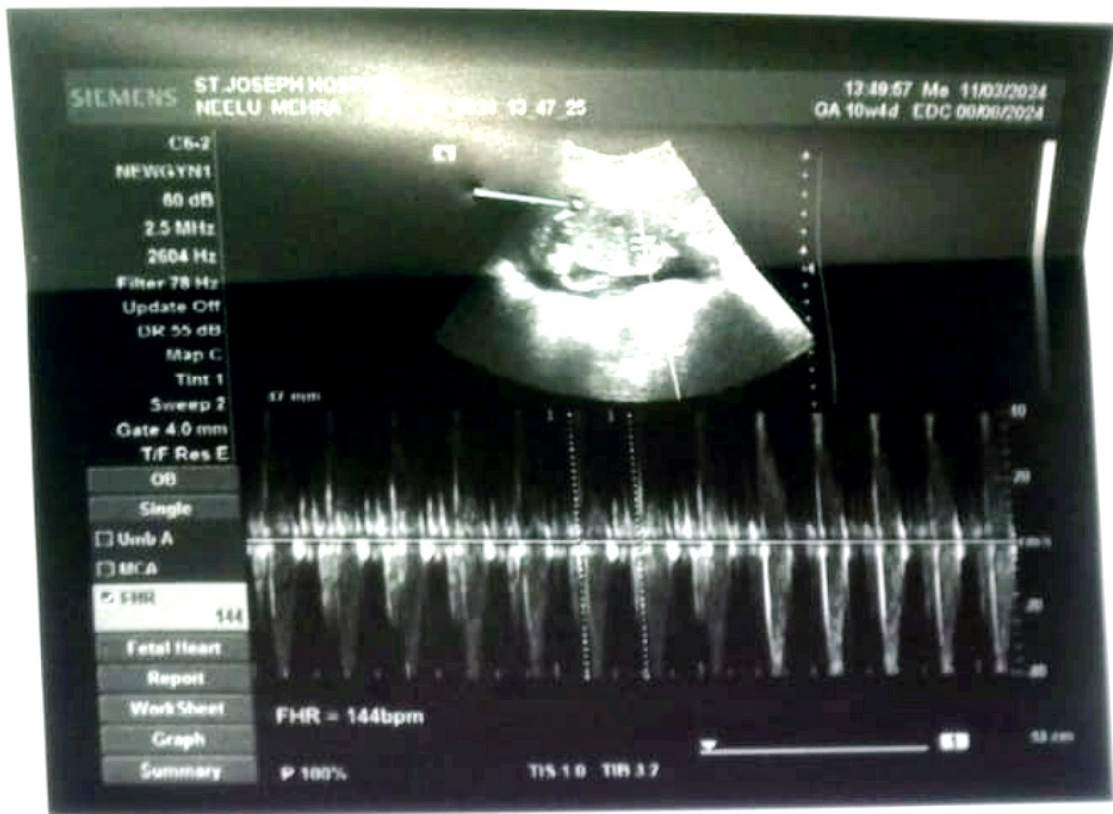

783!





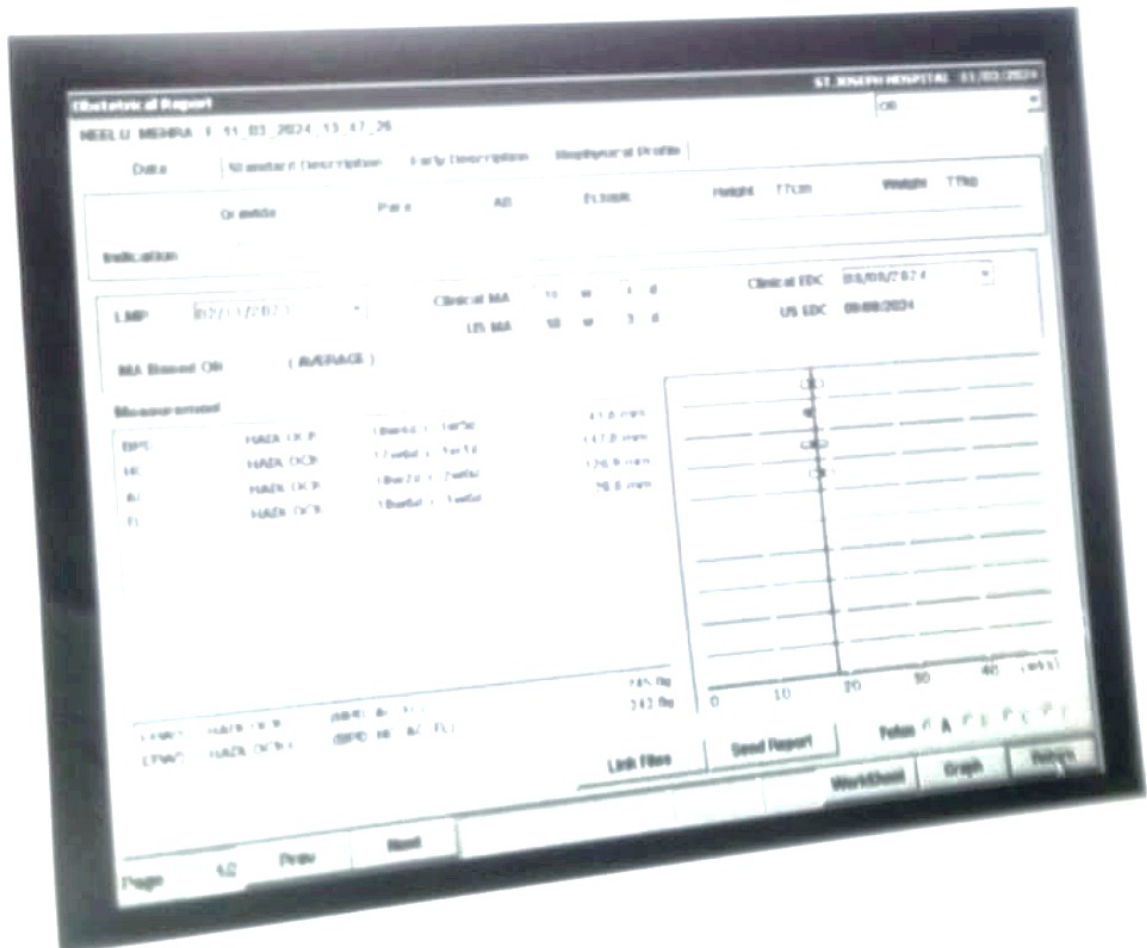

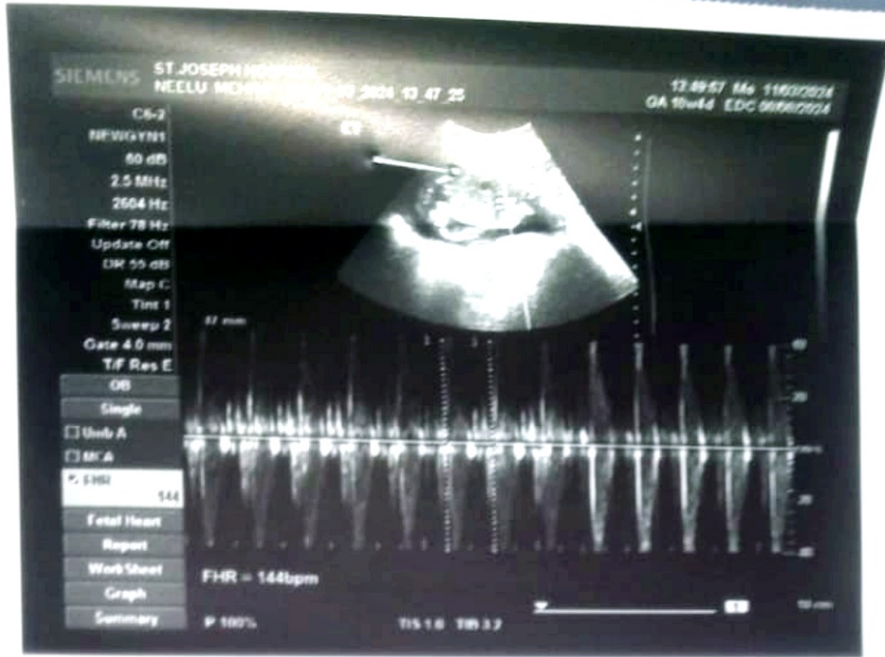

7835

Date:-11/03/2024

EDD :-08/08/2024

Name: Mrs:-

Referred By:-

LMP :- 02/11/2023

1. FOETAL

2. PLACEN

3. LIQOU

4. Mean G

5. Expecte

6. Estimati

7. CRL

Impression:-

Single Living Fetus of Gestational Age:- 18Weeks 03Days. Placenta - Posterior.