

Patient name	Mrs. LAXMI VERMA	Age/Sex	29 Years
Patient ID	33327	Visit no	4
Referred by	Dr. NEERAJ PAHLAJANI MS DNB	Visit date	28/03/2024
LMP date	Unknown | C-EDD: 13/10/2024		

OB - First Trimester Scan Report

Real time B-mode ultrasonography of gravid uterus done.

Route: Transabdominal

Twin intrauterine gestation

Type of twinning

Dichorionic Diamniotic Twin

Membrane seen between fetuses

Twin Peak Sign Seen

cervical length - 3.10

Fetus A

Survey

Placenta - Anterior

Liquor - Normal

Fetal activity present

Cardiac activity present

Fetal heart rate - 170 bpm

Biometry(Mediscan)

CRL - 47 mm(11W 4D)

Neuploidy Markers

Nasal Bone : 1.9 mm - NASAL BONE IMAGED- APPEARS NORMAL.

Nuchal translucency : 0.9 mm NUCHAL TRANSLUCENCY WITHIN NORMAL RANGE.

Fetus B

Survey

Placenta - Anterior

Liquor - Normal

Fetal activity present

Cardiac activity present

Fetal heart rate - 160 bpm

Biometry(Mediscan)

CRL - 48 mm(11W 5D)

Neuploidy Markers

Nasal Bone : 2.2 mm - NASAL BONE IMAGED- APPEARS NORMAL.

Nuchal translucency : 1.1 mm NUCHAL TRANSLUCENCY WITHIN NORMAL RANGE.

Impression

Dichorionic Diamniotic Twin gestation corresponding to a gestational age of 11 Weeks 4 Days
Fetus A,B - Intrauterine
Gestational age assigned as per biometry (CRL for Fetus A)

This is only a part of the report



भारत सरकार

Government of India

लक्ष्मी वर्मा

Laxmi Verma

जन्म तिथि / DOB : 21/07/1994

महिला / Female



8892 0539 2452





भारत सरकार

Government of India



लक्ष्मी वर्मा

Laxmi Verma

जन्म तिथि / DOB : 21/07/1994

भारतिया / Female

8892 0539 2452





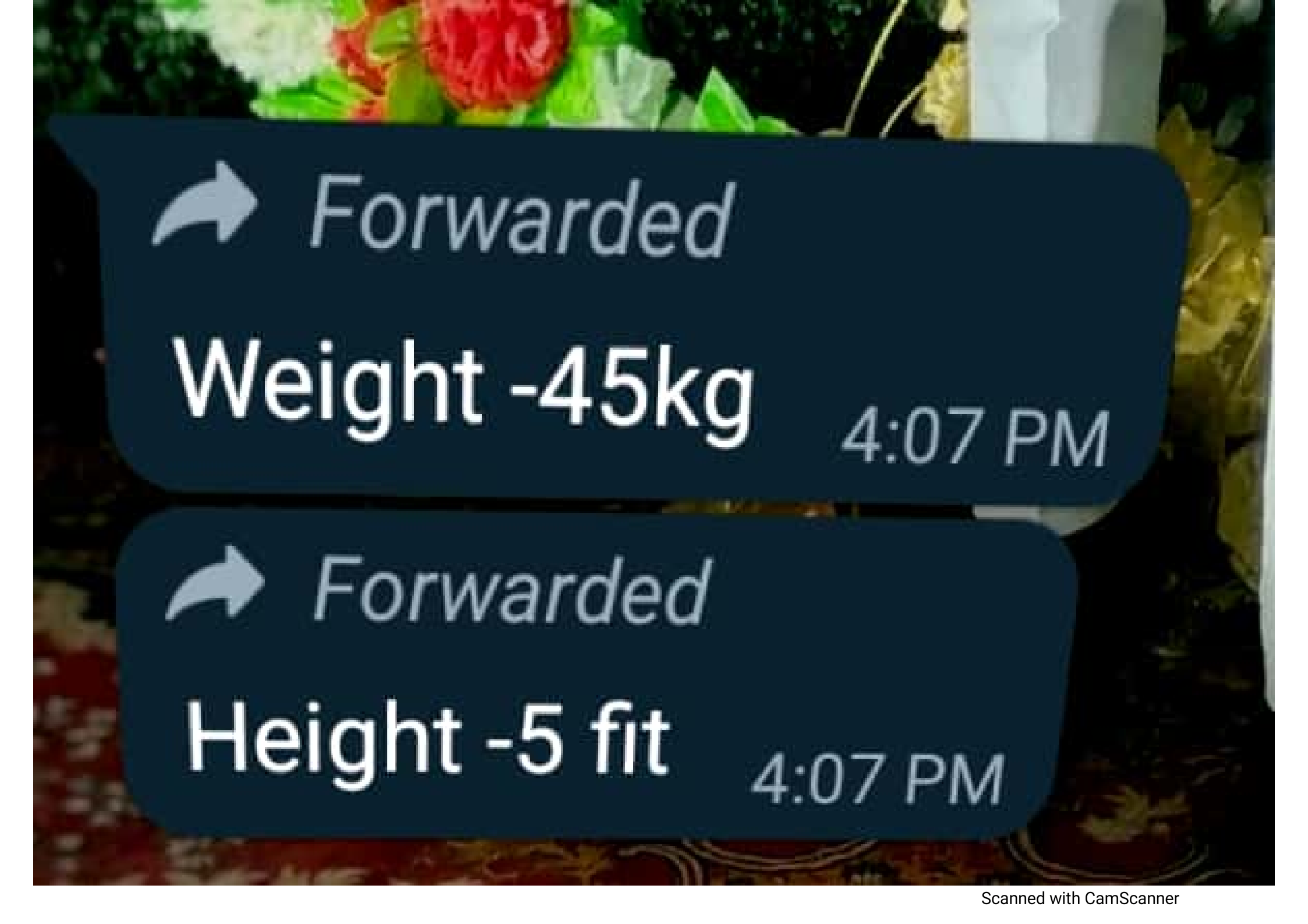

➡ *Forwarded*

Weight -45kg

4:07 PM

➡ *Forwarded*

Height -5 fit

4:07 PM