AURANGABAD DIAGNOSTIC CENTER

Police welfare Complex, Beside Police etrol Pump, Police Colony, Near T V Center, N-11, Cideo,
Aurangabad - 431003
Phone No: 02402382255

name: Mrs. REKHA BHAVARE
age: 33 Years
sex: F
date: 30-Mar-2024

Ref By: Dr. Shamalee Sarode MS OBGY
Study: NT OBST SCAN
Examined By: Dr. Amit K Ingle



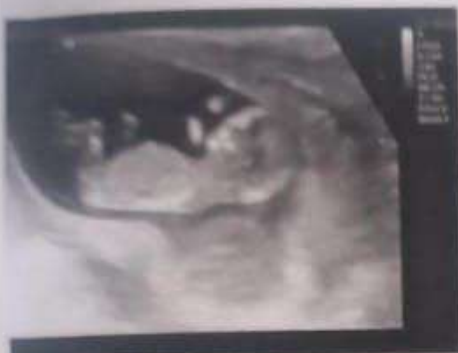

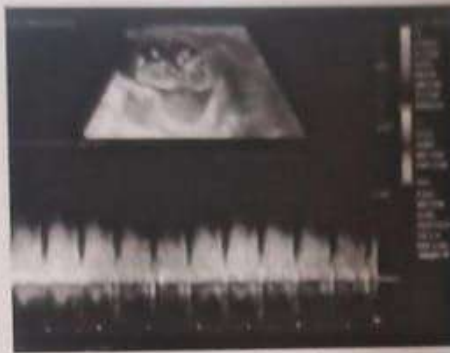

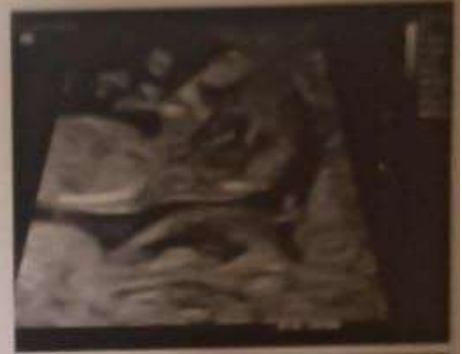

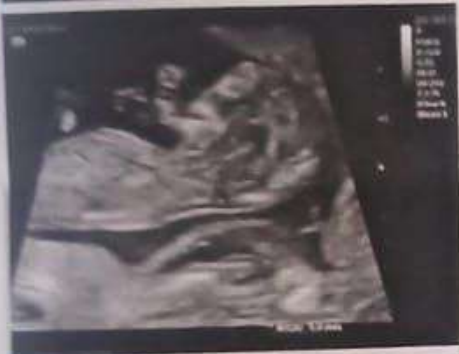

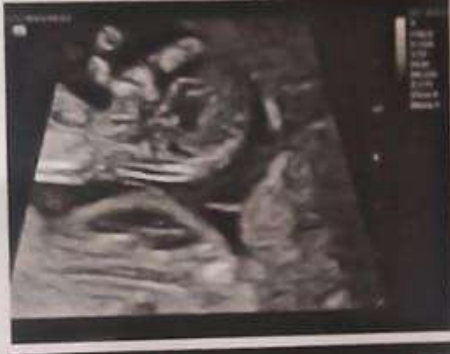

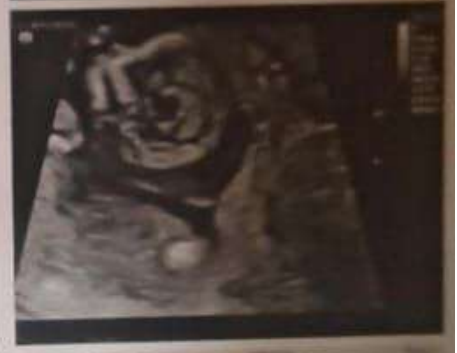

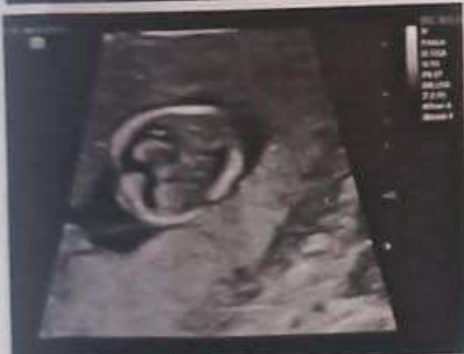

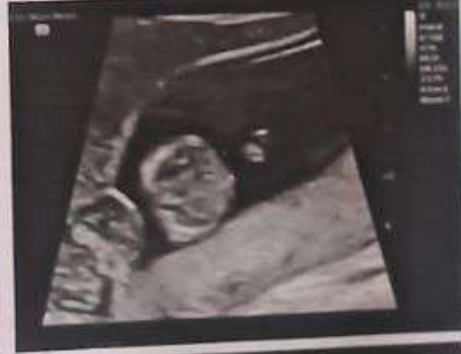

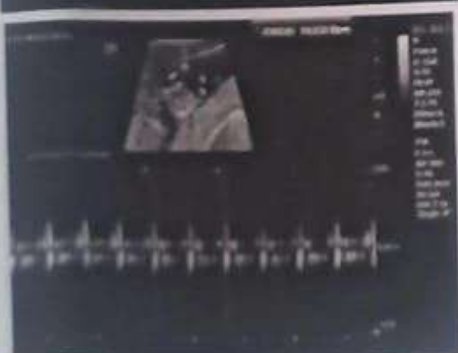

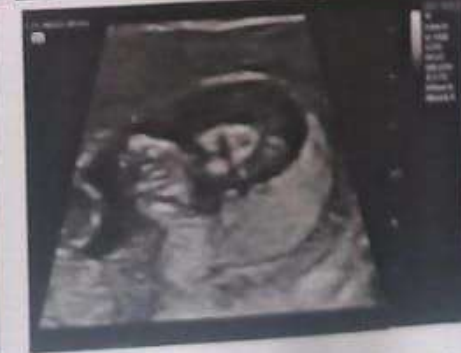

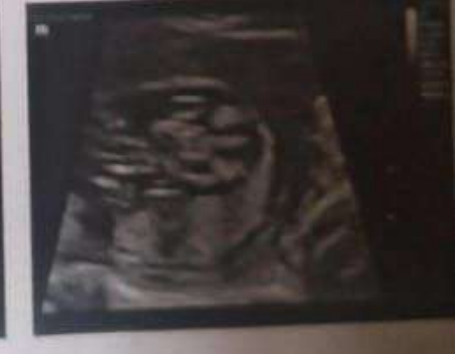

Dr. Amit K Ingle

AURANGABAD DIAGNOSTIC CENTER

Welfare Complex, Beside Police Petrol Pump, Police Colony, Near T V Center, N-11, CIDCO,
Aurangabad - 431003
Phone No: 02402382255

For: Mrs. REKHA BHAVARE
33 Years
F
Date: 30-Mar-2024

Ref By: Dr. Shamalee Sarode MS OBGY
Study: NT OBST SCAN
Examined By: Dr. Amit K Ingle



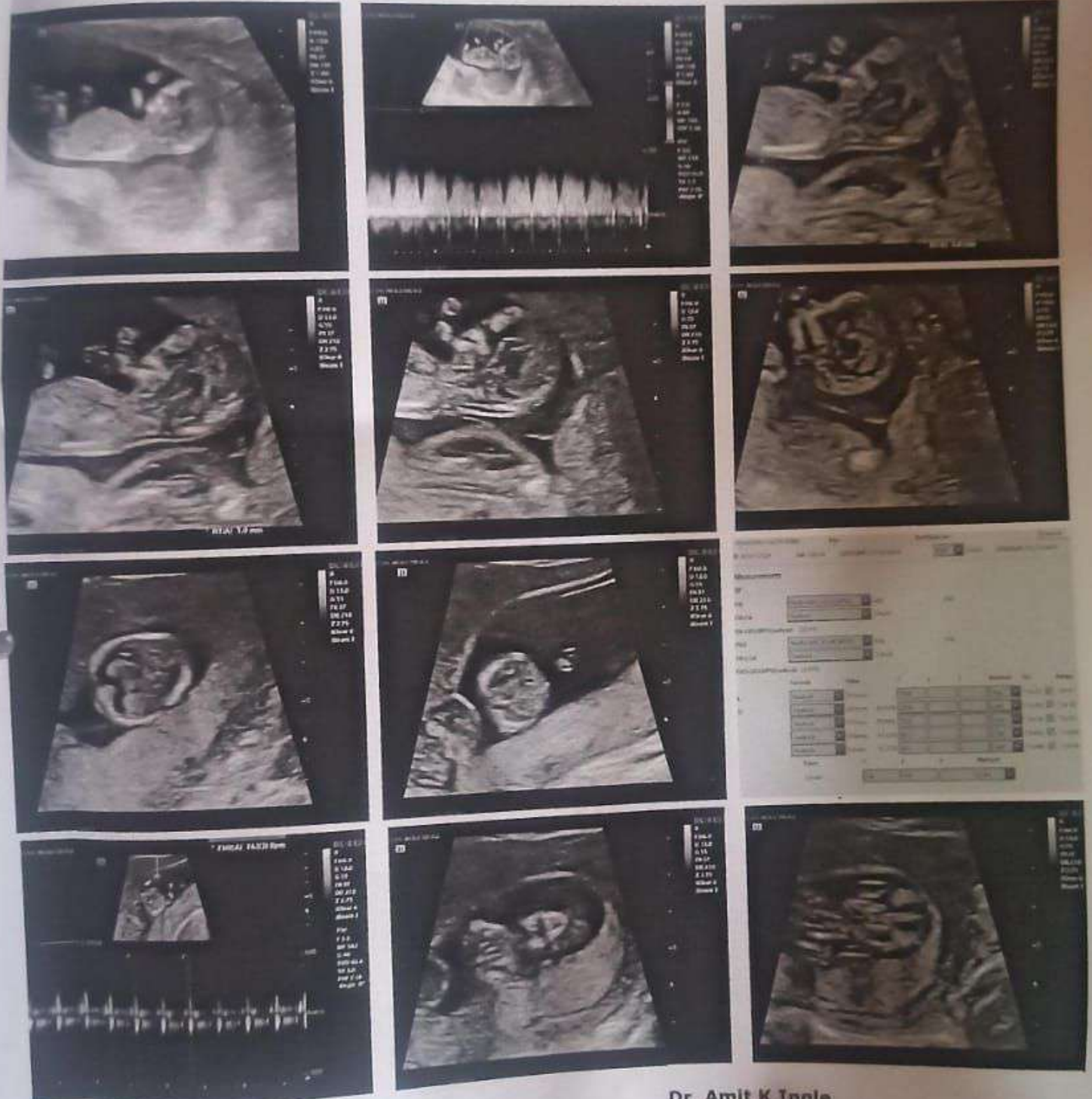

Dr. Amit K Ingle



AURANGABAD DIAGNOSTIC CENTER

- Sonography • Fetal Radiology
 - Colour Doppler
 - Anomaly Scan • 3D/4D
 - Fetal Echo
 - Digital X-rays & Procedures
- TIMING: 9:00 AM to 9:00 PM Monday to Saturday

Name: Mrs. REKHA BHAVARE
Age: 33 Years
Sex: F
Date: 30-Mar-2024

Ref By: Dr. Shamalee Sarode MS OBGY
Study: NT OBST SCAN
Examined By: Dr. Amit K Ingle

OBSTETRIC USG FETUS B

LMP- 01.01.2024

GA by LMP- 12 wks 5 days

EDD by LMP- 07.10.2024

E/o DCDA (dichorionic diamniotic) Twin live intrauterine pregnancy with Changing presentation at present.

Cervix is normal, cervical length is 46 mm

Placenta is forming Right lateral extending anteriorly and posteriorly

Liquor is adequate.

Movements and cardiac activity regular. Cardiac acceleration with movements normal.
FHR-169/min.

Foetal head, limb buds, pulsatile heart, stomach bubble, orbits, NB, PMT, DV seen. No TR.

Biometry-

CRL- 63.7 mm 12 wks 5 days

B.P.D- 19.6 mm 13 wks 1 day

H.C - 73.3 mm 13 wks 0 days

A.C - 56.3 mm 12 wks 4 days

F.L - 8.2 mm 12 wks 3 days

Average USG gestational maturity 12 wks 5 days. EDD-07.10.2024

NT -thickness 1.5 mm (NT value is 36 percentile for this CRL).

Mean uterine artery PI is 1.135 (9 %tile)

IMPRESSION -12 wks 5 days foetus B of twin live intrauterine pregnancy with changing presentation.

Advice- follow up anomaly scan and double marker test correlation

I declare that while conducting the USG on patient I have neither detected nor disclosed the sex of foetus in any way.

Dr. Amit K. Ingle
Consultant Radiologist

Dr. Neha R. Madle
Consultant Radiologist

Dr. Anup G. Chavhan
Consultant Radiologist

Police Well Fare Complex, Beside Police Petrol Pump, MGM-TV Center Road, N-10 CIDCO,
Chatrapati Sambhajnagar (Aurangabad) . Ph . : 0240-2951501 / 2382255 / 9730556587