









SARIKA 38Y/
Cranium M

Cerebellum:
Cist Mag:
Nuchal:
Lat Vent
Posterior:

Long Bone

Humerus:
RL:
Ulna:
Tibia:
Fibula:

Calculation

Fetal Heart
2 Beat Pk-to
HR:

Study Date: 29-

SARIKA 38

Name: SAR
MRN: 24-0

OB

LMP: 23-
GA(LMP)
EDC(LM

Avera
AUA:

Estli
Hadl

ANOMA/
C5-2
39 Hz
11.0cm

2D
HPen
Gn 10
60
3/3/2

+ G
+ G
+ G
+ G

Study



Scanned with OKEN Scanner







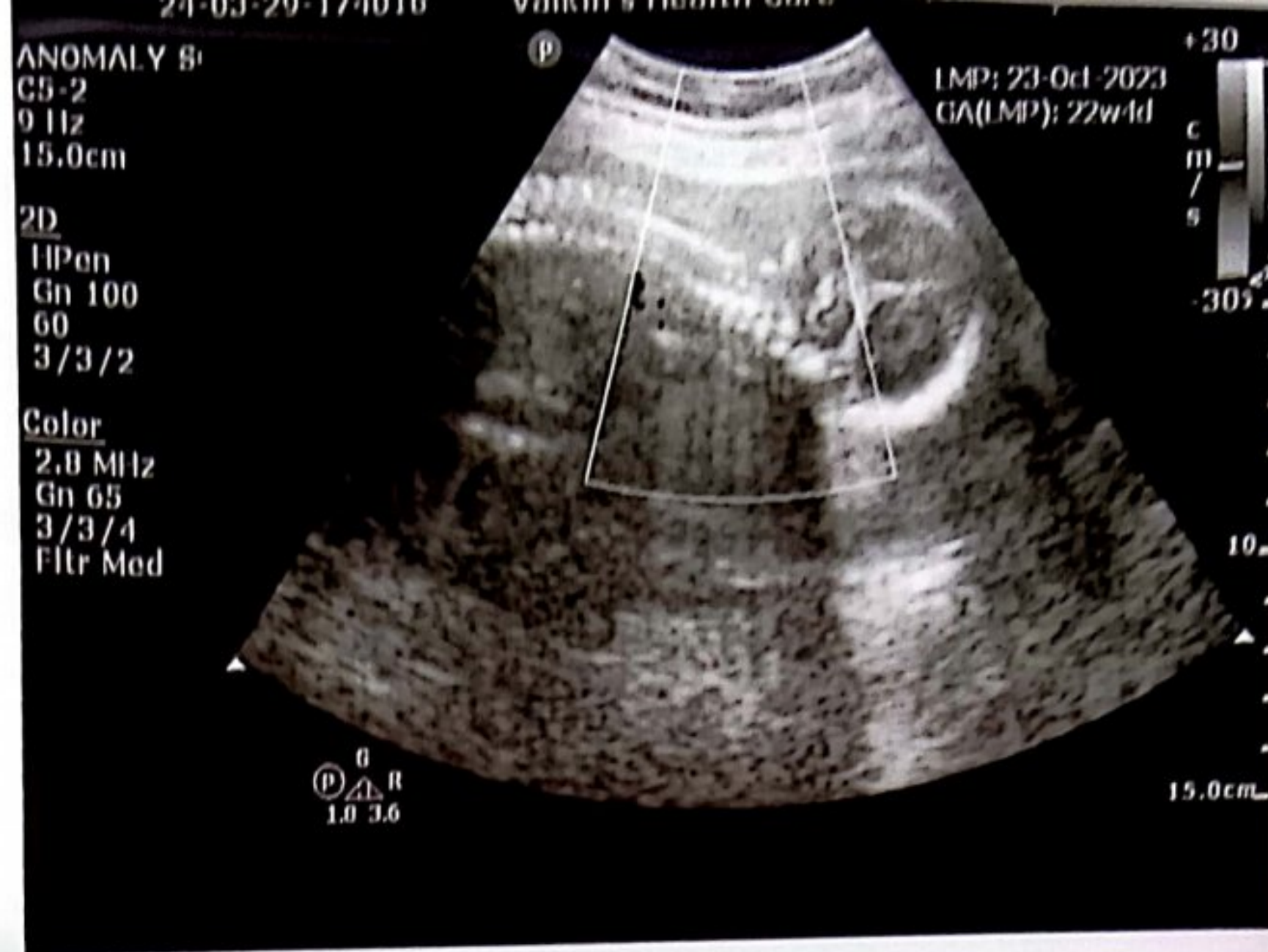

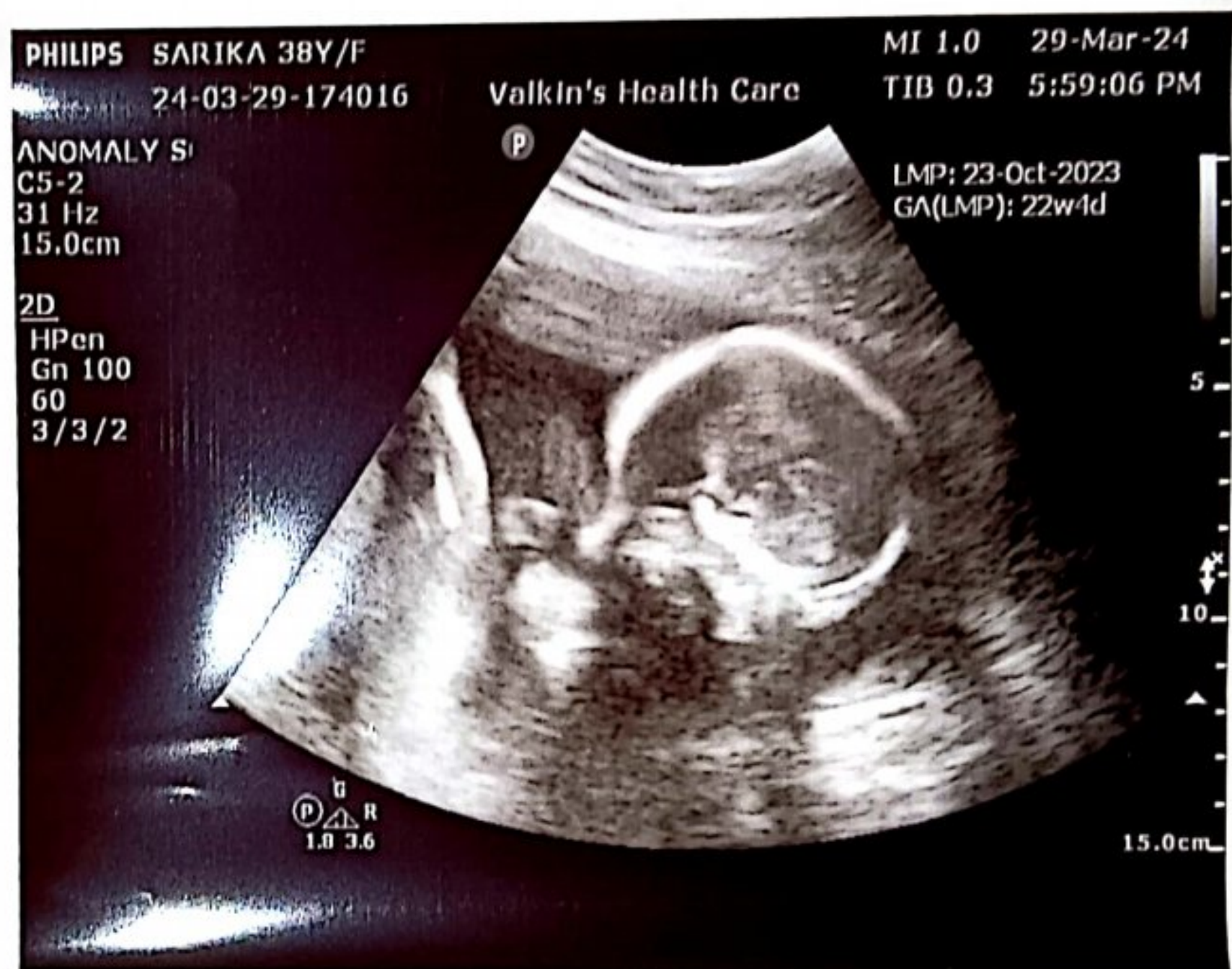

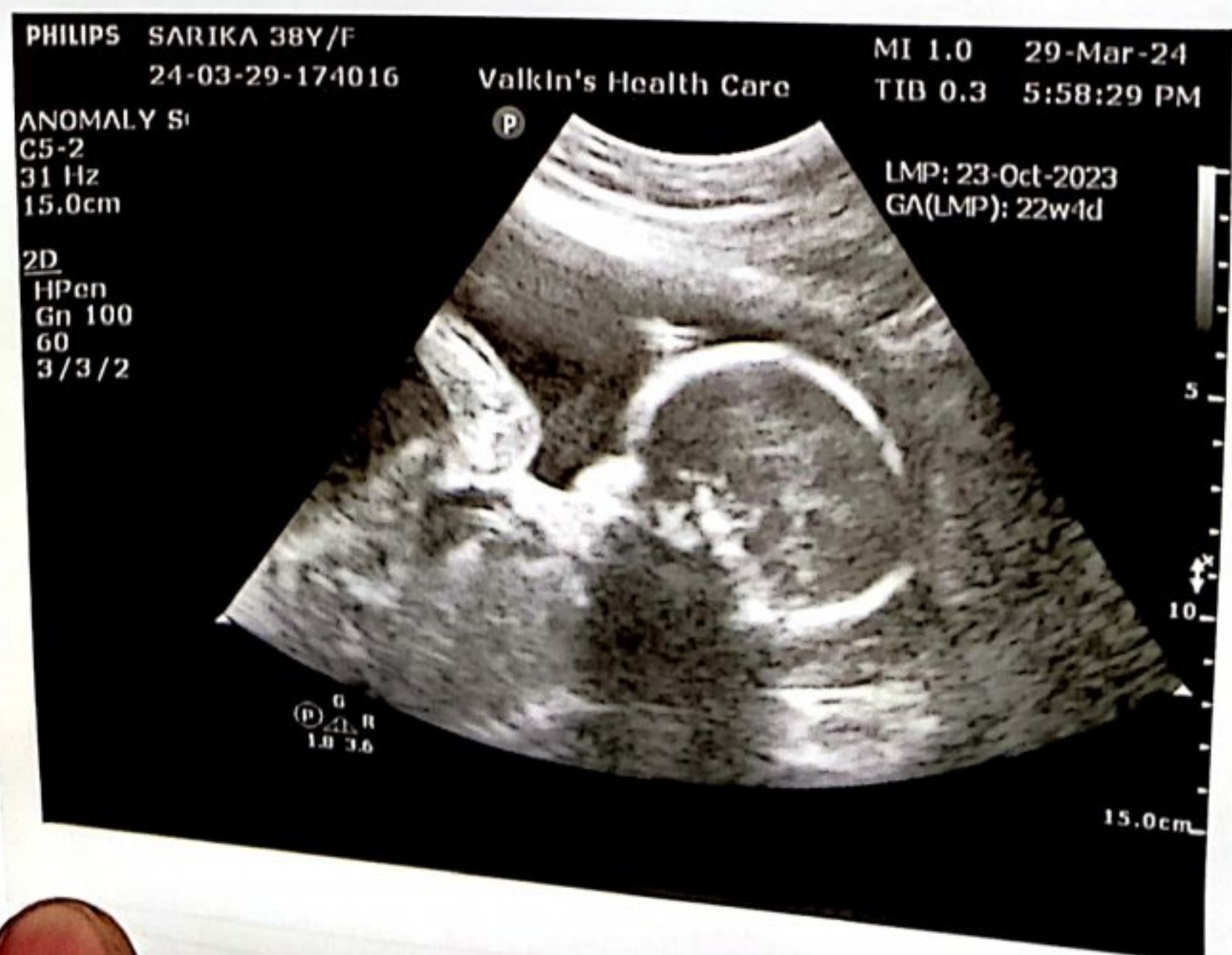

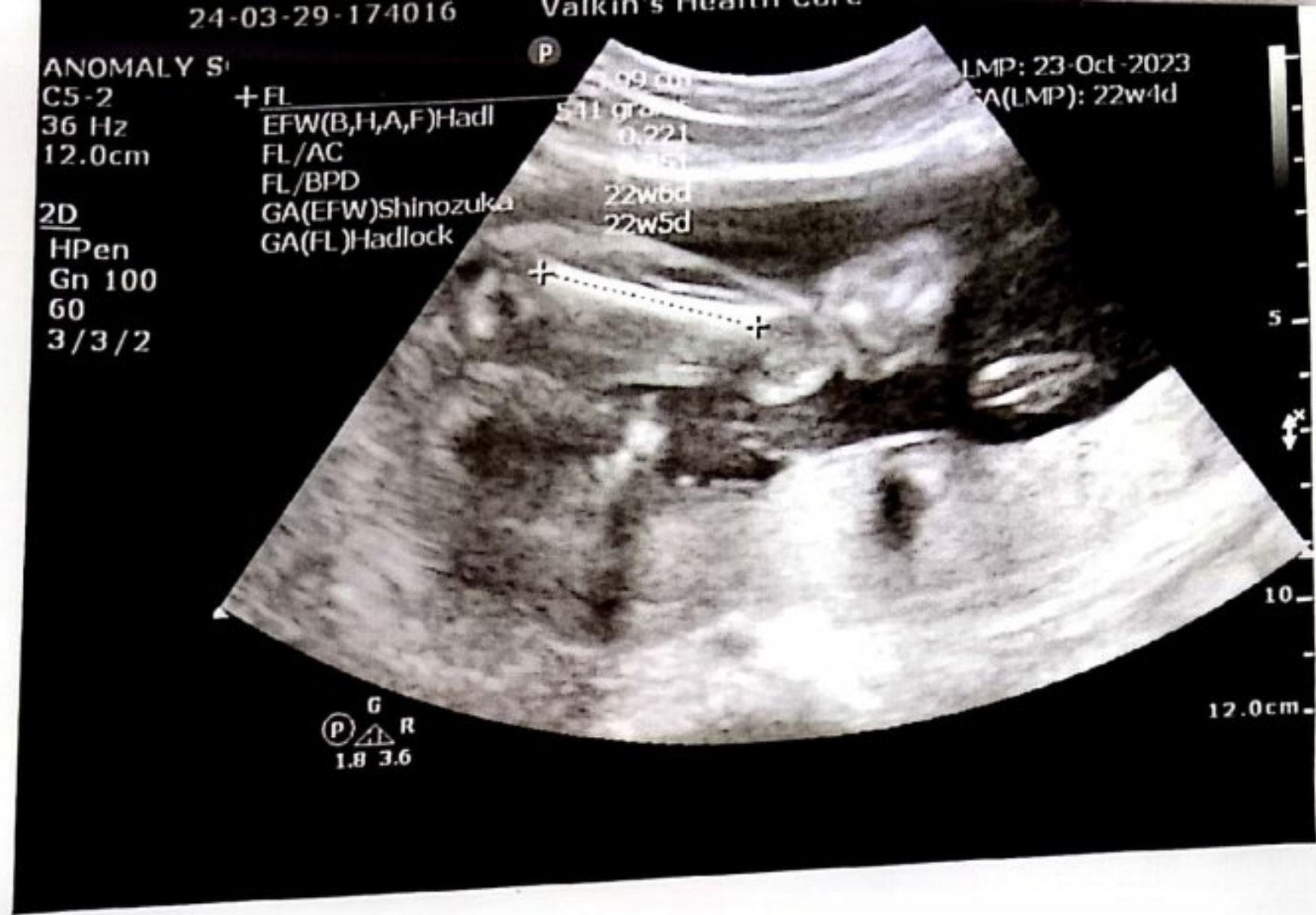

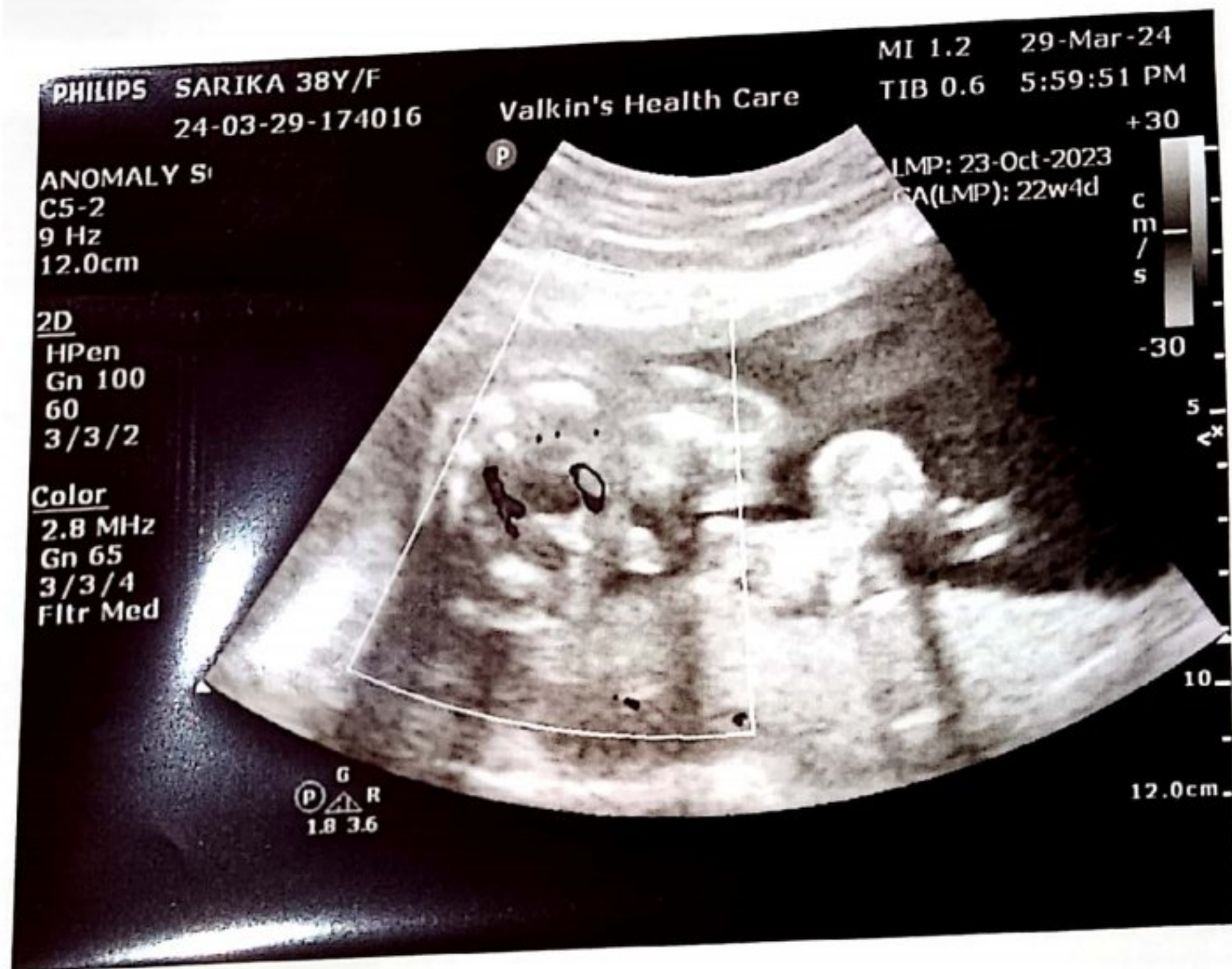

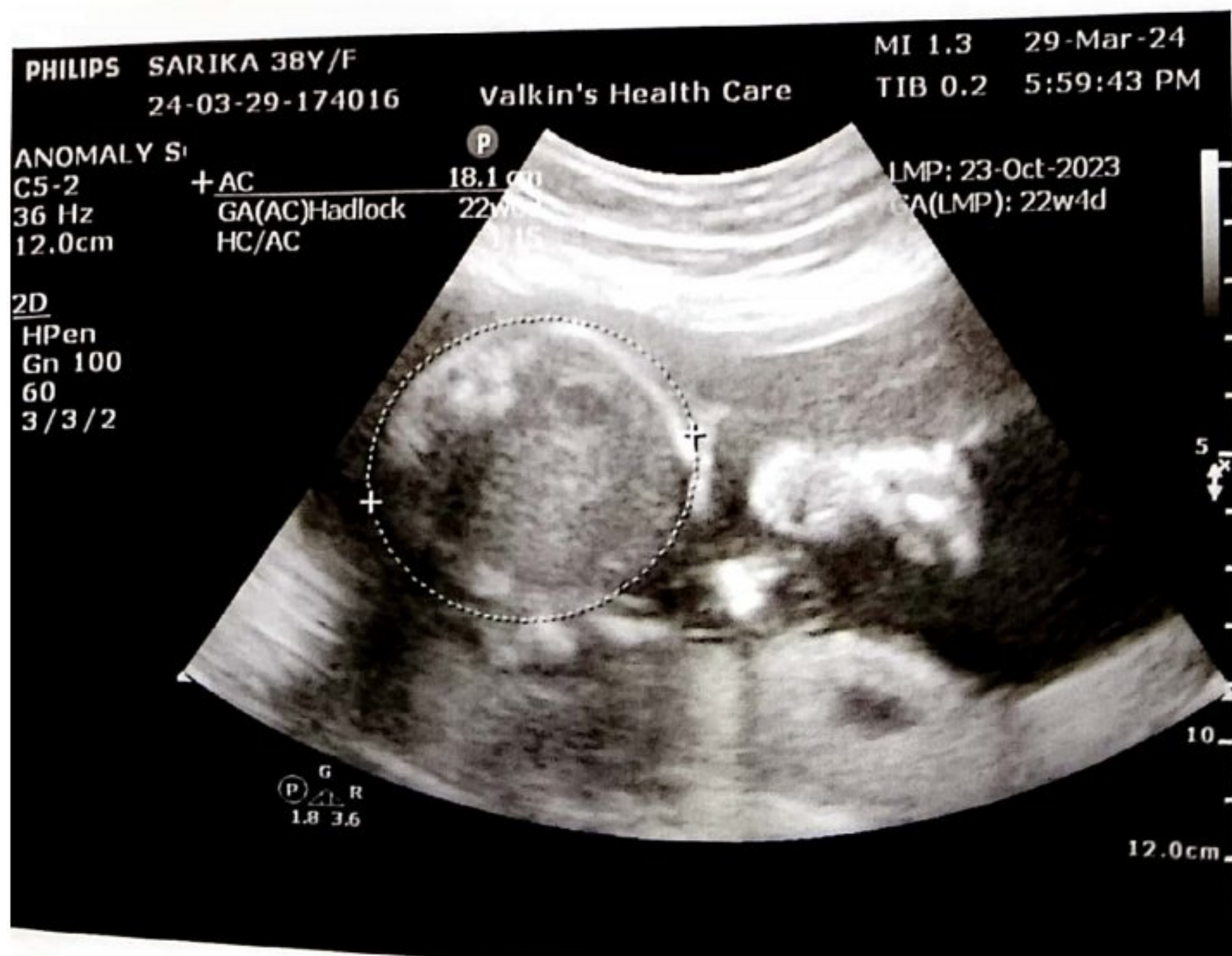

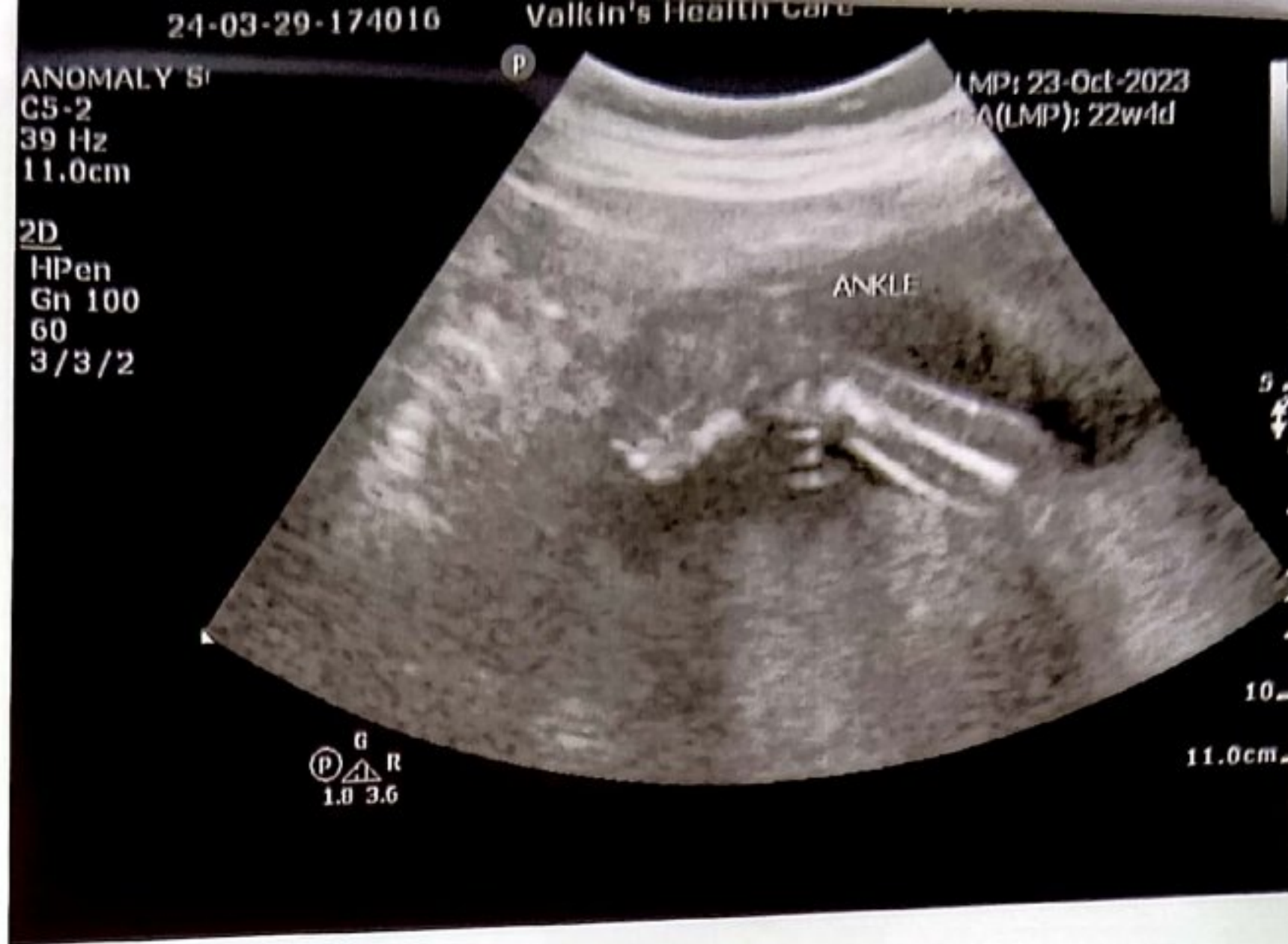

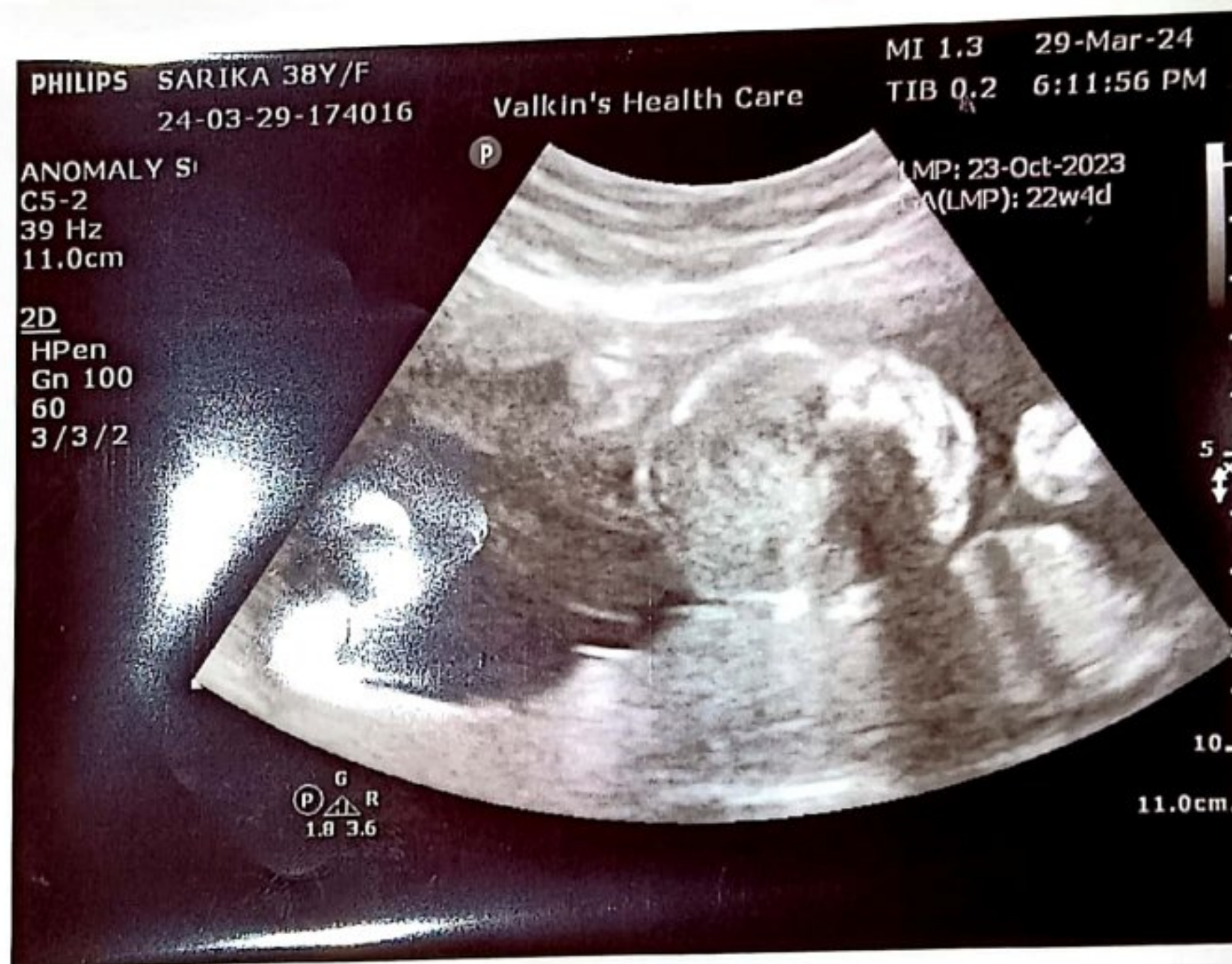

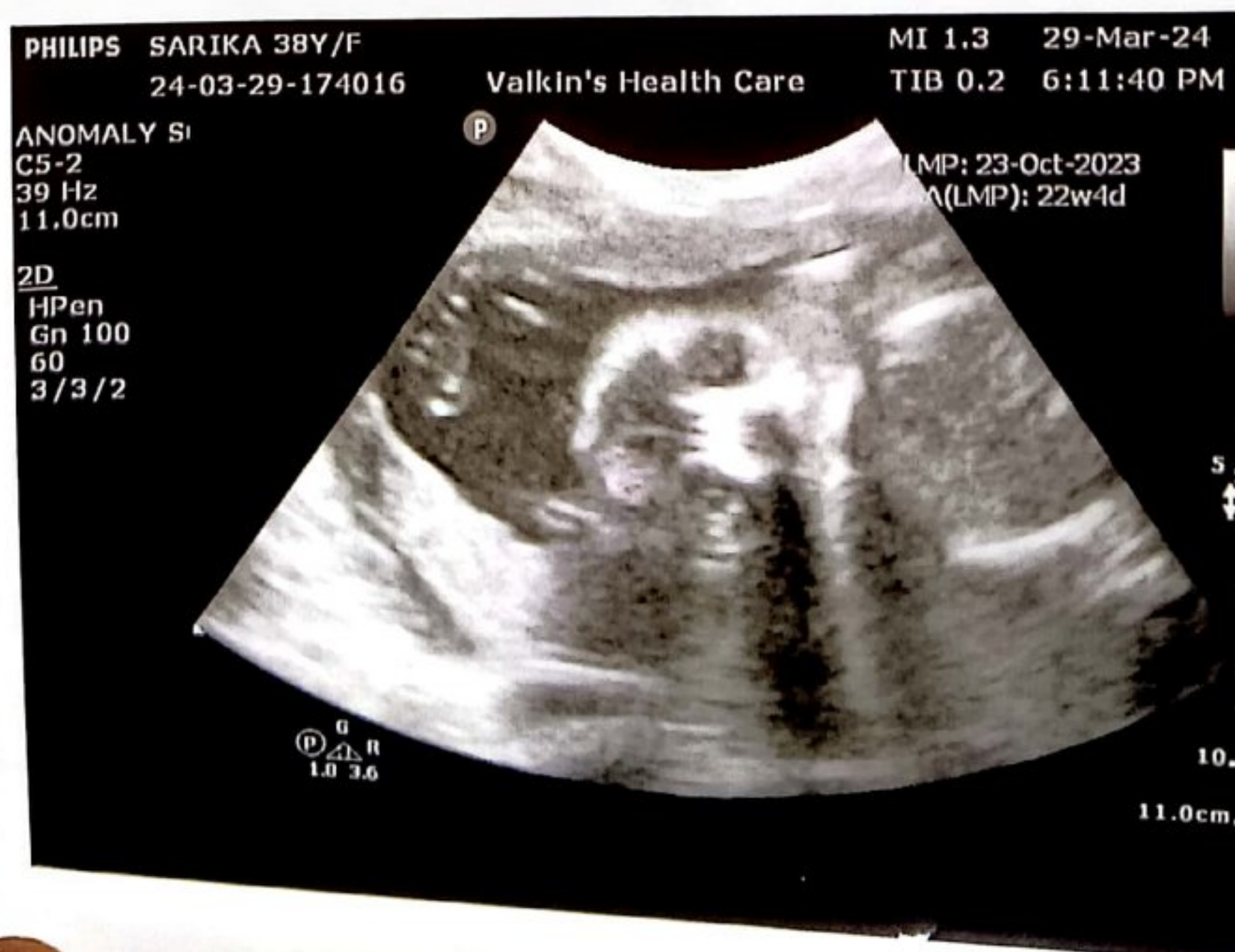

SARIKA 38Y/F

Cranium Measurements

Used In Calc

Cerebellum: 2.24 cm
 Cist Mag: 0.264 cm
 Nuchal: 5.24 mm
 Lat Vent: 5.24 mm
 Posterior: 3.95 mm

Percentile	1	2	3	4	5
12%	2.24				
	0.264				
	5.24				
	3.95				

Long Bone Measurements

Used In Calc

Humerus: 3.61 cm
 RL: 3.07 cm
 Ulna: 3.35 cm
 Tibia: 3.46 cm
 Fibula: 3.42 cm

Percentile	1	2	3	4	5
42%	3.61				
	3.07				
35%	3.35				
60%	3.46				
	3.42				

Calculations

Fetal Heart	Result
2 Beat Pk-to-Pk:	0.897 sec
HR:	134 BPM

Study Date: 29-Mar-2024

MRN: 24-03-29-174016

Page 3 of 3

SARIKA 38Y/F

 Version 2
 Study ID: 6904430
Valkin's Health Care
 Name: SARIKA 38Y/F
 MRN: 24-03-29-174016

Study Date: 29-Mar-2024 05:40 PM

OB

Fetal #: 1

 LMP: 23-Oct-23
 GA(LMP): 22w4d
 EDC(LMP): 29-Jul-24

 Gravida: 0
 Para: 0
Average Ultrasound Age

AUA: 22w4d EDC(AUA): 29-Jul-24

Estimated Fetal Weight

Hadlock(AC,FL,BPD,HC): 541 grams +/- 79.0 grams AUA (Hadlock) 58%tile LMP 58%tile

Gestational Age

+ GA(BPD)Hadlock: 5.31 cm 22w0d +/-12d
 + GA(HC)Hadlock: 20.8 cm 22w6d +/-11d
 + GA(AC)Hadlock: 18.1 cm 22w6d +/-15d
 + GA(FL)Hadlock: 3.99 cm 22w5d +/-13d

Study Date: 29-Mar-2024

MRN: 24-03-29-174016

Page 1 of 3



Scanned with OKEN Scanner

+ GA(Humerus)Jeanty:	3.61 cm	22w3d	(19w5d - 25w1d)
+ GA(Ulna)Jeanty:	3.35 cm	22w6d	(19w4d - 25w5d)
+ GA(Tibia)Jeanty:	3.46 cm	22w6d	(19w5d - 25w4d)
GA(EFW)Shinozuka:	551 grams	22w6d	+/-7d
+ GA(Cerebellum)Chitty:	2.24 cm	22w1d	(20w5d - 23w5d)
RL GA:	3.07 cm	22w2d	
GA FIB:	3.42 cm	22w3d	

Ratios

HC/AC:	1.15 (1.06-1.25)
FL/AC:	0.221 (0.20-0.24)
FL/BPD:	0.751

Basic Measurements

	Used In Calc	Percentile	1	2	3	4	5
BPD:	5.31 cm	30%	5.31				
HC:	20.8 cm	49%	20.8				
AC:	18.1 cm	53%	18.1				
FL:	3.99 cm	49%	3.99				

Study Date: 29-Mar-2024

MRN:24-03-29-174016

Page 2 of 3

SARIKA 38Y/F

Version 2
Study ID: 6904430

Valkin's Health Care

Name: SARIKA 38Y/F	Study Date: 29-Mar-2024 05:40 PM
MRN: 24-03-29-174016	

OB	Fetal #: 1
LMP: 23-Oct-23	Gravida: 0
GA(LMP): 22w4d	Para: 0
EDC(LMP): 29-Jul-24	

Average Ultrasound Age

AUA: 22w4d EDC(AUA): 29-Jul-24

Estimated Fetal Weight

Hadlock(AC,FL,BPD,HC): 541 grams +/- 79.0 grams AUA (Hadlock) 58%tile LMP 58%tile

Gestational Age

+ GA(BPD)Hadlock:	5.31 cm	22w0d	+/-12d
+ GA(HC)Hadlock:	20.8 cm	22w6d	+/-11d
+ GA(AC)Hadlock:	18.1 cm	22w6d	+/-15d
+ GA(FL)Hadlock:	3.99 cm	22w5d	+/-13d

Study Date: 29-Mar-2024

MRN:24-03-29-174016

Page 1 of 3



ANOMALY S

C5-2
32 Hz
14.0cm

+ Cerebellum

x Nuchal

e Cist Mag

GA(Cerebellum)Chitty

2.24 cm
5.24 mm
0.264 cm
22w1d

LMP: 23-Oct-2023
GA(LMP): 22w4d

2D

HPen
Gn 60
60
3/3/2



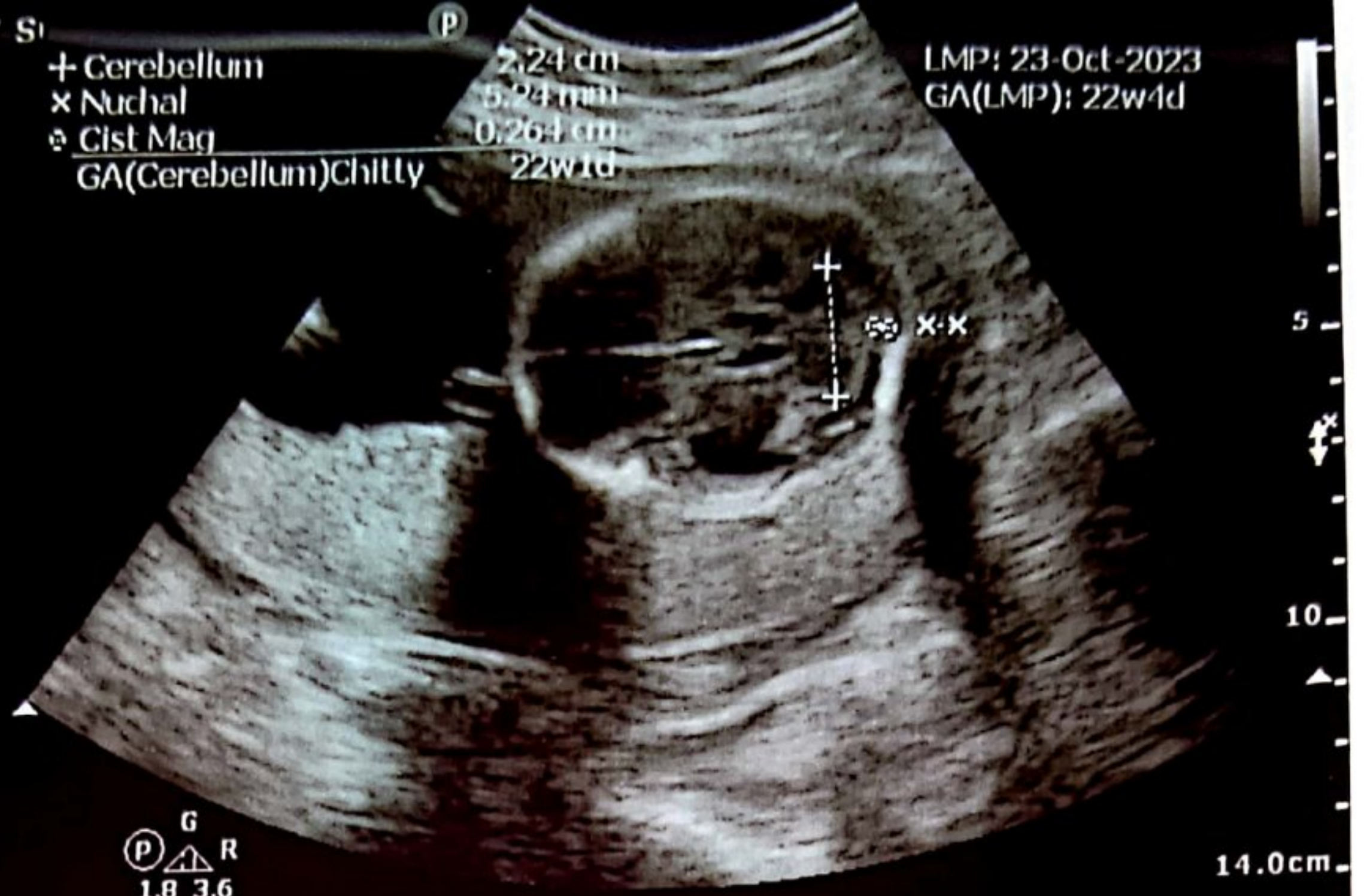

G
P R
1.8 3.6

14.0cm

PHILIPS SARIKA 38Y/F

24-03-29-174016

Valkin's Health Care

MI 1.3 29-Mar-24

TIB 0.3 5:56:26 PM

ANOMALY S

C5-2
32 Hz
14.0cm

+ BPD

x HC

GA(BPD)Hadlock

GA(HC)Hadlock

5.31 cm
20.8 cm
22w0d
22w6d

LMP: 23-Oct-2023
GA(LMP): 22w4d

2D

HPen
Gn 60
60
3/3/2

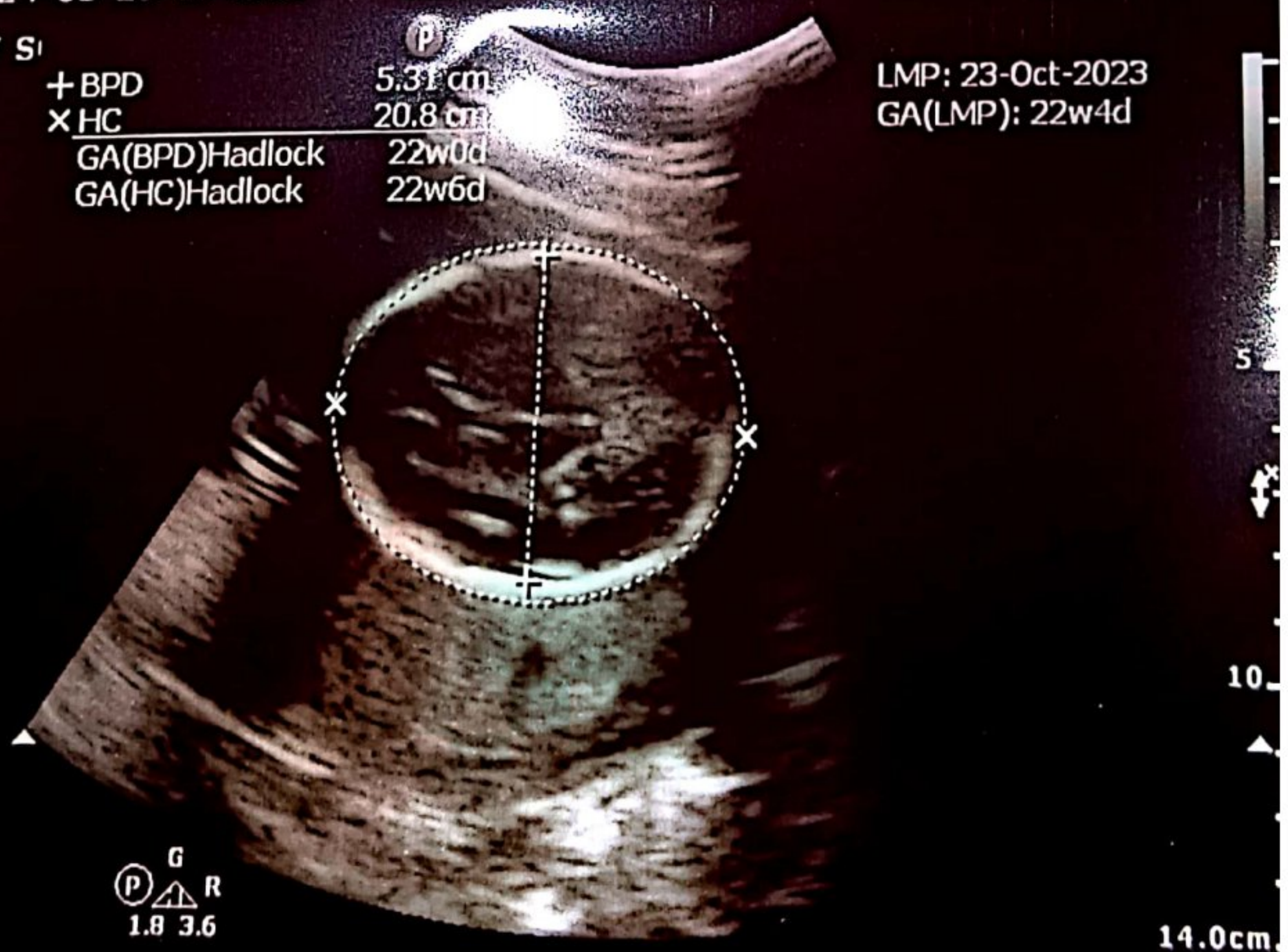

G
P R
1.8 3.6

14.0cm



Scanned with OKEN Scanner







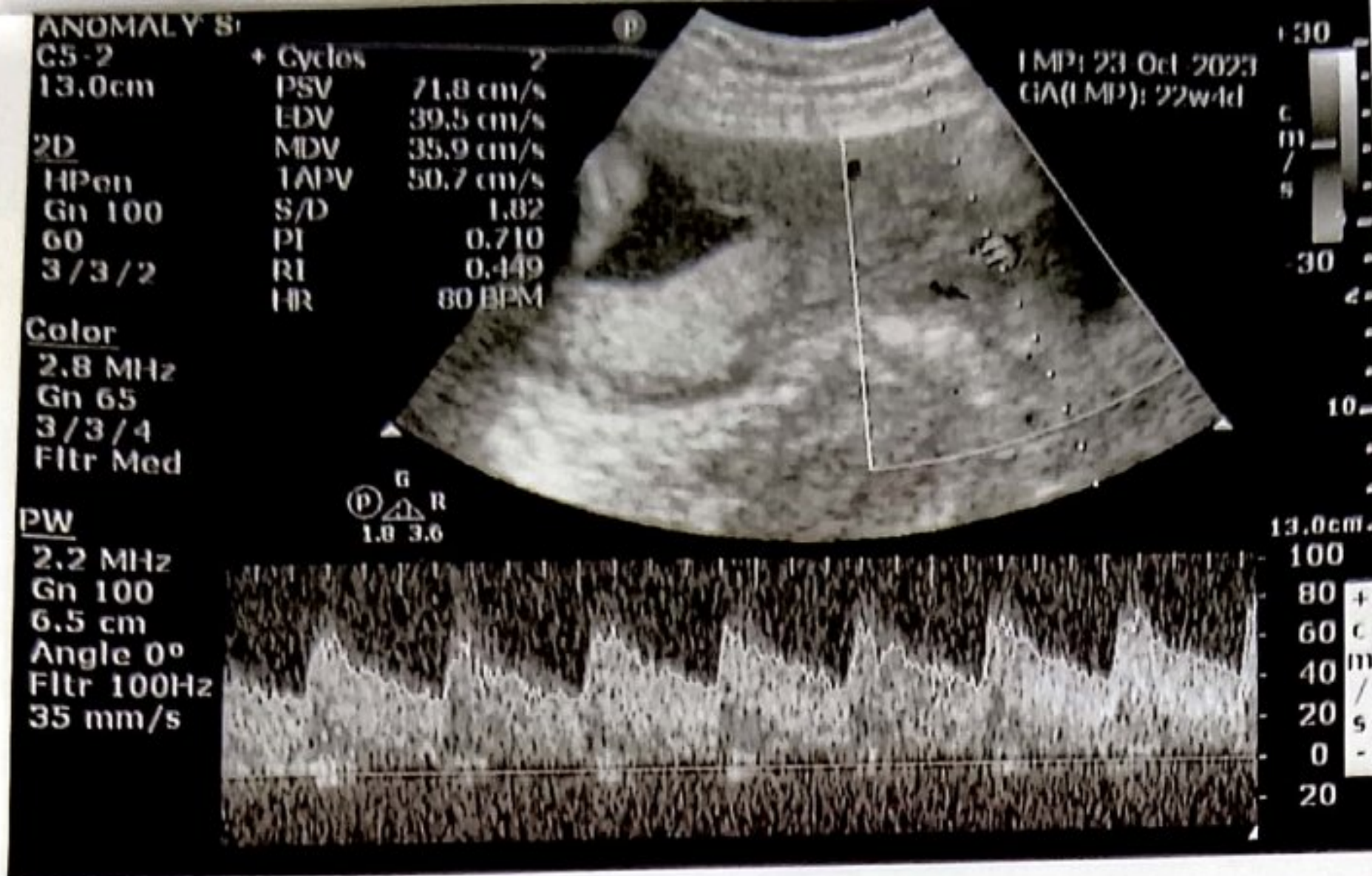

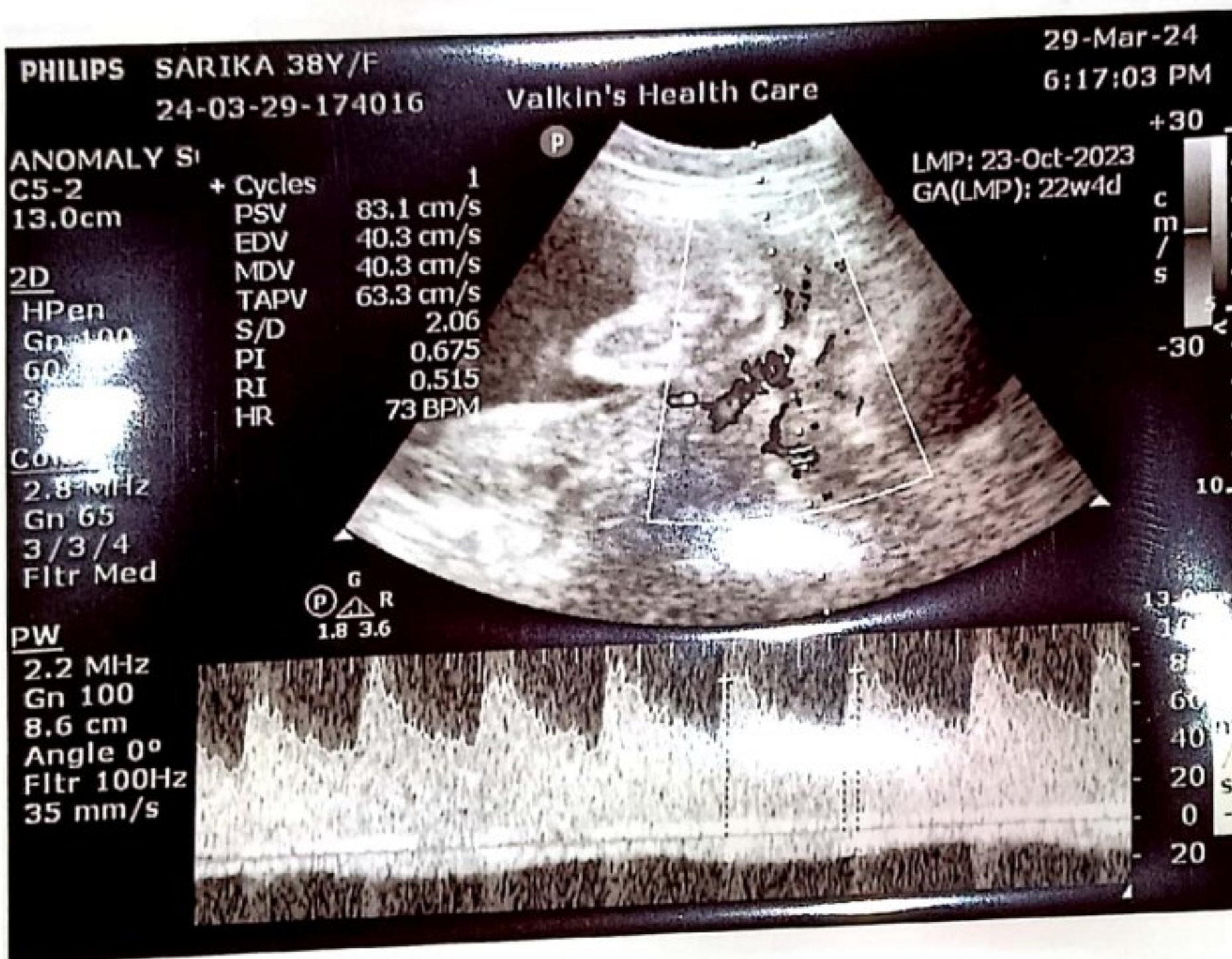

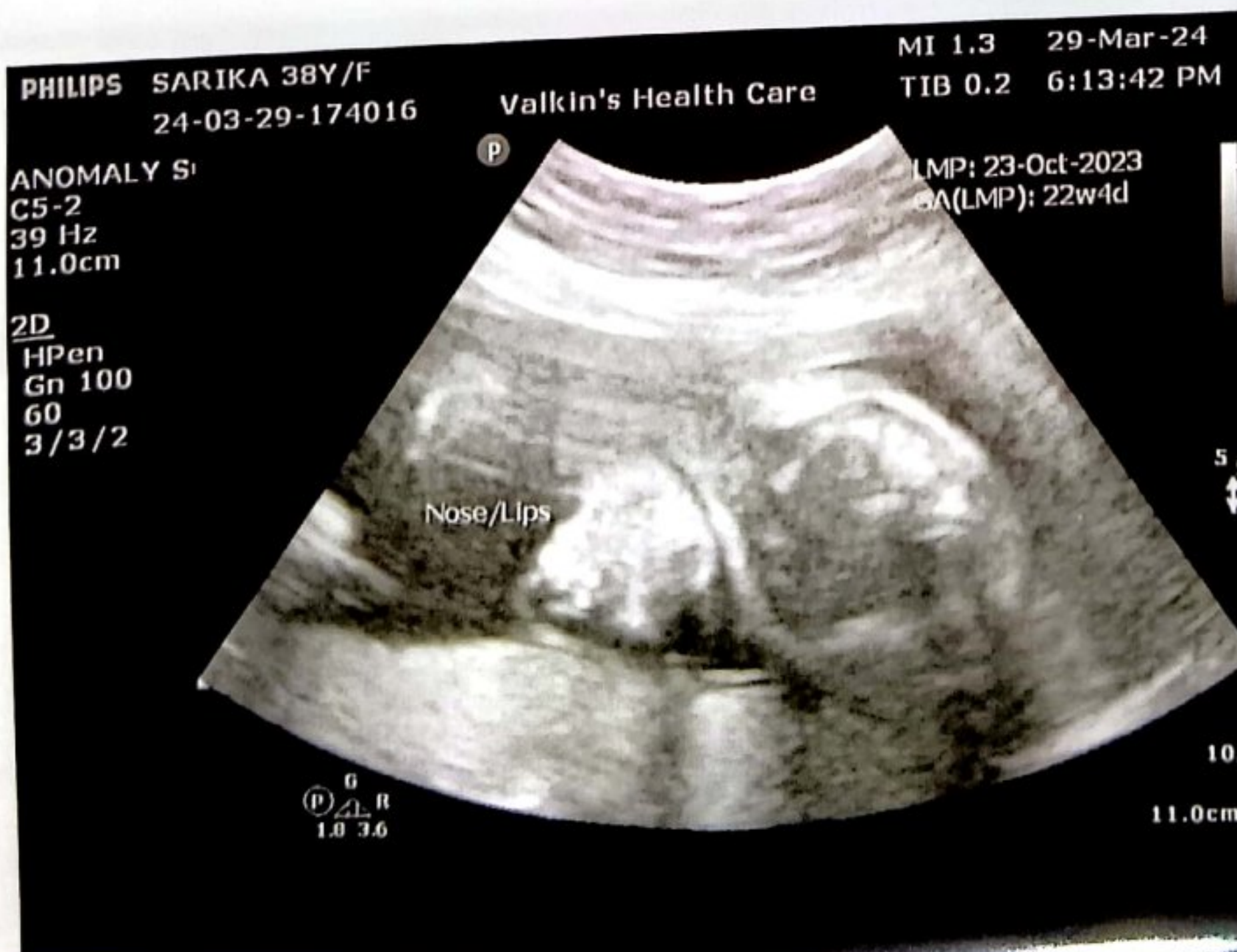

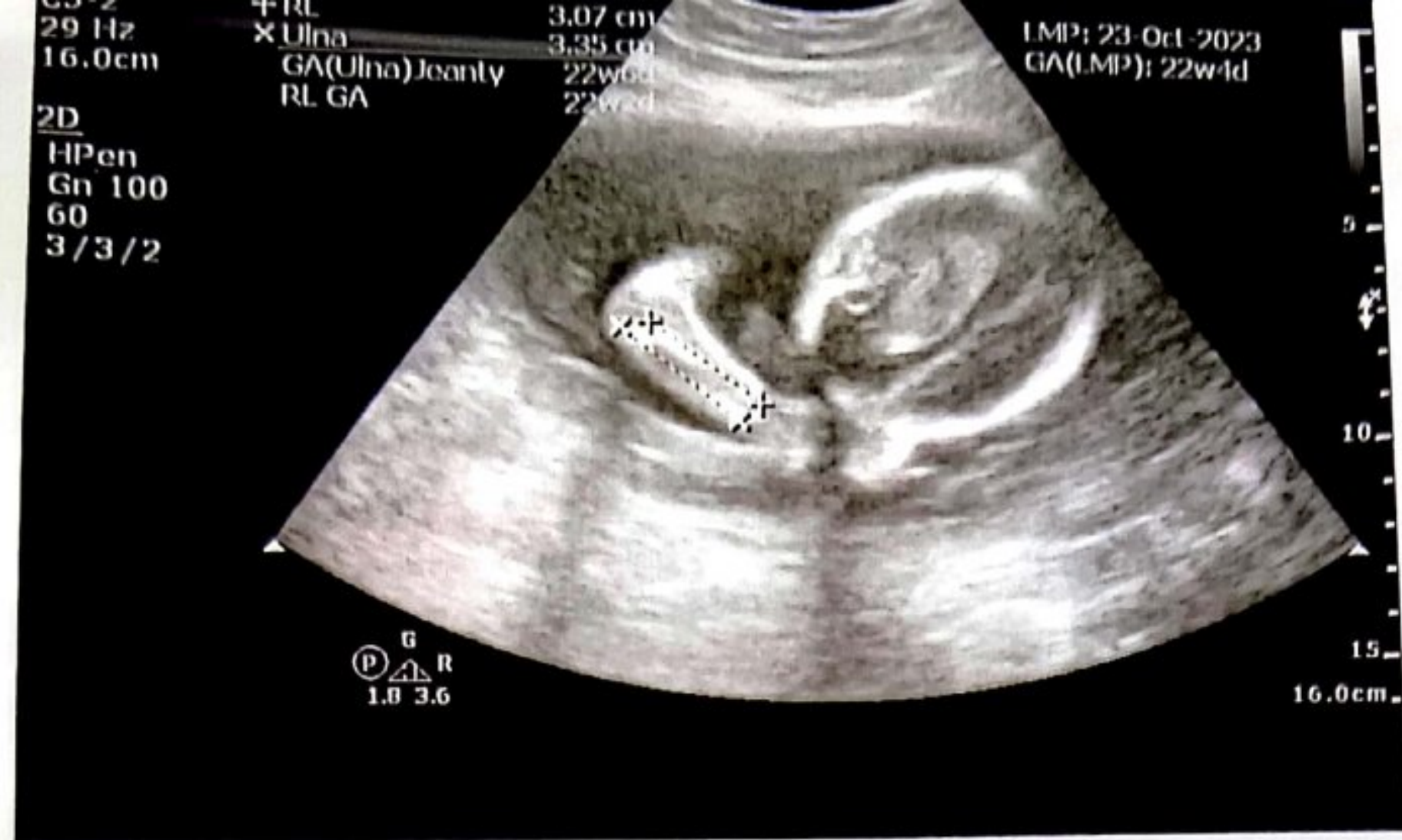

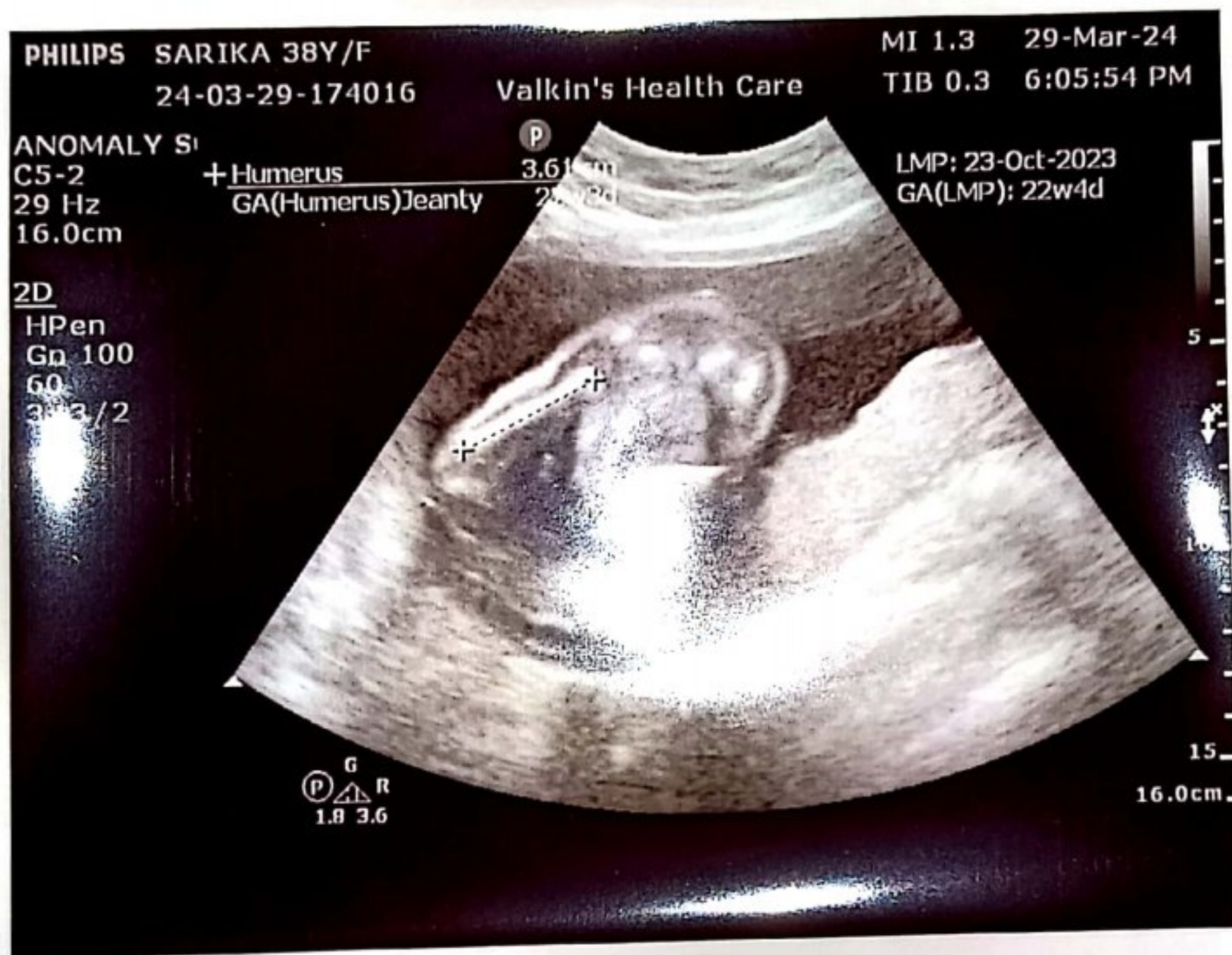

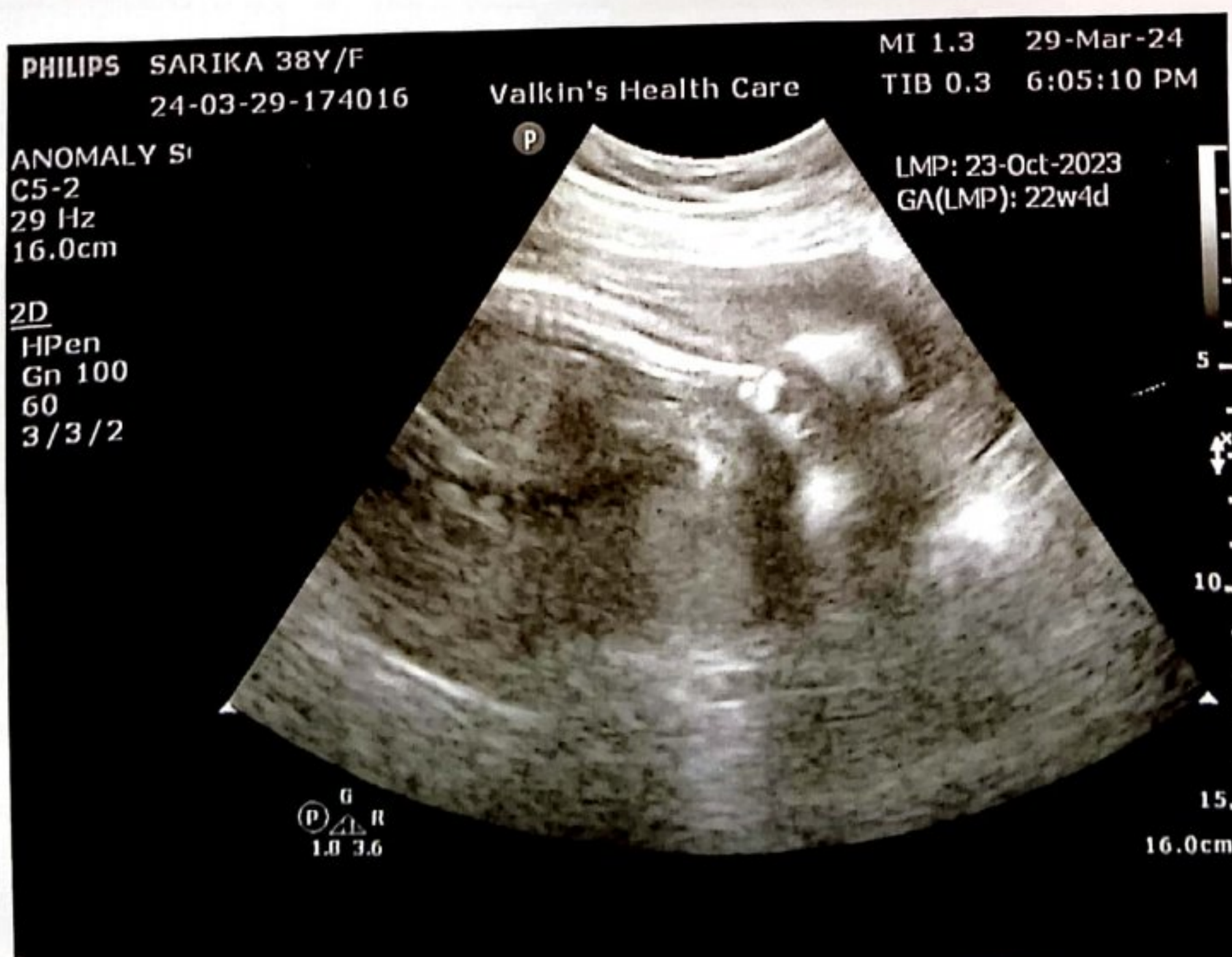

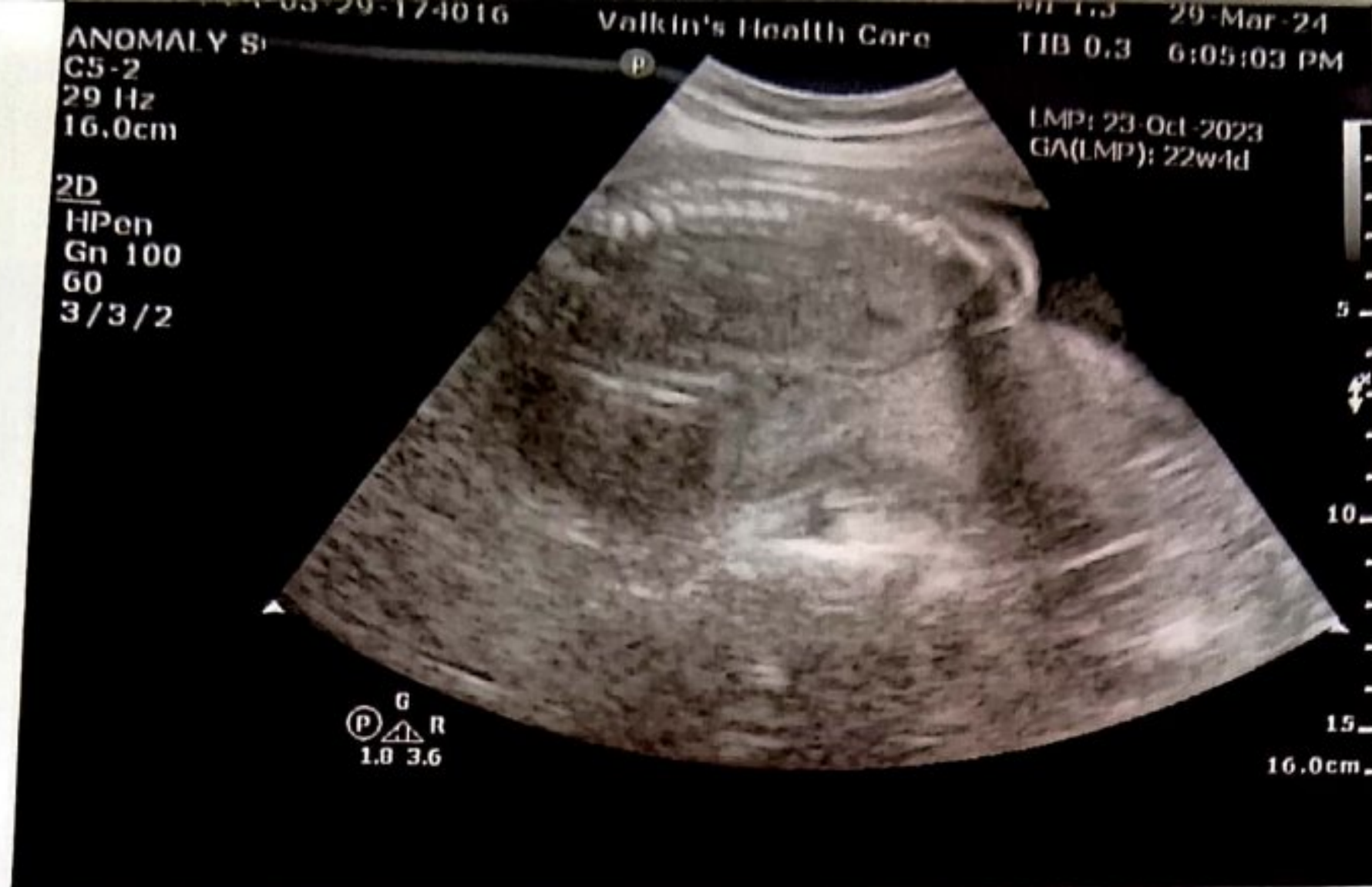

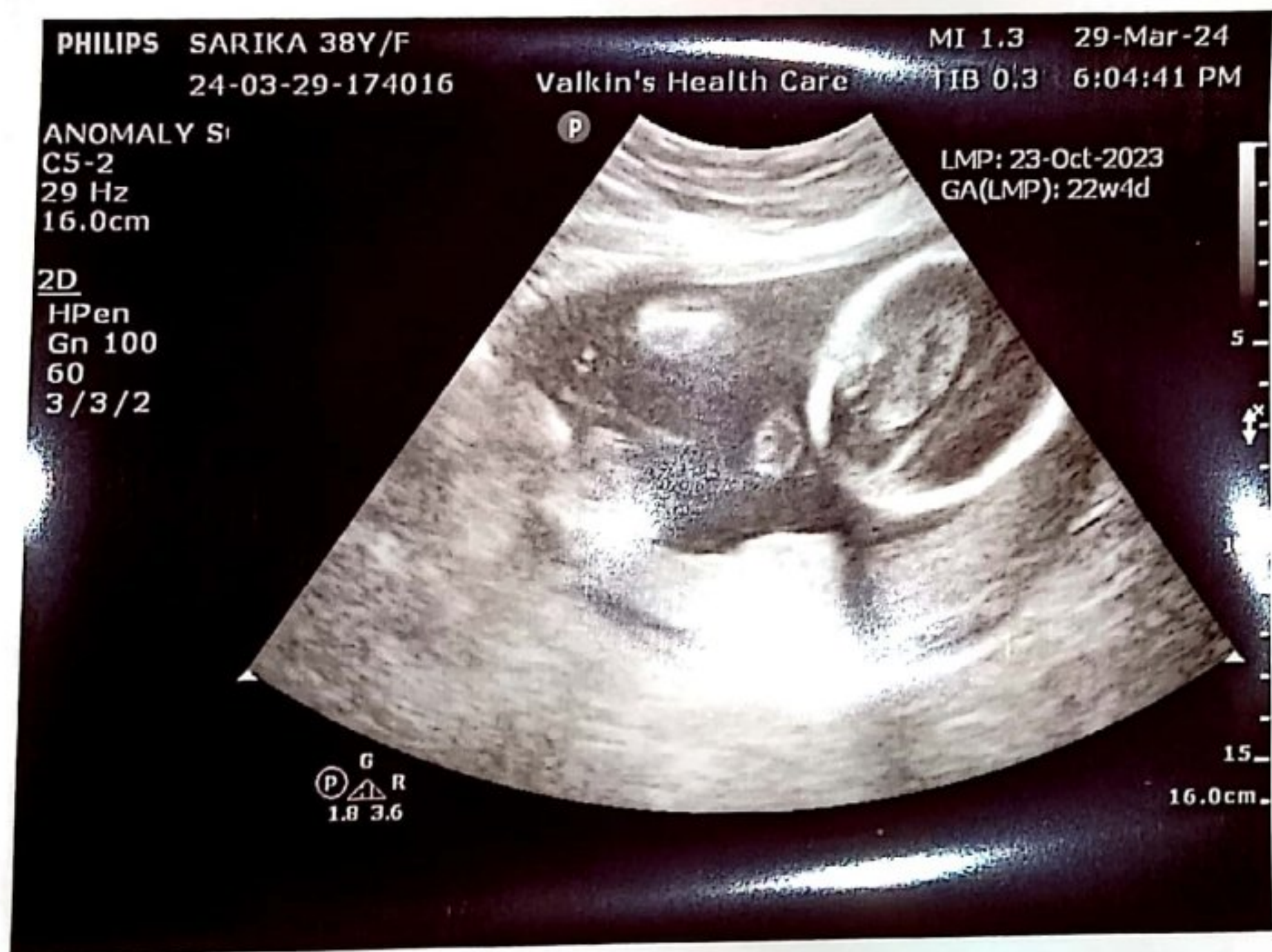

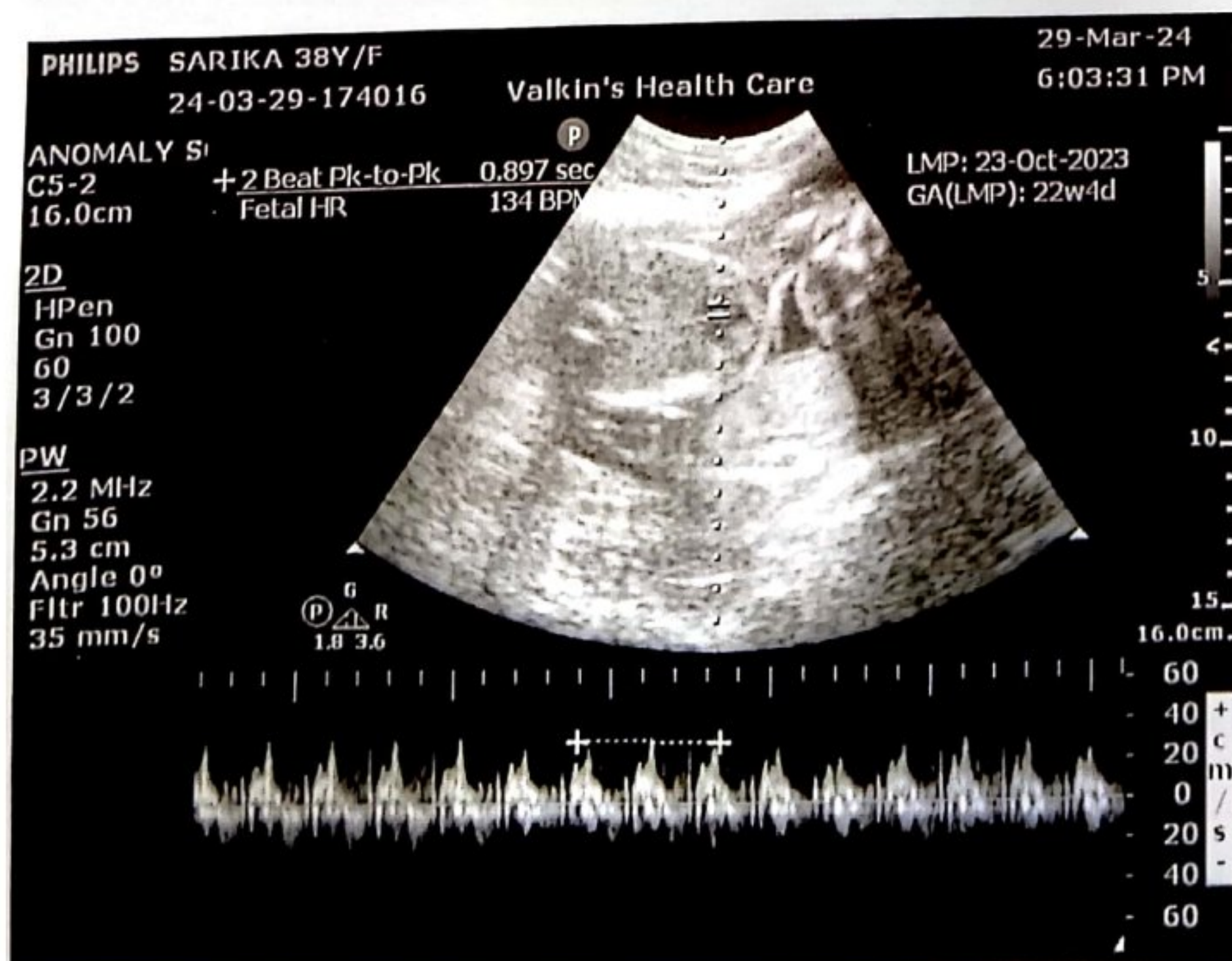

PATIENT NAME:	MRS. SARIKA	AGE/SEX:	38Y/F
DATE:	29/03/2024	REFD. BY:	DR. SWATI JAIN

ANC SONOGRAM (ANOMALY SCAN)

(LMP:23/10/2023)

Single live intrauterine gestation with longitudinal lie & breech presentation (seen at the time of examination).

Stomach bubble & cardiac apex are on same side.

Placenta: posterior mid & lower uterine segment. Grade I maturity. lower pole of placenta 1 cm away from the internal OS.

Low lying placenta.

Cervical length: Measures 4.8 cm.

Liquor: Adequate for gestational age.

Foetal Biometry :

Foetal Heart Rates :		134	B/Min. Regular.			
BPD Measures :	5.31	cm. Corresponds To :	22	Weeks	0	Days.
HC Measures :	20.8	cm. Corresponds To :	22	Weeks	6	Days.
AC Measures :	18.1	cm. Corresponds To :	22	Weeks	6	Days.
FL Measures :	3.99	cm. Corresponds To :	22	Weeks	5	Days.
TIB Measures :	3.46	cm. Corresponds To :	22	Weeks	6	Days.
FIB Measures :	3.42	cm. Corresponds To :	22	Weeks	3	Days.
HL Measures :	3.61	cm. Corresponds To :	22	Weeks	3	Days.
RAD Measures :	3.07	cm. Corresponds To :	22	Weeks	2	Days.
ULNA Measures :	3.35	cm. Corresponds To :	22	Weeks	6	Days.
Average Ultrasound Age Is		22	Weeks	4	Days.	
Average LMP Age Is		22	Weeks	4	Days.	
Expected Date Of Delivery By Ultrasound :			29/07/2024			
Expected Date Of Delivery By LMP :			29/07/2024			
Estimated Foetal Weight Is		541	Gms. $\pm$	79	Gms.	
P.T.O						

P.T.O

Fetal Anatomy

PATIENT NAME:	MRS. SARIKA	AGE/SEX:	38Y/F
DATE:	29/03/2024	REFD. BY:	DR. SWATI JAIN

Head & Neck:

Lateral ventricle at the level of atria measures 3.9 mm.
Cisterna magna measures 2.6 mm.
TCD measures 22.4 mm.
Cavum septum pellucidum is normal.
Nuchal fold thickness measures 5.2 mm.

Face:

Fetal face is seen in coronal and profile views.
Nasal bone seen.
Both orbits, nose and mouth appeared normal.

Spine:

Vertebra and spinal canal appeared normal.

Thorax:

Both lungs seen.
No evidence of pleural or pericardial effusion.
Four chamber cardiac view normal.
Outflow tracts appear grossly normal.

Abdomen:

Stomach and bowel appear normal.
No evidence of ascites.
Bilateral kidneys appear normal.
Bladder appears normal.

Extremities:

All fetal long bones visualized and appear normal for the period of gestation.
Both feet appear normal.

P.T.O



Timing : 7am to 8pm | 24 x 7 Emergency Service

CT Scan | Sonography | Colour Doppler | ECG | ECHO | EEG | X-Ray | Path Lab



Scanned with OKEN Scanner

PATIENT NAME:	MRS. SARIKA	AGE/SEX:	38Y/F
DATE:	29/03/2024	REFD. BY:	DR. SWATI JAIN

Aneuploidy soft markers:

Increased Nuchal fold.	Absent
Absent or hypoplastic nasal bone	Absent
Ventriculomegaly	Absent
Short femur	Absent
Short humerus	Absent
Pyelectasis	Absent
Echogenic bowel	Absent
Intracardiac echogenic focus	Absent

Doppler values as described below:

	PI	RI
Right Uterine Artery	0.6	0.5
Left Uterine Artery	0.7	0.4

Mean PI of uterine arteries – 0.6 (percentile).

IMPRESSION:

- Single live intrauterine gestation with longitudinal lie & breech presentation seen at the time of examination.
- Placenta: posterior mid & lower uterine segment. Grade I maturity. lower pole of placenta 1 cm away from the internal OS.
- Low lying placenta.
- With AUA approx. 22W, 4D $\pm$ 1 W, 0D (EDD: 29/07/2024) with no sonologically demonstrable congenital anomaly at present.
- Fetal cardiac activity seen.
- Estimated Foetal Weight Is: 541 $\pm$ 79 Gms.
- No e/o oligohydramnios.

Suggested fetal echo for detailed cardiac evaluation.

Adv: Quadruple marker correlation.



Dr. Amit Kumar Gautam
DNB Radiodiagnosis
Consultant Radiologist

I HEREBY DECLARE THAT I HAVE NEITHER DETECTED / DECLARED SEX OF UN BORN FETUS. NOT ALL CONGENITAL ANOMALIES CAN BE DETECTED BY SONOGRAPHY. THESE REPORTS ARE FOR ASSISTING DOCTORS, PHYSICIANS IN THEIR TREATMENT AND NOT FOR MEDICO LEGAL PURPOSE AND SHOULD BE RELATED CLINICALLY. * NOT ALL CONGENITAL ANOMALIES ARE DETECTABLE ON SONOGRAPHY. IT DEPENDS ON TIME OF EXAMINATION & POSITION OF FETUS. NO DUPLICATE REPORTS SHALL BE ISSUED. *

This report is for perusal of the doctor only not the definitive diagnosis; findings have to be clinically correlated. Sex of the fetus is not determined here. This report is not valid for medico-legal purposes.

Timing : 7am to 8pm | 24 x 7 Emergency Service

CT Scan | Sonography | Colour Doppler | ECG | ECHO | EEG | X-Ray | Path Lab



Scanned with OKEN Scanner

MSS.

Saxika Puxohit

9300513699

1300

Quadruple Marker

D.O.B - 20/05/1981

Weight - 65 kg.

Last Mentions - 23/10/23

L.M.P

H@ight - 5.1.