

ANAND HEALTH CENTRE

KAGHZI MOHALLA, OLD JAIL ROAD
BIHARSHARIF, BIHAR

Patient Name : PINTU YADAV

Referred By : DR PRABHAT KUMAR

ENDOSCOPY

Age/Gender : 32/Male
Unit No :

Date : 12/03/2024



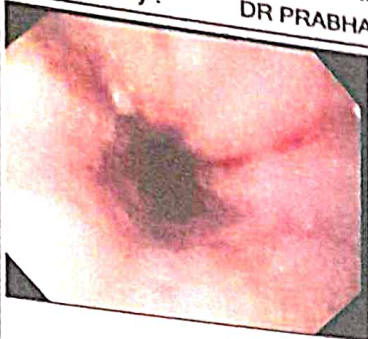

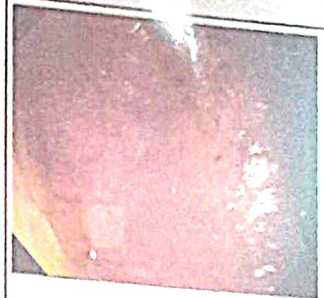

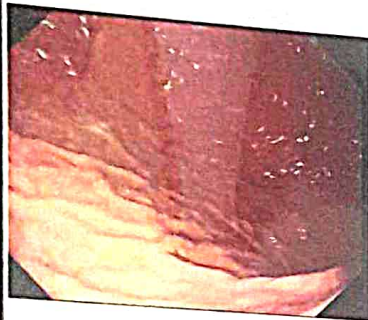

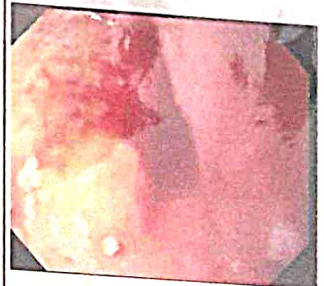

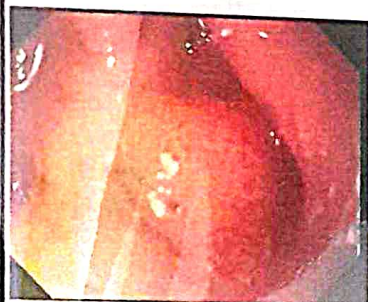

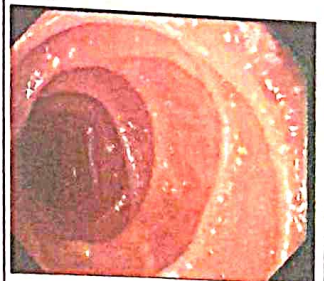

MEDICATIONS : Topical xylocaine Viscous (2%).

PROCEDURE : Esophago-Gastro-Duodenoscopy.

INSTRUMENT : Olympus Video-Endoscopy.

Esophagus : Multiple linear erosion present.

CARDIA : GE Jn. is at 38 cm.

STOMACH :

FUNDUS : Normal.

BODY : Normal.

ANTRUM : Normal.

PYLORUS : Normal.

DUODENUM :

1st Part : A Growth with irregular surface present. Scope is pass with difficulty. Multiple biopsy taken.

2nd Part : Normal.

IMPRESSION : DUODENAL CARCINOMA ?.with REFLUX
ESOPHAGITIS.
ADV - CECT OF WHOLE ABDOMEN

DR. ABHISHEK ANAND

MD, MEDICINE

GASTROENTEROLOGIST