

KUSHAL MATERNITY HOME

27, Ganesh Co-Op Hsg. Society, N-8-A, Cideo
Aurangabad - 431003
Phone No: 0240 2484700

Mr. Mrs. Jyoti Dangle
G: 31 Y
H: F

Date: 03-Apr-2024
Study: NT SCAN
Ref By: SELF

SONOGRAPHY - NT Scan

LMP: 30/12/2023 Gestational age by LMP: 13 wks 4 days EDD by LMP: 8/10/2024

E/o single, intrauterine fetus, with changing lie & presentation.

Fetal cardiac activity within normal limits. Fetal heart rate is ~160/min.

Fetal body parameters are as follows -

CRL: 6.95 cm = 13 Wks 1 day	Right Uterine PI: 1.98
Nuchal thickness is: 1.84 mm.	Left Uterine PI: 1.28

Nasal bone seen.

No e/o Tricuspid regurgitation.

Ductus venosus shows normal spectrum pattern. PI: 1.20

Fetal maturity 13 wks 1 day. (Corresponding with LMP) EDD by USG - 8/10/2024

Fetal Head, abdomen, spine, extremities are normal.

No E/o any sonographically detectable congenital anomalies at this gestational age.

Internal os is closed. Cervical length is ~ 3.12 cm.

Placenta - Posterior, lower uterine segment, grade I.

OPINION: - Single, live, normal fetus of 13 Wks 1 day maturity.

Advice: - Anomaly scan between 19-20 weeks.

(All measurements including estimated foetal weight, are subject to statistical variation. Not all congenital anomalies can be ruled out in USG.)

Dr. Tapan Pradeep
M.B.B.S., D.G.O.

Name: Mrs. Jyoti Damle
Age: 31 Y
Sex: F

Date: 03-Apr-2024
Study: NT SCAN
Ref By: SELF

Dr. Tapan Pradeep
M.B.B.S., D.G.O.





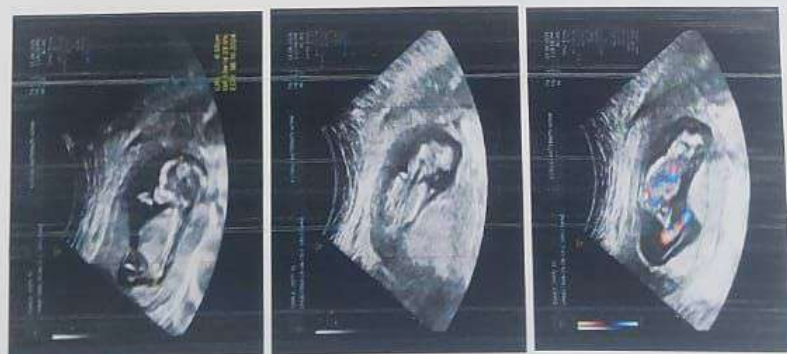

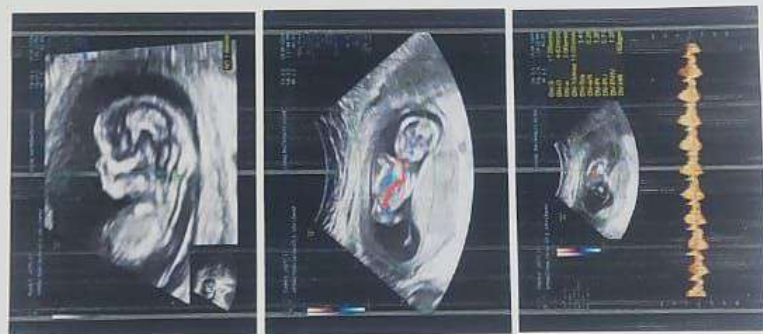

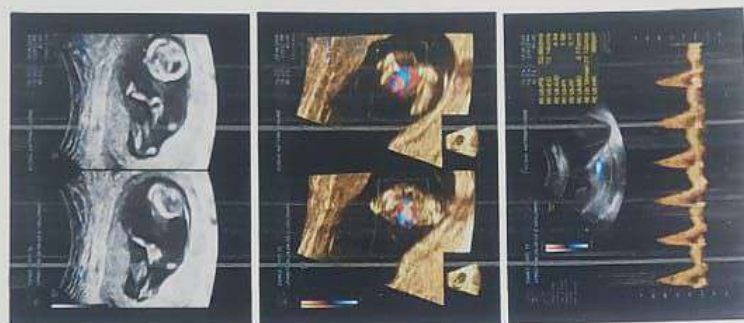

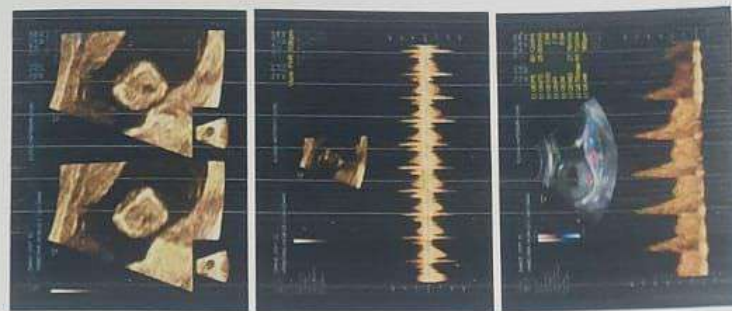

Kushal Maternity Home & Sonography Center

27, Ganesha Co-op Housing Society, Rajarang Chaur, H-B Cidco, Aurangabad-431001
ph-0240-02484700, Mo-9028727852, 9850628738

Dr. Nirmala R. Asolekar

Hos. Reg No 32

M.B.B.S., D.G.O.

Reg. No 53341

Consultant Obstetrician & Gynaecologist

Dr. Tapan Nirmala Pradeep

M.B.B.S., D.G.O.

Reg. No 2914054299

Mob. 9850628738



UHID : KMH 1413
Patient Name : Mrs Jyoti Anil Damle
Age : 31 Female
Mobile No. : 8149498931
Address : Ram Nagar Cidco

Date : 03-Apr-2024

OPD ID : 09/25

BP : 111/85

Pulse : 132

Weight : 70 kg

Temp : 97 °F

SPO2 : 99

CAD/HD : nil

Thyroid : nil

Diabetes : nil

Hypertension : nil

Chief Complaints : c/o morning sickness

History : G3 P1 L0 A1 D1, LMP- 30/12/23, GA- 13 wks 4 days
G1- missed abortion 2 month- 2018
G2- FTND/ IUFD - cord prolapse / f- 3 kg / oct 2023
G3- P.P

Allergie : no

Gen.Examination : P/A Uterus JP No Tenderness

Diagnosis : EARLY PREGNANCY WITH BOH

Diagnosis : G3-P1-L0-A1-D1

Rx

Medicine	Dossage	Duration	Qty	Instruction	Remark
1) D9 CAP	स १- दु ०- स ०	30Days	30	न्याहारी नंतर	
2) CALDON MCP TAB	स ०- दु १- स ०	30Days	30	दुयारी जेवणांतर	
3) FE NEXT TAB	स ०- दु ०- स १	30Days	30	रात्री जेवणांतर	
4) ECOSPRIN 150MG TAB	स ०- दु १- स ०	30Days	30	After Lunch	

Followup Date : 03-May-2024

Follow-up Instructions : ADV. USG OBST NT SCAN ON 3/4/24
ADV. DOUBLE MARKER TEST

Dr. Nirmala R. Asolekar
M.B.B.S., D.G.O.
Reg. No. 53341

शनिवार सायंकाळ व सोबवार बाह्य रुग्ण विभाग बंद राहिल. २४ तास अत्यावश्यक सेवा उपलब्ध