

29

MRS - Dolly Barak. 33/P

Double Marker.

DOB - 9-10-1989

Height - 4.5 ft -

Weight - 49.8 kg.

डॉ. अंकिता विजयवर्गीय

एम. बी. बी. एस., डी. एम. आर. डी
एम. आर. आई. फेलोशिप :
नानावटी हॉस्पिटल, मुंबई
हिंदुजा हॉस्पिटल, मुंबई
पूर्व रेडियोलॉजिस्ट :
फोर्टिस हॉस्पिटल, नोएडा
जी. टी. बी. हॉस्पिटल, दिल्ली
रीजेंसी हॉस्पिटल लिमिटेड, कानपुर
जवाहर लाल नेहरू कैंसर हॉस्पिटल, भोपाल

DR. ANKITA VIJAYVARGIYA MBBS, DMRD

MRI FELLOWSHIPS :

- NANAVATI HOSPITAL, MUMBAI
- HINDUJA HOSPITAL, MUMBAI

FORMER RADIOLOGIST AT:

- FORTIS HOSPITAL, NOIDA
- G.T.B HOSPITAL, DELHI
- REGENCY HOSPITAL LTD, KANPUR
- JAWAHAR LAL NEHRU CANCER HOSPITAL, BHOPAL

FMF Certified from
Fetal Medicine Foundation
Reg. No. MP-8932

PATIENT'S NAME : MRS. DOLLY

AGE/SEX : 33Y/F

REF. BY : DR. POOJA SHRIVASTAVA (MBBS, MS)

DATE : 03.04.2024

OBSTETRIC USG (EARLY ANOMALY SCAN)

LMP: 08.01.2024

GA(LMP):12wk 2d

EDD : 14.10.2024

- Single live fetus seen in the intrauterine cavity in variable presentation.
- Spontaneous fetal movements are seen. Fetal cardiac activity is regular and normal & is 156 beats /min.
- PLACENTA: is grade I, anterior & not low lying.
- LIQUOR: is adequate for the period of gestation.

Fetal morphology for gestation appears normal.

- Cranial ossification appears normal. Midline falx is seen. Choroid plexuses are seen filling the lateral ventricles. No posterior fossa mass seen. Spine is seen as two lines. Overlying skin appears intact.
- No intrathoracic mass seen. No TR .
- Stomach bubble is seen. Bilateral renal shadows is seen. Anterior abdominal wall appears intact.
- Urinary bladder is seen, appears normal. 3 vessel cord is seen.
- All four limbs with movement are seen. Nasal bone well seen & appears normal. Nuchal translucency measures 2.0 mm (WNL).
- Ductus venosus shows normal flow & spectrum with positive "a" wave (PI ~ 0.79)

FETAL GROWTH PARAMETERS

■ CRL 63.2 mm	~	12 wks	5 days of gestation.
---------------	---	--------	----------------------

- Estimated gestational age is 12 weeks 5 days (+/- 1 week). EDD by USG : 11.10.2024
- Internal os closed. Cervical length is WNL (30.5 mm).
- Baseline screening of both uterine arteries was done with mean PI ~ 0.98 (Low for gestation).
- Date of last delivery 19.05.2021 .
- Gestation at delivery of last pregnancy 38 weeks 3 days.

IMPRESSION:

- Single, live, intrauterine fetus of 12 weeks 5 days +/- 1 week.
- Gross fetal morphology is within normal limits.

Follow up at 19-22 weeks for target scan for detailed fetal anomaly screening.

Declaration : I have neither detected nor disclosed the sex of the fetus to pregnant woman or to anybody. (It must be noted that detailed fetal anatomy may not always be visible due to technical difficulties related to fetal position, amniotic fluid volume, fetal movements, maternal abdominal wall thickness & tissue echogenicity. Therefore all fetal anomalies may not be detected at every examination. Patient has been counselled about the capabilities & limitations of this examination.)

(DR. ANKITA VIJAYVARGIYA)



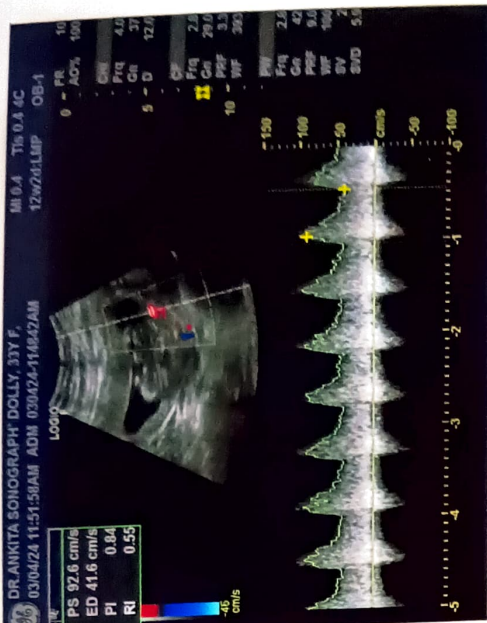

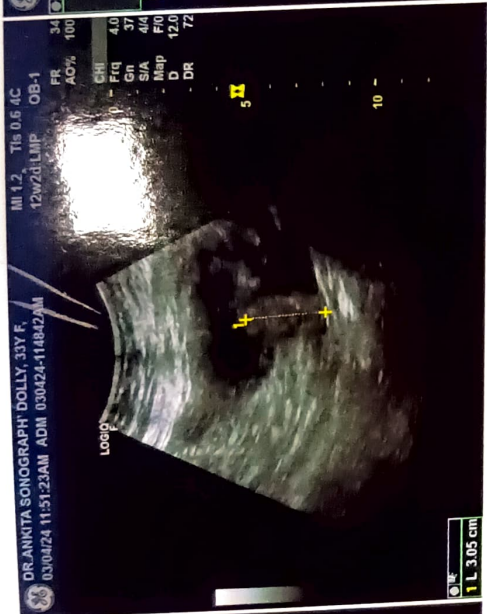

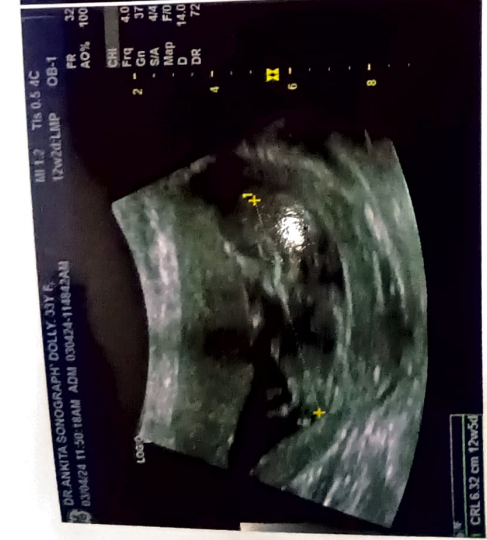

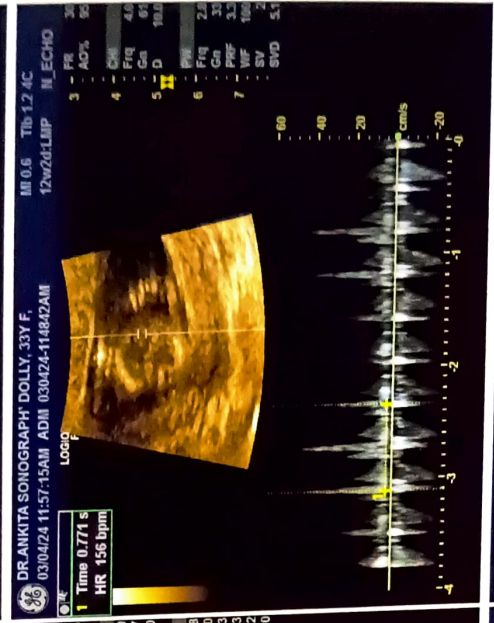

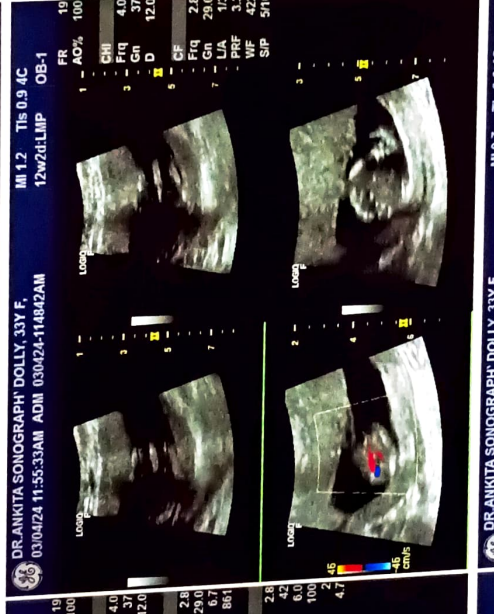

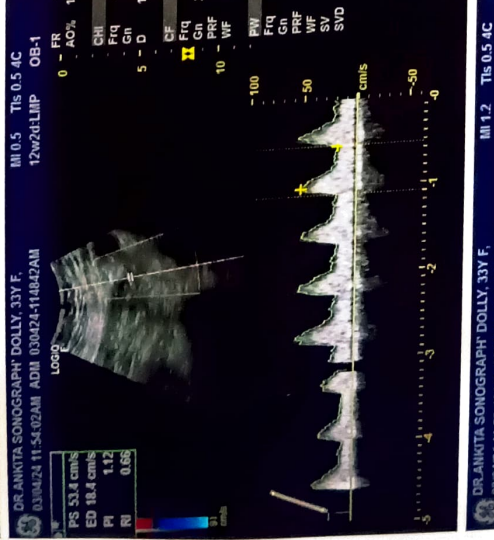

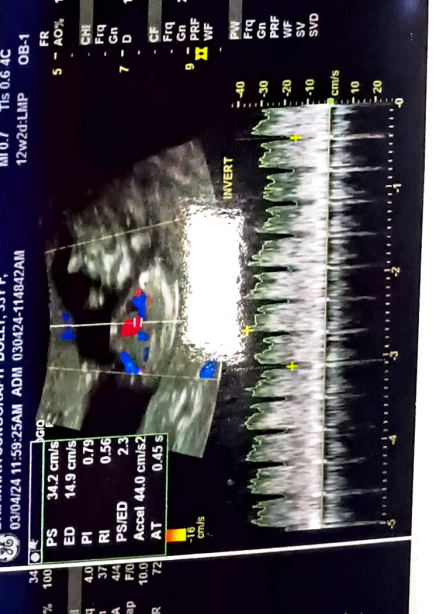

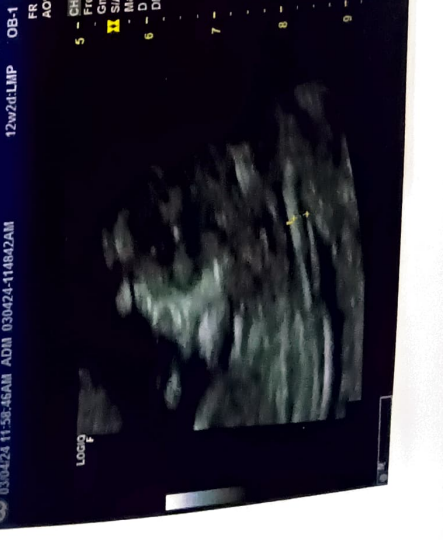

Dr. Pooja Shrivastava

MBBS
MS (Obstetrics & Gynaecology)

Reg No. MP-4298

Trained in : Gynaecological Endoscopy Laparoscopy & Hysteroscopy. Obstetric & Gynaecological Ultrasonography Laparoscopic Sterilization & Family Planning



- Ex. Resident Gynaecologist MY Hospital Indore.
- Trained in Obstetric Ultrasonography, Wadia Hospital Mumbai.
- Ex. Consultant Gynaecologist and Sonologist Urban RCH programme J P Hospital, Bhopal.

Obstetrician & Gynaecologist

Consultation fee valid for 3 visits/15 days whichever is earlier in routine
hours only (Monday to Saturday)



Name : MRS. DOLLY BARAIK

Age/Sex : 33 Years / Female

LH-A-004460

Address : Hig 14 Uma Vihar Colony Lalita Nagar K Mobile No.: 9755557561

Date : 29-Mar-2024

Rx

1.2 hrs

Adv
Obstetric
NT NB
Scan

on
2/4/24

low

R

DA Nausea on 1HS

DA Solvent in

DA Mycosis 50% on 4

Sx enter 3HP m-6

low
scan

k

BP-105/66

Pulse-94/m

SpO2-99%

Temp-96.2F

CO2-49.7/k

3 APR 2024

Heavy from mission

BP 106/62

Pulse 108/min

wt 49.8 kg

Temp 99°F

Adm
Dante
under
the

B

100 lbs Ryanair 50 miles

0 lbs gentle 100

0 lbs gentle 100

2 lbs Harper 100 lbs

0 lbs Nansen 100 lbs

Temp



.10 d

Dante
F
Lipman

D