

Harajyoti Deka, MBBS, M.S. (Gau)
Obstetrician & Gynecologist

স্ত্রী আৰু প্রসূতি ৰোগ বিশেষজ্ঞ

Regd. No.- 16769 (MCI)

Phone : 8011828774

G₂P₁-0¹2₂
SVB

→

L₁ 7/11/23

E 14/8724

USG 11/8724

at. 9W4D.

P/I/C/O/D -

Pulse - 80.

B.P. - 110/70

Chest -

Cvs - 1m

P/A - Uterus - 12cm.

FM - FHR -

PUC -

PV -

ADVICE:

● Blood Group AB+

● Hb% 10.3

● RBS 92

● S. Creatinine 0.8

● TSH 1.4

● VDRL

● HIV 1&2

● HBsAg

● Urine : R/E & C/S

● USG

Mrs. Meghali Banerjee.

33712

Wt 54kg

B
38 ①. Fc Vanta - AG -

②. 1 to 2 r - Hs.

38 ③. Lp. Calcit - m. > r -

④. Lp. Ract - D > r - (TS)

⑤. 2 ym. S.

10m. 17 r.

38 ⑥. Cap. Livhat - Sem. > r - Hs.

USG. gynec. Uter. (MT Scan)

- Double marker.

- RBS, TSH.

Harajyoti

20/2/24

13/3/24

Anomaly Scan. (7/4/24)

Radiology Report

Reg ID	: 302/04/24	Reg. Date/Time	: 09-Apr-2024/12:57:41 PM
Name	: MEGHALI BARUAH / 9864772859	Printing Date/Time	: 09-Apr-2024/01:20:27 PM
Age/Sex	: 33 Years / Female		
Ref. By	: Dr. HARAJYOTI DEKA, MBBS, M.S		

USG OF ANOMALY SCAN

LMP: 07.11.2023 Gestational Age by LMP: 22 weeks 0 day. EDD by LMP: 13.08.2024

Single live fetus is seen in variable presentation at the time of scan.

Fetal cardiac activity well visualized. FHR - 143 bpm.

Placenta is located in fundus posterior and not low lying. Grade 0 maturity.

Cervix appear normal in length (41 mm).

Liquor volume is adequate for the period of gestation. Largest pocket measures = 50 mm.

Fetal parameters are as follows:

BPD - 56 mm 23 wks 2 days

HC - 203 mm 22 wks 3 days

AC - 160 mm 21 wks 1 day

FL - 39 mm 22 wks 6 days

Estimated Fetal Weight -- 468 gm.

Gestational age by USG: 22 weeks 3 days.

EDD by USG: 10.08.2024

No gross fetal congenital malformation could be seen.

CNS:

- No hydrocephalus seen.
- No anencephaly seen.
- Posterior fossa is normal.
- Transverse cerebellar diameter is normal.
- Cisterna magna shows normal diameter.

SKULL & FACE:

- Normal skull bone ossification seen.
- Skull shape is normal.
- Facial & nasal bones (6.3 mm) are normal.
- Foetal lips and nose are normal.
- No cystic hygroma seen.

DR SANJIB SAHARIA, MD . .
Consultant Radiologist

PROSCAN HEALTHCARE



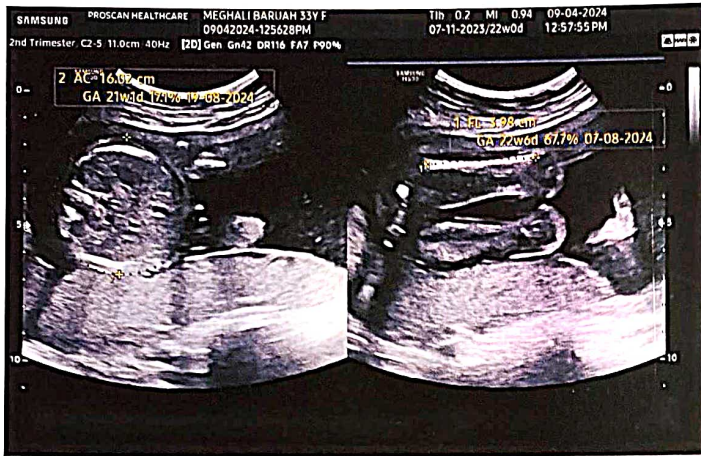

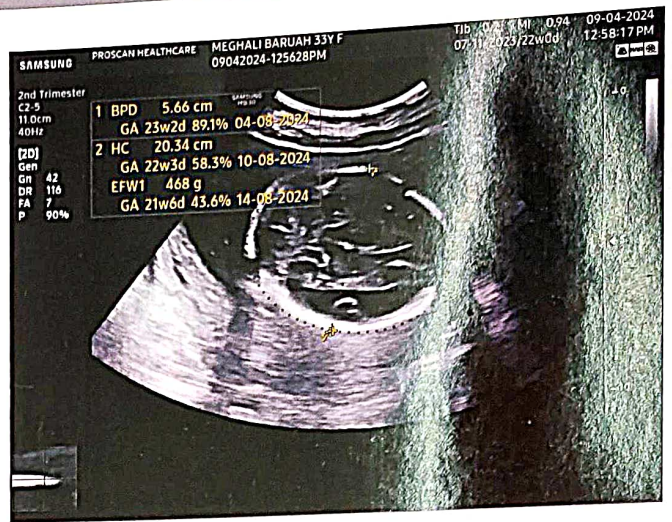

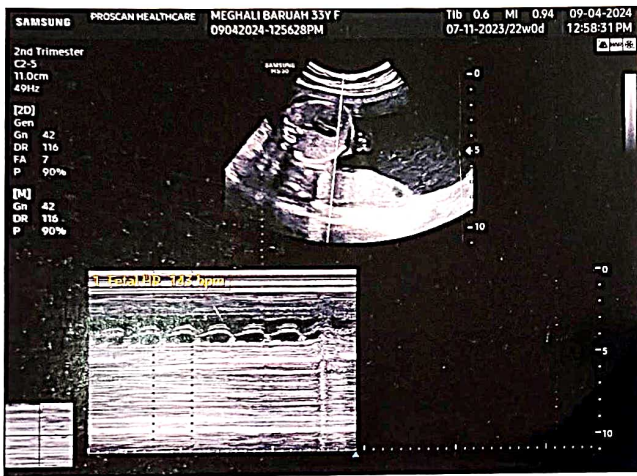

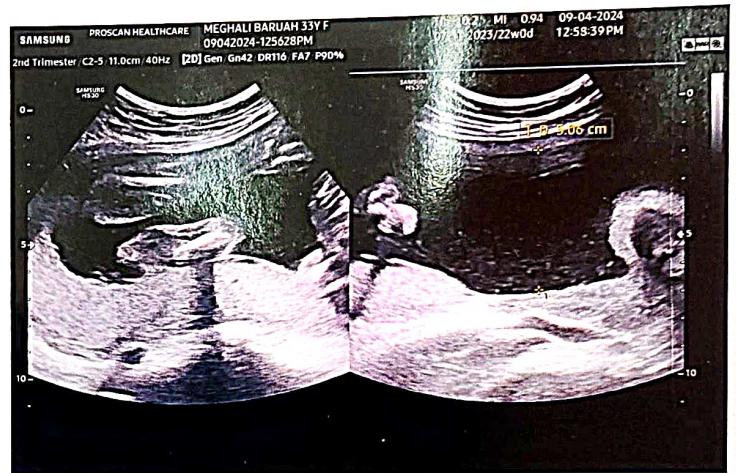

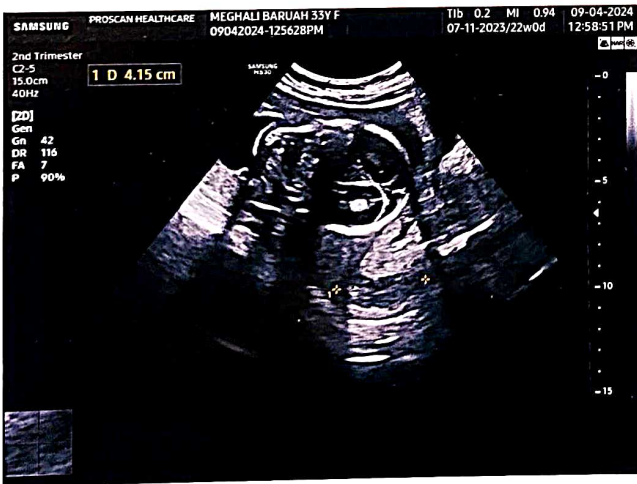

ID	09042024-125628PM	Name	MEGHALI BARUAH 33Y F
Date of Birth(Age)		Gender	
Indication		Exam Date	09-04-2024
Diag. Physician		Ref. Physician	
		Operator	

OB							
LMP	07-11-2023	GA(LMP)	22w0d	EDD(LMP)	13-08-2024	Gravida	Para
Composit GA	Average	GA(AUA)	22w3d	EDD(AUA)	10-08-2024	Ectopic	Aborta
EFW1	HADLOCK4	BPD,HC,AC,FL	468 g	(1lb 1oz)	21w6d	HADLOCK	43.6%

Fetal Biometry							
	m1	m2	m3	GA	GP		
BPD	5.66	5.66	cm	Last 23w2d	HADLOCK	89.1%	HADLOCK
HC	20.34	20.34	cm	Last 22w3d	HADLOCK	58.3%	HADLOCK
AC	16.02	16.02	cm	Last 21w1d	HADLOCK	171%	HADLOCK
FL	3.98	3.98	cm	Last 22w6d	HADLOCK	67.7%	HADLOCK

2D Calculations							
FL/AC	24.8	%	(20% - 24%)				
FL/BPD	70.3	%	(71% - 87%)				
FL/HC	19.6	%	(18.40% - 20.20%)				
HC/AC	1.27		(1.06 - 1.25)	HADLOCK	CAMPBELL		

Fetal HR							
	m1	m2	m3				
Fetal HR	143	143	bpm	Last			

