

ANASUYA NURSING HOME AND HOSPITAL

Near I.T.I., Old Warora Naka, Civil Lines, CHANDRAPUR. Ph. (07172) - 252287 (H)

Dr. Aparna A. Dewaikar
M.B.B.S., D.G.O.



OBSTETRIC ULTRASOUND EXAMINATION

Name: Sau. Priya Age: 25 Date: 26/03/24
Location: Chandrapur LMP: 15/01/24

Single Viable Intra Uterine Pregnancy with presentation
Corresponding with Period of Gestation i.e. low
Foetal cardiac activity regular 144 B.P.M
Foetal Movement present
Placenta Location low



Evidence of Praevia: No
Placental Grade: 0
Amniotic Fluid: Normal / Polyhydramnios / Oligohydramnios

Foetal Biometry Measured
(Hadlock)

Corresponding Gest. Age

- B.P.D.
 - H.C.
 - A.C.
 - F.L.
 - C.R.L.
 - G.S.
- Obvious congenital Anomalies detected

Expected Foetal Weight 1100g
Calculated Sonic Age (CUA) 15/10/2024
Sonic EDD 15/10/2024

RESSION: A single live intrauterine fetus of 1100g
gestational age with liquor regular
placenta low

ICE:

In this Screening Scan All Foetal anomalies may not necessarily be detected at every examination due to technical difficulties or fetal position. Not valid for medicolegal purpose.
I have neither detected nor disclosed the sex of the fetus to anybody.



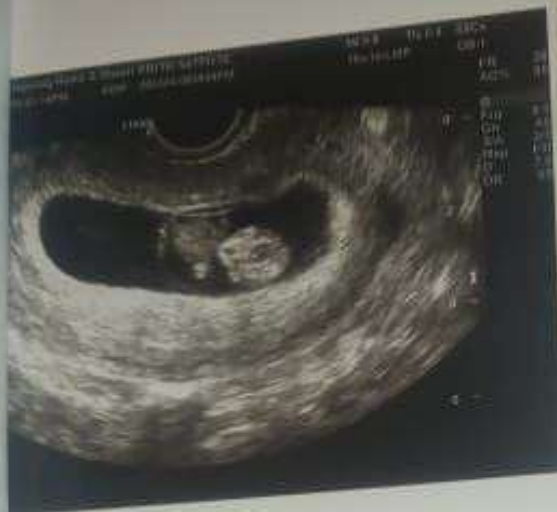

Building Name & Address: RSTB SATRUDE
 PIN: 4015013024
 LMP: 15/01/2024
 BBT: 11/06/2024
 GA: 10w1d
 EDD(LMP): 31/03/2024
 EDD(AUA): 15/03/2024
 Page: 1/1



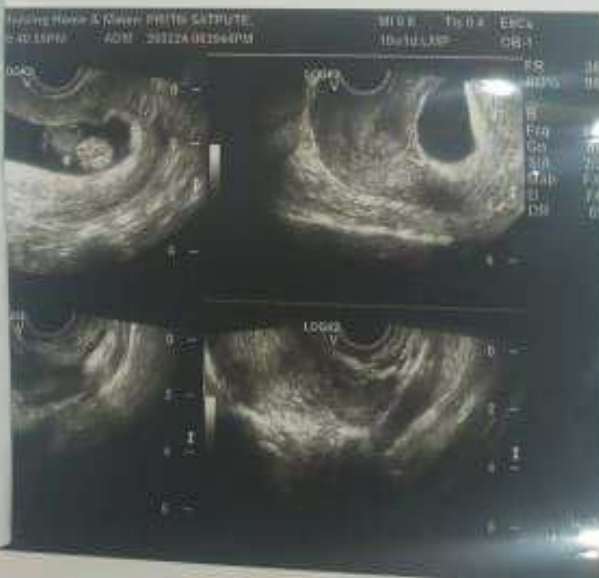

OME AND H

ANDRAPUR. Ph. (071

OUND EXAMIN

28th 29th
 Age
 LMP
 tion
 wild
 Me
 2

ramnios
 sured

1/1
 28/12

necessarily be
 . Not valid for
 he sex of the f