



త్రివేణి హాస్పిటల్

TRIVENI HOSPITAL



గ్రీన్ లాండ్ హాస్పిటల్ గేటు ఎదురుగా, డాక్టర్స్ కాలనీ, నల్లగొండ

Dr. G. TRIVENI

M.B.B.S., M.S. (Obgy.)
Obstetrician & Gynaecologist
Infertility Specialist
Regd. No. 52814

సంప్రదించు పోలు :
ప్రతిరోజు ఉ. గం. 10-00 నుండి రాత్రి గం. 7-00 వరకు
ఆదివారం ఉ. గం. 10-00 నుండి ఉ. గం. 2-00 వరకు

Cell: 7569550452, 6302900950

డా॥ జి. త్రివేణి

M.B.B.S., M.S., (Obgy.)
ప్రమాది మరియు ప్రేల వ్యాధి నిపుణులు
Regd. No. 52814

Pl's Name Asiabegum w/o MD. Javed Vill Nalgonda Age 35 Sex F

GPLAD

ఁ 3KA 2 US 2 Hypoth

Date: 7/11/24

Valid Upto 21/11/24

Wt : 66 kgs

Temp : W

PR : 82mb

BP : 118/70 mm/Hg

Heart : S1S2

Lungs : WAD

DOB: 16-05-1988

20/11/24 US

NT+DM

CG Neuron + Pain abt

o/e Gc-Fem

Abt

PR-Rm

PR-Suff

Nicotine

LSR

PR-14 Puncty

LMP : 23-01-24

EDD : 30-10-24

S.EDD: 29-10-24

ML :

Consanguinity Yes/No.

Menstrual Periods:

Reg/Irregular

1. T. Pancy
1-154
2. T. Follic D
1-154
3. T. Vitrines
1-154
4. Syp Sollicit 100
250mg/100

T. Neugest 50
+ 154

T. Dyolestoin 100
1154

4

66251004

Kalpana Fetal Medicine and Scan Center

Patient name	Mrs. ASIA BEGUM	Age/Sex	35 Years / Female
Patient ID	KFC13124	Visit No	3
Referred by	Dr. TRIVENI	Visit Date	20/04/2024
LMP Date	23/01/2024	LMP EDD: 29/10/2024 (12W 4D)	

OB - First Trimester Scan Report

Indication(s)
NT SCAN

Real time B-mode ultrasonography of gravid uterus done.

Route: Transabdominal

Single intrauterine gestation

Maternal

Cervix measured 3.20 cms in length.

Right uterine PI : 3.

Left uterine PI : 3.

Mean PI : 3.00

Fetus

Survey

Placenta - Posterior

Liquor - Normal

Fetal activity present

Cardiac activity present

Fetal heart rate - 149 bpm

Biometry(Mediscan)



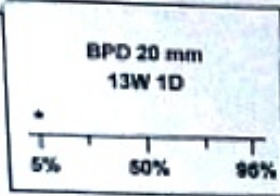

CRL - 62 mm(12W 4D)

Aneuploidy Markers

Nasal Bone : SEEN

Nuchal translucency : 2.2 mm NORMAL.

Ductus venosus : Normal flow.

Tricuspid regurgitation : NO

Kalpana Fetal Medicine and Scan Center

Protecting the Precious...

ASIA BEGUM / KFC13124 / 20/04/2024 / Visit No 3

Fetal Anatomy

Head: normal, Neck: normal, Spine: normal, Face: normal, Thorax: normal, Heart: normal, Abdomen: normal, KUB: normal, Extremities: normal

Fetal doppler

Ductus Venosus PI : 0.8

Impression

Intrauterine gestation corresponding to a gestational age of 12 Weeks 4 Days
Gestational age assigned as per LMP

Placenta - Posterior

Liquor - Normal

Down syndrome screen negative based on NT scan.

Uterine doppler shows high resistance flow. Suggested to Tab Asprin upto 36 weeks.

Suggested DOUBLE MARKER.

Suggested TIFFA SCAN at 19 to 20 weeks. (Jun 7th to 10th)

I, Dr. L. Kalpana reddy, declared that while conducting ultrasonography / imaging scanning on Mrs., I have neither detected nor disclosed the sex of fetus to any body in any manner.

First trimester screening for Downs

Maternal age risk 1 in 338

Fetus	Risk estimate - NT	Risk estimate - NT + NB	Markers name
A	1 in 457		

Dr. L. KALPANA REDDY MBBS DNB (OBG) FMF(UK)
FETAL MEDICINE CONSULTANT

Page #2 - 20/04/24 07:07 PM

8-2-71/1/ఎ, గ్రీన్ లాండ్ పశ్చిమ బెంగళ, డాక్టర్స్ కాలనీ, నల్లగొండ - 508 001, తెలంగాణ
For Appointment : ☎ +91 8522 856 854 | +91 9704 234 016