

# वाल्सल्य

## मॅटर्निटी होम अॅण्ड सोनोग्राफी सेंटर



डॉ. विजय वनवे  
M.B.B.S., DGO, F.M.A.S.  
प्रसूती व स्त्रियोग लक्षण  
Reg. No. 2012/03/0536

डॉ. प्रदीप राठोड  
M.B.B.S., M.D.  
रेडियोलॉजिस्ट  
Reg. No. 2016/04/0745  
दर बुधवार (3.00 pm to 7.00 pm)

Saturday Closed

Appointment No. 9860229422

Mor. 11.00 am to 3.00 pm & Eve. 6.00 pm to 8.00 pm

**PTS. NAME:-** Swati Meshram

**AGE/SEX:-** 26 Yrs / F

**REFERRED BY:-** Dr. Vijay wanve

**DATE:-** 09/04/24

**INDICATION:-** for fetal well being, NT, cervical length

*There is single live intrauterine fetus*

*Fetal movements and cardiac activity seen FHR - 138 / min ,regular*

*CRL- 7.25 cm corresponds to 13 wks 3 days*

*Cervical length - 4.07cm . normal.. Internal os -closed*

*NT- 1.2 mm, Nasal bone - seen*

*Average Gestational age -13 weeks 3 days*

*LMP - 07/ 01/2024*

*EDD by LMP - 13/10/24*

*EDD by USG - 12/10/2024*

**OPINION:-** *Single live intrauterine fetus of gestational age 13 weeks 3 days.*

( Declaration :- I DR. VIJAYKUMAR WANVE declare that while conducting sonography on pt I have neither detected nor disclosed the sex of fetus to anybody in any manner. All fetal anomalies can not be detected on sonography.)

Dr. Pradip Rathod  
M.B.B.S., M.D. (Radio)

Dr. Vijaykumar Wanve  
M.B.B.S., DGO

वात्सल्य



डॉ. विजय वनवे  
M.B.B.S., DGO, F.M.A.S.  
प्रसूती व स्त्रोतज्ञ  
Reg. No. 2012/03/0536

डॉ. प्रदीप सठोड  
M.B.B.S., M.D.  
रेडीयोलॉजिस्ट  
Reg. No. 2016/04/0745

Page 1 / 1

## Sound Image Report

Patient

Name  
Birth Date  
Gender

09042024-124053PM  
26Y/F, SWATI MESHARAM

Female

### Exam

Accession #  
Exam Date  
Description  
Operator

09-04-2024



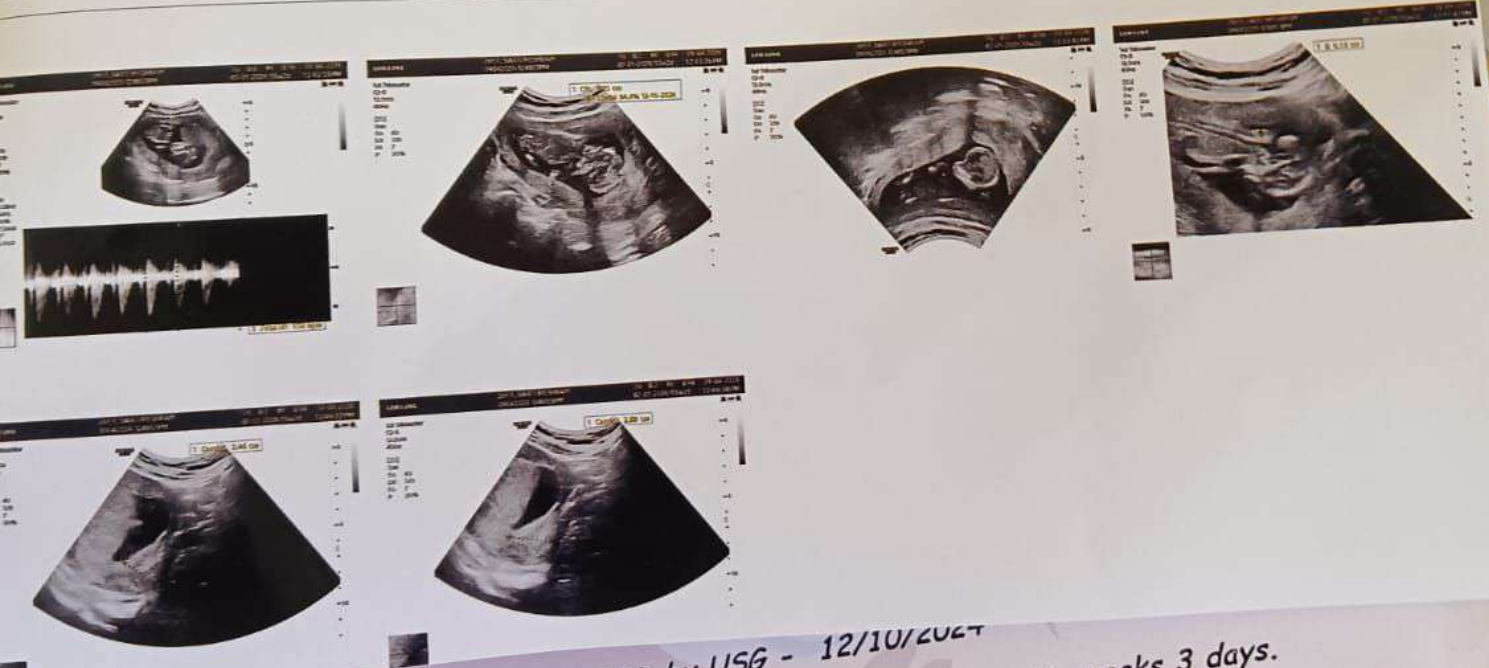

LMP - 13/10/24  
EDD by LMP - 13/10/24  
EDD by USG - 12/10/2024  
**OPINION:-** Single live intrauterine fetus of gestational age 13 weeks 3 days.

(Declaration :- I DR. VIJAYKUMAR WANVE declare that while conducting sonography on pt I have neither detected nor disclosed the sex of fetus to anybody in any manner. All fetal anomalies can not be detected on sonography.)