

Omprabha sahu

26y/f quad marker

DOB - 15/11/97

LMP - 03/12/23

Wight - 59 kg.

Hight - 5 feet, 3inch

2:12 PM

#### SOFT TISSUE MARKER OF ANEUPLOIDY:

|    |                                  |        |
|----|----------------------------------|--------|
| 1) | Intracardiac echogenic focus     | Absent |
| 2) | Thickened nuchal fold            | Absent |
| 3) | Fetal pyelectasis                | Absent |
| 4) | Echogenic bowel                  | Absent |
| 5) | Choroid plexus cyst              | Absent |
| 6) | Aberrant right subclavian artery | Absent |
| 7) | Single umbilical artery          | Absent |
| 8) | Short humerus                    | Absent |
| 9) | Short femur                      | Absent |

#### FETAL EXTREMITIES:

All four limbs present with no gross abnormality.

#### FETAL HEAD:

Mid line falx is well seen. Both lateral ventricles are normal in size. The posterior fossa appears normal. The cerebellum is normal.

#### FETAL SPINE:

Entire spine is visualised in longitudinal and transverse axis.  
The vertebrae and spinal canal appear normal.

#### FACE:

Both orbits, nose and mouth appear normal.

#### THORAX:

The heart appears in normal cardiac situs.  
The four chamber view is normal. Fetal echo not done.  
Both lungs are well seen.  
No evidence of diaphragmatic hernia is seen.  
No evidence of pleural or pericardial effusion.

#### ABDOMEN:

Abdominal situs appears normal.  
Stomach, both kidneys and bladder are normal.  
The gall bladder is well seen.  
No evidence of ascites. No abdominal wall defect.

DR. SHRIRANJAN RAO  
DMRD, DNB  
Consultant Radiologist

**Ccmgmch**  
**Chandulal Chandrakar Memorial Govt Medical**  
**College and Hospital, Kachandur Durg, Kachandur,**  
**Durg, DURG, CHHATTISGARH, 490024**  
**,DURG,CHHATTISGARH,Pin: 490024**

9



Registration No : 20240001343  
 Visit No : 6/ Last Visit Date : 12/03/2024 12.00 AM / Token No : 4  
 Room No : CCMGMCH, Ground, PAEDIATRIC

Dr. Shweta Rani Prasad  
 MBBS, MS  
 Gynaecology Clinic

**OUT PATIENT RECORD (Follow Up)**

Name : **Mrs. Omprabha Sahu**  
 Sex/Age : **26Y 3M 6D / F**  
 Department : **Obstetrics and Gynaecology**  
 Dept. Reg. No : **20240000134**  
 Unit : **unit1**  
 Patient Type : **General**

Registration Amount : **Rs. 0**  
 Mobile No :  
 Address : **Durg, DURG, CHHATTISGARH**  
 Date of Registration : **25/04/2024 10:24 AM**

62651078664

MLC Patient : **NO**

Last Complete Collection Date/Amount : 19/01/2024 11:00 AM/Rs. 0

Wt - 59  
 BP - 90/60 mmHg

Came to show report

Doc - 20 weeks.

Anomaly scan  
 (1)

P/A - 20 weeks  
 delayed.

(Doc)

Quadruple marker

**Dr. Bharti Mahobia**  
 M.B.B.S. D.N.B. (OBGYN)  
 Asst. Prof., CCMGMCH, Durg  
 CGMC-7546/2017

Prepared By: Mrs. Nirmala Gajbhaiye

T. IFA 1 tab OD

T. (Aero) BD - 30

Syp lactose (15)

Hu - (1)

Lin reports

OKs / electrical -





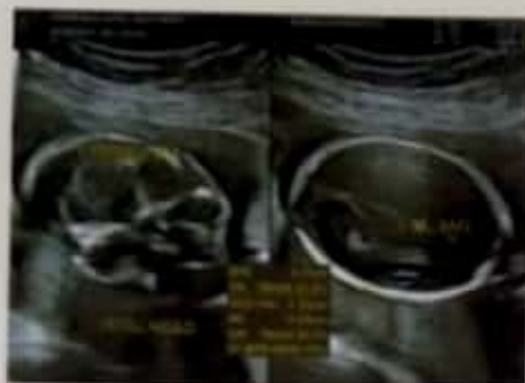

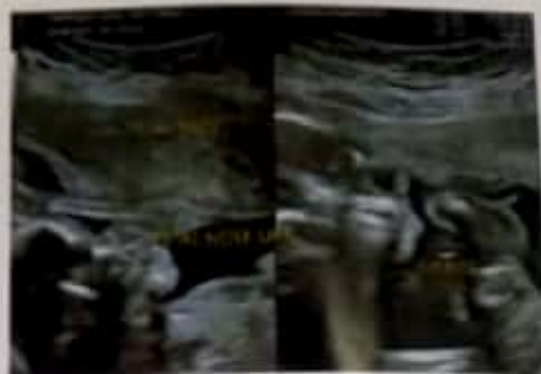

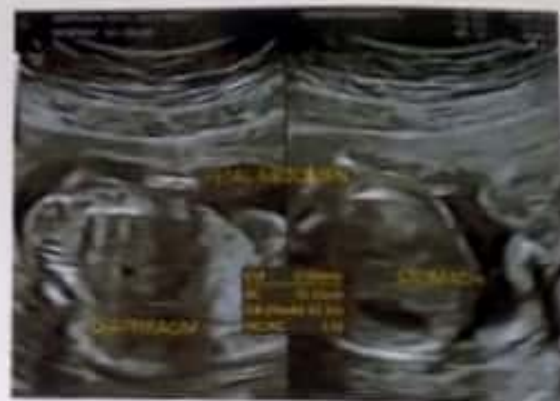

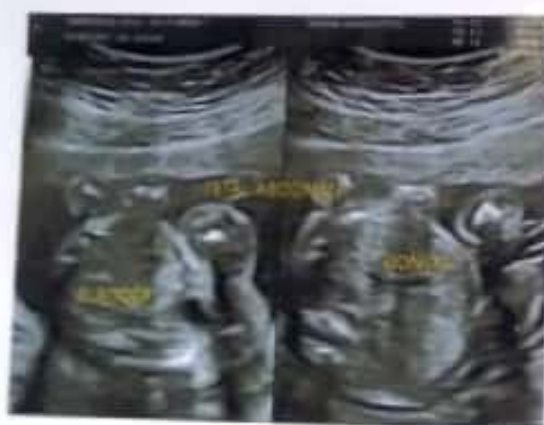

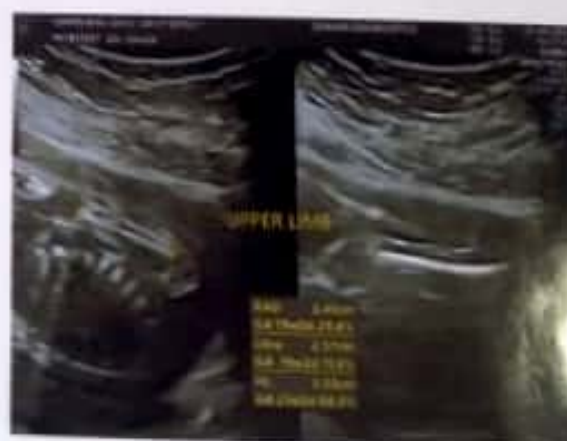

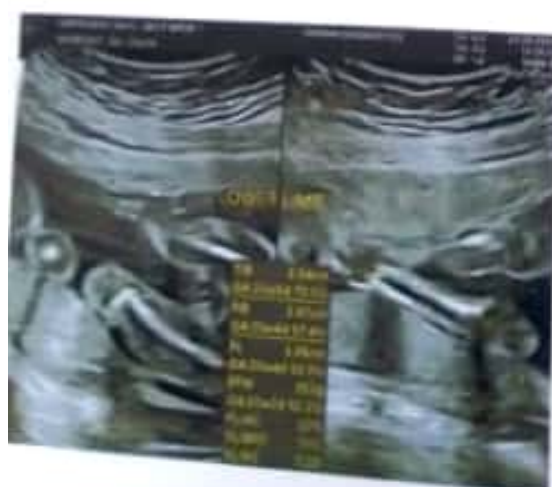

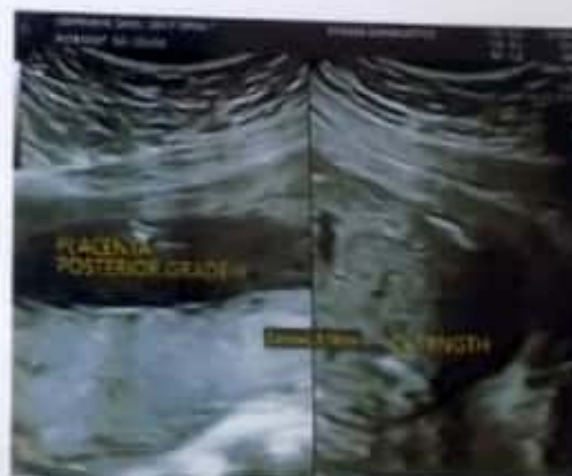

# SHRIMAN DIAGNOSTICS

(A UNIT OF SHRIMAN ASSOCIATES)

☎ 0788 - 4014135 📠 +91-93011-81903

|          |                                                 |                        |                 |
|----------|-------------------------------------------------|------------------------|-----------------|
| Pts Name | OMPRABHA SAHU                                   | Age/Sex                | 26 Yrs / Female |
| Doctor   | DR. PRADYU DUA ( CHANDULAL CHANDRAKAR HOSPITAL) | Bill No                | PA2B16597       |
| Req Date | 23/04/2024                                      | Report Collection Date | 23/04/2024      |

## USG OBS ANOMALY SCAN

### Findings:-

There is a single fetus seen in utero in VARIABLE position.

Lie : VARIABLE  
Fetal Movements : Present,  
Fetal Cardiac Pulsations : Present FHR: 164 bpm.  
Placenta : POSTERIOR, GRADE-II  
Amniotic Fluid : Adequate  
Cervical length : 3.1 cms.

### FETAL BIOMETRY:

| Measurement | In cms. |
|-------------|---------|
| BPD         | 4.51    |
| HC          | 17.0    |
| AC          | 15.3    |
| FL          | 3.36    |
| TIBL        | 2.94    |
| FIBL        | 2.97    |
| HL          | 3.33    |
| RADL        | 2.41    |
| ULNL        | 2.57    |

E. F. W. : 353 gm  $\pm$  52 gm  
M. G. A. : 20 weeks, 1 days  
E. D. D. : 09.09.2024

DR. SHRIRANJAN RAO  
MBBS, DNB  
Consultant Radiologist



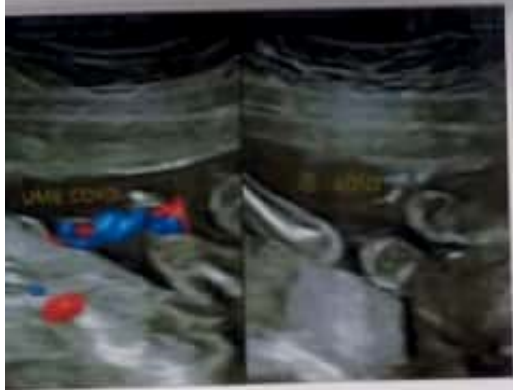

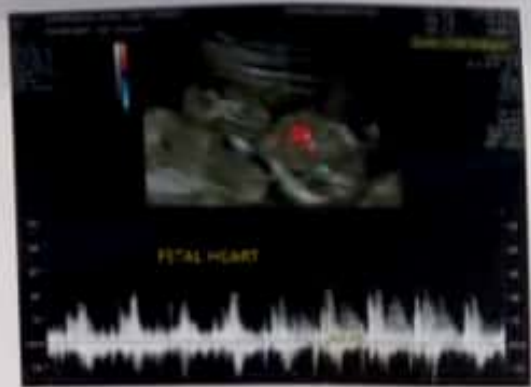

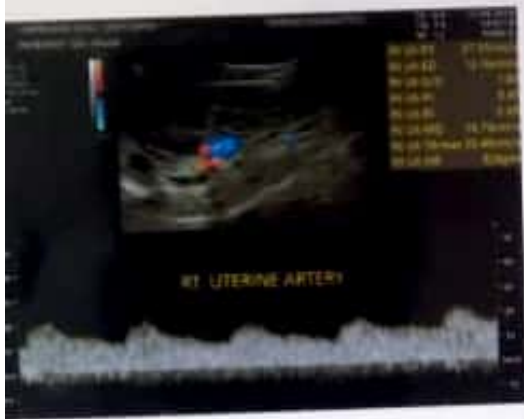

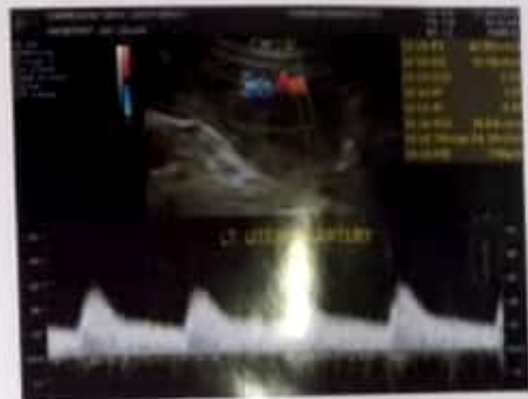

| Parameter | Value | Unit |
|-----------|-------|------|
| RI        | 0.75  |      |
| PI        | 1.25  |      |
| SI        | 0.85  |      |
| RI        | 0.75  |      |
| PI        | 1.25  |      |
| SI        | 0.85  |      |
| RI        | 0.75  |      |
| PI        | 1.25  |      |
| SI        | 0.85  |      |
| RI        | 0.75  |      |
| PI        | 1.25  |      |
| SI        | 0.85  |      |

| Parameter | Value | Unit |
|-----------|-------|------|
| RI        | 0.75  |      |
| PI        | 1.25  |      |
| SI        | 0.85  |      |
| RI        | 0.75  |      |
| PI        | 1.25  |      |
| SI        | 0.85  |      |
| RI        | 0.75  |      |
| PI        | 1.25  |      |
| SI        | 0.85  |      |
| RI        | 0.75  |      |
| PI        | 1.25  |      |
| SI        | 0.85  |      |

| Parameter | Value | Unit |
|-----------|-------|------|
| RI        | 0.75  |      |
| PI        | 1.25  |      |
| SI        | 0.85  |      |
| RI        | 0.75  |      |
| PI        | 1.25  |      |
| SI        | 0.85  |      |
| RI        | 0.75  |      |
| PI        | 1.25  |      |
| SI        | 0.85  |      |
| RI        | 0.75  |      |
| PI        | 1.25  |      |
| SI        | 0.85  |      |



# FETAL INDICES

Are normal

CI : 72 %  
HC / AC : 1.12  
FL / AC : 22 %  
FL / HC : 0.20

# UTERINE ARTERY DOPPLER

|                        | PSV        | EDV        | PI   | RI   | S/D  |
|------------------------|------------|------------|------|------|------|
| RIGHT UTERINE ARTERIES | 27.59 cm/s | 15.16 cm/s | 0.81 | 0.45 | 1.82 |
| LEFT UTERINE ARTERIES  | 40.89 cm/s | 16.14 cm/s | 1.01 | 0.61 | 2.53 |

# IMPRESSION

THERE IS SINGLE, LIVE, INTRAUTERINE GESTATION OF 20 WEEKS 1 DAYS.  
Corrected EDD is 09.09.2024.

NO OBVIOUS GROSS CONGENITAL ANOMALY IS SEEN.

Disclaimer: - Please note that USG study has certain limitations. Sometimes the fetal anomalies may Not get diagnosed due to nature of anomaly, Gestational age, foetal positioning and limitations of machine thence absence of mention of foetal anomaly in study does not always rule out its possibility.

Declaration: - I declare that while conducting Ultrasonography/ Image, scanning on patient, I Have Neither detected nor disclosed the sex of the fetus to anybody in any manner.

DR. SHIRANIAN RAO  
DMRD, DNB  
Consultant Radiologist