



త్రివేణి హాస్పిటల్

TRIVENI HOSPITAL



గ్రీన్లాండ్ హాస్పిటల్ గేటు ఎదురుగా, డాక్టర్స్ కాలనీ, నల్లగొండ

Dr. G. TRIVENI

M.B.B.S., M.S. (Obgy.)
Obstetrician & Gynaecologist
Infertility Specialist
Regd. No. 52814

సంప్రదించు వేళలు :

ప్రతిరోజు పూ. గం. 10-00 నుండి రాత్రి గం. 7-00 వరకు
ఆదివారం పూ. గం. 10-00 నుండి పూ. గం. 2-00 వరకు

Cell: 7569550452, 6302900950

డా॥ జి. త్రివేణి

M.B.B.S., M.S. (Obgy.)
ప్రమాతి మరియు స్త్రీల వ్యాధి నిపుణులు
Regd. No. 52814

Pt's Name: P. Nagalakshmi w/o Dilip, Vill. Pamanapeta Age: 28 Sex: F

GPLAD

2 3MA

Wt : 59kg

Temp : 37

PR : 80/min

BP : 100/70mmHg

Heart : 81/min

Lungs : clear

TSH ⊖

DNT ⊖

HPT ⊖

Blood ⊖

DOB: 13-02-1996

Ado

UPT - positive
(at home)

Atue

BH-R

clo 4 wks
ole 4 c: Pan
offen
PR. 30 min
PA- soft
Neute
BS ⊕
PR. 10 min
BS ⊕

Date: 18/4/24

Valid Upto: 21/5/24

LMP : 24/1/24

EDD : 31/10/24

S.EDD: 6/11/24

ML : 1yr

Consanguinity Yes (No) ✓

Menstrual Periods: 5 days
Reg/irregular Reg

2 - P-P

R
1. T. Pan P
1 — 100

2. T. Folben
— 1100

3. T. Vankar
1 — 100

4. T. Shergodkar
200
1 — 150

✓

Kalpana Fetal Medicine and Scan Center

Name	Mrs. NAGALAKSHMI	Age/Sex	28 Years / Female
Patient ID	KFC13813	Visit No	1
Referred by	Dr. TRIVENI	Visit Date	26/04/2024
LMP Date	24/01/2024	LMP EDD: 30/10/2024[13W 2D] C-EDD: 04/11/2024[12W 4D]	

OB - First Trimester Scan Report

Indication(s)

NT SCAN

Real time B-mode ultrasonography of gravid uterus done.

Route: Transabdominal

Single intrauterine gestation

Maternal

Cervix measured 3.10 cms in length.

Right uterine PI : 2.5.

Left uterine PI : 3.

Mean PI : 2.75

Fetus

Survey

Placenta - Posterior

Liquor - Normal

Umbilical cord - Two arteries and one vein

Fetal activity present

Cardiac activity present

Fetal heart rate - 156 bpm

Biometry(Mediscan)



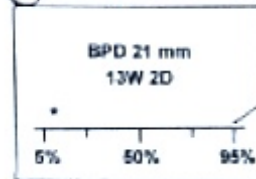

CRL - 62 mm(12W 4D)

Aneuploidy Markers

Nasal Bone : SEEN

Nuchal translucency : 1.3 mm NORMAL

Ductus venosus : Normal flow.

Tricuspid regurgitation : NO

Page #1 - 26/04/24 11:43 AM

8-2-71/1/ఎ, గ్రీన్‌లాండ్ హాస్పిటల్ ఎదురుగా, డాక్టర్స్ కాలనీ, నల్లగొండ - 508 001. తెలంగాణ
For Appointment : ☎ +91 8522 856 854 | +91 9704 234 016

Kalpana Fetal Medicine and Scan Center

NAGALAKSHMI / KFC13813 / 26/04/2024 / Visit No 1

Protecting the Precious...

Fetal Anatomy

Head: normal, Neck: normal, Spine: normal, Face: normal, Thorax: normal, Heart: normal, Abdomen: normal, KUB: normal, Extremities: normal

Fetal doppler

Ductus Venosus PI : 1

Impression

Intrauterine gestation corresponding to a gestational age of 12 Weeks 4 Days

Gestational age assigned as per biometry (CRL)

Menstrual age 13 Weeks 2 Days

Corrected EDD 04-11-2024

Placenta - Posterior

Liquor - Normal

Down syndrome screen negative based on NT scan.

Uterine doppler shows high resistance flow. Suggested to Tab Asprin upto 36 weeks.

Suggested DOUBLE MARKER.

Suggested TIFFA SCAN at 19 to 20 weeks. (Jun 13th to 18th)

I, Dr. L. Kalpana reddy, declared that while conducting ultrasonography / imaging scanning on Mrs. NAGALAKSHMI, I have neither detected nor disclosed the sex of fetus to any body in any manner.

First trimester screening for Down's

Maternal age risk 1 in 1083

Fetus	Risk estimate - NT	Risk estimate - NT + NB	Markers name
A	1 in 6371		

Dr. KALPANA REDDY. L
Consultant Fetal Medicine
Regd. No. 80489

Page #2 - 26/04/24 11:43 AM

8-2-71/1/ఎ, గ్రీన్ లాండ్ హాస్పిటల్ ఎదురుగా, డాక్టర్స్ కాలనీ, నల్లగొండ - 508 001. తెలంగాణ
For Appointment : ☎ +91 8522 856 854 | +91 9704 234 016

LMP:- 24/01/20

Date of Birth:- 13/02/1996

Cell :- 9676655586.