



QURA DIAGNOSTICS
AND RESEARCH CENTRE

✉ info@quradiagnostics.com
🌐 quradiagnostics.com
☎ 0755-4927222, +91 7477228888

📍 Plot No-4,
Chuna Bhatti Kolar Road,
Bhopal - 462016

Patient name	Mrs. SHRADDHA MISHRA	Age/Sex	32 Years / Female
Patient ID	24002048	Visit no	1
Referred by	Dr. AMAR KARIA	Visit date	22/04/2024
LMP date	27/01/2024, LMP EDD: 02/11/2024	EDD by	31/10/2024
		BT	

OB - First Trimester Scan Report

Indication(s)

FOR NT/NB SCAN OF FETUS B

Real time B-mode ultrasonography of gravid uterus done.

Route: Transabdominal

Twin intrauterine gestation

Type of twinning

Dichorionic Diamniotic Twin

Twin Peak Sign Seen

Fetus A seen in Sac1, non-viable, vanished twin

Fetus B seen in Sac2, viable towards fundus

Maternal

Cervix measured 2.90 cm in length.

Right Uterine 0.66 ●—+—+ (<1%)

Left Uterine 0.76 ●—+—+ (2%)

Mean PI 0.71 ●—+—+ (1%)

Survey

Fetus A

Placenta

Liquor

Fetal activity

Cardiac activity

Fetal activity absent

Cardiac activity absent

B

Fundal and Anterior

Normal

Fetal activity present

Cardiac activity present

Fetal heart rate - 165 bpm

Biometry (Hadlock, Unit: mm)

Fetus	B	
CRL	54, 11W 6D	●—+—+ (15%)
BPD	20, 12W 5D	●—+—+ (5.6%)
HC	71, 12W 2D	●—+—+ (3.3%)
AC	58, 12W 6D	●—+—+ (5.9%)
FL	8, 12W 2D	●—+—+ (3.6%)
BSOB ratio	0.29	

EMERGING DIAGNOSTIC CENTRE OF MADHYA PRADESH
AT FMPCGI - 5th OUTSTANDING ACHIEVEMENT AWARD 2017-18

BEST DIAGNOSTIC & IMAGING CENTRE IN MADHYA PRADESH
by WORLDWIDE ACHIEVERS INTERNATIONAL HEALTHCARE SUMMIT & AWARDS, 2017



QURA DIAGNOSTICS
AND RESEARCH CENTRE

✉ info@quradiagnostics.com
🌐 quradiagnostics.com
☎ 0755-4927222, +91 7477228888

📍 Plot No-4,
Chuna Bhatti Kolar Road,
Bhopal - 462016

Patient name	Mrs. SHRADDHA MISHRA	Age/Sex	32 Years / Female
Patient ID	24002048	Visit no	1
Referred by	Dr. AMAR KARIA	Visit date	22/04/2024
LMP date	27/01/2024, LMP EDD: 02/11/2024	EDD by BT	31/10/2024

Fetus A

Aneuploidy Markers (mm)

Ductus Venosus Normal flow

Fetus B

Fetal doppler

Ductus Venosus PI 0.69 (23%)

Aneuploidy Markers (mm)

Nasal Bone 2.3 (16%)

Ossified

NT 1.2 (18%)

Normal

Ductus Venosus No "a" wave reversal

Tricuspid Regurgitation No tricuspid regurgitation noted

Fetal Anatomy

Midline falx seen.

Both lateral ventricles appeared normal.

Posterior fossa appeared normal.

No identifiable intracranial lesion seen.

Aqueduct of sylvius is visualised and appears normal.

OS-to-occiput distance is 2.9mm and within normal limits.

Fetal neck appeared normal.

Spine appeared normal. No evidence of significant open neural tube defect

Fetal face seen in the coronal and profile views.

Both orbits, nose and mouth appeared normal

Premaxillary triangle is visualised and appears normal.

Both lungs seen.

No evidence of pleural or pericardial effusion.

No evidence of SOL in the thorax.

Heart appears normal.

Outflow tracts appeared normal.

Abdominal situs appeared normal.

Stomach, small bowel are visualised and appears normal.

Both kidneys and bladder appeared normal.

All long bones appeared normal for the period of gestation

EMERGING DIAGNOSTIC CENTRE OF MADHYA PRADESH
AT FMPCCI - 5th OUTSTANDING ACHIEVEMENT AWARD 2017-18

BEST DIAGNOSTIC & IMAGING CENTRE IN MADHYA PRADESH
by WORLDWIDE ACHIEVERS INTERNATIONAL HEALTHCARE SUMMIT & AWARDS, 2017

Page #2 - 22/04/24 12:08 PM



QURA DIAGNOSTICS
AND RESEARCH CENTRE

✉ info@quradiagnostics.com
🌐 quradiagnostics.com
☎ 0755-4927222, +91 7477228888

📍 Plot No-4,
Chuna Bhatti Kolar Road,
Bhopal - 462016

Patient Name	Mrs. SHRADDHA MISHRA	Age/Sex	32 Years / Female
Patient ID	24002048	Visit no	1
Referral by	Dr. AMAR KARIA	Visit date	22/04/2024
LMP date	27/01/2024, LMP EDD: 02/11/2024	EDD by BT	31/10/2024

Impression

Dichorionic Diamniotic Twin gestation corresponding to a gestational age of **12 Weeks 4 Days**

Fetus B - Intrauterine

Gestational age assigned by as per BT Date (13/02/2024)

Menstrual age 12 Weeks 2 Days

EDD by BT 31/10/2024

Fetus - B

Placenta - Fundal and Anterior

Liquor - Normal

Fetus A vanished twin

[Signature]

DR. SOMYA DWIVEDI

MBBS, M.D. RADIO DIAGNOSIS

Fellow in Fetal Imaging

I.O.T.A Certified for Women Imaging

FMF-UK Certified for NT scan, Pre-Eclampsia screening, Fetal abnormalities & Fetal Echo

Advanced course I.S.U.O.G. for obstetric imaging

Reg. No.: MP-14794

First trimester screening for Downs

Maternal age risk 1 in 641

Fetus - Risk estimate - NT

Risk estimate - NT + NB

B 1 in 3561

1 in 5935

Disclaimer

I DR SOMYA DWIVEDI, DECLARE THAT WHILE CONDUCTING USG ON MRS. SHRADDHA MISHRA, I HAVE NEITHER DETECTED NOR DISCLOSED THE SEX OF HER FETUS TO ANYONE IN ANY MANNER. This is not anomaly / Fetal Echo and is only a professional opinion and not final diagnosis. It should be clinically interpreted by clinician. The report is not valid for medicolegal purposes. In case of typing error inform signing authority.

SAVE GIRL CHILD.

EMERGING DIAGNOSTIC CENTRE OF MADHYA PRADESH
AT FMP-301 - 5th OUTSTANDING ACHIEVEMENT AWARD 2017-18

BEST DIAGNOSTIC & IMAGING CENTRE IN MADHYA PRADESH
by WORLDWIDE ACHIEVERS INTERNATIONAL HEALTHCARE SUMMIT & AWARDS, 2017

T60

23/04/24



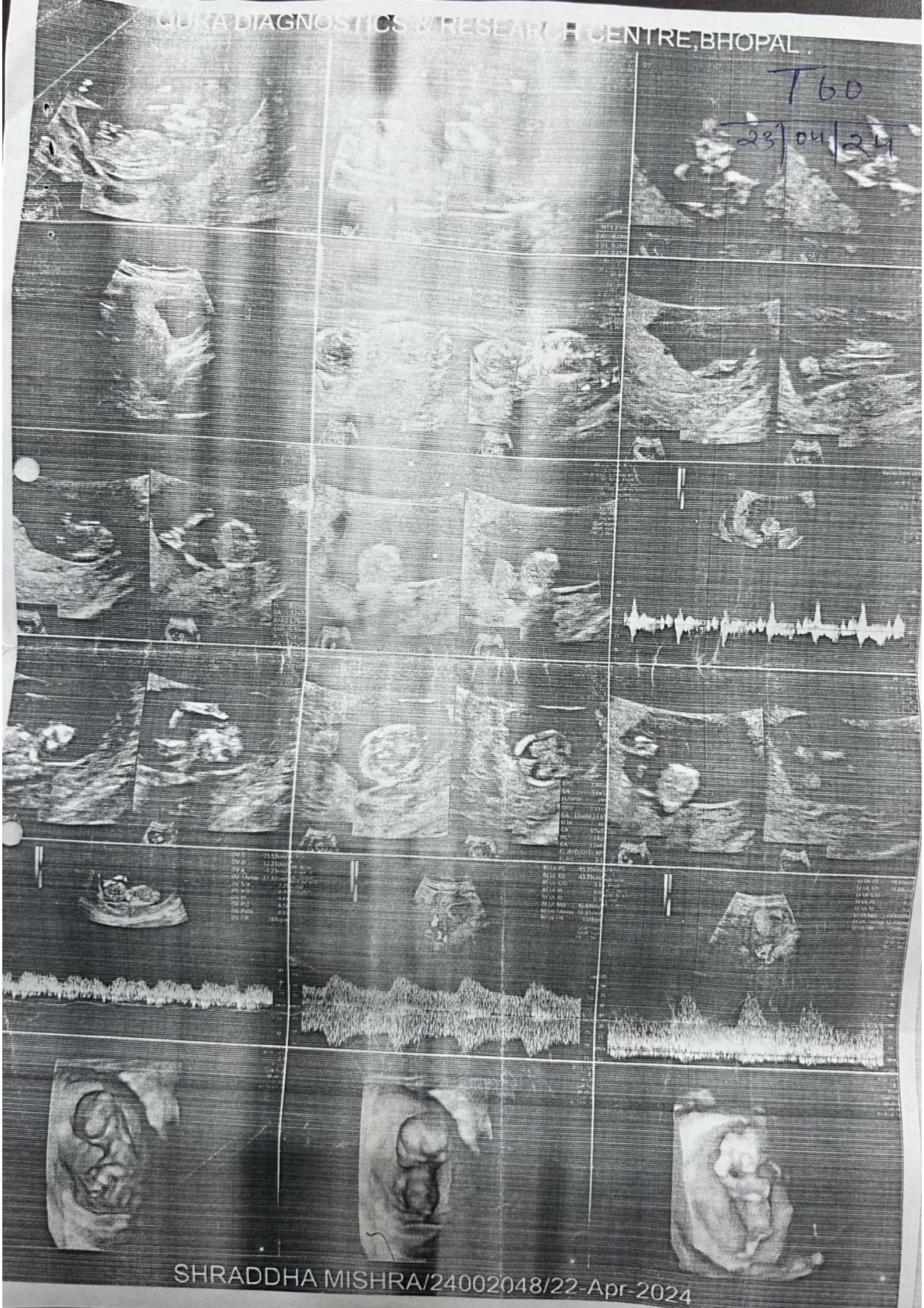

DV/S - 21.58mm
DVB - 12.31mm
DV/L - 22.25mm
DV/Am - 37.83mm
DV/S/L - 2.2
DV/S/R - 2.2
DV/S/L - 2.2
DV/S/R - 2.2
DV/S/L - 2.2
DV/S/R - 2.2

EPD - 70mm
GA - 32w
FL/PO - 34
OFD - 7.5cm
GA - 32w
FL/PO - 34
OFD - 7.5cm
GA - 32w
FL/PO - 34
OFD - 7.5cm

GA - 32w
FL/PO - 34
OFD - 7.5cm
GA - 32w
FL/PO - 34
OFD - 7.5cm