

Pateint Name :- Gita Aniket Gore. Age:- 28 yrs 1 Month 3 Days

Height :- 152 cms Weight :- 59.300 kg

Birth Date :- 30/03/1996

SUNITA HOSPITAL

Pachwad, Tal - Wai, Dist. Satara. Phone : 8888366990

Name : <u>Gita Aniket Gore</u>	Date : <u>1/5/24</u>	
Address : <u>Bhuringi</u>		
OBSTETRIC SONOGRAPHY		
LMP <u>4/2/2024</u>	GA <u>12⁺3</u>	EDD <u>10/11/24</u>
USG	GA <u>12⁺6</u>	EDD <u>7/11/24</u>
Intra uterine gestational sac present ✓ single live intrauterine pregnancy Multiple pregnancy		
Presentation	Vertex	
Gestational sac	cms	
CRL	<u>5.91</u>	cms
NT	<u>1.4 mm</u>	cms
BPD	<u>2.15</u>	cms
HC		cms
AC		cms
FL	<u>0.9</u>	cms
FHR <u>164</u> /min	Fetal	
Placenta - Anterior	Posterior	Funda
Liquor -	AFI	
Cervical length - cms		
Internal os Closed	Open	
Rt ut. artery P.I. <u>1.45</u>		
Comments : <u>SLIVE</u> , <u>Nasal bone seen</u> . <u>NT 1.4 mm</u>		

Name: GITA ANIKET GORE	DOB:	Operator: DR ABHILASHA PARAMNE				
ID: 20240501-170434-6744	Age: 28 Years	Ref Physician:				
LMP: 04/02/2024	GA: 12w6d	EDD(LMP): 10/11/2024				
	ALIA	12w6d	EDD(ALIA): 07/11/2024			
Formula						
Value	1	2	3	Method	GA	Range
2D Measurements						
CRL	Hadlock	5.91cm	5.91	Last	12w6d	11w6d-15w0d
BPD	Hadlock	2.15cm	2.15	Last	12w6d	12w0d-14w0d
FL	Hadlock	0.90cm	0.90	Last	12w6d	11w0d-14w0d
NT						
NT	Value	1.4mm	1.4	Last		
FLBPD						
FLBPD	41.86 (GA COR)					
Doppler Measurements						
FHR	164bpm	164		Last		
Right Ut A						
PS	-40.41cm/s	40.27	40.41	Last		
ED	-18.01cm/s	-8.79	-18.01	Last		



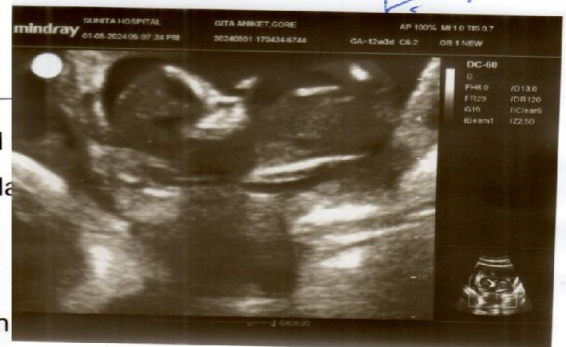

Dr. Vilas Paramne

Dr. Abhilasha Paramne

(Note : This is not an anomaly scan.)

DR. ABHILASHA PARAMNE
MBBS DNB (OBS-GYN)
Reg. No. 2015/01/0046

ObGy | Urology | Plastic Surgery | General Surgery