

DOB - 04-01-1988

LMP - 17-12-2023

W - 68.4

H - 154

HEMLATA.

37/f

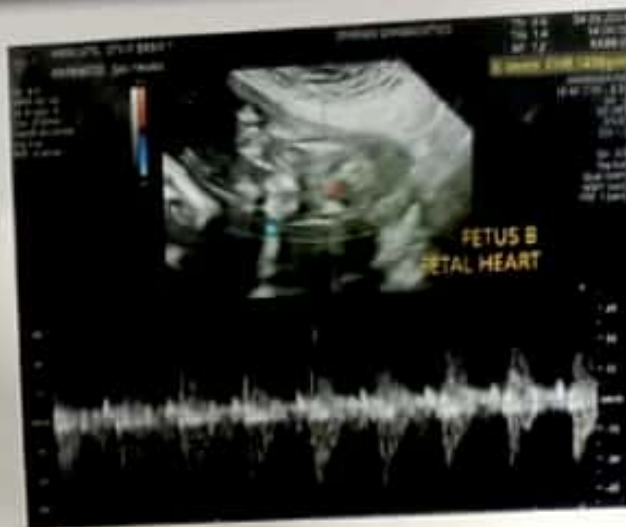

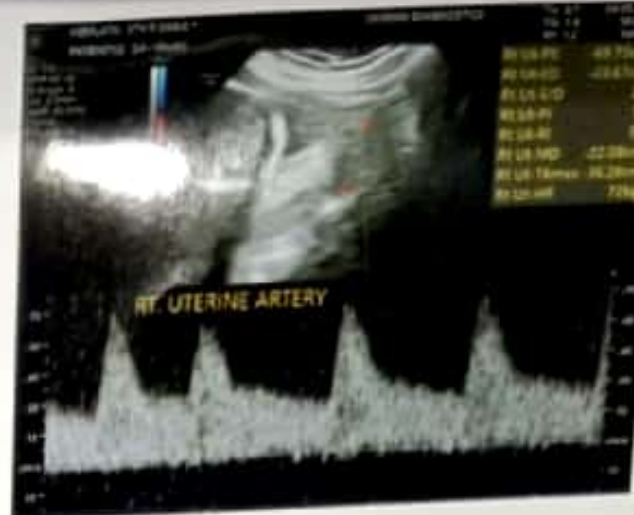

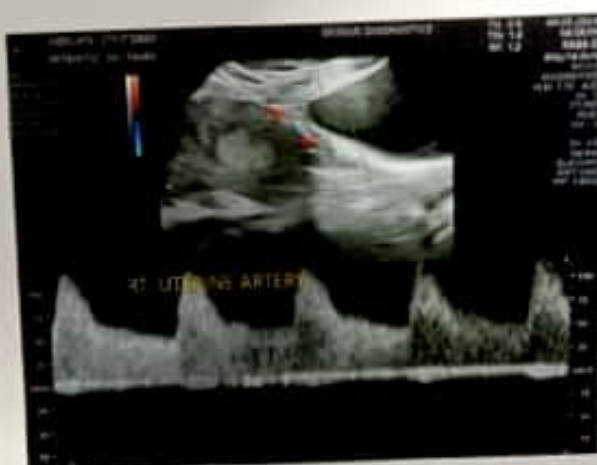

[illegible][illegible]

Year	Age	Sex	Length	Weight	Wing	Tail	Bill	Foot	Claw
1961	1	♂	180	100	110	100	15	10	5
1962	1	♀	175	95	105	95	14	9	4
1963	1	♂	185	110	115	105	16	11	6
1964	1	♀	170	90	100	90	13	8	4
1965	1	♂	190	120	120	110	17	12	7
1966	1	♀	175	95	105	95	14	9	4
1967	1	♂	185	110	115	105	16	11	6
1968	1	♀	170	90	100	90	13	8	4
1969	1	♂	190	120	120	110	17	12	7
1970	1	♀	175	95	105	95	14	9	4
1971	1	♂	185	110	115	105	16	11	6
1972	1	♀	170	90	100	90	13	8	4
1973	1	♂	190	120	120	110	17	12	7
1974	1	♀	175	95	105	95	14	9	4
1975	1	♂	185	110	115	105	16	11	6
1976	1	♀	170	90	100	90	13	8	4
1977	1	♂	190	120	120	110	17	12	7
1978	1	♀	175	95	105	95	14	9	4
1979	1	♂	185	110	115	105	16	11	6
1980	1	♀	170	90	100	90	13	8	4
1981	1	♂	190	120	120	110	17	12	7
1982	1	♀	175	95	105	95	14	9	4
1983	1	♂	185	110	115	105	16	11	6
1984	1	♀	170	90	100	90	13	8	4
1985	1	♂	190	120	120	110	17	12	7
1986	1	♀	175	95	105	95	14	9	4
1987	1	♂	185	110	115	105	16	11	6
1988	1	♀	170	90	100	90	13	8	4
1989	1	♂	190	120	120	110	17	12	7
1990	1	♀	175	95	105	95	14	9	4
1991	1	♂	185	110	115	105	16	11	6
1992	1	♀	170	90	100	90	13	8	4
1993	1	♂	190	120	120	110	17	12	7
1994	1	♀	175	95	105	95	14	9	4
1995	1	♂	185	110	115	105	16	11	6
1996	1	♀	170	90	100	90	13	8	4
1997	1	♂	190	120	120	110	17	12	7
1998	1	♀	175	95	105	95	14	9	4
1999	1	♂	185	110	115	105	16	11	6
2000	1	♀	170	90	100	90	13	8	4
2001	1	♂	190	120	120	110	17	12	7
2002	1	♀	175	95	105	95	14	9	4
2003	1	♂	185	110	115	105	16	11	6
2004	1	♀	170	90	100	90	13	8	4
2005	1	♂	190	120	120	110	17	12	7

[illegible][illegible]





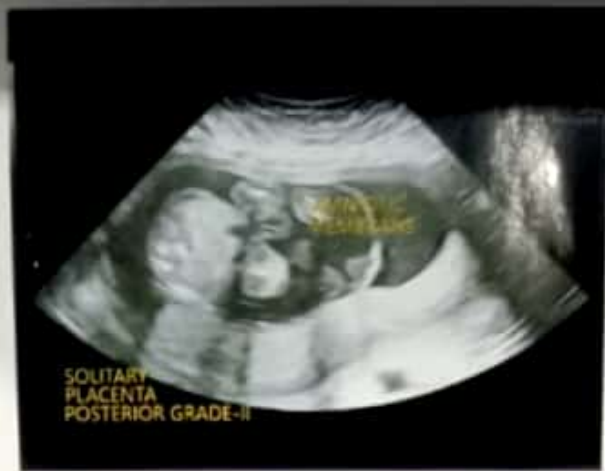

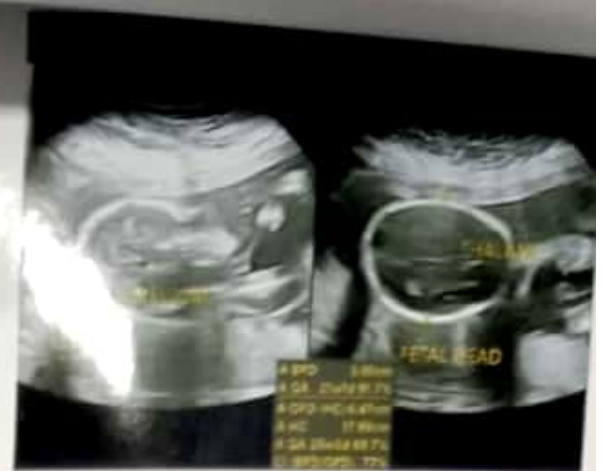

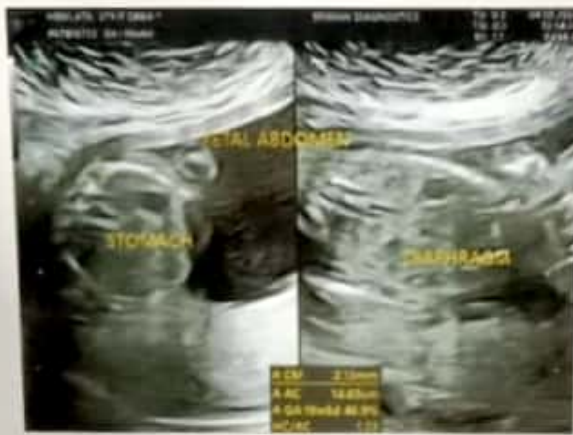

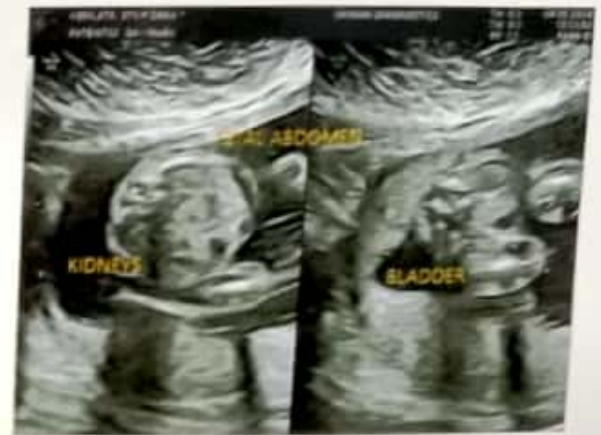

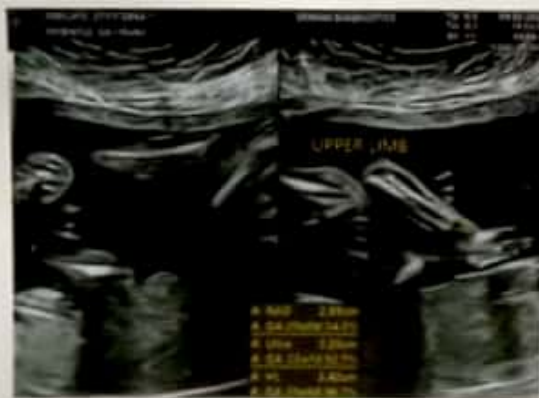

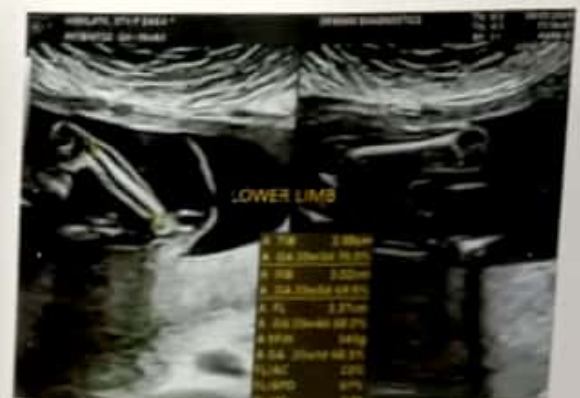

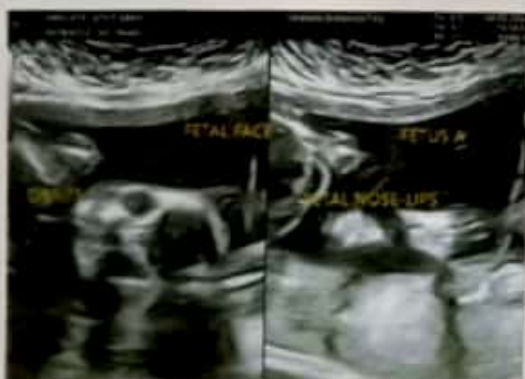

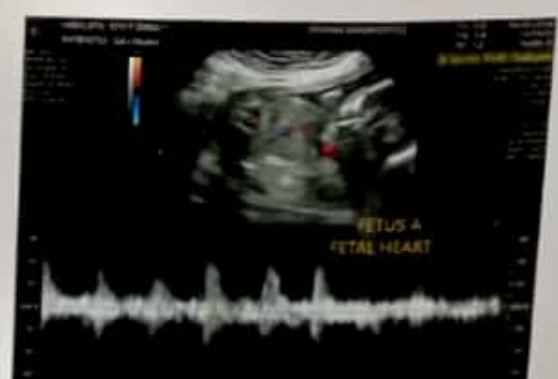

SRIMAN DIAGNOSTICS

(A UNIT OF SRIMAN ASSOCIATES)

8-9, SHASTRI MARKET, POWER HOUSE-BHILAI (C.G.)

<https://maps.app.goo.gl/2B2KHhTj7CbB44X8>

Email : shrimandiagnostics@gmail.com Ph. : 0788-4014135 +91 9301181903

PT.'S NAME	MRS. HEMLATA	AGE/SEX	37 YRS. F
DATE	04.05.2024	REG. NO.	PATB16702
REF. BY	DR. KIRTI KAURA		

USG OBSTETRICS WITH ANOMALY SCAN

FINDINGS: -

There are two fetuses in utero in variable position, separated by a distinct amniotic membrane and have a common placental tissue.

Placenta : POSTERIOR, GRADE-II

Cervical length : 5.1 cms.

FETUS - A

Lie : VARIABLE

Fetal Movements : Present.

Fetal Heart : Present

FHR : 154 bpm.

Amniotic Fluid : Adequate.

FETUS - B

Lie : VARIABLE

Fetal Movements : Present.

Fetal Heart : Present

FHR : 149 bpm.

Amniotic Fluid : Adequate.

FETAL BIOMETRY:

B.P.D : 5.00 cms

FL : 3.3 cms

HC : 17.9 cms

AC : 14.6 cms

TIBIA : 2.8 cms

FIBULA : 3.0 cms

RADIUS : 2.6 cms

ULNA : 3.2 cms

FETAL BIOMETRY:

B.P.D : 5.0 cms

FL : 3.5 cms

HC : 17.9 cms

AC : 15.5 cms

TIBIA : 3.0 cms

FIBULA : 2.9 cms

RADIUS : 2.7 cms

ULNA : 3.0 cms

E. F. W. : 343 gm $\pm$ 50 gm

M. G. A. : 20 weeks, 4 day

E. D. D. : 17.09.2024

E. F. W. : 385 gm $\pm$ 56 gm

M. G. A. : 21 weeks, 0 days

E. D. D. : 14.09.2024

SRIMAN DIAGNOSTICS

(A UNIT OF SRIMAN ASSOCIATES)

8-9, SHASTRI MARKET, POWER HOUSE-BHILAI (C.G.)

<https://maps.app.goo.gl/282KHhTpj7CbBs4X6>

Email : shrimandiagnostics@gmail.com Ph. : 0788-4014135 +91 9301181903

PT.'S NAME	MRS. HEMLATA	AGE/SEX	37 YRS.	F
DATE	04.05.2024	REG. NO.	PATB16702	
REF. BY	DR. KIRTI KAURA			

In both the fetuses:

FETAL EXTREMITIES:

All four limbs present with no gross abnormality.

FETAL HEAD:

Mid line falx is well seen. Both lateral ventricles are normal in size. The posterior fossa appears normal. The cerebellum is normal.

FETAL SPINE:

Entire spine is visualised in longitudinal and transverse axis.
The vertebrae and spinal canal appear normal.

FACE:

Both orbits, nose and mouth appear normal.

THORAX:

The heart appears in normal cardiac situs.
The four chamber view is normal. Fetal echo not done.
Both lungs are well seen.
No evidence of diaphragmatic hernia is seen.
No evidence of pleural or pericardial effusion.

ABDOMEN:

Abdominal situs appears normal.
Stomach, both kidneys and bladder are normal.
The gall bladder is well seen.
No evidence of ascites. No abdominal wall defect.

FETAL INDICES:

Are normal

SRIMAN DIAGNOSTICS

(A UNIT OF SRIMAN ASSOCIATES)

8-9, SHASTRI MARKET, POWER HOUSE-BHILAI (C.G.)
<https://maps.app.goo.gl/2B2KHhTpj7CbBs4X6>

Email : shrimandiagnostics@gmail.com Ph. : 0788-4014135 +91 9301181903

PT.'S NAME	MRS. HEMLATA	AGE/SEX	37 YRS. F
DATE	04.05.2024	REG. NO.	PATB16702
REF. BY	DR. KIRTI KAURA		

UTERINE ARTERY DOPPLER:

	PSV	EDV	PI	RI	S/D
RIGHT UTERINE ARTERIES	69.73 cm/s	23.67 cm/s	1.27	0.66	2.95
LEFT UTERINE ARTERIES	118.4 cm/s	48.93 cm/s	1.01	0.59	2.42

FETUS - A

CI : 77 %
HC / AC : 1.23
FL / AC : 23 %
FL / HC : 0.19

FETUS - B

CI : 78 %
HC / AC : 1.16
FL / AC : 23 %
FL / HC : 0.20

IMPRESSION :

DI-AMNIOTIC, MONOCHORIONIC TWINS SEEN IN UTERO, CORRESPONDING TO MEAN GESTATIONAL AGE OF **20 weeks, 4 day & 21 weeks 0 days.**

Corrected EDD are **14.09.2024 & 17.09.2024.**

NO OBVIOUS GROSS CONGENITAL ANOMALY IS SEEN.

Disclaimer:-

Please note that USG study has certain limitations. Sometimes the fetal anomalies may Not get diagnosed due to nature of anomaly, Gestational age, foetal positioning and limitations of machine thence absence of mention of foetal anomaly in study does not always rule out its possibility.

(Fetal echo is not conducted in this scan; thence cardiac anomalies cannot be ruled out).

Declaration - I declare that while conducting Ultrasonography/ Image, scanning on patient, I Have Neither detected nor disclosed the sex of the fetus to anybody in any manner.

DR. SHRIRANJAN RAO
DMED, DNB
Consultant Radiologist

Thanks for Giving us an Opportunity to serve.

