

6/5/24

① Mrs. Jakiya Bejam

Age - 33 y/f

Double Marker

DOB - 15/07/1990

IMP - 26/02/2024

Height - 5'2"

Weight - 69.2 kg



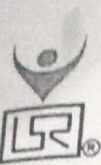

Life Care

**SCAN & RESEARCH CENTRE
DIAGNOSTIC CENTRE**

Om Parisar, Arya Nagar, Durg (C.G.) 491 001
Ph: 0788-2355701, 2355702, Mo: 8349999518
E-mail: jsr@lifecarescan.com | website: www.lifecarescan.com

Shivnath Complex, Beside Chouhan Estate, Bhilai (C.G.) 499 023
Ph: 0788-4910002, 4910003, Mo: 9109176001
E-mail: isdbhilai@gmail.com | website: www.lifecarescan.com

Free Blood Sample Collection From Home, 24x7 Service



Reg. No : 050524/192
NAME: MRS. JAKIYA BEGUM

REF. BY.: DR. MANASI GULATI

TEST REPORT

AGE: 33 YEARS

DGO, GYN.

Date: 05.05.2024

SEX: F

TYPED BY - PK

ULTRASONOGRAPHY OF GRAVID UTERUS (NT SCAN)

- ❖ Single live intrauterine fetus with changing lie & unstable presentation is seen at the time of examination.
- ❖ CRL measures 6.39 cm corresponds to 12 weeks 6 days.
- ❖ BPD measures 1.97 cm corresponds to 13 weeks 1 day.
- ❖ Foetal cardiac activity is noted. Foetal heart rate 157 b/min.
- ❖ Nuchal translucency- 1.6 mm.
- ❖ Intra-cranial translucency- 1.9 mm.
- ❖ Nasal bone (2.1 mm), Tricuspid flow: within normal limits.
- ❖ Ductus venosus flow is normal.
- ❖ Placenta: Posterior wall, low lying extending upto internal OS. Grade-0 maturity.
- ❖ Minimal subchorionic collection of size 9.3 x 5.8 mm is seen.
- ❖ OS closed.
- ❖ Both ovaries appear normal in size and echotexture.
- ❖ Cervical length 3.8 cm.
- ❖ Urinary bladder shows normal uniform wall thickness with smooth inner margin.
- ❖ Right UTA
 - Pulsatility index - 2.7
- ❖ Left UTA
 - Pulsatility index - 1.3
 - Mean PI percentile - 2
 - Result - Normal

P.T.O.

Pathological Investigation/Radiological Impression are merely opinion and the final diagnosis as they are based on available auto-generated/imaging finding. These opinions should be correlated with clinical findings. A review of further evaluation may be sought whenever considered appropriate.
Consent of Reporting: 1. It is acknowledged that this specimen belongs to the patient named in the test request form. 2. A test result and image may be performed for following reasons: a. Insufficient specimen quality b. Unreliable specimen quality c. Incomplete specimen d. Test completed without request of patient or doctor or because of incorrect code, test name or specimen received. It is agreed that a fresh specimen will be sent for the purpose of re-evaluation on the same day/next day, if required.

TEST REPORT

AGE: 33 YEARS

SEX: F

NAME: MRS. JAKIYA BEGUM

IMPRESSION:

- ❖ Single intrauterine gestational sac with single live fetus with heart activity seen at the time of examination with gestational age of 13 weeks 1 day.
- ❖ Expected date of delivery by ultrasound: 10.11.2024 +/- 10 days.
- ❖ Uterine artery screen negative for PIH.
- ❖ Measured nuchal translucency (1.6 mm) is 31th percentile for present CRL.
- ❖ Placenta posterior low lying extending upto internal OS (Advice- Follow up).
- ❖ Minimal subchorionic collection.

Suggest:- Follow up anomaly scan at 19-21 weeks. Double marker correlation.

DECLARATION:- I Dr. Suraj kabra: Declare that while conducting USG, I have neither detected nor disclosed the sex of her fetus to anybody in any manner.

All measurement including estimated fetal weight are subject to statistical variations.

Thanks for the reference,
With regards,

Dr. Girish Verma
M.D., D.M.R.D.
Consultant Radiologist

Dr. Suraj Kabra
Dr. Suraj Kabra
MBBS, D.N.B.
Consultant Radiologist

Dr. Abhishek Das
MBBS, MD.
Consultant Radiologist

Dr. Sonal Goyal
MBBS, MD
Consultant Radiologist

These reports are for assisting doctors, physicians in their treatment and not for medico legal purpose and should be related clinically.