



GARBHANKUR FETAL MEDICINE CENTRE
A Dedicated Care for the Unborn
ULTRASOUND | FETAL PROCEDURES | GENETICS
Centre of Expertise for Advanced Fetal care

Dr. Prashant Asegaonkar

M.B.B.S., M.S. (OBGY), F.F.M
Consultant Feto-Maternal Medicine Specialist
Fellow & Ex-Consultant in Feto-Maternal Medicine (CIMAR, Kerala)
FMF-UK certified Sonographer (FMF ID - 158741)
MMC REG NO : 2009/12/3764

Patient name	Mrs. KALYANI GADKAR	Age/Sex	31 Years / Female
Patient ID	E42654-24-04-29-3	Visit no	1
Referred by	Dr. YOGESH SHINDE	Visit date	29/04/2024
LMP date	26/01/2024, LMP EDD: 01/11/2024[13W 3D]		

OB - First Trimester Scan Report

Real time B-mode ultrasonography of gravid uterus done.

Route: Transabdominal

Triplet intrauterine gestation

POOR SONOGRAPHIC PENETRATION DUE TO MATERNAL HABITUS.

Type of twinning

Trichorionic Triamniotic Triplet

Maternal

Cervix measured 3.80 cms in length.

Internal OS appears closed

Right Uterine	1.05	● (7%)
Left Uterine	0.72	● (2%)
Mean PI	0.885	● (3%) ✓

Survey

	A	B	C ✓
Fetus	Anterior	Anterior	Anterior
Placenta	Posterior	Adequate	Adequate
Liquor	Adequate	Fetal activity present	Fetal activity present
Fetal activity	Fetal activity present	Cardiac activity present	Cardiac activity present
Cardiac activity	Cardiac activity present Fetal heart rate - 161 bpm	Cardiac activity present Fetal heart rate - 167 bpm	Cardiac activity present Fetal heart rate - 148 bpm

Biometry (mm)

	A	B	C
Fetus	76, 13W 4D ● (90%)	70, 13W 1D ● (56%)	77, 13W 5D ● (92%)
CRL	27.6, 13W 5D ● (58%)	25.9, 13W ● (36%)	26, 13W ● (38%)
BPD	96.5, 13W 5D ● (59%)	94.1, 13W 3D ● (50%)	94.7, 13W 4D ● (52%)
HC	72.6, 13W ● (33%)	70.5, 12W 6D ● (24%)	71.6, 13W ● (28%)
AC	11.9, 13W ● (36%)	10.3, 12W 6D ● (14%)	11.1, 13W ● (26%)
FL			

Fetus A

Aneuploidy Markers

Nasal Bone : Nasal Bone appeared normal for the gestational age

Nuchal translucency : 1.3 mm Nuchal Translucency appeared normal for the CRL.

Ductus venosus : Ductus Venosus flow is normal.

Tricuspid regurgitation : No E/O Tricuspid Regurgitation.

Monday To Saturday Timing - 9 Am to 7 Pm For Appointment Call on 7012826880

Page #1 - 29/C

29 PM

Garbhankur Fetal Medicine Centre Plot No. 58, First Floor, Ahinsanagar, Behind Atul Suzuki, Akashwani Chowk,
Road, Chhatrapati Sambhajinagar (Aurangabad) 431001. Phone No.: 9890727543 Email Id.: garbhankurfetalmedicine@gmail.com



Garbhankur FETAL MEDICINE CENTRE

A Dedicated Care for the Unborn

ULTRASOUND | FETAL PROCEDURES | GENETICS

Centre of Expertise for Advanced Fetal care

Dr. Prashant Asegaonkar

M.B.B.S., M.S. (OBGY), F.F.M

Consultant Feto-Maternal Medicine Specialist

Fellow & Ex-Consultant in Feto-Maternal Medicine (CIMAR, Kerala)

FMF-UK certified Sonographer (FMF ID - 158741)

MMC REG NO : 2009/12/3764

Mrs. KALYANI GADKAR / E42654-24-04-29-3 / 29/04/2024 / Visit No 1

Fetus B

Aneuploidy Markers

Nasal Bone : Nasal Bone appeared normal for the gestational age

Nuchal translucency : 2 mm Nuchal Translucency appeared normal for the CRL.

Ductus venosus : Ductus Venosus flow is normal.

Tricuspid regurgitation : No E/O Tricuspid Regurgitation.

Fetus C

Aneuploidy Markers

Nasal Bone : Nasal Bone appeared normal for the gestational age

Nuchal translucency : 1.6 mm Nuchal Translucency appeared normal for the CRL.

Ductus venosus : Ductus Venosus flow is normal.

Tricuspid regurgitation : No E/O Tricuspid Regurgitation.

FETAL ANATOMY: FETUS A, FETUS B & FETUS C :

Head: Cranial Vault appeared intact. No Ventriculomegaly.

Face Visualized.

Heart: 4 chamber view- 2 distinct inflow stripes noted on Color Doppler. Outflow tracts crossing (Tick sign) demonstrated.

Abdominal wall appeared intact. Cord insertion visualised.

Stomach, Bladder visualised.

All four limbs visualised.

Impression

Trichorionic Triamniotic Triplet Live intrauterine gestation corresponding to a gestational age of 13 Weeks 3 Days

Fetus A, B, C - Intrauterine

Gestational age assigned as per LMP

SUBOPTIMAL EARLY FETAL STRUCTURAL SURVEY OF FETUSES DUE TO VERY POOR SONOGRAPHIC PENETRATION DUE TO MATERNAL HABITUS

FETUS A : NUCHAL TRANSLUCENCY APPEARED NORMAL FOR THE CRL.

EARLY STRUCTURAL SURVEY DOES NOT REVEAL ANY MAJOR ABNORMALITY IN VISUALISED FETAL ANATOMY AT PRESENT.

FETUS B : NUCHAL TRANSLUCENCY APPEARED NORMAL FOR THE CRL.

EARLY STRUCTURAL SURVEY DOES NOT REVEAL ANY MAJOR ABNORMALITY IN VISUALISED FETAL ANATOMY AT PRESENT.

FETUS C : NUCHAL TRANSLUCENCY APPEARED NORMAL FOR THE CRL.

EARLY STRUCTURAL SURVEY DOES NOT REVEAL ANY MAJOR ABNORMALITY IN VISUALISED FETAL ANATOMY AT PRESENT.

SUGGESTED ANOMALY SCAN AT 19-20 WEEKS.

Comments:

- Option of Fetal reduction in one of the fetuses in this Trichorionic Triplet gestation is given to the patient in order to improve maternal and fetal outcome
- Fetal Procedure related pregnancy loss rate of around 3-4% is explained.
- Procedure related risk of 2-3% for Preterm Birth, Premature rupture of membranes and Preterm Birth has well been informed to the patient and relatives.
- Patient and relatives counseled.

I DR. PRASHANT ASEGAONKAR HEREBY DECLARE THAT I HAVE NEITHER DETECTED NOR DISCLOSED THE SEX OF THE FETUS TO ANYBODY IN ANY MANNER.

Dr. Prashant Asegaonkar
MMC REG. NO.
2009/12/3764
M.B.B.S., M.S. (OBGY), F.F.M.

Dr. PRASHANT ASEGAONKAR

CONSULTANT IN FETAL MEDICINE

Monday To Saturday Timing - 9 Am to 7 Pm For Appointment Call on 7012826880

Page #2 - 29/04/24 02:09 PM

Garbhankur Fetal Medicine Centre Plot No. 58, First Floor, Ahinsanagar, Behind Atul Suzuki, Akashwani Chowk,
Road, Chhatrapati Sambhajnagar (Aurangabad) 431001. Phone No.: 9890727543 Email Id.: garbhankurfetalmedicine@gmail.com

KALYANI GADKAR / E42654-24-04-29-3 / 29/04/2024 / Visit No 1

Disclaimer

Note:

Ultrasound and Maternal serum Biochemistry are meant only for risk categorization of patients and are not conclusive modalities to rule out Karyotypic disorders such as Trisomy 21.

Normal Nuchal Translucency measurement does not conclusively rule out Chromosomal/ Genetic disorders in fetus.

- Structural normalcy of the fetus is not synonymous with genetic normalcy.

GARBHANKUR FETAL MEDICINE CENTRE





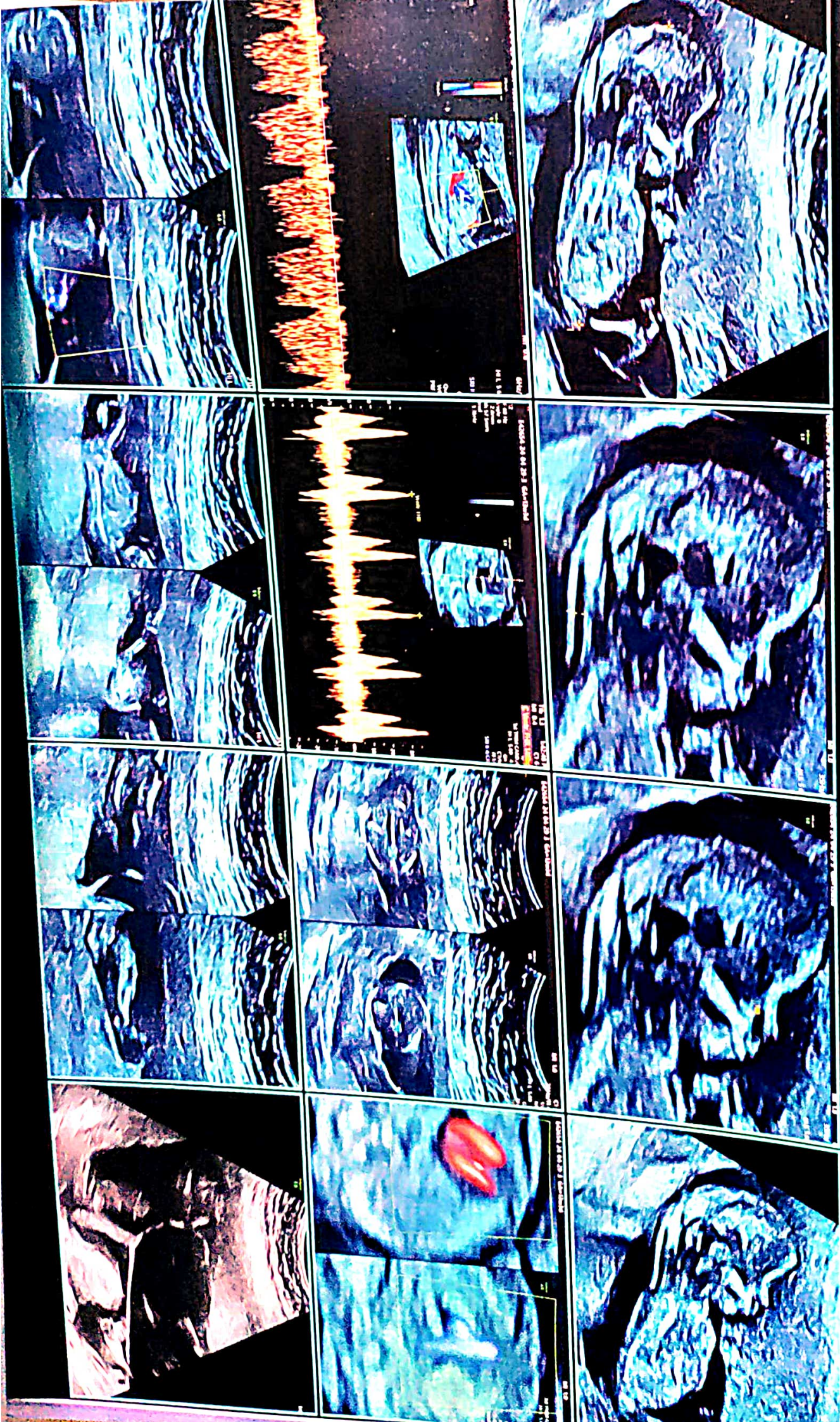

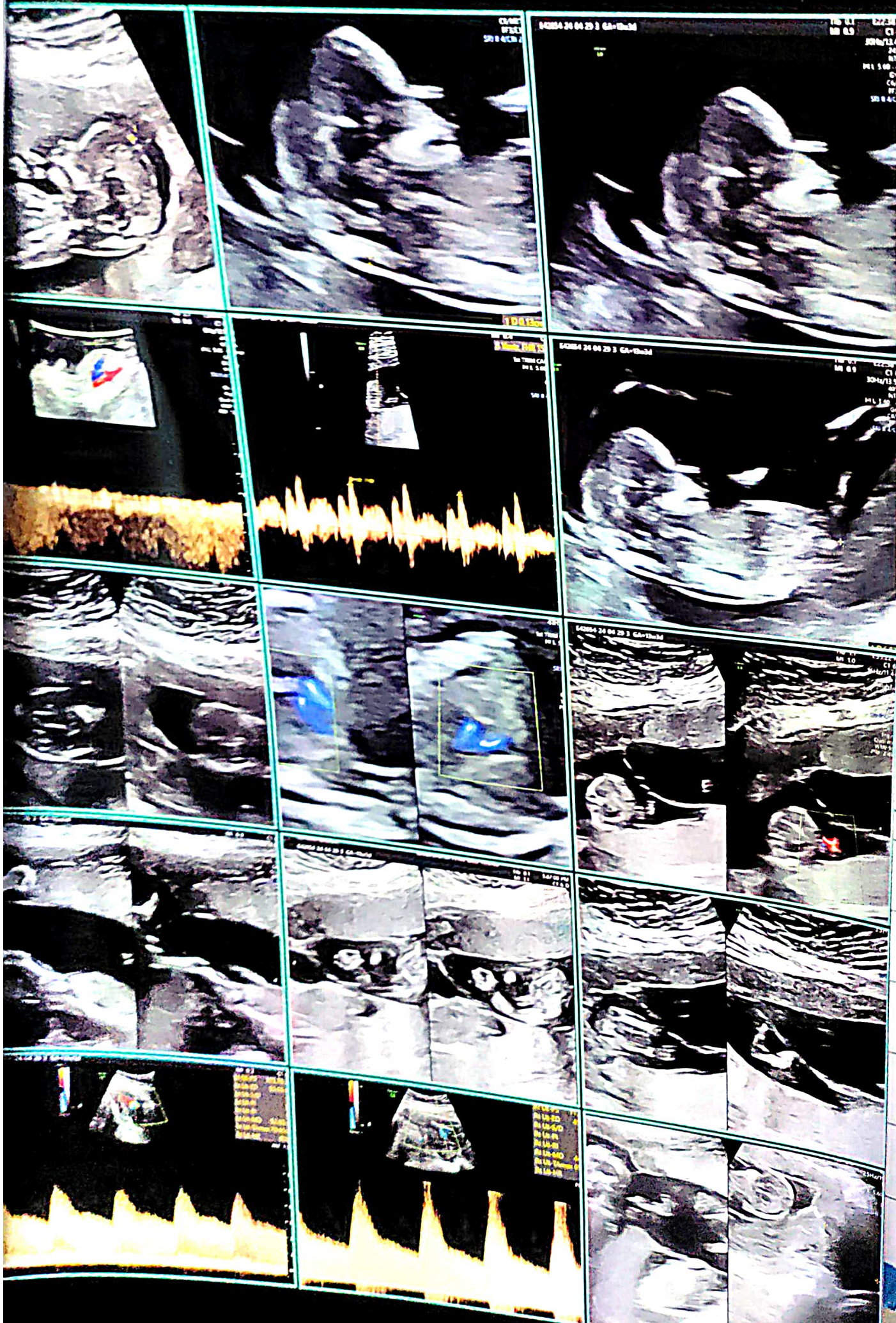

DECLARATION OF THE PERSON UNDERGOING
PRENATAL DIAGNOSTIC TEST / PROCEDURE

No.

Ms. Kalyani Manoj Gadkar

मते की अल्ट्रा-सोनोग्राफी/प्रतिमा स्कॅनिंग करून मी माझ्या गर्भाचे लिंग जाणून घेऊ इच्छित नाही
undergoing Prenatal Diagnostic Test/Procedure. I do not want to know the sex of my foetus.

Manoj
गरोदर स्त्रीची सही/अंगठ्याचा ठसा./Signature/Thumb impression of the
person undergoing the Prenatal Diagnostic Test/Procedure

thumb impression

by (Name):

Sex

(If any):

s & Contact No.:

Signature of a person attesting thumb Impression:

DECLARATION OF DOCTOR

Dr. Prashant Asegaonkar

declare that while conducting ultrasonography / image scanning on

Ms. Kalyani Manoj Gadkar
I have neither detected nor disclosed the sex of her fetus to anybody in any manner

Date: 29/11/2009

Place:

Prashant Asegaonkar
DR. PRASHANT ASEGAONKAR
M.B.B.S., M.S.(OBGY), F.F.M.
MMC Reg. No. 2009/12/3764