

Height :- 5' 1 inch

Weight :- 50 Kg

Date of birth :- 01-10-1999



AURANGABAD DIAGNOSTIC CENTER

- Sonography • Fetal Radiology
- Colour Doppler
- Anomaly Scan • 3D/4D
- Fetal Echo
- Digital X-rays & Procedures

TIMING : 9.00 AM to 9.00 PM Monday To Saturday

Name: Mrs. MAYURI VETAL
Age: 23 Years
Sex: F
Date: 15-May-2024

Ref By: Dr. Shamalee Sarode MS OBGY
Study: NT OBST SCAN
Examined By: Dr. Amit K Ingle

OBSTETRIC US

LMP- 17.02.2024

GA by LMP- 12 wks 4 days

EDD by LMP- 23.11.2024

E/o single live intrauterine pregnancy with Changing presentation at present.

Cervix is normal, cervical length is 36 mm Dominant follicle in maternal right ovary measuring 26 x 23 mm in size

Placenta is forming Anteriorly, low lying at present reaching up to the os

Liquor is adequate.

Movements and cardiac activity regular. Cardiac acceleration with movements normal.
FHR-166/min.

Foetal head, limb buds, pulsatile heart, stomach bubble, orbits, NB, PMT, DV seen. No TR.

Biometry-

CRL- 55.8 mm

12 wks 1 day

B.P.D- 20.7 mm

13 wks 2 days

H.C - 73.1 mm

13 wks 0 day

A.C. - 61.7 mm

13 wks 0 day

F.L. - 9.6 mm

12 wks 6 days

Average USG gestational maturity 12 wks 6 days. EDD-21.11.2024

NT-thickness 1.6 mm (NT value is 54 percentile for this CRL).

Mean uterine artery PI is 0.835 (< 1%tile)

IMPRESSION -12 wks 6 days single live intrauterine pregnancy with changing presentation. Dominant follicle in maternal right ovary.

Advice- follow up anomaly scan and double marker test correlation

I declare that while conducting the USG on patient I have neither detected nor disclosed the sex of foetus in any way.

Amit K. Ingle
Consultant Radiologist

Dr. Neha R. Madle
Consultant Radiologist

Dr. Anup G. Chawade
Consultant Radiologist

Shot on OnePlus

Powered by Triple Camera

Complex, Beside Police Petrol Pump, MGM-TV Center Road, N-10 CIDCO,
Ph : 0240-2951501 / 2382255 / 9730556587

AAROGYAM WOMEN & CHILDREN CARE HOSPITAL

CIDCON-9 TV CENTER ROAD
OPP SARASWAT BANK TV CENTER ROAD,
TV CENTER ROAD, CIDCO N-9,
AURANGABAD
Telephone: 0240-2382054
Fax:
Website:



Name: veal.mmyyut
ID: 20240423-141628-546C
Age: 23 Years
Gender: Female

OB1
Exam Date: 23/04/2024
Equipment Used: MINDRAY DC-30

Clinical Indications & Data

LMP: 17/02/2024 GA: 9w3d EDD(LMP): 23/11/2024 AUA: 9w0d EDD(AUA): 26/11/2024

Gestations: 1 Gravida: 1

Obstetrics - 1 / 2 Page

ID Measurements

CRL

Hadlock

2.29cm

9w0d

8w4d-9w3d

Fetal Measurements

HR: 162Bpm

Sound Image



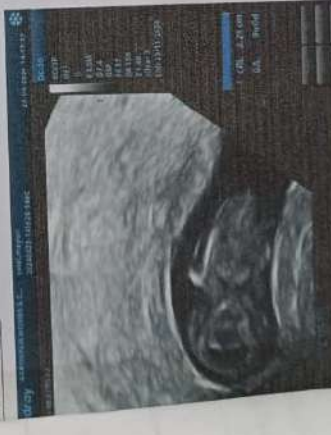

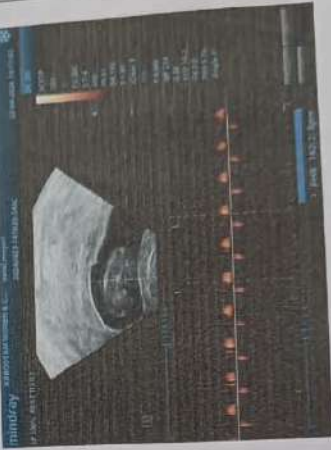

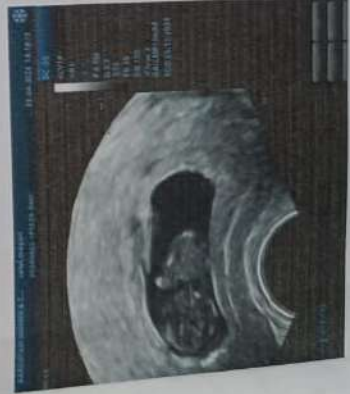

सोनोग्राफी करताना मी
गर्भाच्या लिंगाचे निवाज केलेले नाही.
सत्तेच गर्भवती मातेला अथवा
इतर व्यक्तीला कुठल्याही पद्धतीने
सांगितलेले नाही.

Name: Mrs. MAYURI VETAL
Age: 23 Years
Sex: F
Date: 15-May-2024

Ref By: Dr. Shamalee Sarode MS OBGY
Study: NT OBST SCAN
Examined By: Dr. Amit K Ingle

Risk assessment

Risk for trisomies at 11-13 weeks
Report date 15-05-2024
Examination date 15-05-2024
Gestational age 12+1 weeks

Maternal characteristics

Age in years 24.6
Previous baby/fetus with T21 No
Previous baby/fetus with T18 No
Previous baby/fetus with T13 No
Measurements at 11-13 w

Fetal crown-rump length 55.8 mm
Nuchal translucency 1.6 mm
Fetal heart rate 166 bpm

Risks from history only

Trisomy 21: 1 in 909
Trisomy 18: 1 in 2000
Trisomy 13: 1 in 5000

Risks from history plus NT, FHR

Trisomy 21: 1 in 5000
Trisomy 18: 1 in 10000
Trisomy 13: 1 in 10000

This software is based on research carried out by The Fetal Medicine Foundation. Neither the FMF nor any other party involved in the development of this software shall be held liable for results produced using data from unconfirmed sources. Clinical risk assessment requires that the ultrasound and biochemical measurements are taken and analyzed by accredited practitioners and laboratories.