

(3) Mrs. Shilpa Soni

Age - 29y/f

Double Monkey

DOB — 13/02/1994

LMP — 21/02/2024

Hight — 5'4"

weight — 79.8 kg



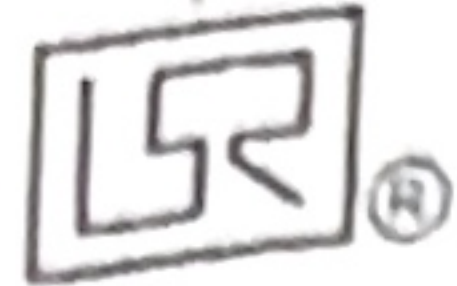

Life Care

SCAN & RESEARCH CENTRE
DIAGNOSTIC CENTRE

Om Parisar, Arya Nagar, Durg (C.G.) 491 001
Ph: 0788 2355701 2355702, Mo: 8349399518
E-mail: bx@lifecarescan.com | website: www.lifecarescan.com
Shivnath Complex, Beside Chouhan Estate, Bhilai (C.G.) 490 023
Ph: 0788-4910002, 4910003, Mo: 9109176001
E-mail: bx@lifecarescan.com | website: www.lifecarescan.com



3T MRI, 128 Cardiac CT Scan, 4D USG, DR Xray BMD, CRCT, Endoscopy, X-ray Mammography
Free Blood Sample Collection From Home, 24x7 Service

TEST REPORT

Reg. No : 200524/167
NAME: MRS. SHILPA SONI

REF. BY.: DR.MANASI GULATI

DGO

AGE: 30 YEARS

Date: 20.05.2024
SEX: F

TYPED BY - AT

ULTRASONOGRAPHY OF GRAVID UTERUS (NT SCAN)

- ❖ Single live intrauterine fetus with changing lie & unstable presentation is seen at the time of examination.
- ❖ CRL measures 6.50 cm corresponds to 12 weeks 06 day.
- ❖ BPD measures 1.86 cm corresponds to 12 weeks 06 day.
- ❖ Foetal cardiac activity is noted. Foetal heart rate 159b/min.
- ❖ Nuchal translucency- 1.4 mm.
- ❖ Intra-cranial translucency- 2.1 mm.
- ❖ Nasal bone (2.3 mm), Tricuspid flow: within normal limits.
- ❖ Ductus venosus flow is normal.
- ❖ Placenta: Posterior wall, mid uterine segment. Grade-0 maturity.
- ❖ OS closed.
- ❖ Both ovaries appear normal in size and echotexture.
- ❖ Cervical length 3.6 cm.
- ❖ Urinary bladder shows normal uniform wall thickness with smooth inner margin.
- ❖ Right UTA
 - Pulsatility index - 1.1
- ❖ Left UTA
 - Pulsatility index - 2.1
 - Mean PI percentile - 1.6
 - Result - Normal

P.T.O.