



త్రవేణి హాస్పిటల్

TRIVENI HOSPITAL



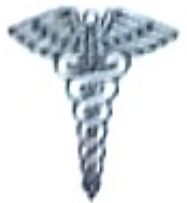

గ్రీన్లాండ్ హాస్పిటల్ గేటు ఎదురుగా, టాటర్స్, బాలన్, నల్లగొండ

Dr. G. TRIVENI

M.B.B.S., M.S. (Obgy)
Obstetrician & Gynaecologist
Infertility Specialist
Regd. No. 52814

సంప్రదించు వేళలు :

ప్రసవం ఉ. గం. 10-00 నుండి రాత్రి గం. 7-00 వరకు
అవివారం ఉ. గం. 10-00 నుండి ఉ. గం. 2-00 వరకు

Call: 7569550452, 8302900950

డా॥ బి. త్రవేణి

M.B.B.S., M.S. (Obgy)
ప్రసవం మరియు స్త్రీల వ్యాధి నిపుణుడు
Regd No 52814

Pt's Name: Mrs. Vasanthika w/o. Srinavahulu Bahmakal Age 24 Sex F

GPLAD

Wt: 60 kg

Temp: 37.5

PR: 82/min

BP: 100/70 mmHg

Heart: S (S, T)

Lungs: NAD

DOB: 12-04-2000

Adv

PM

Next month
TSH, FSH, FT₄

C/O Nausea
d/c for
problem
PA-SFT
at pulse
rate
for Cereb
d/c

T. Algebrin SR
154

Date: 24/5/24

Valid Upto: 21/6/24

LMP: 24-02-2024

EDD:

S.EDD:

ML:

Consanguinity Yes/No.

Menstrual Periods:

Reg/Irregular

1. T. Pan D
154
2. T. Bifolate
1150
3. T. Caca-2
154
4. Syp Vitagen
100
5. PC Prot powder
100

40016049

PRIME SCAN CENTRE

DIAGNOSTICS & POLY CLINIC

Beside Kadimi Hospital,
Doctor's Colony,
NALGONDA-508 001 (TS)
primediagnosics.nlg@gmail.com
www.primescancentre.com
Ph: 93465 06085, 9705344683

PT.NAME:MRS.P.VASANTHA

AGE/SEX:24YRS/F

REF BY:DR.TRIVENI MS

DATE: 24-May-24

REAL TIME ULTRASONOGRAPHY OF GRAVID UTERUS

UTERUS: Enlarged in size.

E/o a well defined, regular gestational sac with fetal pole in it.

Fetal cardiac activity seen & regular (168 bpm).

Crown to rump length is 52 mm corresponding to 12 weeks 0 days of gestational age.

NT: 1.9 mm.

Nasal bone visualized

No e/o TR

Placenta seen anteriorly upper & lower segments grade '0'

Lower end of placenta to internal os distance 19 mm

Cervical length: 3.6 cm.

EDD(CGA): 06-12-2024.

Ductus venosus shows normal wave form,
no e/o decrease / absent / reversal of diastolic flow

	PI	RI	S/D
Ductus venosus	1.1	0.6	2.8

IMPRESSION:

1. SINGLE LIVE INTRAUTERINE GESTATION OF 13 WEEKS 2 DAYS
2. GRADE I PLACENTA PREVIA
3. RIGHT SIMPLE OVARIAN CYST (54x47 mm)

Repeat scan at 20 weeks

*The above Impression is Differential Diagnosis.

The diagnosis is to be confirmed with other necessary investigations *

FOR EXACT EVALUATION OF SUSPECTED IUGR SERIAL SCANS ARE HELPFUL.
IN SPITE OF SINCERE SEARCH, ABNORMALITIES CAN BE MISSED DUE TO TECHNICAL FACTORS.
FOR DETECTING MULTIPLE GESTATIONS, EARLY SCANS FROM 10 WEEKS ARE NECESSARY.
DETERMINATION OF FETAL SEX IS ILLEGAL (SECTION ACT 1994) -
IN BOH WITH HTM, DOPPLER STUDIES ARE HELPFUL IN EVALUATING VIABILITY.
THIRD TRIMESTER SCAN IS NOT FOR FETAL ABNORMALITIES.
CARDIAC ABNORMALITIES CAN NOT BE RULED OUT. SUGGESTED TFFA SCAN FOR CARDIAC EVALUATION.
I HAVE NOT DISCLOSED THE SEX OF THE FETUS TO ANYBODY IN ANY MANNER.
(This is professional opinion, please consult with other necessary investigation, clinical examination)


DR.CH.PRASHANT REDDY
MBBS, DMRD
REGD NO: 43302
CONSULTANT RADIOLOGIST

OUR FACILITIES: CT Scan, Ultrasound, Colour Doppler, Digital X-Ray,
Computerized Laboratory