

24/5/24

① Mrs. Sweeti Dixit
(Santoshi Jogi)

Age - 28 y/f

Double Marker

① DOB → 03/07/1995

② LMP → 29/02/2024

Height → "5" feet

Weight → 43.6 kg



Life Care

SCAN & RESEARCH CENTRE
DIAGNOSTIC CENTRE

Om Parvat, Arya Nagar, Durg (C.G.) 491 001
Ph: 0788 2356701, 2355702, Mo: 9349999518
E-mail: 1. lifecare@lifecare.com 2. website: www.lifecare.com
Shivnath Complex, Beside Chouhan Estate, Bhisai (C.G.) 490 023
Ph: 0788-2310002, 4310003, Mo: 9109174001
E-mail: 1. lifecare@lifecare.com 2. website: www.lifecare.com
3T MRI, 128 Cardiac CT Scan, 4D USG, DR X-ray, BMD, CBCT, Endoscopy, X-ray Mammography
Free Blood Sample Collection From Home, 24x7 Service



TEST REPORT

Date: 24.05.2024
SEX: F

AGE: 28 YEARS

TYPED BY - AT

Reg No : 240524/201
NAME: MRS. SANTOSHI JOGI
REF. BY: DR. MANASI GULATI DGO

ULTRASONOGRAPHY OF GRAVID UTERUS (NT SCAN)

- ❖ Single live intrauterine fetus with changing lie & unstable presentation is seen at the time of examination.
- ❖ CRL measures 5.84 cm corresponds to 12 weeks 02 day.
- ❖ BPD measures 1.93 cm corresponds to 13 weeks 0 day.
- ❖ Foetal cardiac activity is noted. Foetal heart rate 170 b/min.
- ❖ Nuchal translucency- 1.3 mm.
- ❖ Intra-cranial translucency- 2.3 mm.
- ❖ Nasal bone (1.8 mm), Tricuspid flow: within normal limits.
- ❖ Ductus venosus flow is normal.
- ❖ Placenta: Anterior wall, mid uterine segment. Grade-0 maturity.
- ❖ OS closed.
- ❖ Both ovaries appear normal in size and echotexture.
- ❖ Cervical length 3.5 cm.
- ❖ Urinary bladder shows normal uniform wall thickness with smooth inner margin.

❖ Right UTA	-	0.8
• Pulsatility Index	-	
❖ Left UTA	-	2.4
• Pulsatility Index	-	
• Mean PI percentile	-	1.6
Result	-	Normal

P.T.O.

These reports are generated by an automatic system and are for informational purposes only. They should be correlated with the clinical findings and the final diagnosis as they are based on available data generated during imaging. These opinions should be correlated with the clinical findings and the final diagnosis as they are based on available data generated during imaging. These opinions should be correlated with the clinical findings and the final diagnosis as they are based on available data generated during imaging.



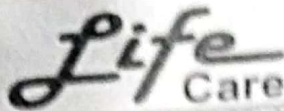

SCAN & RESEARCH CENTRE
DIAGNOSTIC CENTRE

1 Oak Park Dr., York Manor, Burg (C.B.) 491-801
PH (781) 276-0072 / 276-7732 FAX (781) 276-0072
E-mail info@oakpark.com URL www.oakpark.com

2 Spalden Complex, Baystate Courtyard Estate, Whitier (C.G.) 496-023
PH (781) 870-0032 / 870-0033 FAX (781) 870-0131
E-mail info@spalden.com URL www.spalden.com

3 ST MIR 128 Condit CT Scituate MA 01908 Off Phone 508D 680CT Endersgrove X-132 Mammography

Free Blood Sample Collection From Home - 24hrs Service



TEST REPORT

SEX: F

NAME: MRS. SANTOSHI JOGI

AGE: 28 YEARS

IMPRESSION:

- IMPRESSION:**
- ❖ Single intrauterine gestational sac with single live fetus with heart activity seen at the time of examination with gestational age of 12 weeks 05 days.
 - ❖ Expected date of delivery by ultrasound: 01.12.2024 +/- 10 days.
 - ❖ Uterine artery screen negative for PIH.
 - ❖ Measured nuchal translucency (1.3 mm) is 31th percentile for present CRL.
- Correlation with biochemical

Suggest:- Follow up anomaly scan at 19-21 weeks. Correlation with biochemical markers.

DECLARATION:- I Dr. Suraj kabra: Declare that while conducting USG, I have neither detected nor disclosed the sex of her fetus to anybody in any manner.

Thanks for the reference,
With regards,

Dr. Girish Verma
M.D., D.M.R.D.
Consultant Radiologist

Dr. Suraj Kabra
MBBS, D.N.B.
Consultant Radiologist

Dr. Abhishek Das
MBBS., MD.
Consultant Radiologist

Dr. Sonal Goyal
MBBS, MD
Consultant Radiologist

M.D., D.M.R.D.
Consultant Radiologist
These reports are for assist

Dr. Girish Verma
M.D., D.M.R.D.
Consultant Radiologist

MBBS, D.N.B.
Consultant Radiologist

These reports are for assisting doctors, physicians in their treatment and not for medico legal purpose and should be read in conjunction with the clinical history and the final diagnosis as they are based on available auto generated imaging finding. These opinions should be correlated with the radiologist's report and the patient's clinical history.