



Dr. Burgute's

BARSHI IMAGING CENTRE

Imaging Beyond Imagination

रत्नमाला र. जाधव-बुर्गुटे

M.B.B.S., D.M.R.E.

MMC Reg. No. 2005/07/3044

NAME	Mrs SNEHAL RAHUL THONGE	AGE	20 Years 3 Months
REF. BY	Dr. DEVDATTA S. MORE SIR	GENDER	FEMALE
DATE	25/05/2024	PATIENT ID	BIC/294/2024-2025/637

OBST SCAN

LMP - 22/02/2024

GA- 13 wks. 2 days

EDD BY LMP - 28/11/2024

A single intrauterine gestation is seen.

Perisac normal decidual reaction is seen.

Placenta- developing POSTERIOR, low lying reaching up to internal os

No obvious placental separation or internal haemorrhage seen at present.

CERVIX- 3.3 cm

Internal os- closed.

Foetal cardiac activity is well appreciated and appears regular, **FHR- 151 bpm**

Foetal movement is well appreciated.

Cord- normal.

Placental cord insertion site- normal, foetal cord insertion site- normal,

Foetal skull/brain appears normal, heart- normal, abdomen- appears normal, stomach- visible, hands- both visible, feet- both visible, spine- normal.

No adnexa pathology/mass seen.

Growth parameters

Parameter	Value	GA
CRL	86.6 mm	14 W 4 D
BPD	26.11 mm	14 W 4 D
FL	13.25 mm	13 W 6 D

Indicators-

Number - single
Viability - viable
Nasal bone - 3.31 mm
Nuchal translucency - 1.5 mm

Ductus venosus shows normal flow and spectral wave pattern (images given).

Right Uterine artery PI is 1.83 And Left Uterine artery PI is 1.69

Mean Uterine artery PI is 1.76 (69 % Normal)

IMPRESSION-

- A Single Live Intrauterine Foetus of Age 14 Wks. 4 Days.

Advise- follow up USG AND anomaly scan at 19 to 20 weeks.

EDD BY USG- 21/11/2024

Dr. Ratnamala R. Jadhav-Burgute declare that I have not detected or declared sex of foetus to anybody in any manner.

Dr. Ratnamala R. Jadhav-Burgute
MBBS, DMRE (2005/07/3044)

Dr. Ratnamala R. Jadhav
MBBS, DMRE
Reg. No. 2005/7/3044

Dr. Ratnamala R. Jadhav
MBBS, DMRE
Reg. No. 2005/7/3044

Mobile No. : 8390 985 985 / 9922 432 197 • Email : barshiimagingcentre@gmail.com

• कृपया हमें अपनी रिपोर्टों के साथ सभी रिपोर्टों को समय पर • PLEASE BRING ALL REPORTS EVERY TIME



Scanned with OKEN Scanner





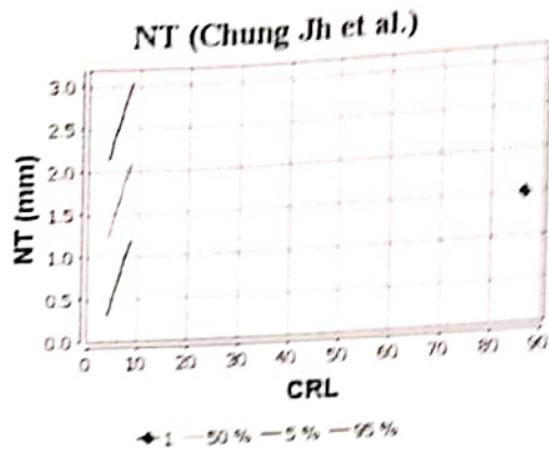

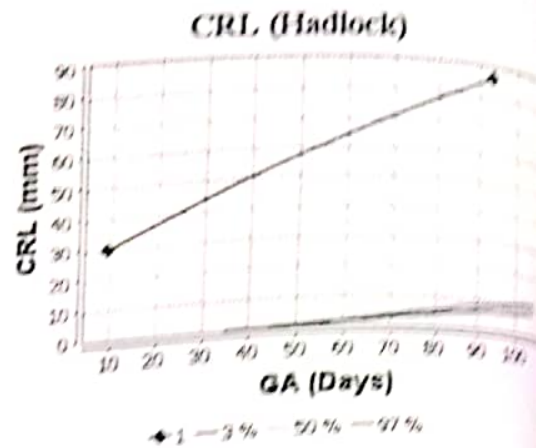

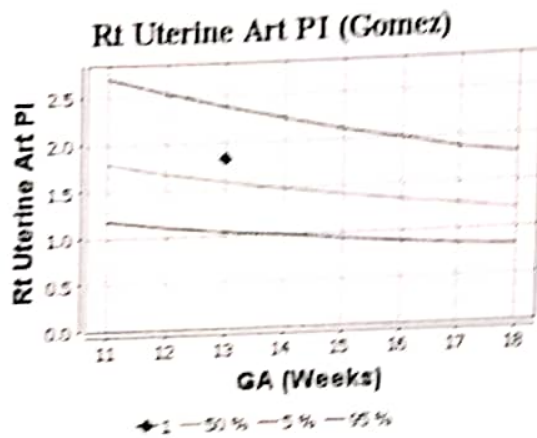

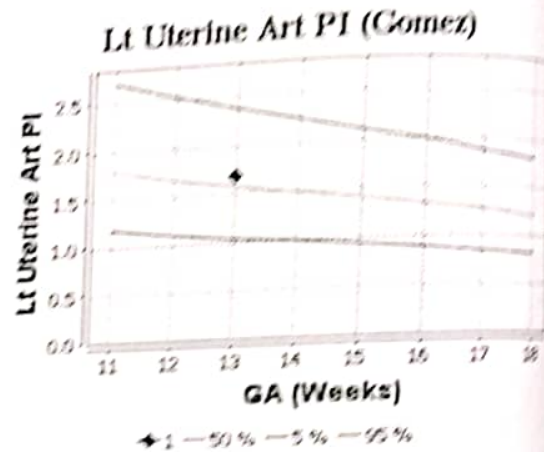

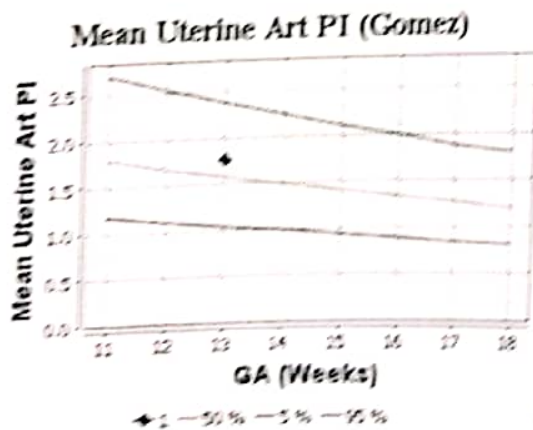

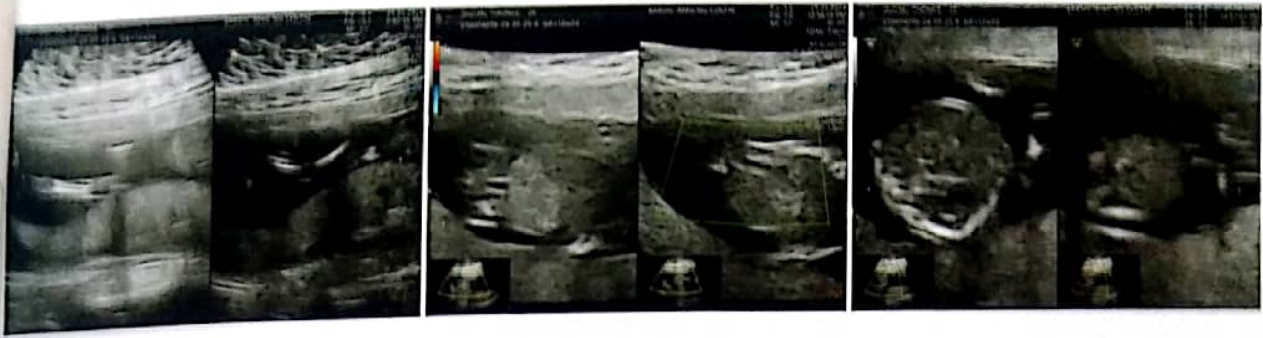

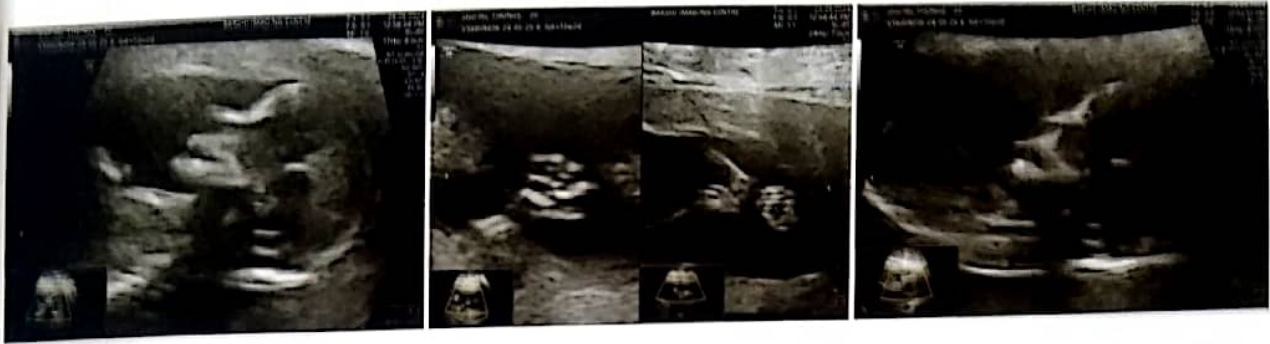

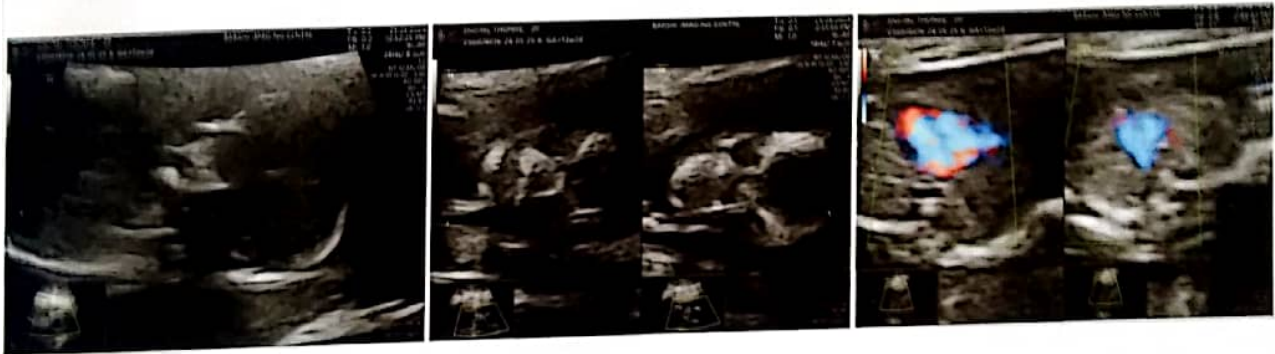

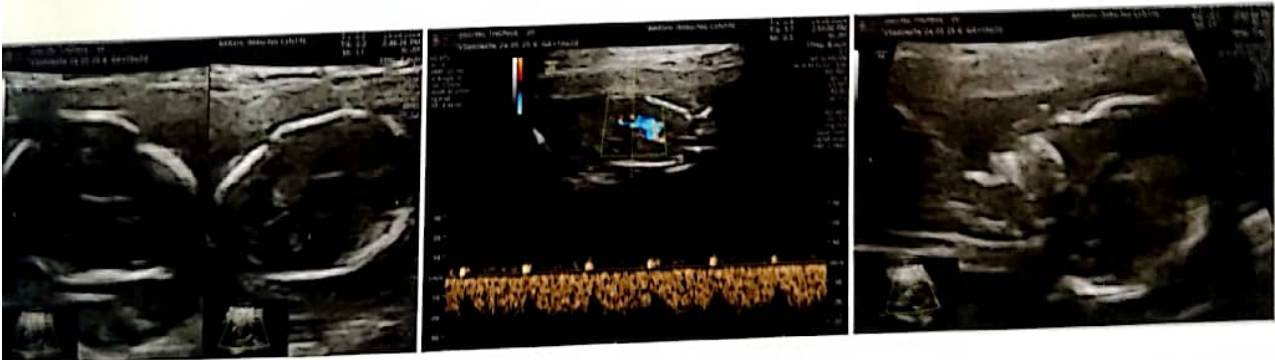

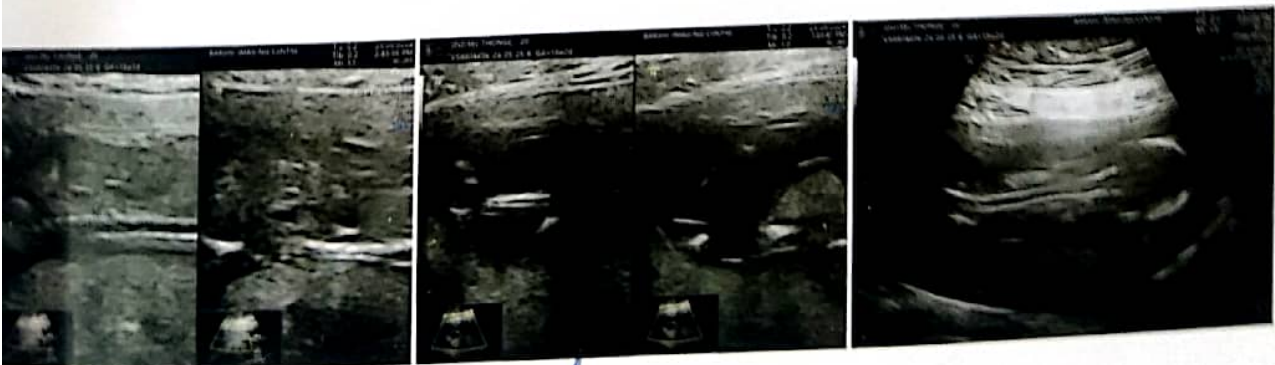

6