

27/5/24

① Mrs. Chanebika Verma
Age - 23 y/f

Quadruple Marker

DOB — 06/07/2000

CMP — 7/01/2024

Height — 5'2"

Weight — 53.5 Kg

Dr. Dilip Soni

M.B.B.S., D.M.R.D.

Fetal & Maternal Ultrasound & Obstetrical Imaging
Consultant Radiologist

VISION DIAGNOSTIC

3D/4D COLOR SONOGRAPHY DIGITAL X-RAY

Patient name: Mrs. CHANDRIKA VENKA
Patient ID: L8736 24/05/2024
Referred by: Dr. MANASI GULATI
LMP Date: 02/01/2024

Age/Sex: 23 Years / Female
Visit No: 1
Visit Date: 27/05/2024
LMP EDD: 13/10/2024

OB - 2/3 Trimester Scan Report

Single intrauterine gestation

Maternal
Cervix measured 3.78 cms in length.
Internal os is closed. Cervix length is normal

Right uterine PI: 1.6
Left uterine PI: 1.22
Mean PI: 1.41 (78%ile)

Fetus
Survey

Presentation: Cephalic
Placenta: Posterior mid grade I
Liquor: Adequate
Umbilical cord: Three Vessel cord seen.
Fetal activity: Fetal activity present
Cardiac activity: Cardiac activity present

Biometry (Hadlock)



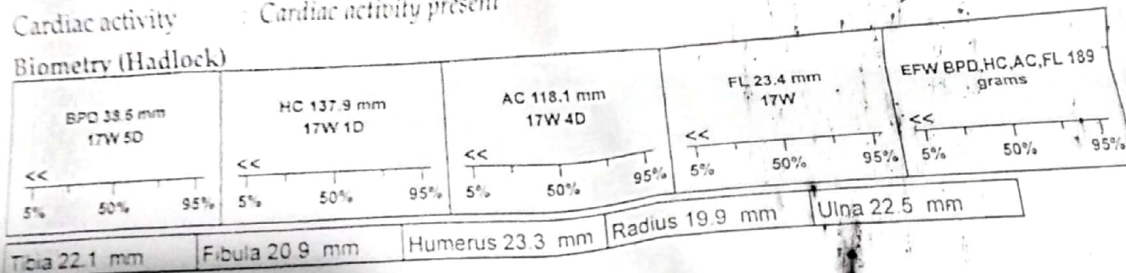

Aneuploidy Markers

Nasal Bone: 5.74 mm - Normal
Nuchal Fold: 3.19 mm - Normal

Fetal Anatomy

Head

Cisterna magna measured 5.44 mm
Midline falx seen. Both lateral ventricles appeared normal.
Posterior fossa appeared normal. No identifiable intracranial lesion seen.

Neck

Fetal neck appeared normal

Spine

Entire spine visualized in longitudinal and transverse axis.
Vertebrae and spinal canal appeared normal

Face

Shop No. 52, Housing Board Complex
Near New Bus Stand, Durg (C.G.)

0788-4011112
+91 9589257202
+91 9589276202

Info@visiondiagnostic.in
http://visiondiagnostic.in

Dr. Dilip Soni



VISION DIAGNOSTIC

3D/4D COLOR SONOGRAPHY DIGITAL X-RAY

Mrs. CHANDRIKA VENIA / E09736-24-05-27-1 / 27/05/2024 / Visit No.1

Thorax

Both lungs seen.
No evidence of pleural or pericardial effusion.
No evidence of SOL in the thorax.

Heart

Heart appears in the mid position. Intracardiac echogenic focus seen.
Four chamber view normal. Outflow tracts appeared normal.
LVOT & RVOT appeared normal.

Abdomen

Abdominal situs appeared normal. Stomach and bowel appeared normal.
Normal bowel pattern appropriate for the gestation seen.
No evidence of ascites. Abdominal wall intact. Perineum not assessed due to PNBT prohibition.

KUB

Right and Left kidneys appeared normal.
Bladder appeared normal

Extremities

All fetal long bones visualized and appear normal for the period of gestation.
Both feet appeared normal

Impression

-Single Live Intrauterine Pregnancy In Cephalic Presentation Is Seen At The Time Of Examination of 17 Weeks & 3 Day.
-LMP gestational age- 20.1 weeks.
-Estimated foetal weight is 189 +/-28 gms.
-Discrepancy of >2weeks from LMP gestational age(above normal limit)
-Isolated intracardiac echogenic focus seen.
-Bilateral uterine artery Doppler is screen negative for PIH.
-Assigned EDD(as per 1st ultrasound EDD) : 28/10/2024.
2nd trimester screening for Downs
Maternal age risk 1 in 1425

Fetus	2nd Trimester Downs Risk Estimate	Markers name
A	1 in 1500	Intracardiac echogenic focus

Adv. Review of 3 weeks for C.C.

Disclaimer

I Dr. Dilip Soni declared that while conducting ultrasound examination on this patient, I have neither detected sex of fetus nor disclose sex of her fetus to any body in any manner.
-Fetal heart is grossly normal in current screening, all cardiac deformities cant be ruled out on this study & a dedicated fetal echocardiography is recommended, in case of clinical suspicion & a strong relevant history of genetic presence & maternal medications.
-Fetal medicine is dynamic process any fetal disease can present any time as changing dynamic process.
-Scan done as per guideline of ISUOG



Dr. Dilip Soni (D.M.R.D.)
Consultant Radiologist

Shop No. 32, Housing Board Complex
Near New Bus Stand, Durg (C.G.)

0788-4011122

Info@visiondiagnostic.in
www.visiondiagnostic.in