

ID

Name

Birth Date

Gender

05062024-110053AM

PADWAL, ARCHANA

Female

Accession #

Exam Date

Description

Operator

05-06-2024



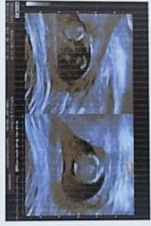

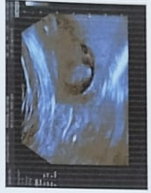

Patient ID No. : 132403821  
Reg. Date/Time : 05/06/2024 10:57:05  
Patient's Name : Archana Prasad Padwal - 29 Year / Female  
Ref. By : Dr. Anuradha Sarode  
Client Name : Wakad



Card ID : 202422781

Transabdominal USG was done

### NT SCAN

### FINDINGS :

L.M.P : 12 /03/2024      GA: 12 weeks 1 days      EDD: 17/12/2024

There is a single smooth walled intrauterine gestational sac with single fetus.

Fetal cardiac activity and fetal activity are present.

Fetal heart rate is regular. FHR is 170 bpm.

Placenta - Posterior, **low lying. (suggested follow up for migration)**

It appears homogenously hyperechoic. No e/o subchorionic bleed seen.

Liquor is adequate. Cervical length- 3.7cm

### Fetal biometry :

CRL is 5.49 cm corresponding to 12 weeks 1 days.

BPD is 1.54 cm corresponding to 12 weeks 1 days.

AC is 4.87 cm corresponding to 12 weeks 1 days.

FL is 0.56 cm corresponding to 12 weeks 1 days..

### Fetal aneuploidy markers:

Nuchal translucency - 1 mm (17 th percentile)

Nasal bone - seen.

DV shows normal wave pattern.

No e/o TR seen.

ICT seen.

### Primary fetal anatomy survey:

Skull bones are well ossified. There is no distortion of skull shape.

Both lateral ventricles appear normal and are filled up with echogenic choroid plexus. Falx midline. Both orbits and mandible appear normal.

Normal vertebral alignment and integrity is seen.

Umbilical cord insertion appears normal.

Stomach bubble is visualized. All four limbs are visualized.

*Bilateral uterine arteries Doppler shows PI value of 1 on right side and 2.5 on left side with average PI value of 1.75 (57 th normal).*

### IMPRESSION :-

Single live intrauterine gestation corresponding to gestational age of 12 wks 1

DR. CHARUDUTT DESAI  
MBBS, MD, DNB, Reg No. 2018/10/5279  
RADIOLOGIST

Print Date : 05/06/2024 12:36:34

Page 1 of 2

\*\*\* Open All Days (On Sunday till 12:30 pm) - Emergency Services 24x7 CT scan & Laboratory (Home Collection Available) \*\*\*

Medimap Healthcare Pvt. Ltd.

Shop no. 1, 2, 3 Wakad Centre,  
Near Bhumkar Chowk, Wakad, Pune - 57

For Home Visit & Appointments:  
07969 00 7969

Email  
info.medimap@gmail.com



Patient ID No. : 132403821

Card ID : 202422781



Reg.Date/Time : 05/06/2024 10:57:05

Patient's Name : Archana Prasad Padwal - 29 Year / Female

Ref. By : Dr.Anuradha Sarode

Client Name : Wakad

### NT SCAN

days .

Gestational age is assigned as per LMP.

Adv- Anomaly scan at 18-20 weeks. Appointment date: 17.07.2024

I hereby declare that, I have neither detected nor disclosed the sex of her fetus to anybody in any manner.

(All congenital abnormalities cannot be detected on USG)

--End Of Report--

**DR. CHARUDUTT DESAI**  
MBBS, MD, DNB, Reg No. 2018/10/5279  
RADIOLOGIST

Print Date : 05/06/2024 12:36:34

Page 2 of 2

\*\*\* Open All Days (On Sunday till 12:30 pm) - Emergency Services 24x7 CT scan & Laboratory ( Home Collection Available) \*\*\*

**Medimap Healthcare Pvt. Ltd.**

Shop no. 1,2,3 Wakad Centre,  
Near Bhumkar Chowk, Wakad, Pune - 57

For Home Visit & Appointments:  
07969 00 7969

Email  
info.medimap@gmail.com