

PRIYANKA Mose 28/F

Date of Birth 05/03/1995

Weight - 59 kg

Hight - 5.4

Double Marker

Name: Mrs. PRIYANKA ROHIDAS MORE  
Age: 27 Y  
Sex: F  
Date: 05-Jun-2024

Ref By: Dr. BHAGYASHRI P CHOUDHARI MBBS  
DGO  
Study: OBSTETRICS  
Examined By: Dr. DNYANESHWAR P LAHANE  
MBBS, DMRE. Reg. No. 2005/02/1114



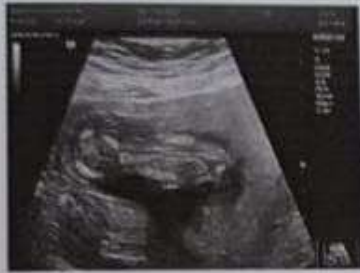

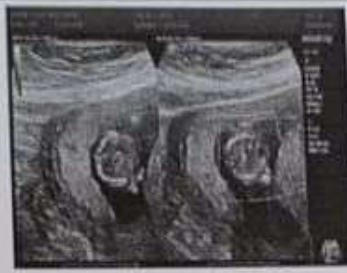

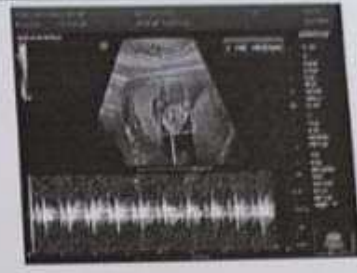

**OBSTETRIC USG**

E/O SINGLE LIVE INTRAUTERINE FOETUS NOTED LMP - 08.03.2024 EDD - 13.12.2024  
INTERNAL OS IS CLOSED AND CX LENGTH IS 3.5 CM. NO FLUID IN CANAL.  
LIQUOR ADEQUATE, PLACENTA - FUNDAL.

FOETAL HEART RATE - 149 BPM,

FOETAL MOVEMENTS ARE NORMAL

**BIOMETRY**

CRL- 68 MM 13 WKS 1 DAY

AVG US GESTATIONAL MATURITY 13.1 WKS

E.D.D. BY TODAY USG = 10.12.2024

**IMPRESSION - SINGLE LIVE INTRAUTERINE FOETUS OF 13.1 WKS**  
NT-1.77 mm, IT- 2.6 mm. NB- seen. all four extrimities appear grossly normal, fetal stomach seen, DV flow normal. No TR seen. Uterine artery PI Normal. 3 vessels cord seen.  
No obvious structural abnormality seen in present scan.  
**Measured NT value is 50 percentile for this CRL.**

anomaly scan at 21 weeks double marker correlation

**DECLARATION** - I DR DNYANESHWAR P LAHANE while undergoing ultrasonography ON PATIENT HAVE  
NEITHER DETECTED NOR DISCLOSED THE SEX OF FOETUS TO ANYBODY IN ANY MANNER.

Dr. DNYANESHWAR P LAHANE  
MBBS, DMRE. Reg. No. 2005/02/1114







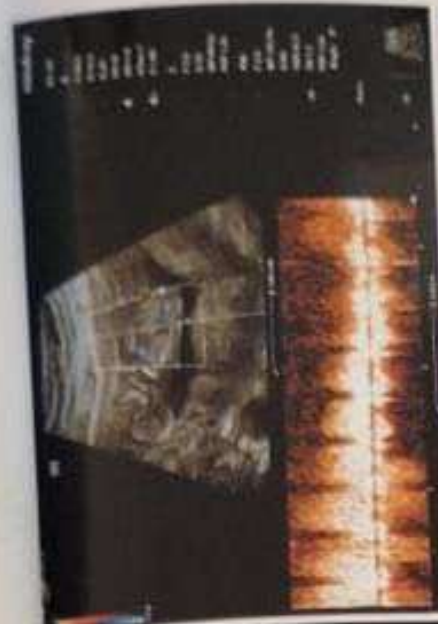

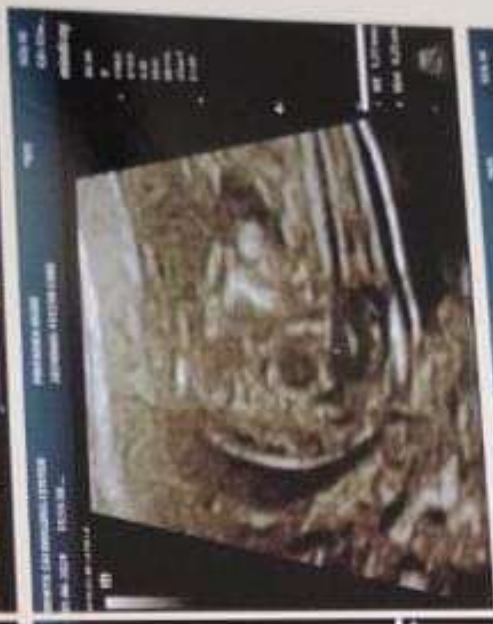

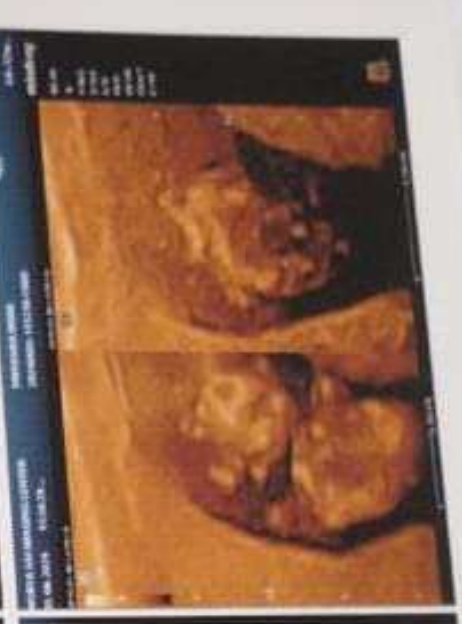

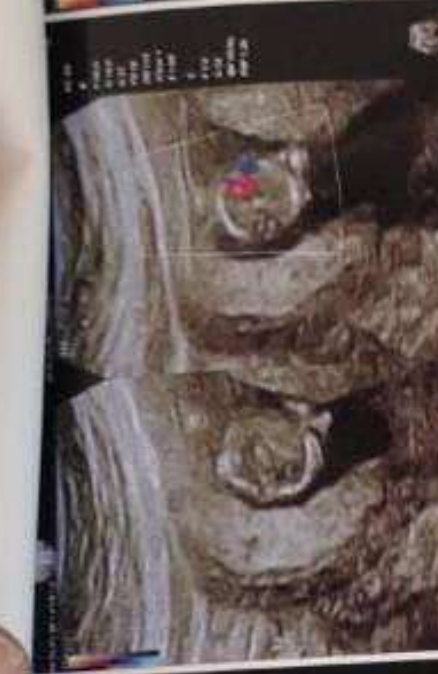

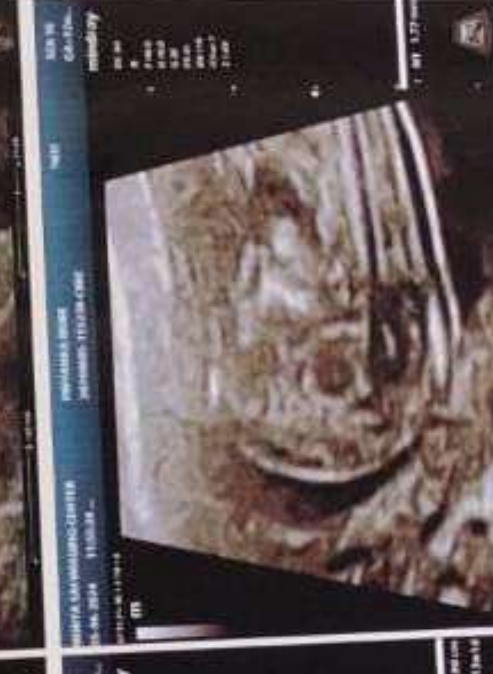

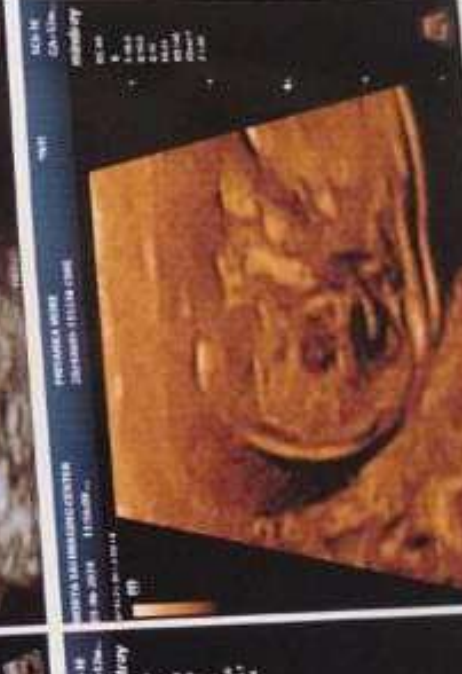

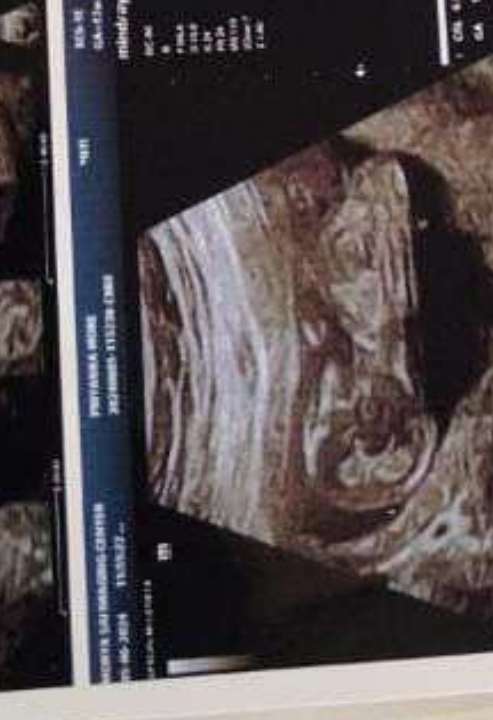

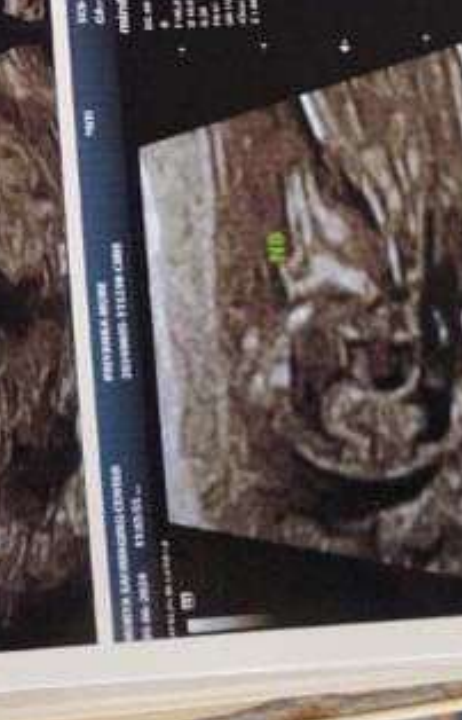

तेजस्वर्ध शोकात्  
 शेगाभी / भागा  
 तयार होणा  
 णाच्या पोटात  
 त. स्वाभुष  
 निधत्तर्ध कणा  
 हुतर तपास  
 दिसलीलध  
 सोनोग्राफी  
 सोनोग्राफी  
 यादी यांवे  
 याबरोबर तय  
 दिसत नाही  
 हृदयासाठी  
 dro  
 wis wh  
 ible O  
 unt, foe  
 Dedicat  
 or furth

