

ANANDI MULTISPECIALITY HOSPITAL

Plot No 4, Infront Of HDFC Bank, Sutgirni Chowk To Shivaji Nagar Road, Garkheda Parisar,
AURANGABAD - 431001

Name: INGALE VANDANA
Age: 33 years
Sex: F
REF BY: DR AMRUTA PAWAR

Date: 14-May-2024

USG OBSTETRICS (NT SCAN)



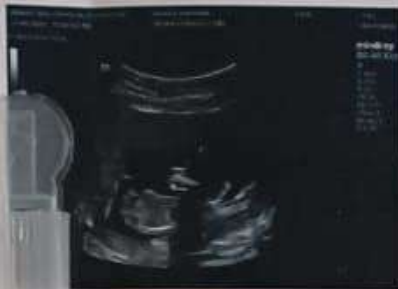

LMP=15/02/2024, GA BY LMP=12 WEEKS 5 DAYS.

Uterus is gravid and shows single gestational sac.

Cardiac activity: Present. Heart Rate: 158 bpm

CRL : 6.7cm measures approx. 13 Wks 0 days.

EDD: 19/11/2024



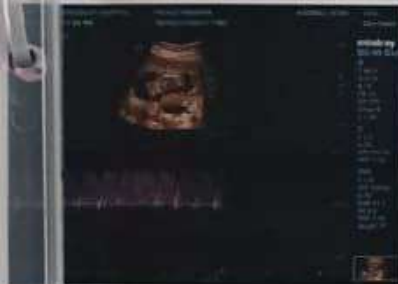

Placenta: ANTERIOR

Nuchal translucency: 1.6 mm. ✓

Nasal bone: Present

Diencephalon: Normal

Ductus venosus: Normal



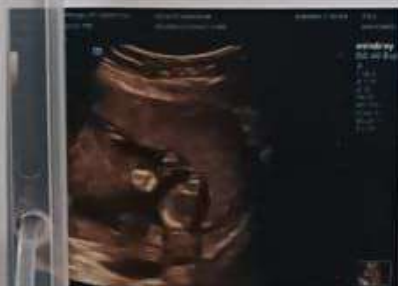

Fundic bubble: Seen

Urinary bladder: Normal

Fetal movement: Present

No retroplacental collection is seen

Internal OS is closed. Cervix length: 3.6 cm.
RT Ut PI=0.75, LT UT PI=0.66.



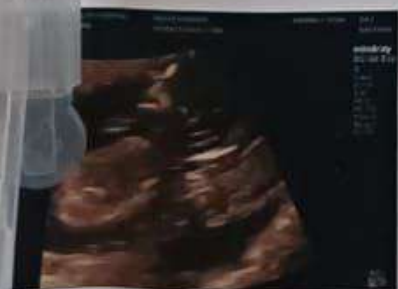

OPINION:

- A single live intrauterine gestation of average age 13 weeks 0 days.
- Normal Nuchal translucency scan


CONSULTANT RADIOLOGIST