

ASHAVI CLINIC

Dr. Prerna Thapa
MBBS, CGO, DMCH
Fellowship in OBS/Gynae
Medical Officer
Indian Red Cross Society
Bhopal



Clinic :
Shop No. 5, Fortune Estate
Kolar Road, Bhopal (M.P.)
Mob.: 9425012122
Timing : 7 pm - 9:30 pm
(Sunday Closed)

Rx

Mr Pali
Pani
294

Date 13/5/20

sup 800
A

Unsh 5
11A
16-18
Bau

200 faw-20 + 200

200 smother 200

2 Essey-12

(6/6)

As drawn powder th
2000

464
ser
us
eggs scan
to 10th
follic
celler

BP 110/70

ser
113-80
- RB
TSH

12/6/21

(See
Quadrangle
Notes)

~~R~~

Lab Disfr 47
— 4 m

~~So~~ 504
SR 114702

Lab Disfr 47
— 4 m

Asyumi 1402 42
— 4 m

Asyumi 1402 42
— 4 m



BAWEJA SONOGRAPHY CENTRE

Shop.No-7, GF-2, Nirupam Estate, Hoshangabad Road, Bhopal

DR. SAURABH BAWEJA
MBBS, DMRD, DNB
MOB--9303131845, 7723965552

4DTARGET SCAN

Name MRS PALI	Ref By DR P THAPA
Age/Sex:- A/ 'F	Date: 3/6 /24

REPORT

FETAL CNS Fetal spine is traced normal.

No evidence of any spina bifida or meningomyelocele is seen.

Fetal brain is normal.

Both thalami, cerebellum and cavum septum are normal.

Ventricles and brain stem are normal.

No evidence of hydrocephalus is seen

FETAL LIMBS

Fetal upper and lower limbs are normal.

Hands and feet are normal.

No evidence of CTEV is seen.

FETAL CHEST & ABDOMEN

Fetal chest and abdominal walls are normal.

Both lungs are normal.

Normal four chambers of heart seen (dedicated fetal echo not done).

No evidence of any omphalocele is seen.

No evidence of gastroschisis is seen.

No diaphragmatic hernia / sequestration.

Fetal- Liver, stomach, both Kidneys and urinary bladder are normal.

No dilated echogenic bowel loops seen.

See
MP2169



BAWEJA SONOGRAPHY CENTRE

Shop.No-7. GF-2, Nirupam Estate, Hoshangabad Road, Bhopal

DR.SAURABH BAWEJA
MBBS,DMRD, DNB
MOB--9303131845,7723965552

Cont.

Name:-Mrs PALI	Ref By DR P THAPA
Age/Sex:-A/F	Date 3/6 /24

UMBILICAL

Number of vessels three.

Insertion normal.

FETAL FACE & NECK

Fetal orbits, palate and mandible are normal.

Interorbital distance is normal.

No evidence of any cleft palate is seen.

Imp:-Normal Study.

Declaration

I Dr S Baweja declare while doing ultrasound of Mrs PALI fetus to anybody in any manner .

I have not disclosed the sex of her

Su-
MP 2169

BAWEJA SONOGRAPHY CENTRE

Shop.No-7. GF-2, Nirupam Estate, Hoshangabad Road, Bhopal

DR.SAURABH BAWEJA
MBBS,DMRD, DNB
MOB--9303131845,7723965552

Name MRS PALI A/F	REF DR P THAPA
	3/6/24

USG ANC'

Single live intrauterine fetus is seen' with variable position GA 21 weeks

Cardiac activity normal HR 150 b/min

BPD	51.1	mm GA	21 weeks 4d
FL	35.4	mm GA	21 weeks 1d
AC	152.5	mm GA	20 weeks 3d

Fetal stomach bladder seen

Liquor is adequate AFI 12

EDD by USG14/10/24

Fetal spine is normal

Placenta is anterior upper mid seg. EFW 380 gms

Os closed Cx 40 mm long

IMP Single live intrauterine fetus is seen with variable position presently GA 21 weeks

Declaration

I Dr S Baweja declare while doing ultrasound of Mrs PALI I have not disclosed the sex of her fetus to anybody in any manner .

Saurabh Baweja
MP2169





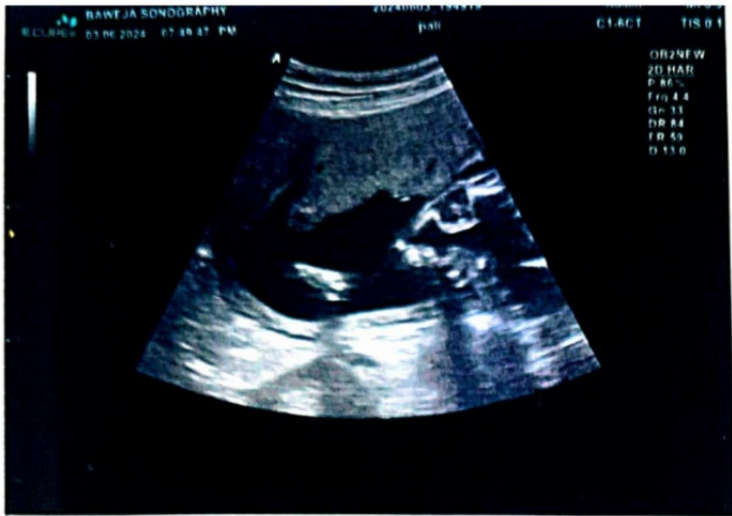

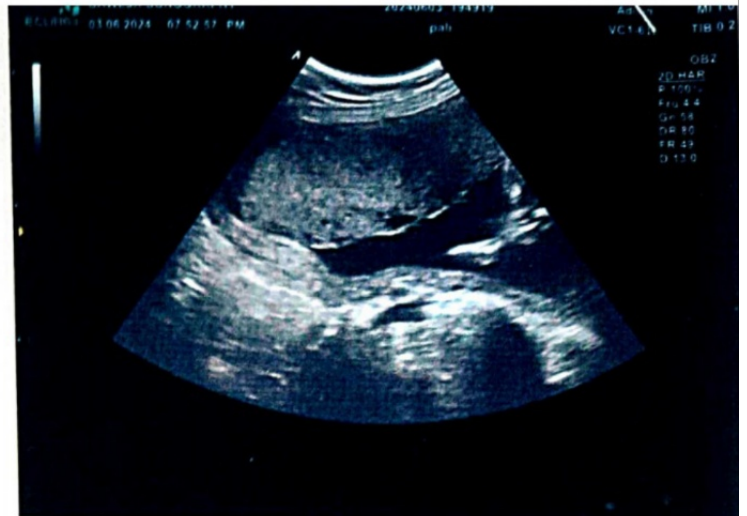

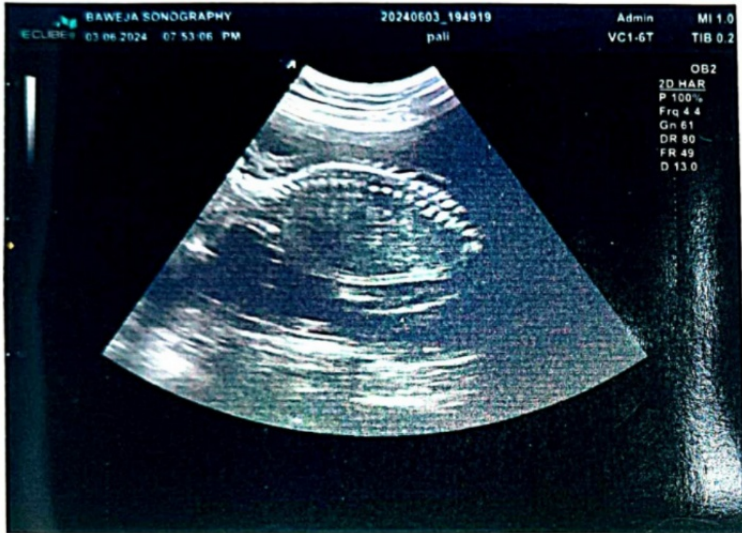

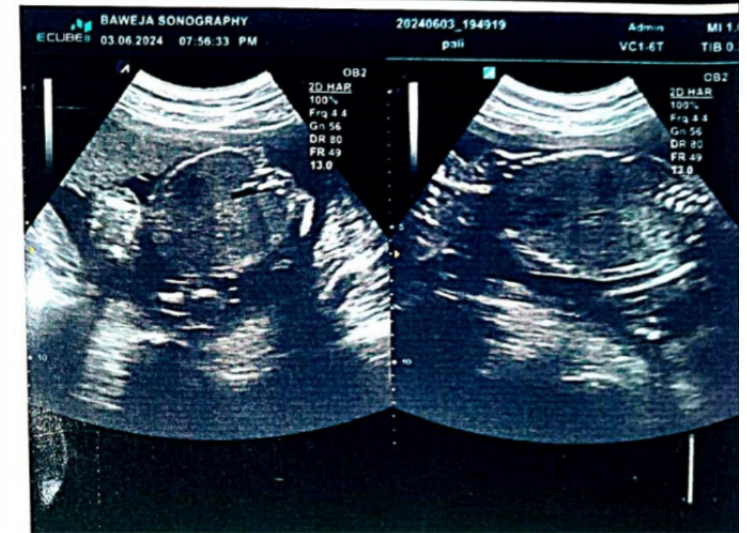

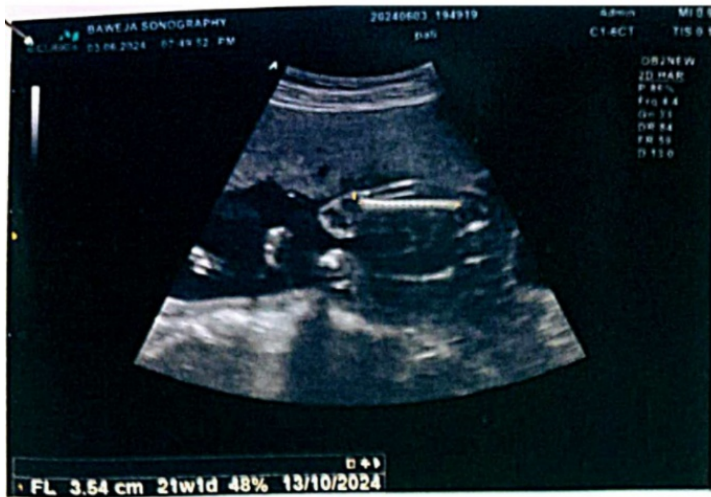

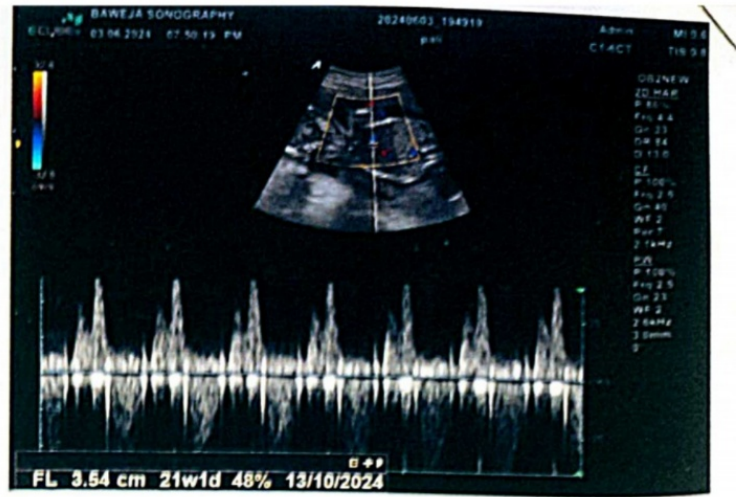

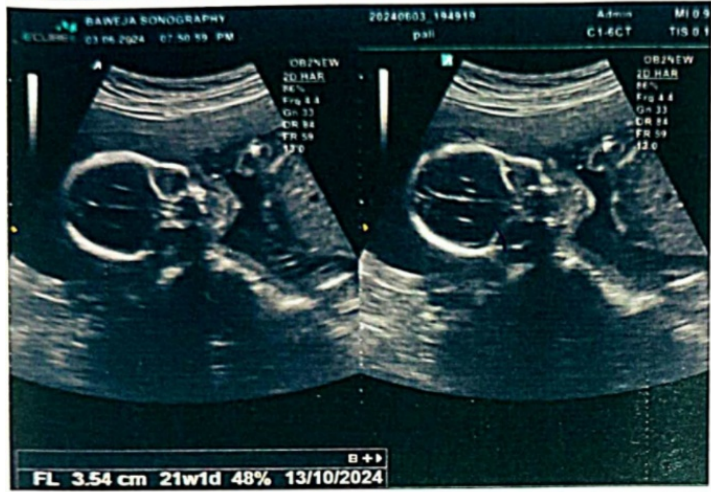

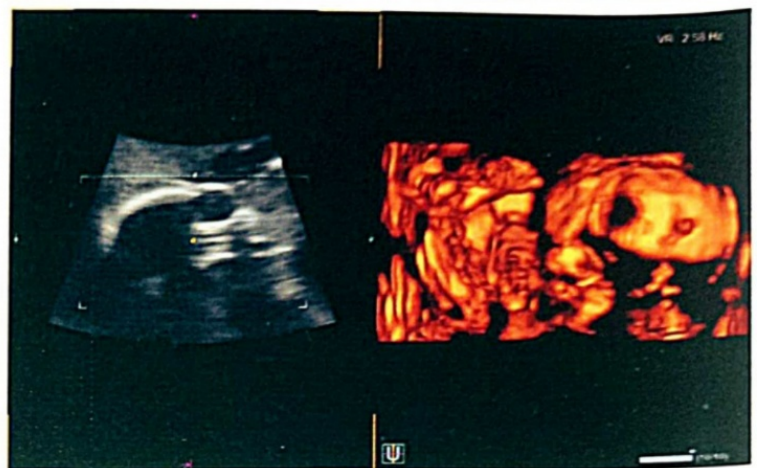

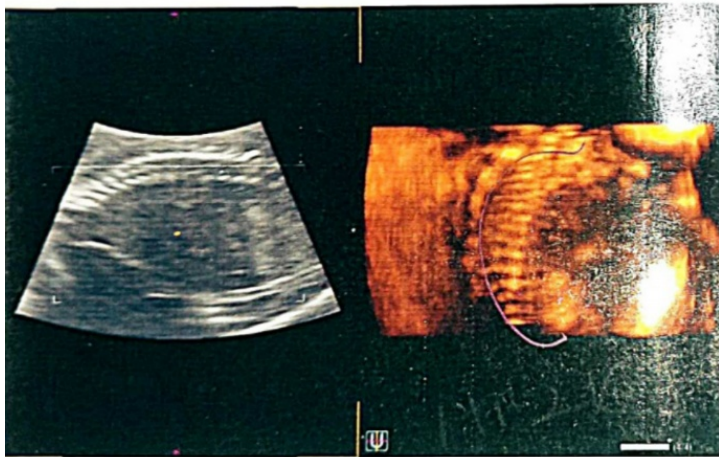

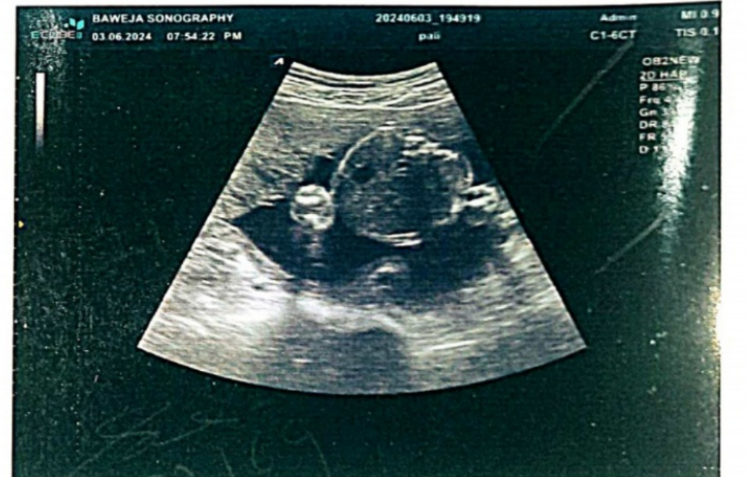

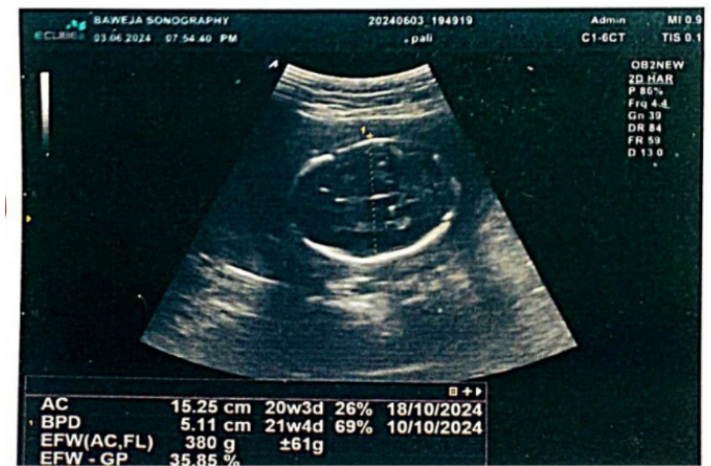

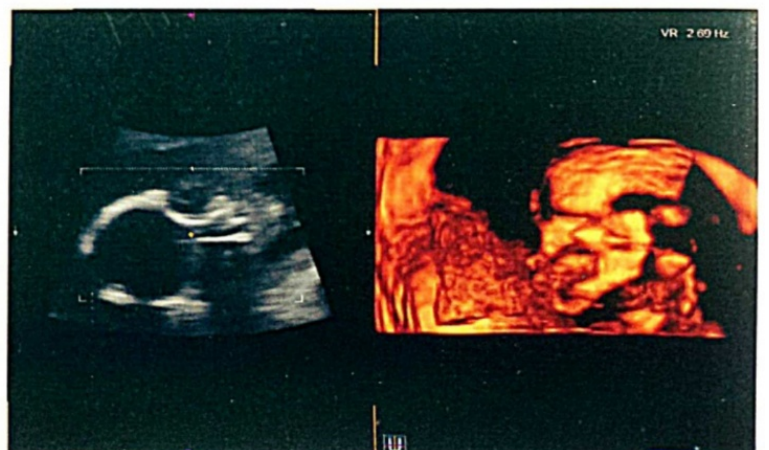

➡ Forwarded

LMP. 8-1-24

Date of birth 20-8-95

Height. 5.5

Weight 50kg

11:17 am