



GUWAHATI METRO HOSPITAL

(A UNIT OF GUWAHATI METRO HOSPITALS PVT. LTD.)

Patient Name : Ms. MALAYA PATAR
UHID : MH-28243
Doctor Name : Dr. Ira Biswas
MBBS, MS (OB & G), FMS, FRM (CHENNAI)
IVF Specialist & Endo - Lap Surgeon
Registration No : NCT 43241-12

Patient Contact : 9101690286
Age/Gender : 31Y 7M 0D/ Female
Address : RAJGARH
City/District : MORASSON

Date & Time: 18/06/2024 2:18 PM

G 3 P 1

BP: 110/75 mmHg

PR: 82 min

WT: 55.8 kg

GUWAHATI
METRO

① Dyp dupi Hsg 10000 stat 1m

Adv
TSH

② T. Onfee XT

1 tab ~~0.0001~~ once daily

× 30

③ T. Dyp drogeg 10g daily
× 30 days

④ T. Conceive 1g

Once daily × 30 days

Patient Name	: Mrs. MALAYA PATAR	Age/Gender	: 31Y/ Female
UHID	: MH-28243	Case No	: USG24/487
Contact No	: 9101690286	Case Date	: 18/06/2024 03:15 PM
Ref. By	: Dr. Ira Biswas	Report Date	: 18/06/2024 03:32 PM

Enter

USG OF EARLY PREGNANCY

Uterus is bulky and shows a single gestational sac. No definite myometrial pathology could be seen. Cervix appears normal and measures 3.7 cm. Internal OS is closed.

Ovaries and adnexae are normal.

Gestational sac:

Outline : Regular.
 Amniotic volume : Normal
 Decidual reaction : Adequate, placenta is forming posteriorly.
 Subchorionic collection : Not seen.
 CRL : 58mm corresponding to 12 weeks 2 days
 Fetal cardiac activity : Present, regular, 160 BPM
 GA by LMP - 12 weeks 4 days
 GA by USG - 12 weeks 2 days
 EDD by LMP - 27/12/2024
 EDD by USG - 29/12/2024
 NT- 0.9mm
 NB- seen.

IMPRESSION:

- SINGLE LIVE INTRAUTERINE PREGNANCY OF 12WEEKS + 2 days

Dr. Gaurav Chayan Das, MD, SR (PGIMER)
 Consultant Radiologist

Dr. Parishmita Sharma, MD
 Consultant Radiologist

Radiological evaluation has its limitations and report should be correlated with clinical findings and relevant investigations. Not valid for medico-legal purpose. Please inform any visible printing error and rectify



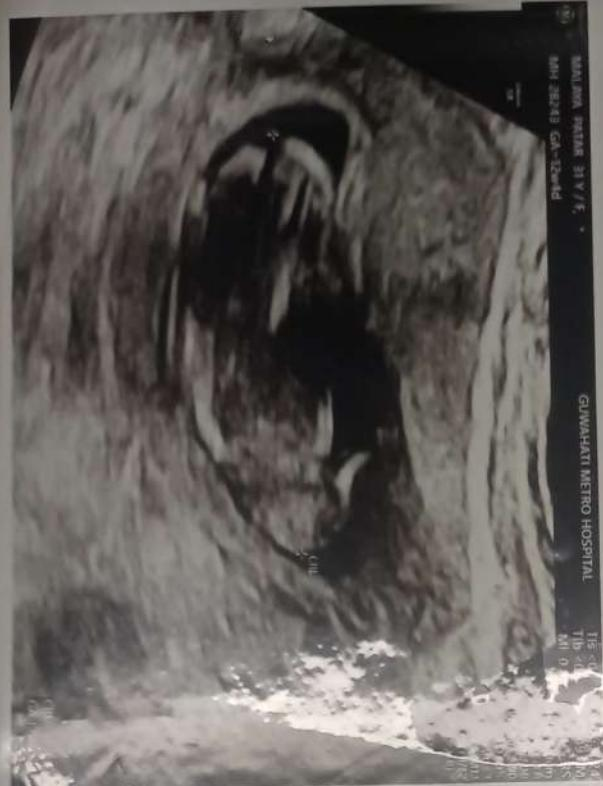

MRN: 382481 GA: 12w4d

GUWAHATI METRO HOSPITAL
TIB: 0.1
MI: 0.8

GUWAHATI METRO HOSPITAL
TIB: 0.1
MI: 0.8

TIB: <0.1
MI: 0.8
23w4d/9.0cm
18.6cm 5.00 1.00
Ab. 1
C1 5.0
C1 5.0
TIB: 0.1

TIB: <0.1
MI: 0.8
23w4d/9.0cm
18.6cm 5.00 1.00
Ab. 1
C1 5.0
C1 5.0
TIB: 0.1



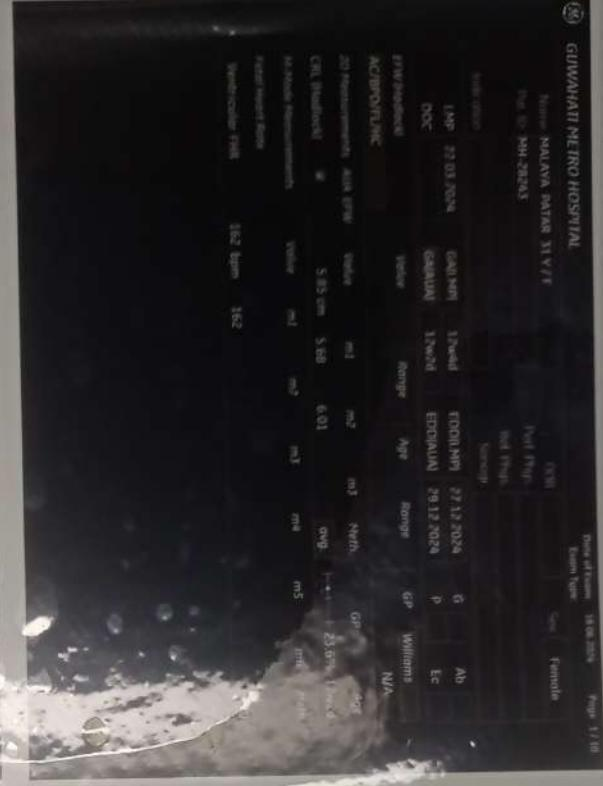

MRN: 382481 GA: 12w4d

GUWAHATI METRO HOSPITAL
TIB: 0.1
MI: 0.8

GUWAHATI METRO HOSPITAL
TIB: 0.1
MI: 0.8

TIB: <0.1
MI: 0.8
23w4d/9.0cm
18.6cm 5.00 1.00
Ab. 1
C1 5.0
C1 5.0
TIB: 0.1

TIB: <0.1
MI: 0.8
23w4d/9.0cm
18.6cm 5.00 1.00
Ab. 1
C1 5.0
C1 5.0
TIB: 0.1



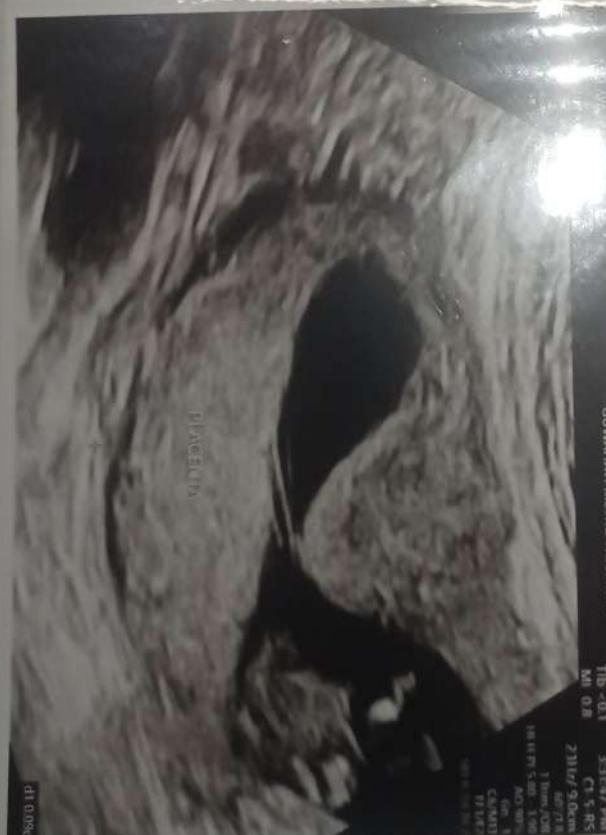

MRN: 382481 GA: 12w4d

GUWAHATI METRO HOSPITAL
TIB: 0.1
MI: 0.8

GUWAHATI METRO HOSPITAL
TIB: 0.1
MI: 0.8

TIB: <0.1
MI: 0.8
23w4d/9.0cm
18.6cm 5.00 1.00
Ab. 1
C1 5.0
C1 5.0
TIB: 0.1

TIB: <0.1
MI: 0.8
23w4d/9.0cm
18.6cm 5.00 1.00
Ab. 1
C1 5.0
C1 5.0
TIB: 0.1



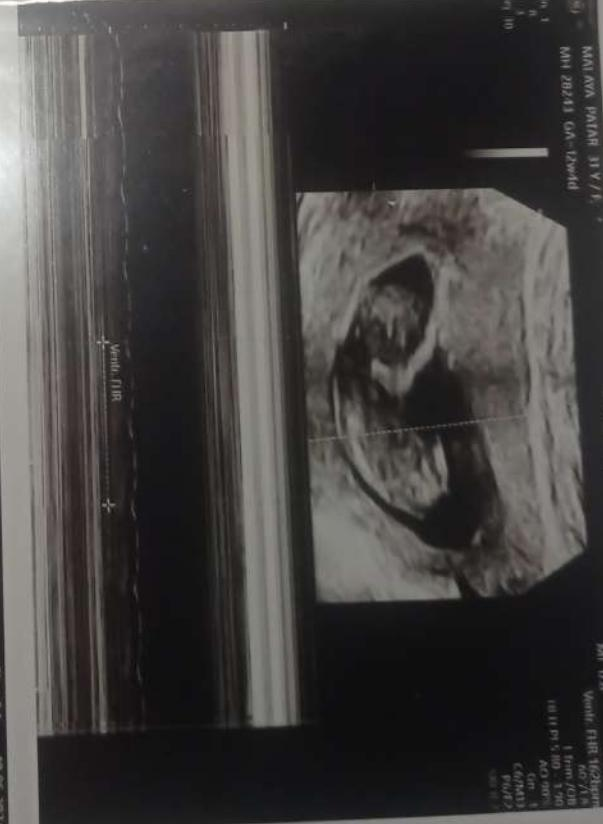

MRN: 382481 GA: 12w4d

GUWAHATI METRO HOSPITAL
TIB: 0.1
MI: 0.8

GUWAHATI METRO HOSPITAL
TIB: 0.1
MI: 0.8

TIB: <0.1
MI: 0.8
23w4d/9.0cm
18.6cm 5.00 1.00
Ab. 1
C1 5.0
C1 5.0
TIB: 0.1

TIB: <0.1
MI: 0.8
23w4d/9.0cm
18.6cm 5.00 1.00
Ab. 1
C1 5.0
C1 5.0
TIB: 0.1