

NAME	:: Mr. S Gopal	Patient ID :: 240613002	DATE :: 13-06-2024
REF DR.	:: Brightlands Diagnostics	Age :: 72	Sex :: Male

COLONOSCOPY REPORT

INDICATION	:: Diarrhea
Preparation	Good
EXTENT OF EXAM.	:: Terminal Ileum
ANAL CANAL	:: Normal
RECTUM	:: Normal
SIGMOID COLON	:: Normal
DESCENDING COLON	:: Normal
TRANSVERSE COLON	:: Normal
ASCENDING COLON	:: Normal
CAECUM	:: Normal
ILEO-CAECAL VALVE	:: Normal
TERMINAL ILEUM	:: Aphthous ulcers present, biopsy taken

ENDOSCOPIC OPINION **Iléitis Ileitis ? await biopsy**

Dr. PANDU C
 MBBS, MD, PGDPN, FIG,FIGE



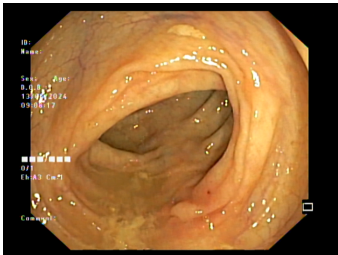

Descending



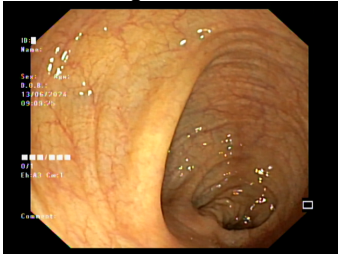

Sigmoid



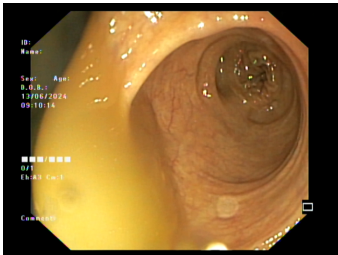

Rectum



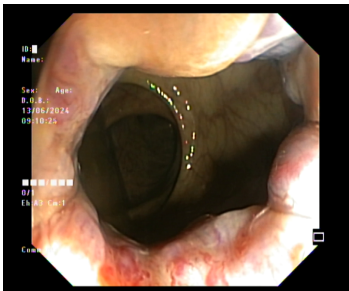

Anal Canal



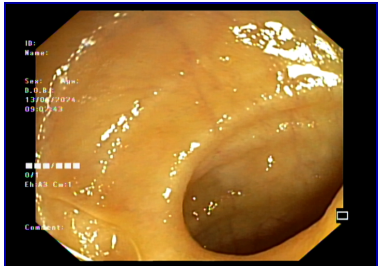

Terminal Ileum



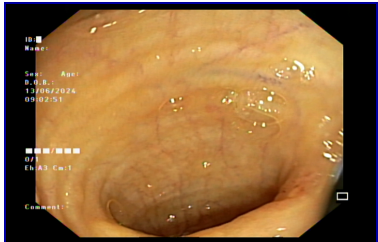

Terminal Ileum



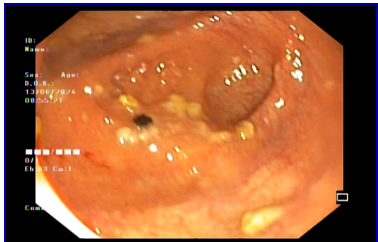

Cecum



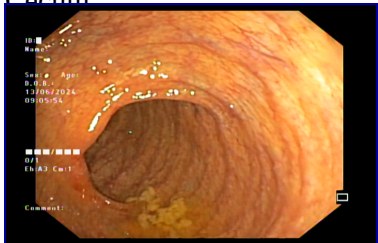

Ascending Colon



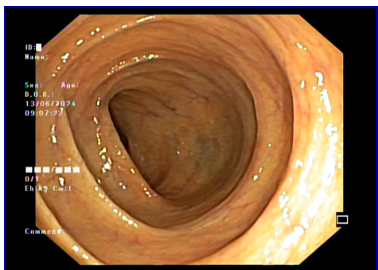

Transverse Colon