



भारत सरकार

GOVERNMENT OF INDIA



सना फातिमा खान

Sana Fatima Khan

जन्म तिथि/DOB: 02/08/1993

महिला/ FEMALE

5052 3382 5325

VID : 9142 9144 9078 3466

मेरा आधार , मेरी पहचान



भारतीय विशिष्ट पहचान प्राधिकरण
UNIQUE IDENTIFICATION AUTHORITY OF INDIA

पता:

D/O, फ्लैट-१३ जाहिदा कोटेज, तोल्वाली मस्जिद रोड,
बुधवारा, भोपाल, भोपाल,
मध्य प्रदेश - 462001

Address :

D/O Mohd. Sajid Khan, F-13 Zahida Cottage,
Tolwali masjid road, budhwara, Bhopal,
DIST: Bhopal,
Madhya Pradesh - 462001



5052 3382 5325

VID : 9142 9144 9078 3466



1947



help@uidai.gov.in

WWW

www.uidai.gov.in



P.O. Box No. 1947,
Bengaluru-560 001



"Advance Sono Care Centre"
Apollo Diagnostic Centre

Pat Name	Ms. Sana Fatima	Age	30/F
Referred By	Dr. Divya Mishra	Visit Date	13-6-2024
MP- 16-3-2024	GA(LMP)12w 5d	GA(USG)13w 2d	EDD(LMP)21-12-2024

OB - First Trimester Scan Report

First Trimester screening

G

Indication(s)

NT Scan

Real time B-mode ultrasonography of gravid uterus done.
Route: Transabdominal
Single intrauterine gestation

Maternal

Cervix measured 4.5cms in length.

INTERNAL OS CLOSED

Spectrum cm/sec		PI	RI
Uterine artery	RT	1.2	0.6
	LT	1.2	0.6

Mean ut. A PI: 1.2(12 percentile, Normal)

Fetus Survey

Placenta – posterior Forming
Liquor – Normal
Fetal activity present
Cardiac activity present
Fetal heart rate – 151bpm

Biometry

CRL – 71.2 mm(13W 2D)

Aneuploidy Markers

Nasal Bone : Nasal bone seen, measuring 2.2mm
Nuchal translucency : 1mm.
Ductus venosus : Ductus flow normal .
Tricuspid flow normal

44-87

areem Manzil, Opposite Goodwill Hospital, Near Shahjahanabad Police Thana, Bhopal (M.P.)
Contact us :- Ph. : 0755-4231338, Mob. : 8602383815, 9425334966
NOT FOR MEDICO LEGAL PURPOSE

Dr DIVYA MISHRA

MBBS, MS, DNB, MNAMS
(Obstetrics & Gynaecology)

Fellowship in Advanced Laparoscopic
Gynaecological Surgeries

Fellowship MIGS Focus **Endometriosis**

Ex- AIIMS Bhopal, Ex- CK Birla Women's

Hospital, Delhi NCR

Registration No: MP-14924

8261423267 gynaeendocare@gmail.com



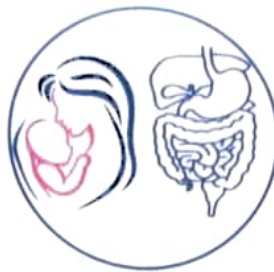

Dr SAURABH DUBEY

MBBS, MS, DrNB, MNAMS

(Surgical Gastroenterology)

GI & HPB Surgeon and GI Oncosurgeon

Advanced Laparoscopic and

Bariatric Surgeon

Ex- Medanta Hospital, Gurgaon, Delhi NCR

Registration No: MP-14923

Patient Name: Mrs Saneer

Age / Sex: 30/F Fatima

Visit Date: 15/6/24

Rx

POG → 13 weeks

BP: 90/70 mmHg
Wt: 61.7 kg

Adv
Double Marker
~~Double Marker~~

Rx

→ Tab Isoniazid Plus OD
x 1 month

~~Tab Isoniazid Plus~~
~~OD~~

→ T. Calce D₃ OD x 1 month

→ T. dydrogell 1mg OD
x 30 days

Adv

15/6/24

Dr. Divya Mishra

Consultation Timings:

AB HOSPITAL

Mon-Sat 01 pm - 04 pm

0755-4328863,

8269138506

NATIONAL HOSPITAL

Mon-Fri 06 pm - 07 pm

0755 244 0008

6232002212

Dr. Saurabh Dubey

Consultation Timings:

APOLLO SAGE HOSPITAL

Mon-Sat 10:30 am - 4:30 pm

093039 72510



Reg. No. MP5486

BANI MOTHERHOOD CLINIC

Dr. (MRS.) RINKU RAWAT BHASKAR
MBBS, DGO (OBS & GYNAE)
Consultant Obstetrician, Gynaecologist
Infertility Specialist

डॉ. (श्रीमती) रंजु रावत भास्कर
एम.बी.बी.एस., डी.जी.ओ. (ऑब्स एण्ड गायनी)
प्रसूति एवं स्त्री रोग विशेषज्ञ
निर्जन रोग विशेषज्ञ



- Ex. Consultant Asha Niketan Hospital, Bhopal
- Ex. Consultant Narayanshri College & Hospital, Bhopal
- PGMO Indiragandhi Hospital, Bhopal

Timings - Morning 11 am To 1 pm

Evening 6 pm To 7 pm

SUNDAY CLOSED

B Positive

Name Mrs. Anurag Khan

Age: 20 yrs

Date: 18.6.24

G.P.O

ML 7 months

Recd Inj T1 T2

LMP 01.1.2024

EOD 08.10.2024

Pamni Regular

P/H No H/O Medical ds/
Surgery/Drug Allergy

F/H Mother - T2DM & HTN

O/E G/Fair GA 24 wks.

Afebr

Pallor Mild

P 86/min

BP 120/80 mmHg

Wt 60 kg

P/A uterus 24 wks

Relaxed

Dus + R

General
1) TARGET SCAN done USG
2) Quadruple marker
3) CBC
4) OGCT (2 hrs)
5) USG

H/O Amenorrhoea: 5 1/2 months

C/O Chest pain: last night
constipation

ECG - normal

18.6.24

USG - SEFEMGA 16 wks 3d

24.4.24 Placenta gd

Low lying Placenta & it is
touching the internal os

S/O Placenta previa

Hb 11 g/dl

BT 1' 5"

CT 4' 30"

HIV 1 & 2

HBsAg

VDRL

Negative

RBS 87 mg/dl

U&A 5

Ado's

0 - Tab Pan 40mg OD x 5D

0 - Syt Neopeptine 2TR BP x 10 D

0 - Tab Amfer-SP OD

0 - Cap Cefdinir 500mg BD

0 - Pandon Macrolat 2TR BD

0 - Cap Macrolate DNA OD

Plenty of oral fluids, small frequent meals

For Appointment Mobile: 9425339648, 9826435321, 9406951959, E-mail: www.rinkurawat1708@gmail.com

B/M 54 Nehru Nagar, Infront Of Karunadham Mandir, Bhopal (M.P.)

R/A Reports / SD

18/6/24



"Advance Sono Care Centre"
Apollo Diagnostic Centre

Impression

Single intrauterine gestation corresponding to a gestational age of 13 Weeks 2Days
Gestational age assigned as per the LMP
Placenta – posterior Forming
Liquor – Normal.

Adv-Target scan at 19 - 20 weeks

Mona Jain
Dr. Mona Jain (M.D , Radiologist)

MP – 5778

I have not revealed the fetal sex to the patient or her relatives in any manner. Obstetric sonography is not 100% accurate in detection of anomalies